48410180R



NLM 05249383 5

NATIONAL LIBRARY OF MEDICINE



NATIONAL LIBRARY OF MEDICINE



NATIONAL LIBRARY OF MEDICINE



NATIONAL LIBRARY OF MEDICINE



NATIONAL LIBRARY OF MEDICINE



NATIONAL LIBRARY OF MEDICINE



NATIONAL LIBRARY OF MEDICINE



NATIONAL LIBRARY OF MEDICINE



NATIONAL LIBRARY OF MEDICINE

U.S. Department of
Health, Education,
and Welfare, Bethesda, Md.

NATIONAL LIBRARY OF MEDICINE



NATIONAL LIBRARY OF MEDICINE



NATIONAL LIBRARY OF MEDICINE



NATIONAL LIBRARY OF MEDICINE



NATIONAL LIBRARY OF MEDICINE



NATIONAL LIBRARY OF MEDICINE

U.S. Department of
MEDICINE

NATIONAL LIBRARY OF MEDICINE



NATIONAL LIBRARY OF MEDICINE



NATIONAL LIBRARY OF MEDICINE



NATIONAL LIBRARY OF MEDICINE



NATIONAL LIBRARY OF MEDICINE



NATIONAL LIBRARY OF MEDICINE



NATIONAL LIBRARY OF MEDICINE



? QUIZ-COMPENDS? No. 16

A COMPEND

OF

DISEASES OF THE SKIN

BY

JAY F. SCHAMBERG, A.B., M.D.

ASSOCIATE IN SKIN DISEASES, PHILADELPHIA POLYCLINIC; DERMATOLOGIST TO THE
UNION MISSION HOSPITAL; QUIZ-MASTER IN DERMATOLOGY, ASSOCIA-
TION OF QUIZ-MASTERS, UNIVERSITY OF PENNSYLVANIA

With 99 Illustrations



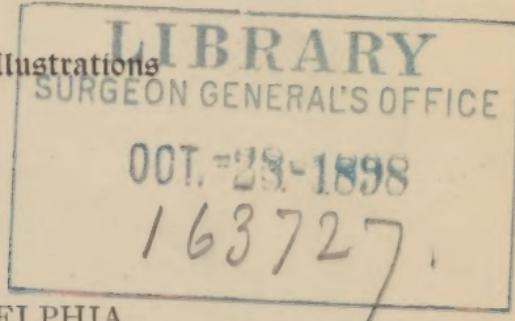

PHILADELPHIA

P. BLAKISTON'S SON & CO.

1012 WALNUT STREET

1898

Annex

WR

140

S299c

1898

COPYRIGHT, 1898, BY P. BLAKISTON'S SON & Co.

TO
LOUIS A. DUHRING,

THIS LITTLE WORK IS DEDICATED, IN GRATEFUL ACKNOWLEDGMENT
OF HIS VALUABLE CONTRIBUTIONS TO DERMATOLOGY,
BY ONE WHO AMONG MANY OTHERS HAS
PROFITIED BY HIS TEACHINGS.

THE AUTHOR.

PREFACE.

The little book herewith presented is designed for the use of practitioners and students, as a rapid reference work and key to the study of dermatology.

The effort has been made to present the subject of skin diseases in a succinct and at the same time lucid and readable form. Especial attention has been paid to the differential diagnosis and treatment of the more important affections.

The author has followed Duhring's classification in the presentation of the subject, although deviations in connection with one or two diseases occur.

The works of Crocker, Duhring, Hyde, Robinson, Brocq, Van Harlingen and others have been freely consulted in the preparation of this little volume.

JAY F. SCHAMBERG.

831 NORTH BROAD STREET, PHILADELPHIA.

June 15, 1898.

CONTENTS.

	PAGE
EMBRYONIC DEVELOPMENT OF THE SKIN,	9
<i>Anatomy of the Skin,</i>	<i>9</i>
Epidermis,	9
Corium,	12
Blood-vessels,	14
Lymph-vessels,	14
Nerves,	14
Nerve Corpuscles,	14
Muscles,	15
Sebaceous Glands,	17
Sweat Glands,	17
Hair,	17
Nail,	20
<i>Symptomatology,</i>	<i>20</i>
Primary Lesions,	20
Secondary Lesions,	21
<i>Classification</i>	<i>22, 23, 24, 25, 26, 27</i>
CLASS I. ANEMIAS,	28
CLASS II. HYPEREMIAS,	28, 29
Erythema Hyperæmicum,	29
Erythema Intertrigo,	30
CLASS III. INFLAMMATION,	31
Erythema Exsudativum,	31
Erythema Multiforme,	31
Erythema Scarlatinoides,	34
Erythema Nodosum,	35
Erythema Induratum,	36
Pellagra,	37
Acrodynia,	38
Urticaria,	39
Urticaria Pigmentosa,	42
Angioneurotic Edema,	43
Eczema,	43
Dermatitis Seborrhoica (Eczema Seborrhœicum),	60

	PAGE
Impetigo,	62
Impetigo Contagiosa,	63
Impetigo Herpetiformis,	66
Ecthyma,	67
Dermatitis Herpetiformis,	68
Pemphigus,	71
Pompholyx,	74
Herpes Simplex,	77
Herpes Zoster,	78
Lichen Ruber,	83
Lichen Scrofulosus,	86
Prurigo,	86
Acne,	88
Acne Rosacea,	96
Dermatitis Papillaris Capillitii,	100
Sycosis,	100
Lupoid Sycosis,	104
Psoriasis,	105
Pityriasis Rubra Follicularis,	113
Pityriasis Rubra,	114
Dermatiis Exfoliativa,	115
Pityriasis Rosea,	116
Erysipelas,	118
Erysipeloid,	120
Dermatitis,	120
Dermatitis Traumatica,	121
Dermatitis Calorica,	121
Dermatitis Venenata,	121
Dermatitis Medicamentosa,	123
Dermatitis Gangrenosa,	125
Feigned Eruptions,	127
Furunculus,	127
Carbunculus,	129
Equinia,	131
Anthrax,	132
Postmortem Prostate,	133
Ainhum,	133
Tinea Trichophytina,	134
Tinea Circinata,	134
Tinea Tonsurans,	138
Tinea Sycosis,	143
Tinea Versicolor,	147
Tinea Favosa,	150
Erythrasma,	155
Actinomycosis,	156
Mycetoma,	158
Scabies,	159
Pediculosis,	163

CONTENTS.

xi

	PAGE
Pediculosis Capitis,	164
Pediculosis Corporis,	166
Pediculosis Pubis,	167
Cysticercus Cellulosæ Cutis,	168
Dracunculosis,	168
Ixodes,	169
Leptus,	169
Festrus,	170
Pulex Penetrans,	170
Pulex Irritans,	170
Cimex Lectularius,	171
Culex,	171
CLASS IV. HEMORRHAGES,	172
Purpura,	172
CLASS V. HYPERSTROPHIES,	175
Chloasma,	176
Nævus Pigmentosus,	178
Callositas,	179
Clavus,	180
Cornu Cutaneum,	181
Ichthyosis,	183
Verruca,	186
Molluscum Epitheliale,	189
Comedo,	191
Milium,	194
Cystis Sebacea,	195
Keratosis Pilaris,	195
Keratosis Follicularis,	196
Hypertrichosis,	197
Elephantiasis,	202
Dermatolysis,	204
Onychauxis,	205
CLASS VI. ATROPHIES,	207
Albinismus,	207
Vitiligo,	208
Atrophy Cutis,	210
Xeroderma Pigmentosum,	212
Sclerema Neonatorum,	213
Scleroderma,	214
Morphea,	216
Canities,	218
Alopecia,	219
Alopecia Areata,	221
Atrophy Pilorum Propria,	227
Atrophy Unguis,	228
CLASS VII. NEW GROWTHS,	229
Keloid,	229
Fibroma,	231

	PAGE
Neuroma,	233
Xanthoma,	234
Myoma,	235
Nevus Vasculosus,	236
Telangiectasis,	237
Lymphangioma,	238
Rhinoscleroma,	238
Lupus Erythematosus,	240
Lupus Vulgaris,	244
Scrofuloderma,	251
Verruca Necrogenica,	252
Syphiloderma,	254
Lepra,	271
Epithelioma,	276
Paget's Disease,	279
Granuloma Fungoides,	282
CLASS VIII. ANOMALIES OF SECRETION OF GLANDS,	284
Hyperidrosis,	284
Bromidrosis,	286
Anidrosis,	286
Chromidrosis,	287
Uridrosis,	287
Hematidrosis,	288
Phosphoridrosis,	288
Sudamen,	288
Miliaria,	289
Hidrocystoma,	290
Seborrhea,	291
Asteatosis,	294
CLASS IX. NEUROSES,	295
Hyperesthesia,	295
Dermatalgia,	295
Anesthesia,	295
Pruritus,	296

LIST OF ILLUSTRATIONS.

FIG.		PAGE
1.	Anatomy of the Skin,	10
2.	Epidermis,	II
3.	Prickle Cells,	12
4.	Blood-vessel Supply of Skin,	13
5.	Tactile Corpuscle,	15
6.	Pacinian Corpuscle,	16
7.	Normal Hair of the Beard,	18
8.	Transverse Section of the Nail,	19
9.	Erythema multiforme,	32
10.	Eczema Pustulosum,	46
11.	Section of Skin from Chronic Eczema,	49
12.	Impetigo Contagiosa of the Bearded Region,	64
13.	Annular and Serpiginous Form of Contagious Impetigo,	65
14.	Section of Pompholyx,	75
15.	Herpes Zoster Orbitalis,	79
16.	Herpes Zoster Cervico-brachialis,	80
17.	Herpes Zoster Lumbo-femoralis,	80
18.	Section of Papule of Lichen Planus,	84
19.	Acne, Comedo, and Sebaceous Abscess,	90
20.	Acne Lance,	96
21.	Acne Rosacea,	97
22.	Acne Hypertrophica,	98
23.	Sycosis,	101
24.	Psoriasis,	106
25.	Psoriasis,	107
26.	Section of Psoriasis Papule,	108
27.	Section of Pityriasis Rubra,	115
28.	Ivy Poisoning,	122
29.	Tinea Cruris,	135
30.	Tinea Circinata,	136
31.	Ringworm of the Scalp,	139
32.	Hair and Root Sheath in Tinea Tonsurans,	140
33.	Tinea Sycosis,	144
34.	Fungus in Tinea Sycosis,	145

FIG.	PAGE
35. Tinea Versicolor,	147
36. Microsporon Furfur,	149
37. Tinea Favus of the Body,	151
38. Hair Shaft in Favus,	153
39. Fungus from Favus-cup,	154
40. Actinomyces Showing Ray Arrangement,	157
41. Burrow of Scabies,	160
42. Female Acarus of Scabies,	161
43. Ova of Pediculi,	165
44. Male Pediculus Capitis,	165
45. Female Pediculus Corporis,	166
46. Pediculus Pubis,	167
47. Leptus,	169
48. Cutaneous Horn,	182
49. Ichthyosis,	184
50. Molluscum Epitheliale,	189
51. Section of Molluscum Epitheliale,	190
52. Demodex Folliculorum,	192
53. Demodex Folliculorum,	192
54. Clover's Acne Presser,	193
55. Hypertrichosis—"Dog-faced Man,"	198
56. Nevus Pilosus et Lipomatodes,	199
57. Galvanic Battery,	200
58. Electrolysis Needle-holder,	201
59. Elephantiasis,	202
60. Hypertrophy of Nail,	206
61. Vitiligo in a Colored Woman,	209
62. Atrophy of the Skin,	211
63. Scleroderma,	215
64. Alopecia Areata in Mother and Child,	222
65. Alopecia Areata,	223
66. Alopecia Areata,	224
67. Trichorrhexis Nodosa,	228
68. Section of Keloid,	230
69. Section of Fibroma,	231
70. Fibroma Molluscum,	232
71. Section of Xanthoma,	234
72. Section of Myoma,	236
73. Rhinoscleroma,	239
74. Lupus Erythematosus,	241
75. Section of Lupus Erythematosus,	242
76. Lupus Vulgaris,	245
77. Section of Lupus Vulgaris,	246
78. Dermal Curets,	249
79. Multiple Scarifier,	250
80. Verruca Necrogenica,	253
81. Papulo-tubercular Syphilide,	257
82. Moist Papules,	258

LIST OF ILLUSTRATIONS.

xv

FIG.		PAGE
83.	Ulcerating Gummatous Syphilide,	264
84.	Syphilitic Leg Ulcer,	265
85.	Section of Syphilitic Papule,	267
86.	Section of Circinate-squamous Syphilide,	268
87.	Tubercular Leprosy,	272
88.	Mutilation of Hands in Anesthetic Leprosy,	273
89.	Mixed Tubercular and Anesthetic Leprosy,	274
90.	Section of Squamous Epithelioma,	277
91.	" " Cylindrical Cell Epithelioma,	277
92.	" " Round-cell Sarcoma,	281
93.	" " Spindle-cell Sarcoma,	281
94.	" " Melanotic Sarcoma,	281
95.	" " Giant-cell Sarcoma,	281
96.	Mycosis Fungoides,	282
97.	Section of Mycosis Fungoides,	283
98.	Normal Sweat Gland,	285
99.	Normal Sebaceous Gland,	292

DISEASES OF THE SKIN.

EMBRYONIC DEVELOPMENT OF THE SKIN.

The **corium** is derived from the superficial layer of the *mesoderm*, called the "skin plate." At the end of the fourth week the cutis is made up of embryonic corpuscles, which develop into spindle-shaped protoplasmic bodies between the second and third month. They are of a fibro-myxomatous nature. Blood-vessels are first formed at this time.

The **epidermis** is derived from the *ectoderm*. It is represented at the end of the first month by a single layer of epithelial cells upon the surface of the body.

ANATOMY OF THE SKIN.

The skin may be said to be composed of three distinct layers: the epidermis, the corium, and the subcutaneous tissue.

The **epidermis** or cuticle, consists of four layers:

- (a) Stratum corneum.
- (b) Stratum lucidum.
- (c) Stratum granulosum.
- (d) Stratum mucosum.

(a) The **stratum corneum** (horny layer) is made up of

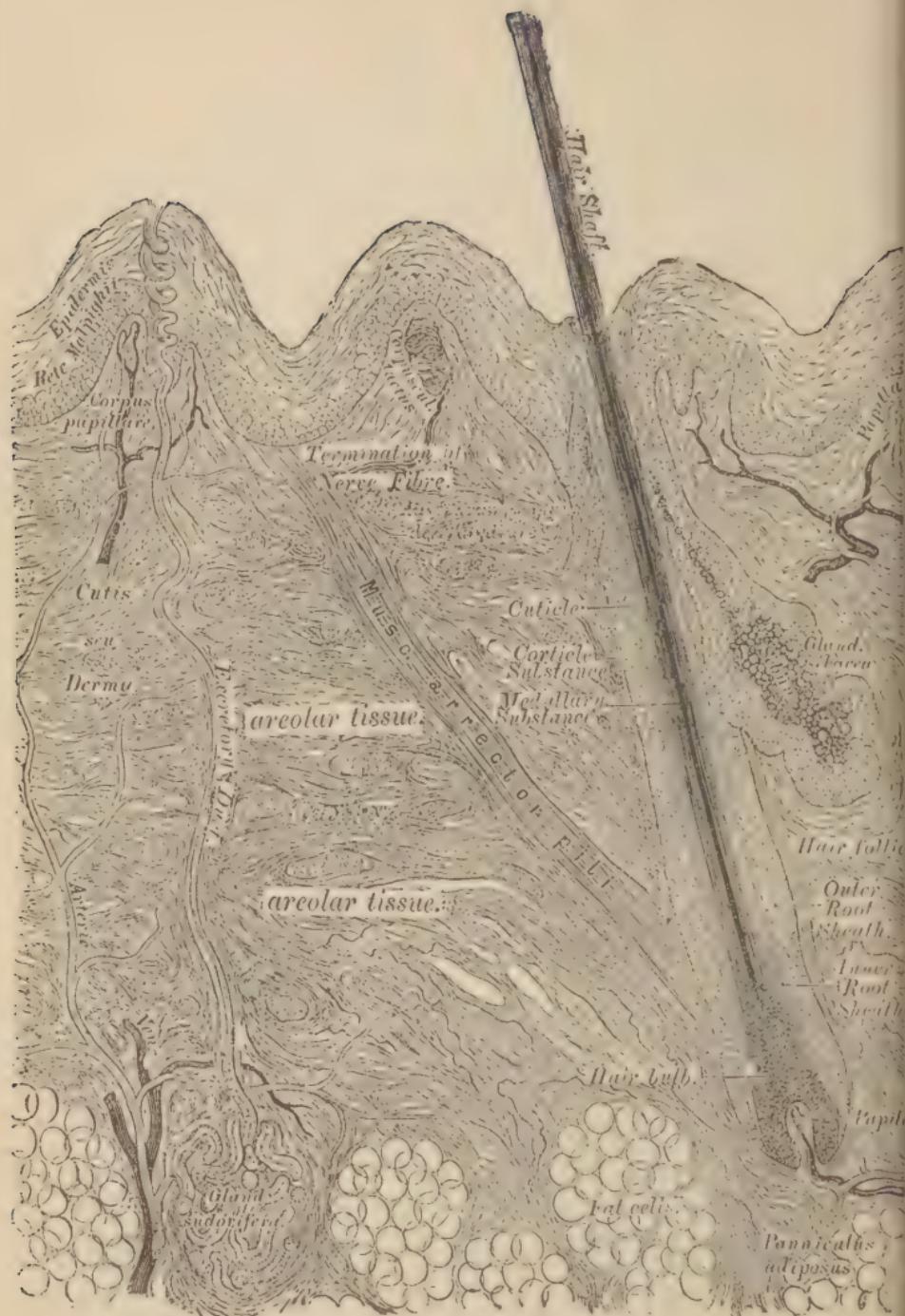

FIG. 1.—ANATOMY OF SKIN.—(After Heitzman.)

superimposed rows of elongated horny cells. This layer forms a protective surface for the softer strata beneath.

(b) The **stratum lucidum** (clear layer) consists of from two to four rows of bright, transparent, homogeneous,

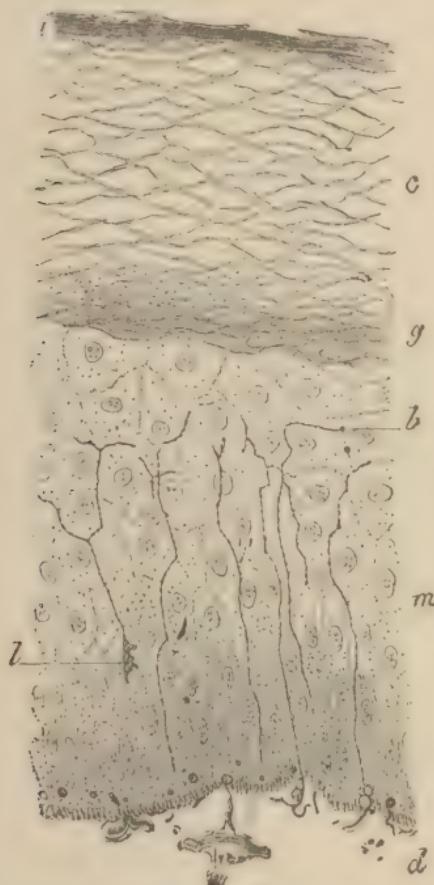

FIG. 2.—*c.* Horny layer. *g.* Granular layer. *m.* Mucous layer. *n.* Afferent nerve. *b.* Terminal nerve. *l.* Cell of Langerhans.—(After Ranvier.)

elongated cells. This layer is of minor importance and is considered by many a part of the stratum corneum.

(c) The **stratum granulosum** (granular layer) is made up of several rows of flattened granular cells. These

granules contain a substance called kerato-hyalin. An allied substance, eleidin, is also present.

(d) The **stratum mucosum** (mucous layer, rete Malpighii) is the deepest and the most important layer of the epidermis. The basal layer consists of columnar epithelial cells, which contain the skin-pigment. These cells lie in contact with the papillæ of the corium. Above the columnar layer are irregular layers of polygonal nucleated cells with serrated borders (prickle cells). As the granular layer is



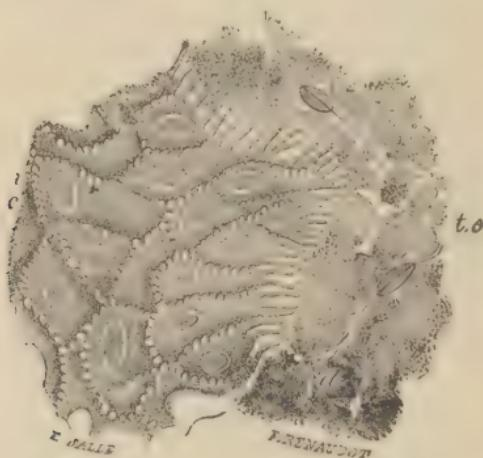

FIG. 3.—PRICKLE CELLS.—(After Ranvier.)

approached, the cells become more fusiform in shape. There are no blood-vessels in the epidermis, but there exist inter-cellular spaces which contain a nutrient fluid.

The **corium** (derma, cutis vera) is a thick layer made up of white fibrous tissue interspersed here and there with yellow elastic tissue. It contains blood-vessels, nerves, lymphatics, nerve-corpuscles, hair, sweat- and sebaceous-glands, muscle, and fat-cells. It consists of two layers :

- (a) PARS PAPILLARIS (papillary layer).
- (b) PARS RETICULARIS (reticular layer).

(a) The papillary layer is made up of finger-like pro-

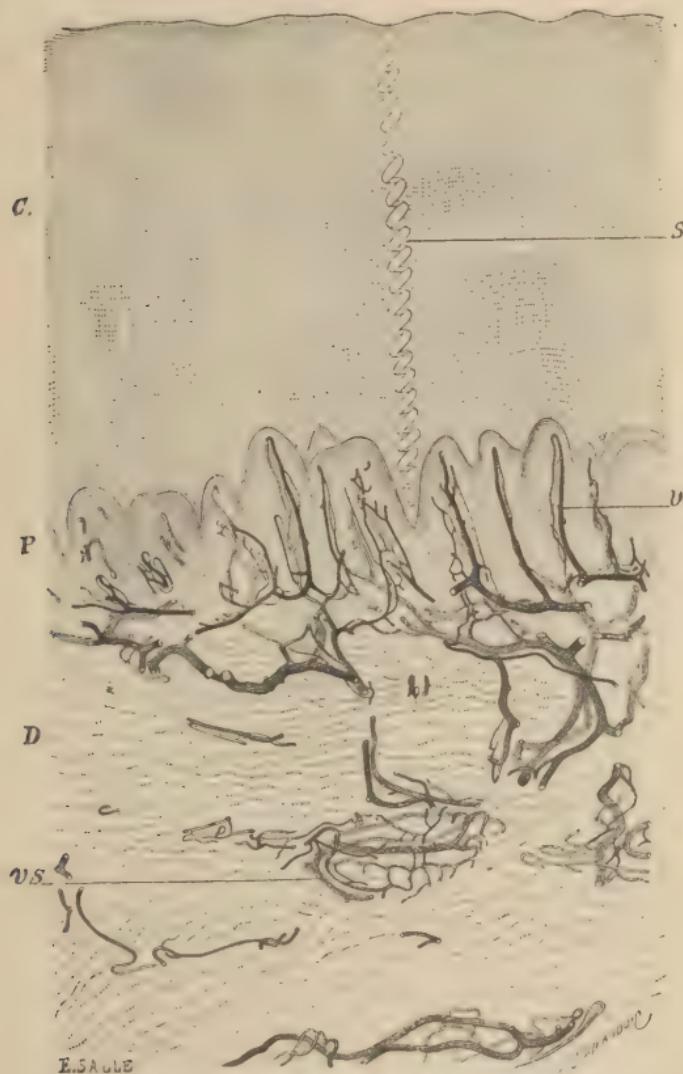

FIG. 4.—BLOOD-SUPPLY OF SKIN.—(After Ranvier.)

C. Epidermis. S. Sweat duct. P. Papillæ. v. Papillary capillaries. vs. Deep plexus supplying sweat-coils. D. Corium.

nences which dovetail into the rete prolongations. The

papillæ are supplied with blood-vessels, nerves, lymphatics, and nerve-corpuscles.

(b) The **reticular layer** is made up of loosely arranged bundles of connective tissue. This layer merges into the papillary layer without a line of demarcation.

The **subcutaneous tissue** (*stratum subcutaneum*) is made up of a loosely arranged network of connective tissue between the meshes of which are contained fat-globules (*panniculus adiposus*). The deeper hair-follicles and sweat-glands also find lodgment in this layer.

Blood-vessels.—Two horizontal plexuses exist in the skin—a superficial and a deep one. The former occupies the papillary layer, the latter, the subcutaneous tissue. The deep plexus sends branches to the sweat- and sebaceous-glands and to the hair-follicles. The superficial plexus sends vessels to the papillæ, where capillary loops are formed.

Lymph-vessels.—There appear to be also superficial and deep lymph-plexuses in the skin, following in a general way the blood-vessels. Juice-spaces filled with lymph occur at all levels in the corium.

Nerves.—The skin contains both medullated and non-medullated nerve-fibers. When the former end in the subcutaneous connective tissue, they terminate in Pacinian corpuscles; when they end in the papillæ of the skin, they form tactile corpuscles. The non-medullated fibers penetrate the corium and are lost in the mucous layer of the epidermis. The skin also contains motor and vasomotor nerves.

Nerve-corpuscles.—(a) The *corpuscles of Krause* (bulb corpuscles) are found chiefly in the sensory mucous membranes, most abundantly in the conjunctiva. They are round or elongated bodies, and resemble the Pacinian corpuscles.

(b) The *tactile corpuscles* (touch corpuscle, corpuscle of

Meissner) are found in the skin-papillæ, most abundantly in the fingers. They are round or oval fibrous masses with a striated covering.

(c) The *Pacinian corpuscles* are most numerous in the skin of the fingers and toes. They lie, for the greater part, in

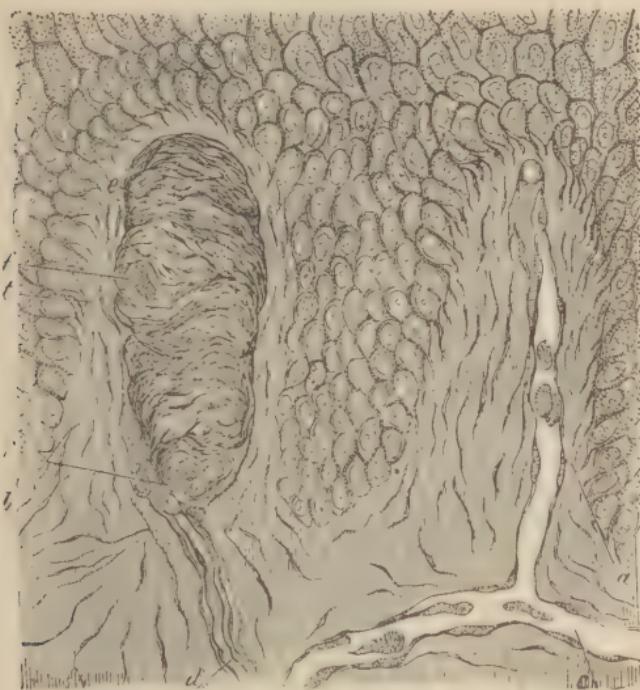

FIG. 5.—TACTILE CORPUSCLE.—(After Biesiadecki.)

a. Vascular papilla. *b.* Nervous papilla. *c.* Blood-vessel. *d.* Medullated nerve-fiber. *e.* Tactile corpuscle. *f.* Transversely divided medullated nerve-fibers.

the subcutaneous tissue. They are oval bodies made up of a "central nerve-fiber," a "core," or surrounding substance, and a "capsular covering," which has many concentric layers.

Muscle.—Both voluntary and involuntary muscle-fibers occur in the skin. Striated muscle is found in the skin of

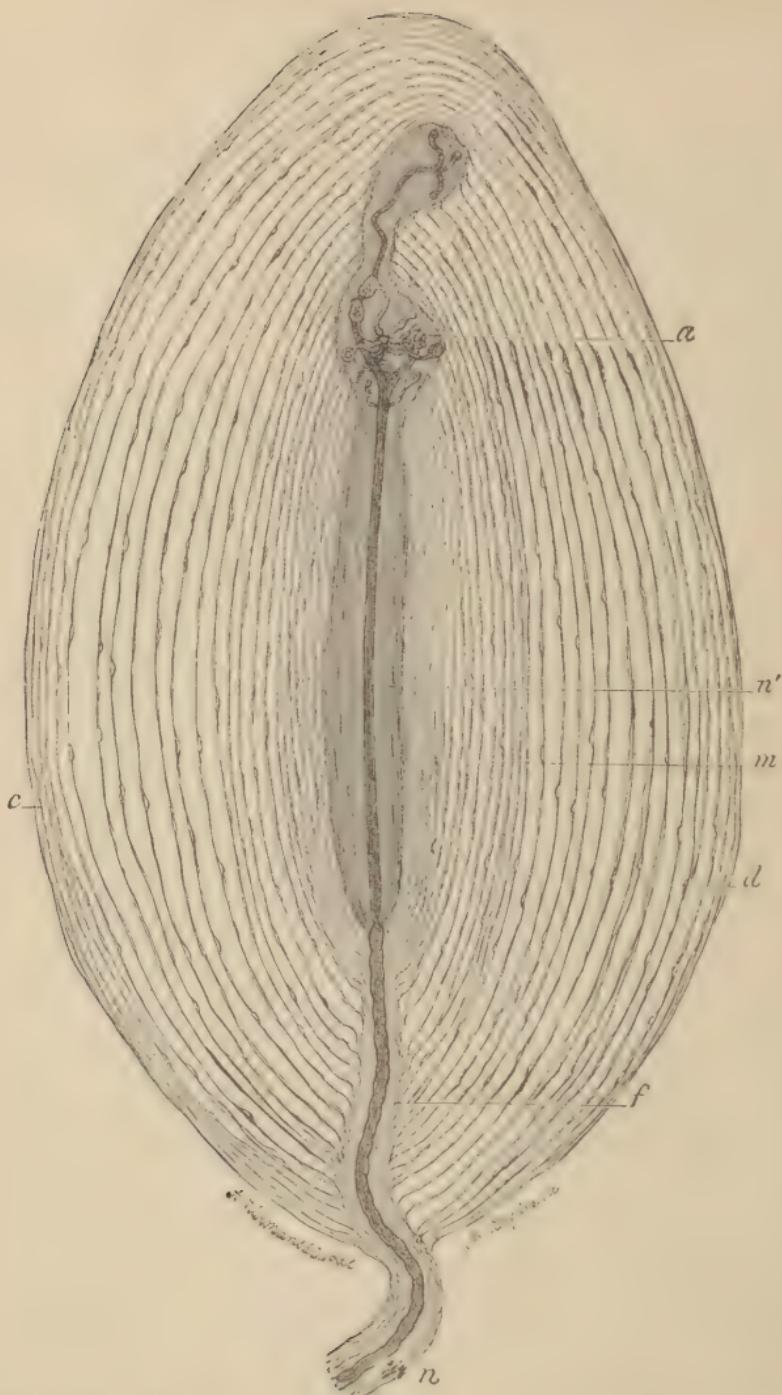

FIG. 6.—PACINIAN CORPUSCLE FROM THE MESENTERY OF A CAT.—(After Ranvier.)
c. Capsules. d. Endothelial lines which separate them. n. Afferent nerve.
f. Funiculus. m. Central club formation. n'. Terminal fiber. a. Point of
branching of terminal nerve-fiber.

the face. Smooth muscle exists in the scrotum and in connection with hair-follicles. The contraction of the hair-muscle causes the hair to rise.

Sebaceous glands are racemose glands situated in the corium, chiefly in contiguity with hair-follicles. They may, however, occur independently of them, as upon the border of the lip, penis, etc. They consist of one or more pouches which empty into a common duct. Sebum consists of fatty-degenerated cells mixed with epithelial débris.

Sweat-glands are simple tubular glands which lie in coils in the deeper layers of the corium and in the subcutaneous tissue. They empty into excretory ducts, which traverse the corium, penetrate the epidermis between the papillae, and then pursue a spiral course to the surface of the skin. They are most abundant in the palms and soles.

Hair.—Hair is nothing more than a specialized epidermal tissue. The corium and epidermis are somewhat modified in structural arrangement to accommodate the hair. This modification gives rise to the hair-follicle. Hair-follicles are slender, cylindric pockets, which dip down into the corium and the subcutaneous tissue.

The *outer, or dermic* coat of the follicle consists of three layers: an external longitudinal fibrous layer, a middle transverse layer, and an internal homogeneous or vitreous layer.

The *internal, or epidermic* coat (outer root-sheath of some authors; prickle-cell layer) is a continuation of the mucous layer of the epidermis.

The *root-sheath proper* (inner root-sheath of some authors) is composed of two layers, an external layer (layer of Henle) and an internal layer (layer of Huxley).

The *cuticle* of the root-sheath is a thin layer of cells lying internal to the root-sheath.

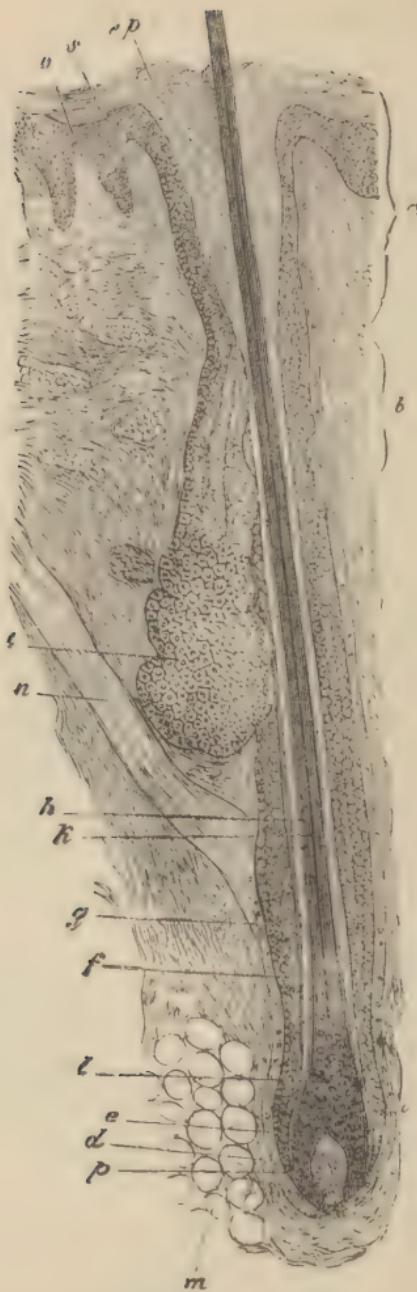

FIG. 7.—NORMAL HAIR OF THE BEARD.—(After Biesiadecki.)

- a. Excretory duct.
- b. Neck of the follicle.
- c. Dilatation of the hair-follicle.
- d. External sheath of the hair-follicle.
- e. Internal sheath of the hair follicle.
- ep. Epidermis.
- f. External root-sheath.
- g. Internal root-sheath.
- h. Cortical substance.
- k. Medullary substance of hair-shaft.
- l. Root of hair.
- n. Arrector pili.
- o. Papillæ of skin.
- p. Papilla.
- r. Rete mucosum.
- t. Sebaceous gland.

From without inward then the coats of the follicle are :

- (a) Dermic coat, three layers.
- (b) Epidermic coat (outer root-sheath ; prickle-cell layer).
- (c) Root-sheath proper (inner root-sheath) } layer of Henle.
- (d) Cuticle of the root-sheath } layer of Huxley.

The skin outlet of the follicle is called the *mouth*. The neck corresponds to the constriction near the entrance of the sebaceous duct. The *bulb* is the dilated lower end of the follicle.



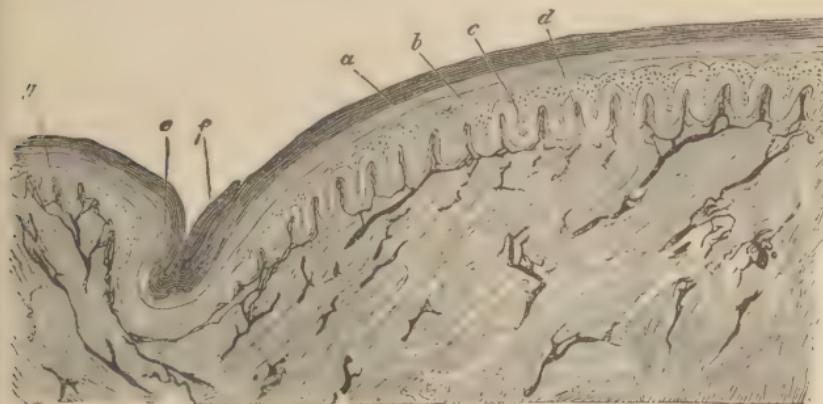

FIG. 8.—TRANSVERSE SECTION OF A NAIL, MADE THROUGH THE PROPER BED OF THE NAIL.—(After Biesiadecki.)

- a. Nail. b. Loose horny layer beneath it. c. Mucous layer. d. Transversely divided nail ridges with injected blood-vessels. e. Nail fold destitute of papillæ. f. Horny layer of nail fold. g. Papillæ of skin.

The hair itself consists of a *cortex* or cortical substance which constitutes the bulk of the hair, the *medulla*, which lies in the medullary canal, and the *cuticle*, a thin membrane covering the hair. The portion of the hair outside the skin is called the *shaft*, that in the skin, the *root*, the nether termination of which constitutes the *bulb*; the concavity of the bulb fits over the *papilla*, through which the nourishment of the hair is supplied.

Nail.—The nail, like the hair, is a specialized epidermal structure. It is composed of two layers, the mucous or soft layer, and the horny layer which constitutes the nail proper.

The *nail bed* is the tissue covered by the nail. The posterior end of this is the *matrix* from which the nail grows. The exposed portion of the nail is termed the *body*. The posterior portion imbedded in the groove is the *root*. The *nail groove* is the groove extending around the proximal portion of the nail. From this springs the *nail fold*. The thin skin that often becomes adherent to the nail is called the *nail skin* or *eponychium*. The whitish crescent on the nail is the *lunula*, and is due to a lessened translucency of that portion. Accidental white spots on the nail are due to the presence of air between the lamellæ.

SYMPTOMATOLOGY.

A. OBJECTIVE SYMPTOMS.

Lesions upon the skin may be *primary* or *secondary*. The primary lesions constitute the initial manifestations upon the skin. The secondary lesions result from either natural or accidental modification of the primary lesions.

The primary lesions consist of macules, papules, vesicles, blebs, pustules, tubercles, wheals, and tumors.

Maculæ (macules) are discolored patches of skin of variable shape and size, without elevation or depression.

Papulæ (papules) are circumscribed solid elevations of the skin, varying in size from a pin-head to a pea.

Vesiculæ (vesicles) are pin-head- to pea-sized circum-

scribed elevations of the epidermis, containing clear or opaque fluid.

Bullæ (blebs) are round or irregularly shaped pea- to egg-sized elevations of the epidermis containing clear or opaque fluid.

Pustulæ (pustules) are circumscribed flat or acuminate elevations of the epidermis containing pus.

Pomphi (wheals) are edematous circumscribed irregular pinkish elevations of the skin, transitory in character.

Tubercula (tubercles) are circumscribed, solid, deep-seated elevations of the skin attaining or surpassing the size of a pea.

Tumores (tumors) are variously sized and shaped prominences, having their seat in the corium or subcutaneous tissue.

The secondary lesions comprise scales, crusts, excoriations, fissures, ulcers, scars, and stains.

Squamæ (scales) are dry epidermal exfoliations shed from the surface of the skin.

Crustæ (crusts) are brownish or yellowish masses of dried exudation.

Excoriations (excoriations) are epidermal denudations, usually the result of local traumatism.

Rhagades (fissures) are linear cracks or wounds in the epidermis or corium due to disease or injury.

Ulceræ (ulcers) are round or irregular losses of tissue involving the skin and subcutaneous tissue.

Cicatrices (scars) are connective-tissue new formations, occupying the region of former losses of tissue.

Pigmentationes (stains) are discolorations of the skin left after the disappearance of cutaneous lesions.

B. SUBJECTIVE SYMPTOMS.

Among the subjective phenomena occurring in skin diseases may be mentioned, sense of heat, burning, itching, smarting, tingling and pain. These are present in the different dermatoses in varying degrees of intensity.

CLASSIFICATION.

Duhring's classification is the one that has been followed in this book. It is as follows :

CLASS I.—ANÆMIÆ—ANEMIAS.

[*Transient or Persistent, General or Local.*]

CLASS II.—HYPERÆMIÆ—CONGESTIONS.

[*Process Congestive, Diffuse or Circumscribed, chiefly Superficial.*]

		<i>Predominant Lesions.</i>
ERYTHEMA HYPERÆMI-	Active.	
CUM. LIVEDO, CYANOSIS.	Passive.	Erythematous.

CLASS III.—EXSUDATIONES—INFLAMMATIONS.

[*Process Inflammatory, Diffuse or Circumscribed, Superficial or Deep seated.*]

		<i>Predominant Lesions.</i>
ERYTHEMA EXSUDATIVUM.		
ERYTHEMA PERNIO.		
ERYTHEMA EXSUDATIVUM MULTIFORME.		
ERYTHEMA NODOSUM.		
PELLAGRA, ACRODYNIA.		
URTICARIA.		
URTICARIA PIGMENTOSA.		
ŒDEMA.		

Predominant Lesions.

EZEMA.	} Erythematous, Papular, Vesicular, Pustular, Squamou, or Multi- form.
IMPELIGO.	
IMPETIGO HERPETIFORMIS.	
ECTHYMA.	} Pustular.
DERMATITIS HERPETIFORMIS.	
PEMPHIGUS.	
POMPHOLYX.	} Vesicular, Bullous, or Pustular.
HERPES SIMPLEX.	
HERPES ZOSTER.	
LICHEN.	} Papular.
PRURIGO.	
ACNE.	} Papular, Tubercular, or Pustular, involving Se- baceous Glands or Follicles.
SYCOSIS.	
PSORIASIS.	} Erythematous.
PITYRIASIS RUBRA FOLLICULARIS.	
PITYRIASIS RUBRA.	
DERMATITIS EXFOLIATIVA.	
PITYRIASIS ROSEA.	} Erythematous, Edema- tous.
ERYSIPelas.	
MORBILLI.	
RUBELLA.	} Erythematous, Maculo- papular.
SCARLATINA.	
VARIOLA.	} Vesicular, Pustular.
VACCINA.	
VARICELLA.	
DERMATITIS MEDICA- MENTOSA.	} Due to Drugs, Poisons, Calo- ric, Trauma- tism, etc.
DERMATITIS VENENA- TA.	
DERMATITIS CALORICA.	
DERMATITIS TRAUMAT- ICA.	
DERMATITIS NEURO- PATHICA.	Varied, Multiform, Su- perficial or Deep- seated.

		<i>Predominant Lesions.</i>
GANGRÆNA.		
FURUNCULUS.		
CARBUNCULUS.		
EQUINIA (GLANDERS).		
ANTHRAX (PUSTULA MALIGNA).		
TINEA TRICHOPHYTINA (TINEA CIRCINATA, TINEA TONSURANS, TINEA SYCOSIS).		
TINEA FAVOSA.		
TINEA VERSICOLOR,		
TINEA ERYTHRASMA,		
TINEA IMBRICATA.		
ACTINOMYCOSIS, MYCETOMA.		
PEDICULOSIS.		
SCABIES.		
DRACUNCULOSIS.		
ONYCHIA.		

Due to Phyto-parasites.

Due to Zoo-parasites.

Involving nail.

CLASS IV.—HÆMORRHAGIÆ—HEMORRHAGES.

[*Process Hemorrhagic, Diffuse or Circumscribed, Superficial or Deep-seated.*]

Structure chiefly involved.

PURPURA.

} Corium, Connective Tissue.

CLASS V.—HYPERTROPHIÆ—HYPERTROPHIES.

[*Process Hypertrophic, Formative, Diffuse or Circumscribed, Superficial or Deep-seated.*]

Structure chiefly involved.

LENTIGO.
CHLOASMA.
NÆVUS PIGMENTOSUS.

} Pigment.

	<i>Structure chiefly involved.</i>
CALLOSITAS.	
CLAVUS.	
ICHTHYOSIS.	
VERRUCA.	
MOLLUSCUM EPITHELI-	
ALE.	
CORNU.	
COMEDO.	
MILIA.	
CYSTIS SEBACEA.	
KERATOSIS PILARIS.	
KERATOSIS FOLLICU-	
LARIS.	
HYPERTRICHOSIS.	
NEVUS PILOSUS.	
ONYCHAUXIS.	
ELEPHANTIASIS.	
	Epidermis.
	Follicles, Sebaceous Glands.
	Hair.
	Nail.
	Corium, Connective Tissue.

CLASS VI.—ATROPHIÆ—ATROPHIES.

[*Process Atrophic, Retrogressive, Diffuse or Circumscribed, Superficial or Deep-seated.*]

	<i>Structure chiefly involved.</i>
ALBINISMUS.	
VITILIGO.	
ATROPHIA CUTIS PRO	
PRIA.	
XERODERMA PIGMEN-	
TOSUM.	
STRIÆ ET MACULÆ	
ATROPHICÆ.	
MORPHÉA.	
SCLERODERMA.	
ATROPHIA PILORUM	
PROPRIA, TRICHO-	
RHENIS.	
ALOPECIA.	
CANTITIES.	
ONYCHATROPHIA, LEU-	
CONYCHIA.	
	Pigment.
	Corium.
	Hair.
	Nail.

CLASS VII.—NEOPLASMATA—NEW FORMATIONS.

[*Process Neoplastic, Benign or Malignant, Diffuse or Circumscribed, chiefly Deep-seated.*]

Structure chiefly involved.

FIBROMA.	Corium, Connective Tissue.	Benign.	
NEUROMA.			
CICATRIX.			
KELOID.			
XANTHOMA.			
MYOMA.	Muscle.	Benign.	
ANGIOMA, NÆVUS VASCULOSUS, TELANGIECTASIS.	Blood-vessels.		
LYMPIANGIOMA.	Lymph-vessels.		
ADENOMA.	Glands.	Malignant.	
TUBERCULOSIS, SCROFOLOSIS, LUPUS VULGARIS.	Corium, Connective Tissue.		
LUPUS ERYTHEMATOSUS.			
RHINOSCLEROMA.			
SYPHILIS.			
FRAMBESIA (YAWS), VERRUGA PERUANA.			
LEPRA.			
CARCINOMA, DERMATITIS PAPILLARIS MALIGNA (PAGET'S DISEASE).			
SARCOMA.			
GRANULOMA FUNGOIDES.			

CLASS VIII.—ANOMALIAE SECRETIONIS GLANDULARUM—ANOMALIES OF SECRETION OF THE GLANDS.

[*Glands Involved Functionally.*]

A. GLANDULARUM SUDORIPARARUM—SWEAT GLANDS.

	<i>Predominant Process.</i>
HYPERIDROSIS.	
BROMIDROSIS.	
CHROMIDROSIS.	
HEMATIDROSIS.	
URIDROSIS.	
ANIDROSIS.	
SUDAMEN.	
HIDROCYSTOMA.	
MILIARIA.	

Disordered Secretion without Structural Change.

Disordered Secretion with Structural Change.

B. GLANDULARUM SEBACEARUM—SEBACEOUS GLANDS.

SEBORRHEA.	

Increased or Altered Secretion.

CLASS IX.—NEUROSES—NEUROSES.

[*Sensory Diseases, Functional, without Primary Lesions.*]

	<i>Chief Symptoms.</i>
HYPERESTHESIA.	
DERMATALGIA.	
PRURITUS.	
ANÆSTHESIA.	

Increased or Painful Sensation.

Itching.

Decreased Sensation.

CLASS I.—ANÆMIÆ—ANEMIAS.

Anemia of the skin is characterized by a reduction in the quantity or a change in the quality of the blood in the integument. It may be transient or persistent.

Transient anemia occurs after hemorrhages, during certain nervous states such as fear, anger, and in shock, fainting, etc.

Persistent anemia occurs in connection with the various essential anemias and cachexias. It occurs, moreover, in morphea, scleroderma, and alopecia areata as a result of trophic disturbances.

Local anemias from faulty innervation and the chronic anemias may lead to the development of seborrhea, comedo, acne, and acne rosacea.

CLASS II.—HYPERÆMIÆ— HYPEREMIAS.

Hyperemias, or congestions, are characterized by an over-filled state of the blood-vessels of the integument, unattended by inflammation. Hyperemia may be *active* or *passive*. Each form may be further subdivided into idiopathic and symptomatic hyperemia.

Idiopathic active hyperemias are local congestions due to the action of irritants, such as a mustard plaster.

Symptomatic active hyperemias are due to visceral or nervous disturbances. Flushing and blushing are familiar examples of this form.

Idiopathic passive hyperemias are characterized by blueness of the skin, or *livedo*. They may be caused by exposure to cold or heat, chemic substances, continued pressure, contusions, and circulatory obstruction resulting from bandages, ligatures, articles of dress, etc.

Symptomatic passive hyperemia results from some general disturbance affecting the cardiac, circulatory, or respiratory system. It is characterized by blueness of the skin, to which the term *cyanosis* has been applied.

ERYTHEMA HYPERÆMICUM.

Derivation.—*'Eρόθημα*, a blush.

Synonym.—Erythema simplex.

Definition.—Erythema hyperæmicum is a congestive disorder of the skin, characterized by non-elevated, variously sized and shaped patches of redness.

Symptoms.—Redness is the essential characteristic of the disease. It may be a bright or a dull red, but always disappears upon pressure. Infiltration and elevation are absent. Mild burning and itching are usually present.

Etiology.—Erythema may be due to external or local causes and internal causes. When not arising from local causes, it is due to a toxemia of one character or another. Local causes are heat, cold, traumatism, poisons, etc.

Erythema caloricum is due to exposure to extremely high or low temperatures.

Erythema solare (sunburn) is due to exposure to the solar rays.

Erythema traumaticum is due to injury.

Erythema venenatum is due to exposure to poisonous plants.

The internal, or *toxemic* erythema are exemplified in the stomach rashes of children, in intestinal auto-intoxication, after the use of the various antitoxins, drugs, etc.

Treatment.—If the erythema is due to a toxemia, it is evident that treatment must be directed toward this condition.

A saline purge will immediately relieve an erythema due to the absorption of ptomaines from the intestinal tract.

Stomach rashes in children will nearly always succumb to fractional doses of calomel.

The local treatment consists of the use of dusting powders and cooling lotions. The following may be employed :

R	Acidi carbolici,	m _{xxx}
	Acidi borici,	3j
	Glycerini,	f ₃ ij
	Aque, q. s. ad	f ₃ vj.

ERYTHEMA INTERTRIGO.

Erythema intertrigo (*chafing*) is a form of traumatic erythema occurring chiefly in those regions where skin surfaces are in apposition, such as the genitals, flexures of joints, neck, etc. It is common in children and fat individuals. Moist diapers and the contact of intestinal discharges are often causative. The condition may remain as an erythema or may develop into a dermatitis or an eczema. It is then characterized by redness, excoriation, and a mucoid discharge. There is usually a feeling of heat and soreness.

Treatment.—When the condition remains as a true erythema, dusting powders suffice. The following is a useful combination :

If an eczema or a dermatitis supervene, the condition should be treated according to the principles laid down in the treatment of those affections.

CLASS III.—EXSUDATIONES— INFLAMMATIONS.

ERYTHEMA EXSUDATIVUM.

This group comprises a number of diseases characterized by erythematous inflammation. They are in addition polymorphous. Erythema hyperæmicum is a congestive disease; erythema exsudativum is inflammatory. Under the latter head are included: Erythema multiforme, erythema nodosum, erythema scarlatinoides, the acute exanthematous eruptions, the erythema occurring in Bright's disease, septicemia, etc.

ERYTHEMA MULTIFORME.

Synonym.—Erythema exsudativum multiforme.

Definition.—Erythema multiforme is an inflammatory disease, characterized by variously sized and shaped patches of erythema, papules, vesicles, and blebs, running an acute course, and accompanied, as a rule, by constitutional disturbance.

Symptoms.—The disease is usually preceded or accompanied by febrile disturbance, malaise, rheumatoid pains, etc. The eruption, which comes out more or less suddenly, may consist of macules, maculo-papules, vesicles, and blebs, one type of lesion, as a rule, predominating. After remaining stationary for some days, the eruption gradually disappears.



FIG. 9.—CIRCINATE LESIONS OF THE MACULO-PAPULAR TYPE OF ERYTHEMA MULTIFORME.

Any part of the body may be involved, although the disease exhibits a marked predilection for the backs of the hands and feet, and not infrequently the face and neck. Itching and burning, when present, are usually mild. The lesions are at first bright or dusky red, later becoming purplish or bluish.

When the patch is circular with peripheral spreading and central clearing up, it is called *erythema circinatum*, or *ery-*

thema annulare. Concentric rings of variegated colors are termed *erythema iris*, and when the rings are made up of vesicles, *herpes iris*. The fusion of circular patches often produces gyrate or festooned configurations, *erythema gyratum et figuratum*. *Erythema papulosum*, characterized by discrete or aggregated pea- to bean-sized, reddish or violaceous maculo-papules or papules, is the commonest expression of the disease. *Erythema vesiculosum* and *erythema bullosum* are characterized respectively by vesicles and blebs.

The eruption comes out in crops and lasts from one to four weeks. In some cases there is a distinct tendency to recurrence.

Etiology.—The disease occurs most frequently in youth and adolescence. Meteorologic conditions, particularly humidity, are looked upon as causative. Most cases are observed in spring and autumn. Duhring looks upon erythema multiforme as a general disease of infectious or nervous origin, and considers the skin manifestations merely conspicuous symptoms. Upon this point there is considerable divergence of opinion.

Pathology.—There is dilatation of the papillary and subpapillary blood-vessels, with serous and sometimes moderate cellular exudation into the tissues. The affection is an angioneurosis.

Diagnosis.—The distinguishing features of this disease are the distribution, peculiar coloration and multiformity of the lesions, the acute course, the spontaneous involution of the eruption, and the associated general symptoms.

Prognosis.—Good. The tendency of some cases to recur should be remembered.

Treatment.—Quinin is recommended in idiopathic cases. Symptomatic eruptions must be treated according to the indi-

vidual indications. The salines are to be employed when constipation exists.

Locally, soothing lotions, such as the following, may be used :

R Acidi carbolici,	.....	.....	m _{xxx}
Acidi borici,	.....	.....	5j
Glycerini,	.....	.....	f ₃ ij
Aquæ,	.....	.....	f ₃ vj.

ERYTHEMA SCARLATINOIDES.

Definition.—Scarlatiniform erythema is a non-contagious eruption resembling true scarlatina in its cutaneous manifestations, but running a quite different course.

Symptoms.—The condition comes on suddenly, and is usually attended with malaise, chill, and a temperature varying from 100° to 103° F. The eruption is either punctiform or diffuse, and may begin upon any portion of the body. It may be quite sharply defined. The face is usually exempt. Desquamation occurs about the third or fourth day, and may be either furfuraceous or lamellar. At times a glove-like cast of the hand is exfoliated. The hair and nails are occasionally shed. After a duration of from one to six days the eruption disappears. There is a marked tendency to recurrence.

Etiology.—Obscure. Idiosyncrasy plays a most important rôle. Apt to supervene during the course of other diseases, chief among which may be mentioned rheumatism, pyemia, septicemia, malaria, peritonitis, uremia, ptomain poisoning, small-pox, typhoid fever, diphtheria, etc. The affection is less common since the introduction of antisepsis. Eruptions indistinguishable from scarlatiniform erythema

ollow at times the ingestion of drugs, particularly mercury, quinin, salicylates, opium, copaiba, belladonna, etc.

Diagnosis.—It is extremely important to differentiate his disease from scarlatina.

SCARLATINIFORM ERYTHEMA.

1. Mild constitutional disturbance.
2. Fauces often red.
3. Strawberry tongue absent.
4. Eruption often not general.
5. Borders sometimes defined.
6. Desquamation about fourth day.
7. Non-contagious.

SCARLATINA.

1. Severe constitutional disturbance.
2. Fauces red and tonsils swollen.
3. Characteristic strawberry tongue.
4. Eruption general.
5. Eruption not defined.
6. Desquamation about tenth day.
7. Often, history of contagion.

Prognosis.—Favorable. Recurrences not infrequent.

Treatment.—For the eruption, simple dusting powders or starch or bran baths may be used. The underlying condition must be ascertained and treated. A saline purge is usually indicated at the outset.

ERYTHEMA NODOSUM.

Synonym.—Dermatitis contusiformis.

Definition.—Erythema nodosum is an acute inflammatory disease of the skin, characterized by the formation of roundish or oval node-like swellings.

Symptoms.—The disease is usually ushered in with fever, articular pains, malaise, and coated tongue. Soon roundish or oval, node-like swellings, varying in size from a hazel-nut to an egg, develop over the region of the tibiae. In some cases the forearms, trunk, and face are involved. The nodes are rosy red in color, tense and shining like erysipelas, and

exquisitely tender to the touch. At first hard, they later soften, but never suppurate. Their duration is from a week to ten days, during which time they undergo all the color gradations observed in common contusions. In number they vary from about five to twenty. Erythema nodosum is frequently associated with other forms of erythema multiforme.

Etiology.—The affection is one of childhood and adolescence. It is distinctly rare after the age of twenty. It is met with twice as frequently in girls as in boys. Rheumatism, gastro-intestinal disorders, and general nutritive disturbances are not infrequently associated. The disease is probably closely allied to, and perhaps a form of, erythema multiforme.

Pathology.—The nodes show serous exudation throughout the entire cutis and even the subcutaneous tissue. There is dilatation of the lymph-spaces and some cell infiltration. Blood stains from hemorrhages are present.

Diagnosis.—The distribution, tenderness, symmetry, course, and color changes of the lesions enable one to differentiate the affection from bruise, abscess, gumma, and erythema induratum.

Prognosis.—Favorable, recovery ensuing in from one to three weeks.

Treatment.—Regulation of the bowels by salines. Internally, quinin or salicylate of soda. Locally, hot lead-water and laudanum, rest, and elevation of the limbs.

ERYTHEMA INDURATUM.

Synonym.—*Erythème induré des scrofuleux* (Bazin).

Definition.—Erythema induratum is an inflammatory affection occurring in scrofulous individuals, and character-

ized by circumscribed infiltrations of the skin ending either in absorption or necrosis.

Symptoms.—Strumous girls and young women are most liable to it. It may, however, occur in boys, and occasionally in elderly subjects. It is most frequent in winter and attacks individuals who suffer from cold hands and feet. Over-work and prolonged standing seem to be etiologic factors. The lesions consist of ill-defined, finger-nail sized or larger, bright-red, infiltrated patches, involving with predilection the calves of the legs. As a rule, but one or two plaques are present. Pain and tenderness are generally absent, but may be marked. The infiltration may gradually be absorbed or may slough, leaving an indolent ulcer. The affection is rare.

Diagnosis.—The absence of systemic disturbance and tenderness, the long duration, the relapses, and the paucity of lesions distinguish this affection from erythema nodosum. The subjects usually present other signs of the tuberculous diathesis.

Prognosis.—The affection may persist for a long time. Even after apparent cure, relapses are prone to occur.

Treatment.—The treatment leaves much to be desired. Tonics, good food, and prolonged rest, with elevation of the legs, are the chief therapeutic measures.

PELLAGRA.

Derivation.—*Pellis* (L.) skin; *ἄγρα* (Gr.) rough.

Definition.—An endemic tropho-neurotic disease of toxic origin, produced by diseased maize and affecting the cerebro-spinal, digestive, and cutaneous systems (Crocker).

Symptomatology.—The constitutional symptoms are

those of progressive physical and mental debility. The eruption consists of a bright, dark, or livid erythema, which affects chiefly the exposed parts, such as the face, neck, and hands. The skin is swollen and the seat of burning and itching. The skin manifestations present three stages: (1) Congestion; (2) thickening and pigmentation; (3) atrophic thinning.

The disease tends to disappear in the winter and return in the spring.

Etiology.—The affection is due to toxins developed in fermented maize. It is a disease of the poor peasantry of certain districts, particularly of Italy.

Prognosis.—In very mild cases patients may recover. Most cases grow progressively worse and die.

Treatment.—Nutritious food and good hygiene. Arsenic.

ACRODYNIA.

Synonym.—Epidemic erythema.

Definition.—Acrodynia is an acute epidemic disease characterized by an erythematous eruption, thickening, desquamation and pigmentation of the skin, and disorders of the nervous system.

Symptoms.—The salient features of the affection are: Gastro-intestinal irritation, conjunctival injection, edema of the face, erythematous eruption upon the hands and feet, thickening, desquamation and pigmentation of the skin, and sensory disturbances (pain, hyperesthesia, anesthesia, etc.).

Etiology.—The disease is probably caused by the action of some toxic substance upon the central nervous system. It is somewhat related to pellagra.

Prognosis.—Favorable, most cases recovering in a few weeks to a few months.

Treatment.—To be based upon general principles. Brocq advises counter-irritation to the spine.

URTICARIA.

Derivation.—*Urtica* (L.), a nettle.

Synonyms.—Hives. Nettle-rash.

Definition.—Urticaria is an inflammatory affection of the skin, characterized by the formation of evanescent whitish and pinkish elevations attended by intense itching.

Symptoms.—The eruption appears suddenly, manifesting itself as firm, circumscribed, whitish or pinkish elevations (wheals, pomphi), with reddish areolæ. The wheals last from a few minutes to several hours, disappear, and are succeeded by others. They are asymmetric, though usually bilateral, of pea- or bean-size, and irregular in shape, often, however, being linear. They may involve any portion of the cutaneous surface, or even the mucous membranes. When the pharynx or larynx is involved, alarming suffocative attacks may occur.

The itching in urticaria is intense, the relief produced by scratching being purchased at the cost of the excitation of new lesions. The skin is markedly sensitive to all sorts of irritation, and responds by the production of wheals. The artificial production of wheals gives rise to the form termed *urticaria factitia*. In some urticarial subjects one can inscribe a name upon the skin with a pointed instrument, and in a few minutes observe the letters stand out in wheals as if embossed.

In children urticaria is apt to take the papular form, *urticaria papulosa* (*lichen urticatus*). In such cases there are actual inflammatory papules present, with or without the presence of wheals. The summits of the papules are apt to be excoriated on account of the scratching prompted by the intolerable itching.

In some individuals wheals attain the size of an egg or even larger. This form is called *urticaria tuberosa* or *urticaria gigans* (giant urticaria).

Hemorrhage into the wheal occurs occasionally, giving rise to the form known as *urticaria haemorrhagica*.

At times the upper layers of the wheal are raised into a bleb by the subjacent serum: this type is designated *urticaria bullosa*.

Urticaria, as a rule, runs an acute course, subsiding in a few days. In exceptional instances, however, it may become chronic, wheals appearing, disappearing, and reappearing, the process extending over a period of months or even years.

Etiology.—The great majority of cases of acute urticaria are produced through the alimentary tract. Substances taken into the stomach may cause urticaria, either by a mechanical irritation of the stomach or bowel, or by producing a toxemia. Intestinal parasites and undigested aliment act by mechanical irritation. The substances capable of producing toxemia are almost numberless. They may be primarily toxic or may only develop their toxicity through putrefactive changes while in the bowel. Again, a large number of substances, both foods and drugs, perfectly innocuous to the ordinary individual, act, on account of idiosyncrasy, as poisons to others. The following articles of food are particularly apt to produce hives: Lobsters, crabs, mussels, cheese, sausage, pork, nuts, strawberries, etc.

The following drugs are prone to produce urticarial eruptions: Quinin, copaiba, cubeb, salicylic acid, morphin, turpentine, chloral, etc. Urticaria may be produced reflexly also by irritation of viscera other than the alimentary tract. Thus, irritation of the uterus and adnexa may act as an etiologic factor. Rupture or puncture of hydatid cysts or puncture of pleural effusions may be followed by hives. Again, the disease may be produced by direct local irritation, such as the sting of the nettle, the bite of jelly-fish, mosquito, wasp, etc.

Pathology.—The wheal is produced as a result of direct or reflex disturbance of the vasomotor apparatus. The lesion consists of a circumscribed edema of the cutis. A momentary spasm of the cutaneous vessels is followed by a dilatation, with exudation of serum and some leukocytes. At the summit of the lesion the effusion is so great as to produce a pressure anemia, hence the whitish coloration. The peripheral vessels are engorged, hence the reddish areola.

Diagnosis.—The characteristic features of urticaria are the presence of wheals, their rapid evolution and great evanescence, and the intense itching.

Prognosis.—Acute cases get well in a few days. Chronic cases may persist for a long time and exhaust the entire therapeutic armamentarium of the physician.

Treatment.—In severe acute cases seen early, an emetic should be administered to get rid of the offending substance. Later, magnesium sulphate is to be employed until free catharsis is produced. In subacute cases, salol or phenacetin, in five- to ten-grain doses, after meals, may be used with good results. In chronic cases most earnest efforts should be directed toward the discovery of the cause. The patient's dietary must be the subject of the most careful study. Every

detail of occupation, mode of living and of habits must be scrutinized. The most careful examination, however, will, in some cases, fail to disclose any discoverable cause. Most cases will be found to be due to gastro-intestinal disturbances. In such cases the most simple diet should be prescribed. In obstinate cases one will do well to restrict the patient for a few weeks to a milk-diet.

In obscure cases some of the following remedies may be tried : Atropin by mouth or hypodermatically, antipyrin or phenacetin, quinin in full doses, sulphurous acid in dram doses, long-continued course of arsenic in small doses, bromid of potassium, pilocarpin, etc.

Local treatment is necessary to give relief from the harassing itching. The best antipruritic lotions are : Carbolic acid, $\frac{3}{4}$ -iij to the pint ; menthol, gr. v-xv to the ounce ; liq. carbonis detergens, $\frac{3}{4}$ iij-iij to water $\frac{3}{4}$ vijj ; saturated solution of benzoic acid ; alkaline baths (one-quarter pound of washing soda to twenty gallons of water), etc.

URTICARIA PIGMENTOSA.

Synonym.—Xanthelasmoidæa.

Definition.—Urticaria pigmentosa is an inflammatory affection of the skin, beginning in the first six months of infancy, and characterized by buff-colored, wheal-like nodules, with or without itching.

Symptoms.—The eruption is most abundant upon the neck and trunk. It consists of yellowish-red, split-pea-sized nodules or wheals with pinkish areolæ. The nodules later become yellow, and may remain stationary for months. Some undergo involution, leaving brownish stains after them.

Itching is often severe, but may be moderate or entirely absent. The disease is very rare.

Prognosis.—The affection usually gets well at or before puberty.

Treatment.—Locally, antipruritic applications. Internal treatment to be based upon general indications.

ANGIONEUROTIC EDEMA.

Synonyms.—Acute circumscribed edema, Quincke's disease, giant swelling.

Definition.—A neurosis, characterized by the acute appearance of circumscribed cutaneous swellings, especially of the face and extremities, which tend, after a variable period of existence, to disappear rapidly, without leaving any secondary changes in the skin (Elliot). It may also affect the mucous membranes, possibly even of the stomach and bowels.

The disease is probably a vasomotor neurosis, closely allied to urticaria.

Symptoms.—Sudden onset, with or without malaise and depression. Nose, lips, eyelids or extremities may become tremendously swollen. Burning and itching usually not present.

Prognosis.—Guarded. Recurrences frequent.

Treatment.—Based upon general principles.

ECZEMA.

Derivation.—*Exzēw*, to boil over.

Synonyms.—Tetter, salt rheum, etc.

Definition.—An acute, subacute or chronic, non-con-

tagious, inflammatory disease of the skin, characterized primarily by erythema, vesicles, papules or pustules, and secondarily by scales and crusts, and accompanied by itching and burning.

Eczema constitutes about thirty per cent. of all skin diseases. It is met with at all ages and in all conditions of life. It may therefore be said to be the most important of all dermatoses.

Symptoms.—There are four elementary types of eczema : *eczema erythematosum*, *eczema papulosum*, *eczema vesiculosum*, and *eczema pustulosum*. These may remain as such throughout their entire course, or may merely represent stages in the development of an *eczema rubrum* or *eczema squamosum*.

ECZEMA ERYTHEMATOSUM.

This variety of eczema is encountered most frequently upon the face and the genitalia, but may occur upon any portion of the cutaneous surface. It begins as vaguely defined bright- or dull-red spots, which soon coalesce and form diffuse areas. The skin is roughened and slightly infiltrated. When the region about the eyes is involved there is marked edema, which results in an entire closing of the lids. The eruption is accompanied by considerable heat and itching. Convalescence is indicated by a fading of the color, by a branny desquamation, and the occurrence of islets of sound skin. This form of eczema usually runs a chronic course. It may remain erythematous or develop into a squamous eczema, or into eczema rubrum.

ECZEMA PAPULOSUM.

Papular eczema involves with predilection the arms and legs. It is characterized by pin-head-sized, round or acumi-

nate, reddish elevations, either discrete or closely aggregated. They are often surmounted by minute vesicles. The papules are intensely itchy—a fact which is evidenced by their abraded summits and by the scratch-marks. The eruption tends to relapse, and is often obstinately refractory to treatment.

ECZEMA VESICULOSUM.

The onset of a vesicular eczema is heralded by tingling and a feeling of heat. Soon there develop upon an erythematous and swollen base numerous pin-head-sized vesicles, which rapidly become confluent and rupture, permitting the escape of a viscid and sticky serum. The drying of this exudation produces yellow, gummy crusts. The rupture of the vesicles is followed by an abatement of the subjective phenomena. Beneath the crusts the serous exudation continues. The body-linen is stained and stiffened by this constant oozing or weeping.

The course is chronic, with tendency to recurrence. Convalescence begins with a cessation of the serous discharge.

The eruption is common upon the faces of infants, in which locality it has been designated *milk crust* by the older writers.

Vesicular eczema is very apt to terminate in an eczema rubrum.

ECZEMA PUSTULOSUM (*Eczema Impetiginosum*).

Pustular eczema may begin as such or may develop from the vesicular variety. It occurs most commonly upon the face and scalp of strumous and poorly nourished children. Rupture of the pustules is followed by the formation of profuse



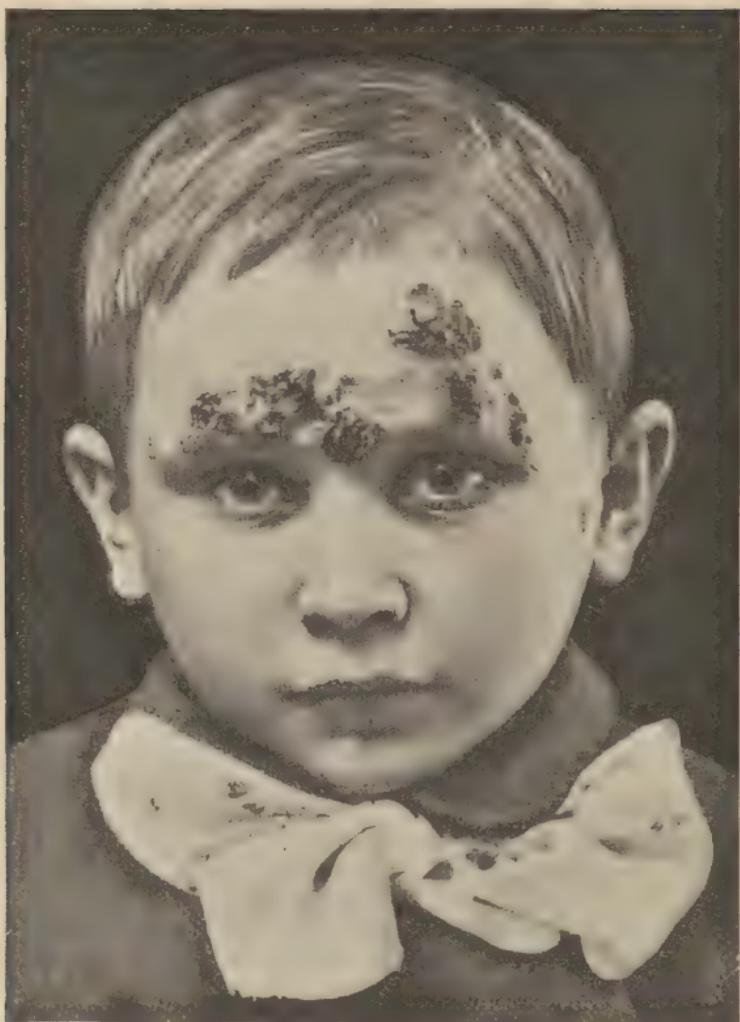

FIG. 10.—ECZEMA PUSTULOSUM.

yellowish, brownish or greenish crusts. The itching is less than in the other forms of eczema.

ECZEMA RUBRUM.

Eczema rubrum represents a later stage of one of the elementary varieties of eczema. It is characterized by

redness, swelling, infiltration and moisture, and is usually attended with much burning. The epithelial covering of the cuticle is lost. Profuse crusting results from the drying of the exudation. When it presents a raw, weeping surface it is designated *eczema madidans*. It is most frequently situated upon the legs of adults and the faces of infants.

ECZEMA SQUAMOSUM.

This is the terminal stage of the above-mentioned types of eczema. In it a regeneration of the corneous layer of the epidermis takes place. It is characterized by redness, infiltration and desquamation. It is often associated with the erythematous variety. In the neighborhood of joints the thickened skin is apt to become fissured. Some writers include under the name of squamous eczema the horny, hard and infiltrated variety.

Other secondary varieties of eczema are:

ECZEMA FISSUM.

Characterized by the occurrence of fissures or cracks during the course of an erythematous or squamous eczema: Usually seated upon the face and hands. Aggravated in cold weather. *Chapping* is a familiar example of a mild form of this affection.

ECZEMA SCLEROSUM.

Characterized by a leathery infiltration, sometimes board-like in character. This is the most chronic and least inflammatory variety of eczema.

ECZEMA VERRUCOSUM.

Characterized by warty excrescences upon an eczematous

surface, due to hypertrophy of the papillæ. Often there is a foul-smelling discharge.

ECZEMA PAPILLOMATOSUM.

Characterized by a papillary hypertrophy greater in degree than the verrucose variety.

Eczema is also designated as *acute* and *chronic*. These terms refer not only to duration, but also to the intensity of the inflammatory process. An eczema may last a long time and yet be acute in character. Infiltration is the chief characteristic of a chronic eczema.

Etiology.—The causes of eczema are both *internal* and *external*. *Internal* causes include in their category: Disorders of the alimentary canal (dyspepsia, constipation, intestinal auto-infection, etc.), functional and organic nerve affections, general debility, rheumatism, uric-acid diathesis, Bright's disease, diabetes, affections of the uterus and appendages, dentition and scrofula. These may at times act as predisposing causes, at other times as exciting causes.

The number of *external* causes is legion. They may be classified as follows:

1. Chemic irritants—acids, strong soaps (containing excess of alkali), dye-stuffs, etc.
2. Thermal irritants—solar or artificial heat, cold (particularly when associated with wet), etc.
3. Mechanical irritants—friction of skin surfaces or of clothes, pressure, animal parasites, scratching, etc. In a pre-disposed individual, the application of any of the above irritants may be sufficient to call forth an eczema.

Pathology.—The blood-vessels are markedly dilated, and there is a fluid and cellular exudation into the tissues. The papillary layer of the corium is swollen and the seat of a

round-cell infiltration. When vesicles are formed, the cells of the rete are flattened as a result of pressure; the roof of the vesicle is formed by the corneous layer of the epidermis. In chronic eczema the cell infiltration extends deep into the

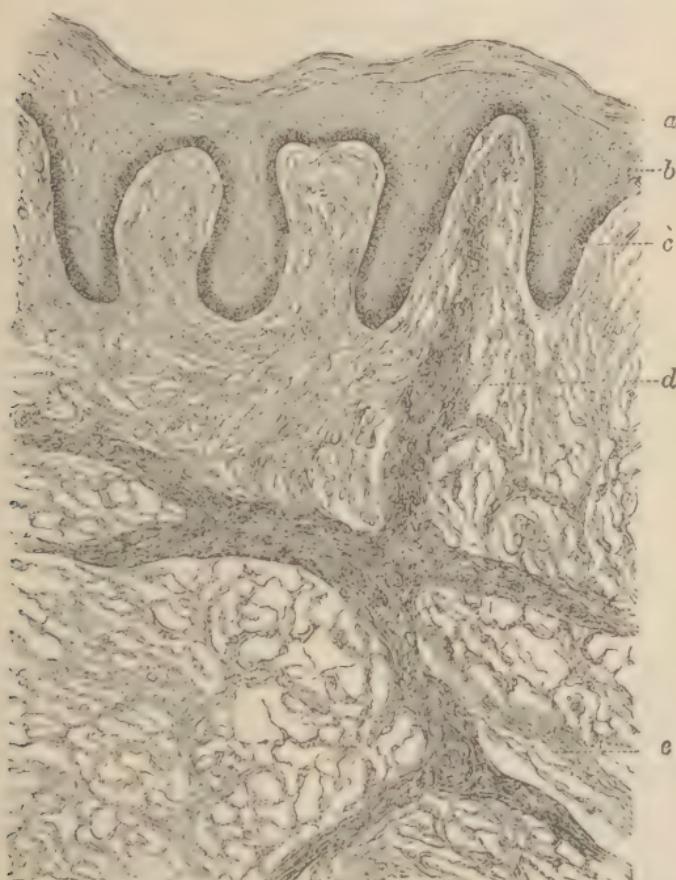

FIG. II.—SECTION OF SKIN FROM CHRONIC ECZEMA.—(After Neumann.)
a. Epidermis. b. Rete Malpighii. c. Pigmented cells and enlarged papillæ.
d. Cellular hyperplasia around blood-vessels. e. Diffuse cell infiltration.

corium, almost to the subcutaneous tissue, and the papillæ become hypertrophied.

Diagnosis.—The diagnosis of eczema is, as a rule, easy,

although it may at times present difficulties. The most distinctive features of eczema are:

1. Serous exudation (present only in the moist varieties).
2. The gradual merging of the patches into the surrounding healthy skin.
3. Polymorphism of the lesions.
4. The symmetry of the eruption.
5. The marked subjective phenomena.

Vesicular eczema may be confounded with *scabies* and *herpes zoster*.

SCABIES.

1. Characteristic distribution : webs of fingers, flexor surface of arms, axillary folds, nipples, umbilicus, penis, buttocks and inside of thighs and legs.
2. Presence of burrows.
3. Presence of itch-mite.
4. Itching much worse at night.
5. Communicable.
6. Except in children, face is exempt.
7. Treatment rapidly effective.
8. Other members of family often affected.

HERPES ZOSTER.

1. Special distribution — follows lines of nerves.
2. Eruption often preceded by intense neuralgic pain.
3. Vesicles arranged in separate groups.
4. Vesicles discrete and distinct.
5. Vesicles large and tense.

VESICULO-PUSTULAR ECZEMA.

1. No characteristic distribution.
2. Absence of burrows.
3. Absence of itch-mite.
4. Itching variable.
5. Not communicable.
6. Face frequently involved.
7. More refractory to treatment.
8. Not the case.

VESICULAR ECZEMA.

1. No special distribution.
2. Itching and burning attend outbreak of eruption.
3. No definite arrangement.
4. Generally confluent.
5. Vesicles small and flaccid.

6. Vesicles do not rupture spontaneously.	6. Vesicles tend to rupture.
7. Eruption unilateral.	7. Usually symmetric.
8. Severe shooting pains during course of affection.	8. Variable amount of itching and burning.
9. Tends toward spontaneous recovery.	9. Remains stationary or progresses.

Pustular eczema may be mistaken for impetigo contagiosa and sycosis.

IMPETIGO CONTAGIOSA.

1. Contagious; may occur in epidemics.
2. Begins as blebs or vesicles.
3. Lesions are discrete.
4. Lesions very superficial.
5. Surrounding skin not inflammatory.
6. Crusts flat and loosely attached—look as if “stuck on.”
7. Itching slight or absent.
8. Curable in one or two weeks.

SYCOSIS.

1. Confined to bearded region.
2. Begins in the hair-follicles.
3. Interfollicular skin free.
4. Slight itching or burning.
5. Tendency to recur after cured.

Eczema erythematosum may be mistaken for erysipelas.

ERYSIPelas.

1. Sudden onset with chill and marked constitutional symptoms.
2. Eruption sharply marginated.

PUSTULAR ECZEMA.

1. Not contagious.
2. Begins as pustules or vesicles.
3. Tend to form patches.
4. Lesions deeper.
5. Inflammatory areola.
6. Crusts profuse and firmly attached.
7. Itching more severe.
8. More refractory to treatment.

PUSTULAR ECZEMA.

1. Involves other portions of face.
2. Begins superficially. Involves hair-follicles secondarily.
3. Skin uniformly involved.
4. Itching more marked.
5. Usually remains well after cured.

ECZEMA ERYTHEMATOSUM.

1. No constitutional symptoms.
2. Fades into surrounding skin.

3. Glazed, shining surface; great edema.	3. Dull, scaly surface; slight infiltration.
4. Color violaceous.	4. Color bright or dull red.
5. Burning pain.	5. Itching more marked.
6. Occurrence of discrete vesicles or blebs.	6. Vesicles occur in patches if at all.
7. Progressive peripheral spreading.	7. Spreading irregular.
8. Runs an acute course.	8. Runs a chronic course.
9. Contagious.	9. Not contagious.

Eczema squamosum may be confounded with psoriasis and ringworm.

PSORIASIS.

1. Predilection for elbows, knees, and scalp.
2. Patches small, round and sharply marginated.
3. Scales abundant, firmly attached and mother-of-pearl in color.
4. Moisture never present.
5. Itching slight, often absent.
6. Disease often lasts throughout a lifetime.

TINEA CIRCINATA (RINGWORM).

1. Contagious.
2. Patches circular.
3. Patches marginated.
4. Patches ring-shaped; clear in center.
5. Eruption proceeds with uniform peripheral extension and central healing.
6. Trichophyton fungus in scales.

ECZEMA SQUAMOSUM.

1. No seat of predilection.
2. Patches large, irregular and ill-defined.
3. Scales scanty, loosely attached and grayish or yellowish in color.
4. Often history of antecedent moisture.
5. Itching marked.
6. More amenable to treatment.

ECZEMA SQUAMOSUM.

1. Non-contagious.
2. Patches irregular.
3. Patches ill-defined.
4. Patches not clear in center.
5. Irregular extension and healing.
6. Scales free from fungus.

Prognosis.—Eczema very often runs a chronic course. If untreated it may continue indefinitely. Nearly all cases will yield, however, to judicious and persevering treatment. Factors influencing the prognosis are:

- (a) Type of the disease.
- (b) Duration and extent of the eruption.
- (c) History of previous attacks.
- (d) Removability of the cause or causes.
- (e) Ability of the patient to properly care for himself.

Treatment.—The treatment of eczema is both internal and external. Unfortunately there are no specifics. Internal treatment must be based upon broad general principles. The first therapeutic endeavor should be directed toward the removal of the cause: this, however, is not always easy to ascertain.

Diet.—The diet in all cases of extensive eczema should be carefully regulated. Such articles as salted meats, pork, shell-fish, sugar, pastries, confections, pickles, sauces, condiments, cheese, and excess of starchy foods should be assiduously avoided. Tea and coffee should be reduced to a minimum and alcoholic beverages entirely prohibited.

Laxatives.—Laxatives are frequently necessary to keep the bowels in proper order. This is a matter of great importance.

In acute eczema it is desirable to inaugurate the treatment with free catharsis. This is best done by means of the salines, either alone or preceded by calomel.

A very useful preparation in the treatment of eczema complicated by constipation and anemia is the "acid mixture of

iron.' It combines the advantages of a tonic and laxative :

R. Ferri sulphatis, gr. xxxvj
 Magnesii sulphatis, ʒ iss
 Acidi sulphurici dil., fʒ ij
 Tr. cardamomi comp., fʒ iij
 Aquæ, q. s. ad fʒ vj. M.

SIG.—Tablespoonful in a tumbler of water before breakfast.

The saline waters, of which " Hunyadi Janos " is the best, are both efficient and convenient of administration.

In infantile eczema Van Harlingen recommends the following :

R. Pulv. rhei,
 Sodii bicarb., aa ʒ j-ijj
 Aq. menth. pip., fʒ iv. M.

SIG.—Teaspoonful in water after meals.

Or Elliott's formula may be employed :

R. Hydrargyri chloridi mitis, gr. $\frac{1}{100}$
 Ol. ricini,
 Mist. cretæ,
 Aquæ, aa m xv.

Stomachic Tonics and Digestives.—Stomachic tonics and digestives are required in many cases of eczema. The following formula is useful in cases suffering from atonic dyspepsia and constipation :

R. Tr. nucis vomicæ,
 Acidi hydrochlorici dil., aa fʒ ss
 Ext. cascaræ sagradæ fld.,
 Tr. cardamomi comp., aa q. s ad fʒ iij. M.

SIG.—One fluidram in water after meals.

Diuretics.—Diuretics are of value both in acute and subacute eczema. The acetate, citrate and bicarbonate of potassium, in ten to twenty grain doses, may be given one-half hour before meals or the alkaline mineral waters may be employed.

Alteratives.—Arsenic has but a limited field of usefulness in the treatment of eczema. It is of most value in the chronic papular and squamous varieties and in the recurrent vesicular eczemas involving the fingers. It is contraindicated in acute eczema and whenever the degree of inflammation is high.

Small doses of corrosive sublimate are sometimes of value in certain chronic thickened eczemas (Duhring).

The wine of antimony is often given with good results in the treatment of acute eczema in plethoric individuals.

Tonics.—In strumous individuals with glandular enlargement, *cod-liver oil* is a remedy of the greatest efficacy. In anemic and chlorotic patients iron, in the form of the tincture of the chlorid, is extremely useful.

Strychnin and quinin are at times employed with great benefit in eczema.

Local Treatment.—The local treatment of eczema is perhaps the more important in the majority of cases. The selection of remedies and their strengths must be governed by the grade of inflammatory reaction present. In an acute eczema the remedies can not be too soothing. Too strong an application works immediate injury; too weak an application can do no worse than fail to do good.

Water is an irritant in all acute and subacute eczemas, and is to be used as infrequently as is compatible with cleanliness. It may be made less irritant by the addition of bran, starch, or borax. In indolent chronic eczemas soap and water are of ther-

apeutic value. They are useful at times also to remove crusts in the acute varieties. It is, however, a better plan to remove crusts by the process of softening. Pieces of flannel soaked in linseed or olive oil kept in contact with crusts for some hours will soften and loosen them ; if they are very adherent, a lukewarm starch or flaxseed poultice may be applied. Pastes and salves should likewise be removed from the skin by oily and unguentous substances. Petrolatum (vaselin) or olive oil, and not soap and water, should be employed for this purpose.

Acute Eczema.—At the onset of a vesicular eczema *dusting powders* may be used with advantage. Many substances have been employed for this purpose : wheat starch, cornstarch, rice flour, bismuth subnitrate, talcum, magnesium carbonate (most absorbent), zinc oxid, boric acid, kaolin, etc. The following is a useful combination :

R.	Talci venet.,	
	Zinci oxid.,	aa 3 ss
	Amyli,	3 j.

Or, if a more astringent one is desired :

R.	Bismuth. subnitrat.,	
	Acidi borici,	aa 3 ij
	Amyli,	3 ss.

Lotions are of paramount value in moist eczemas. They are, as a rule, borne much better than ointments. The simplest is a saturated solution of boric acid. This has been found to be just as soothing to the skin as it is to mucous membranes. Sopped on every hour in acute eczema, it acts admirably in reducing inflammation. The calamin lotion is also a most efficacious application :

R. Pulv. calaminæ,

Pulv. zinci oxidii, aa $\frac{3}{4}$ ij

Glycerini, f $\frac{3}{4}$ ij

Aquaæ calcis, q. s. ad f $\frac{3}{4}$ vj.

This leaves a powdery precipitate upon the skin.

A two per cent. aqueous solution of resorcin is a valuable antipruritic and antiphlogistic lotion.

When there is much itching carbolic acid may be added to any of the above washes.

R. Acidi carbolici, m_{xxx}-f $\frac{3}{4}$ j

Acidi borici, $\frac{3}{4}$ j

Glycerini, f $\frac{3}{4}$ j

Aquaæ, q. s. ad f $\frac{3}{4}$ vj.

A favorite treatment with many dermatologists is the use of the "lotio nigra" (black wash), either pure or diluted one-half with lime-water. This to be followed by the plain oxid of zinc ointment. The "liquor carbonis detergens,"* in the strength of a dram to four ounces, is a most useful application in papular eczema.

The following wash, recommended by Duhring, will often be found grateful:

R. Ext. grindeliae robustæ fld., f $\frac{3}{4}$ ss-ij

Aqua, Oj.

Soothing ointments are frequently employed in acute eczema. Care must be exercised to make them weak and unirritating.

* Tincture soap bark, 9 ozs.

Coal tar, 4 ozs.

Allow to digest for eight days and filter.

Either of the below appended formulæ may be used with good results:

R. Acidi borici, gr. xxx
 Ung. aquæ rosæ, fʒj.

Or—

R. Acidi salicylici, gr. x
 Lassar's paste { Pulv. amyli,
 Zinci oxidi, aa ʒ ij
 Petrolati, ʒ ss.

A very old and efficient remedy in acute eczema is the diachylon ointment of Hebra. It must be freshly prepared and should be applied upon strips of soft linen:

R. Olei olivæ, fʒ xv
 Lithargyri, ʒ iij-v
 Aquæ, q. s.

SIG.—Coq. Ft. ung.

Subacute Eczema.—When the stage of acute inflammation has subsided, more stimulating applications may be used.

Carbolic acid, menthol, and the tar preparations are the most valuable antipruritics. The following formulæ containing carbolic acid are useful in the subacute forms of eczema:

R. Acidi carbolici, gr. x
 Pulv. amyli,
 Zinci oxidi, aa ʒ ij
 Petrolati, ʒ ss.

Or—

R. Acidi carbolici, gr. x
 Hydrargyri chloridi mitis, gr. xv-xxx
 Ung. zinci oxidi, ʒ ij.

Or the following may be employed :

R. Resorcini,	gr. xv
Menthol,	gr. v-x
Ung. zinci oxidi,	$\frac{3}{2}$ j.

The annexed formula is particularly useful in squamous eczema :

R. Acidi salicylici,	gr. xx
Lanolini,	
Petrolati,	aa $\frac{3}{2}$ ss.

Chronic Eczema.—In this form of eczema strong applications are required to promote absorption of the infiltrate. Here the tar preparations find their greatest field of usefulness. They are never to be used in acute eczema, and only with caution in the subacute form. Tar is of great value in relieving the itching of obstinate papular eczemas. It may be incorporated in ointments, lotions or paints :

R. Ol. cadini or ung. picis liq.,	$\frac{3}{2}$ j-ij
Ung. zinci oxidi,	$\frac{3}{2}$ j.

The “liquor picis alkalinus” is an excellent remedy in sluggish and thickened eczemas :

R. Picis liquidæ,	$\frac{3}{2}$ ij
Potassæ causticæ,	$\frac{3}{2}$ j
Aquæ,	$\frac{3}{2}$ v.

Dissolve the potash in water and add slowly to the tar in a mortar with friction. To be diluted twenty times or more.

In recurrent papular eczemas the following is to be highly recommended :

R. Ol. cadini,	f $\frac{3}{2}$ j
Collodii (flexile),	f $\frac{3}{2}$ j.

In leathery patches the pure oil of cade may be rubbed in with excellent results.

In pustular eczema the preparations of mercury are particularly valuable :

R. Hydrargyri ammoniat.,	gr. x-xxx
Ung. zinci oxidii,	ʒj.

For squamous and sclerous eczemas of the hands, nothing equals a ten to twenty-five per cent. plaster of salicylic acid.

In addition to the above-mentioned local measures used in the treatment of eczema, *baths*, *plaster-mulls* and *gelatin fixed dressings* are sometimes resorted to. The most frequently employed medicated baths are those containing starch, soda, borax or bran.

DERMATITIS SEBORRHOICA—ECZEMA SEBORRHOICUM.

Synonyms.—Seborrheic eczema; seborrhœa corporis.

Definition.—Dermatitis seborrhoica is an inflammatory disease of probable parasitic origin, primarily affecting the scalp, characterized by scaliness, redness and fatty hypersecretion, with a tendency to downward extension.

Symptoms.—The disease almost invariably begins upon the scalp, to which it may remain limited or spread to adjacent parts. It is characterized by the formation of branny, grayish-yellow, dry or greasy scales situated upon a diffusely reddened base. In other cases there are circumscribed patches of a yellowish-red color, covered with greasy scales or crusts. These are most apt to appear upon the hairy border of the forehead, the eyebrows, mustache, beard and naso-labial fold.

The sternal and interscapular regions are the favorite seats of the papular variety. This occurs as circinate or crescentic yellowish-red, elevated, slightly scaly patches.

The subjective symptoms in seborrheic dermatitis are slight or absent.

The course is at times acute, but is more apt to run over a considerable period of time.

Etiology.—The disease is in all probability transmitted by contagion. Factors which produce systemic depression favor the development of the disease.

Pathology.—A perivascular round-cell infiltration is observed even in mild cases. In the more severe ones the entire cutis is the seat of such infiltration. The sebaceous and sudoriparous glands do not seem to be particularly involved.

A specific micrococcus is held accountable for the disease.

Diagnosis.—The disease is to be differentiated from pityriasis rosea, eczema and psoriasis. The primary involvement of the scalp and extension therefrom, the superficial seat of the lesions, the yellowish-red color, the tendency to the formation of circinate and crescentic patches, the greasy scales and crusts and the slight amount of itching will serve to distinguish this affection.

Prognosis.—The prognosis is favorable, although relapses are not uncommon.

Treatment.—Sulphur and resorcin are the remedies of most value. Upon the scalp they are best employed in lotion form :

R. Resorcini,	. . . . .	3 ij	
Ol. ricini,	. . . . .	f 3 j	
Spts. vini rect.,	. . . . .	f 3 vj.	M.

SIG.—Apply each night.

The scalp should be washed once a week with soap and water. For this purpose a resorcin-sulphur-salicylic super-fatted soap is admirable.

Upon non-hairy regions ointments are particularly efficient.

R.	Sulph. præcip.,	3j	
	Petrolati,	3j.	M.

Sig.—Apply once or twice daily.

IMPETIGO.

Derivation.—*Impetere*, to attack.

Synonym.—Impetigo simplex.

Definition.—Impetigo is an acute inflammatory disease of the skin, characterized by one or more discrete, split-pea to finger-nail sized, rounded, hemispheric pustules.

Symptoms.—The affection may be preceded or accompanied by slight feverishness. The lesions are pustules from the very beginning. They are rounded, semi-globular, with thick walls and an inflammatory areola, and show no tendency to rupture, coalescence or umbilication. The pustules dry in the course of a few days into yellowish or brownish crusts and fall off. The face and extremities are the parts usually affected.

Etiology and Pathology.—Almost exclusively an affection of early childhood. It is probably due to infection with pus cocci, and is by many considered a form of contagious impetigo.

Diagnosis.—Impetigo contagiosa is said to differ from impetigo (simplex) in that the lesions of the former are primarily vesicular or bullous, flat, thin-walled, and sometimes

tend to coalescence and umbilication. It is, furthermore, a contagious disease.

Prognosis.—Favorable. The affection tends to rapid and spontaneous cure.

Treatment.—Antiseptic ointments such as the following may be used :

R. Acidi carbolici, gr. x
Ung. zinci oxidii, $\frac{3}{3}$ j.

Or—

R. Hydrarg. ammoniat., gr. xx-xl
Ung. zinci oxidii, $\frac{3}{3}$ j.

IMPETIGO CONTAGIOSA.

Definition.—Impetigo contagiosa is an acute, contagious, inflammatory disease of the skin, characterized by discrete, flat, superficial vesicles or blebs, which rapidly become pustular and dry upon the skin as thin crusts.

Symptoms.—The eruption is most common upon the face and hands. The lesions begin as flat vesicles or blebs, which, in the course of twenty-four hours, become vesicopustular or pustular. Rupture soon occurs, the exudate drying upon the skin as thin, wafer-like crusts, which appear to be "stuck on." The edges of the crusts become detached, curl up, and the crusts drop off, exposing to view reddish spots, which soon fade. The lesions at times show a tendency to umbilication. A coalescence of neighboring pustules may occur, leading to the formation of patches of considerable size. In severe cases there may be slight febrile disturbance. Itching is slight or absent.

Occasionally the eruption takes on a circinate form. A

striking and unique example is pictured in the accompanying photograph (Fig. 13). There are several typical lesions upon the face.



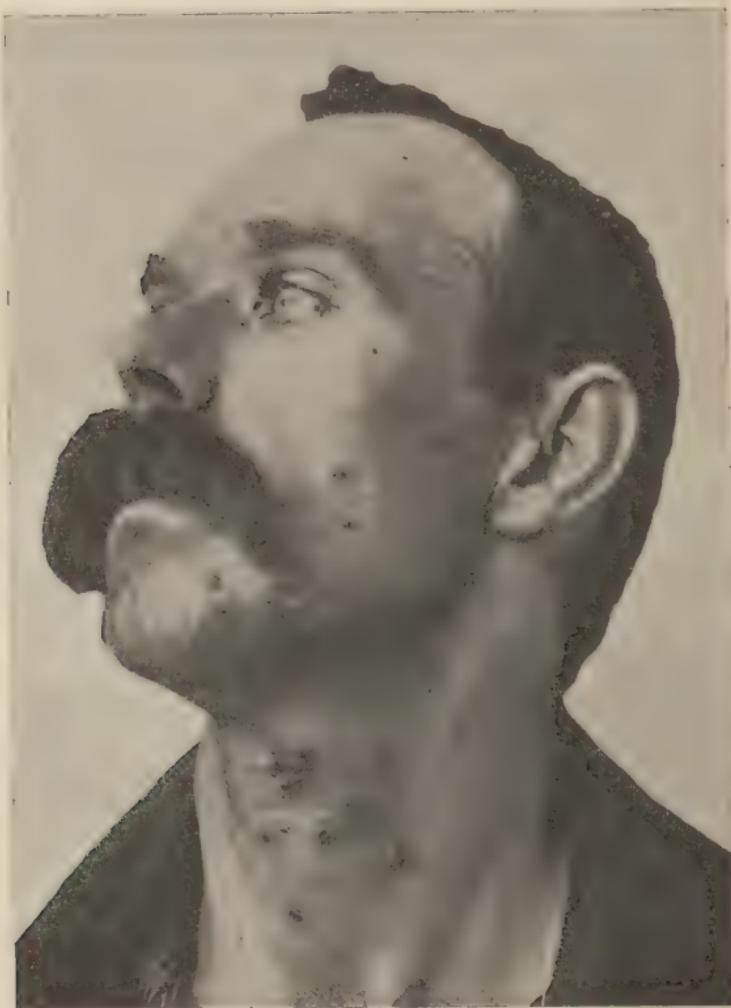

FIG. 12.—IMPETIGO CONTAGIOSA OF THE BEARDED REGION.

Etiology.—The affection is chiefly seen in poor children. It is apt to accompany pediculosis capitis, as the result of

scratching. Epidemics of contagious impetigo are not uncommon in institutions for children.

Pathology.—The affection is caused by inoculation with



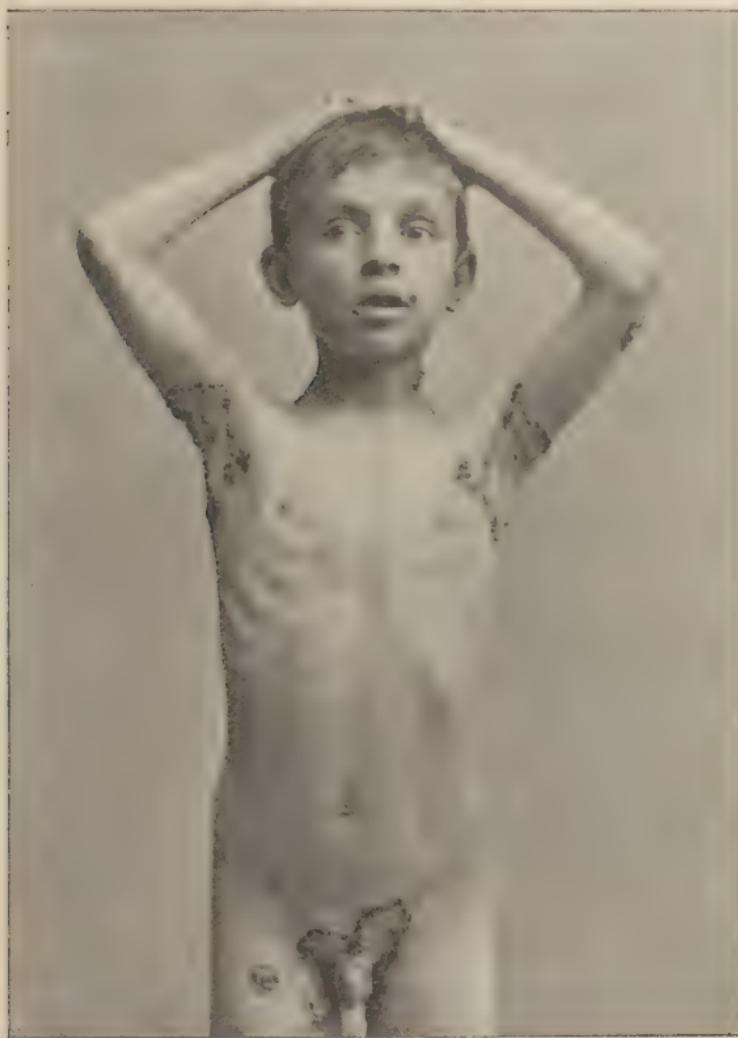

FIG. 13.—ANNULAR AND SERPIGINOUS FORM OF IMPETIGO CONTAGIOSA.

the ordinary pus micro-organism, particularly the staphylococcus pyogenes aureus.

Diagnosis.—The chief characteristics are the discreteness, superficiality and auto-inoculability of the lesions.

Prognosis.—The affection may be cured in a week or ten days, or, indeed, may get well spontaneously.

Treatment.—The crusts are removed with soap and warm water, after which the following ointment may be used:

R. Hydrarg. ammoniat., gr. x-xl
Petrolati, ʒj.

IMPETIGO HERPETIFORMIS.

Definition.—An inflammatory disease of the skin characterized by the appearance of miliary pustules arranged annularly or in clusters, attended by constitutional disturbances, occurring usually in puerperal women, and generally fatal.

Symptoms.—The lesions are small, superficial pustules, which come out in successive crops and are arranged in groups which heal in the center and spread by peripheral extension. Elevation of temperature and chills accompany each outbreak. Dry tongue, vomiting, diarrhea, albuminuria, and delirium are apt to supervene and death result. The anterior surface of the trunk, the thighs and inguinal regions are the seats of predilection.

Etiology.—Nearly all cases have been observed in pregnant women.

Pathology.—The process is looked upon as pyemic or septicemic in character.

Prognosis.—The disease is extremely fatal. A few cases have recovered.

Treatment.—Supportive and based upon general principles. Locally, antiphlogistic lotions.

ECTHYMA.

Derivation.—*Exθυμα*, a pustule.

Definition.—The term ecthyma is applied to an eruption characterized by discrete, flat, deep-seated pustules with broad inflammatory bases. Many dermatologists no longer look upon ecthyma as a distinct disease, but rather as a form of dermic pus infection.

Symptoms.—The lesions, which are usually situated upon the legs, begin as small pea-sized pustules which rapidly increase until the size of a dime is attained. They are discrete, flat and surrounded by a markedly reddened and often infiltrated zone. When ruptures take place an irregular yellowish or brownish crust is formed, beneath which suppuration goes on. Pigmentation or superficial scarring may persist after the disappearance of the lesions.

Etiology and Pathology.—Debility, bad food, and improper hygiene are said to play an important predisposing rôle. The eruption attacks adults rather than children. The exciting cause is, in all probability, the introduction of a micro-organism into the cutaneous follicular openings. It is evident that scratching would greatly facilitate such an inoculation.

Diagnosis.—Ecthyma is to be differentiated from contagious impetigo, pustular eczema, and the large, flat, pustular syphiloderm.

ECTHYMA.

1. Seat of predilection, the legs.
2. Primarily pustular.
3. Pustules deep.
4. Marked inflammatory areola.
5. More common in adults.
6. Non-contagious.

IMPETIGO CONTAGIOSA.

1. Face and hands.
2. Primarily vesicular.
3. Pustules superficial.
4. No inflammatory areola.
5. More common in children.
6. Contagious.

ECTHYMA.

1. Seat of predilection, the legs.
2. Pustules discrete.
3. Pustules large and flat.
4. Red and infiltrated areola.
5. More common in adults.

PUSTULAR ECZEMA.

1. Indefinite localization.
2. Grouped, often coalescing.
3. Small and rounded or acuminate.
4. No inflammatory areola.
5. More common in children.

Ecthyma may be distinguished from the pustular syphilitic derm by the more inflammatory character of the lesions, the absence of true ulceration, the distribution of the lesions, and the absence of other signs of syphilis.

Prognosis.—The affection responds promptly to treatment.

Treatment.—Tonics, good food and improved hygiene are to be advised. The local treatment consists of the removal of the crusts and the application of an ointment such as the following :

R.	Hydrarg. ammoniat.,	gr. xxx
	Ung. zinci oxidii,	5j.

DERMATITIS HERPETIFORMIS.

Synonyms.—Duhring's disease ; hydroa ; herpes gestationis.

Definition.—Dermatitis herpetiformis is an inflammatory disease of the skin, characterized by grouped erythematous, papular, vesicular, pustular and bullous lesions occurring in varied combinations, accompanied by burning and itching, and running a chronic course with remissions.

Symptoms.—In severe cases there are elevation of tem-

perature, malaise, chilliness, etc. The eruption may appear gradually or suddenly.

The erythematous, vesicular, bullous, pustular and multi-form eruptions are the common varieties of the disease. There is a distinct tendency for one variety to pass into another variety—for instance, for the vesicular to become pustular or bulbous, or the reverse. Burning and itching are practically always present, and in some cases are intense.

Erythematous Variety.—This form occurs in marginate patches or diffuse efflorescences resembling erythema multiforme. Urticaria-like edematous infiltrations may also occur. The color may be raspberry-red, mottled and tinged with yellowish, brownish or variegated, with later a variable degree of pigmentation. Erythematous-papular and vesicular lesions often coexist. Itching and burning are marked.

Vesicular Variety.—This is the most common form. It is marked by pinhead- to pea-sized flat or raised, irregularly shaped or stellate, distended vesicles, frequently without an inflammatory areola. They are usually aggregated in clusters of three or four lesions. They tend often to coalescence, but not to rupture. Itching is severe, often intense, but abates considerably upon rupture or laceration of the vesicles. The eruption comes out in crops.

Bullous Variety.—The lesions consist of distended, irregular-shaped, angular bullæ, occurring in groups of three or more, often without areolæ. Small pustules frequently appear in the neighborhood, and erythematous and vesicular lesions may likewise be present. Itching and burning are severe.

Pustular Variety.—Two kinds of pustules appear: the one small (miliary), pinpoint- to pinhead-sized and perfectly flat; the other large, elevated, rounded or acuminated, and situ-

ated upon an inflammatory base. There is a tendency to arrangement in clusters of three or four. Vesicles and blebs may complicate the eruption, although the pustular type often remains as such, even throughout successive outbreaks.

Papular Variety.—Rare. It is the mildest expression of the disease. More commonly, papulo-vesicles resembling an abortive herpes zoster develop.

Multiform Variety.—This is a polymorphous form in which erythematous patches, papules, vesicles, blebs, pustules and pigmentation in various combinations are commingled.

The course of dermatitis herpetiformis is variable, but in nearly all cases is eminently chronic, lasting for years in the form of relapses, or, indeed, at times continuously.

Etiology.—The disease occurs generally between the ages of thirty and sixty. It is due to various causes, among which may be mentioned physical and psychic nerve shock, pregnancy, disordered menstruation, puerperal septicemia, and renal insufficiency; the nervous system, however, is directly responsible for the cutaneous manifestations. There is in most cases a lowering of the general nerve-tone.

Pathology.—There is an acute inflammation of the papillary layer of the corium, with the formation of vesicles between the corium and epidermis and the exudation of large numbers of polynuclear leukocytes and eosinophiles. The epidermis is but secondarily involved.

Diagnosis.—The polymorphism and herpetiformity of the eruption, the intense itching, and the history, course and chronicity of the disease will enable one to distinguish it from pemphigus, erythema multiforme, and impetigo herpetiformis—diseases which it at times closely resembles.

The vesicles and blebs of dermatitis herpetiformis are peculiar in that they are of marked irregular outline—sometimes

stellate, quadrate or oblong, etc. In drying they are apt to present a puckered appearance.

They are *herpetiform* in that they occur in groups, have inflammatory bases, and do not tend to spontaneous rupture, resembling in these respects herpes zoster.

Prognosis.—Guarded. The disease is persistent and refractory to treatment. In addition there is a strong tendency to recurrence. In rare cases the pustular or bullous type may prove fatal.

Treatment.—The first effort should be directed toward the removal or modification of the underlying cause, if ascertainable. The nervous system is in most cases at fault, and remedies should be administered with a view of restoring the normal nerve-tone. There are no specifics, but arsenic often acts in a gratifying manner. In other cases, however, it is of no value. Phenacetin, cannabis indica and belladonna may be tried, and such tonics as quinin, strychnin and iron are sometimes of value.

Local Treatment.—Blebs should be incised or punctured and the contents evacuated. Lotions containing tar, carbolic acid, ichthyol and resorcin are useful. These may be followed by an ointment of salicylic acid. Duhring advises in the vesicular and pustular forms (particularly the chronic) the use of a strong sulphur ointment, well rubbed in.

PEMPHIGUS.

Derivation.—*Πέμφις*, a blister.

Definition.—Pemphigus is an acute or chronic inflammatory disease of the skin, characterized by the formation of successive crops of variously sized, rounded or oval bullæ,

affecting seriously the general health and often terminating fatally.

Symptoms.—There are two principal types—*pemphigus vulgaris* and *pemphigus foliaceus*.

Pemphigus Vulgaris.—With or without febrile disturbance, there appear upon the limbs, face or trunk, pea- to egg-sized, rounded or oval tense blebs. These rise abruptly from the normal skin, and, while having at times a slightly reddened base, have no areola. The contained fluid is at first serous, later becoming turbid and purulent. The eruption occurs in crops, a half of a dozen or more blebs appearing at a time. These persist for a few days (the fluid disappearing by absorption or rupture), and are then followed by another crop.

The parts most frequently affected are, in their order of frequency, the limbs, the face and the trunk. The mouth, vagina, conjunctiva and other mucous membranes may become involved.

The disease in some cases runs a more or less *acute* course, getting well in a few months. Far more frequently, however, it persists for years, greatly impairing the general health.

Pemphigus Foliaceus.—In this form the blebs, which are *flaccid* and purulent, rupture before distention and dry to crusts, which are thrown off with the surrounding epidermis, exposing to view the reddened corium. A new crop of blebs succeeds the old, often developing upon the same site, and giving to the skin the appearance of a severe scald. The entire cutaneous surface may thus become involved, and the general health seriously compromised. The process lasts for months or years, and almost always leads to a fatal termination.

Neumann has described a rare form of pemphigus characterized by the development of wart-like or papillary

vegetations upon the sites of ruptured bullæ. This form he has called *pemphigus vegetans*. The mouth, vagina or other mucous membranes are often first affected. The favorite situations upon the skin are the genital and anal regions, the neck, axillæ, and flexures of the extremities. The affection lasts months or years, and tends to a fatal termination. The *subjective* phenomena in pemphigus are itching and burning (usually moderate in degree), and often tenderness, pain and a feeling of tension. The disease is distinctly rare, particularly in this country.

Etiology.—Obscure. The disease has been observed in many cases in which marked changes in the central and peripheral nervous systems were noted. In addition, mental strain, nervous exhaustion, and a lowered or vitiated state of the general health are considered to be causative.

Pathology.—The blebs are usually situated between the horny layer and the rete mucosum, but may occur at any depth in the epidermis. The contents of the bullæ consist of a slightly alkaline serum containing a few leukocytes. There is dilatation of the papillary vessels and a leukocytic infiltration of the papillæ, corium and subcutaneous tissue.

The affection is looked upon as a tropho-neurosis.

Diagnosis.—It should be remembered that all bullous eruptions are not pemphigus. Care should be exercised to differentiate the bullous forms of erythema multiforme, dermatitis herpetiformis, impetigo contagiosa, and syphilis (*pemphigus syphiliticus* of the older writers). The bleb of pemphigus is large, tense, abruptly elevated, non-inflammatory, and comes out in crops. These characteristics, with the history and course of the disease, should enable one to make the diagnosis.

Prognosis.—The course of the disease is uncertain. Mild

cases may recover after a duration of months. Severe cases (particularly pemphigus foliaceus) are apt to end fatally. The occurrence of flaccid or hemorrhagic blebs, extensive cutaneous involvement, frequent outbreaks or constitutional depression are all unfavorable signs.

Treatment.—Both internal and local treatment are to be employed, the former alone, however, being curative. Arsenic is by far the most valuable remedy. It is to be perseveringly tried, beginning with small doses and increasing until the physiologic limit is reached. Quinin in full doses is also of value, as are at times iron, strychnin and cod-liver oil. Nutritious food, good hygiene and bodily and mental rest are important therapeutic factors.

Local treatment is designed to heal the abraded surfaces and relieve the subjective symptoms. The blebs should be evacuated, and simple dusting powders, ointments or lotions applied. The calamin lotion is a most grateful application. Bran and starch baths are useful in extensive cases. In pemphigus foliaceus the *continuous* bath is perhaps the best treatment, the patient living day and night, for weeks and months, immersed in water.

POMPHOLYX.

Derivation.—Πομφόλυξ, a bubble.

Synonyms.—Cheiro-pompholyx; dysidrosis.

Definition.—Pompholyx is an acute inflammatory disease of the skin characterized by the development of numerous hard, deep-seated vesicles upon the hands and feet.

Symptoms.—The affection attacks symmetrically the hands and feet, although the latter may escape involvement.

When the hands are involved numerous deep-seated, tense vesicles are seen upon the lateral aspects of the fingers and upon the palms. They have been aptly likened to boiled sago grain imbedded in the skin. A feeling of heat, burning,

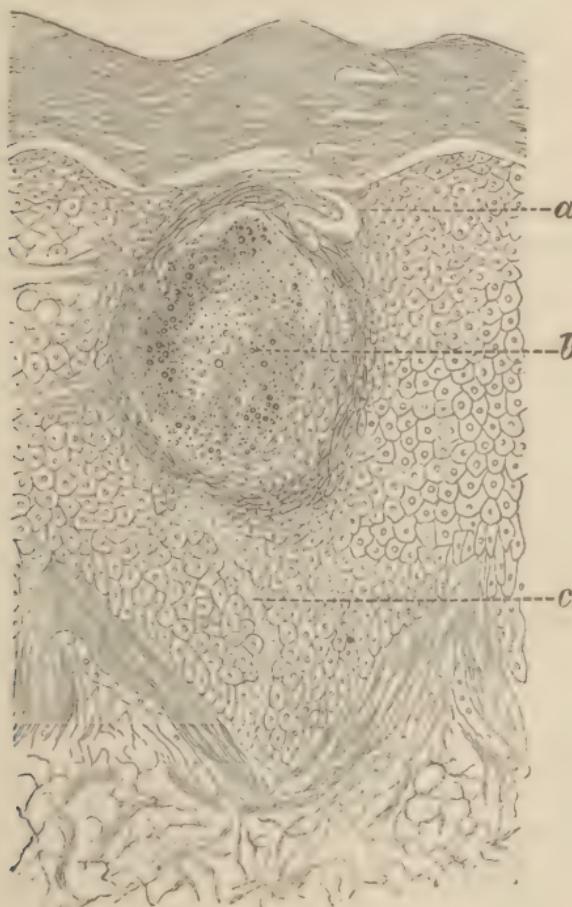

FIG. 14.—POMPHOLYX.—(After Crocker.)

b. Vesicle formed in the interpapillary portion of the rete directly in the course of the sweat channel, *a* and *c*.

tingling, or itching is nearly always present. The vesicles may remain discrete or may coalesce and form bullæ; often the fluid becomes absorbed and the eruption disappears in the

course of a few days to a week. In these cases new lesions may continue to form, the surrounding skin becoming sodden and painful, and later exfoliating. There is sometimes an accompanying hyperidrosis. Recurrences are quite common, the various attacks differing greatly in intensity. Constitutional manifestations are absent.

Etiology.—The affection occurs in nervous individuals and those whose nerve-tone is below normal. It is more frequent in women than in men, and is observed chiefly in adult life.

Pathology.—The disease is conceded to be a vasomotor neurosis, but one school holds to the view that the affection is primarily one involving the sweat apparatus, while the other declares its independence of the sweat structures. The vesicles lie in the lower layers of the rete mucosum. Their contents are of neutral or alkaline reaction.

Diagnosis.—From vesicular eczema of the hands pompholyx may be distinguished by the localization of the lesions upon the lateral and palmar surfaces, the hardness of the vesicles, their tendency to persist unruptured, the mild inflammatory signs, the presence of burning rather than itching, and the course of the disease.

Prognosis.—Acute attacks usually subside in a fortnight. Recurrences are extremely common.

Treatment.—Good hygiene and tonics such as quinin, strychnin, iron and arsenic are of distinct value. Locally, the following may be employed:

R.	Acidi salicylici,	gr. xx
	Acidi borici,	gr. xxx
	Pulv. amyli,	
	Zinci oxidi,	aa 3 ij
	Petrolati,	3 iv.

Instead of this one may use oleate of zinc, saturated solution of boric acid, diachylon ointment, etc.

HERPES SIMPLEX.

Derivation.—*Eρπω*, to creep.

Synonyms.—Fever blisters; “cold sore.”

Definition.—Herpes simplex is an acute inflammatory disease of the skin, characterized by the formation of small groups of closely aggregated vesicles upon reddened bases.

Symptoms.—There are two chief varieties, according to localization—(1) *herpes facialis*, (2) *herpes progenitalis*.

Herpes facialis (*herpes febrilis*, *herpes labialis*) has its favorite seat near the oral commissures, where it makes its appearance as closely aggregated pinhead- to pea sized vesicles, which, through coalescence, often form bullæ. The lesions soon become pustular, rupture, and dry as yellowish or brownish crusts upon the skin. Vesicles sometimes develop upon the mucous membrane of the mouth, where they are called by the laity “canker sores.” Herpes runs its course in from five to ten days. Burning and itching are usually present.

Etiology and Pathology.—*Herpes facialis* is extremely prone to accompany acute diseases, such as pneumonia, typhoid fever, malaria, coryza and gastric and nervous disturbances. It is perhaps due to a mild toxic neuritis of the cutaneous nerve filaments.

Prognosis.—Favorable. Eruption disappears spontaneously in a week or ten days.

Treatment.—Mild, sedative applications, such as oxid of zinc ointment, cold cream, saturated solution of boric

acid, etc., are all that is necessary. In children painting with collodion protects the part from finger infection.

Herpes progenitalis (*herpes preputialis*) occurs both in the male and in the female. The groups of vesicles in the former are located upon the inner surface of the prepuce, glans penis, shaft of the penis, etc.; in the female upon the labia minora, labia majora, vestibulum, perineum, etc. In these locations they may, through subsequent infection, become the sites of chancres or chancroids.

Etiology.—A long, narrow prepuce seems to act as a predisposing cause. Unna found herpes progenitalis much more frequent in prostitutes than in the chaste.

Diagnosis.—It is important to differentiate herpes from the more serious genital sores. It must not be forgotten that the abrasion at the site of a herpetic patch offers an easy ingress for the chancroidal or syphilitic virus.

Prognosis.—Favorable as to immediate attack. Recurrences are extremely common.

Treatment.—Cleanliness must be strictly enjoined. Astringent lotions, such as equal parts of *lotio nigra* and lime-water, and saturated solution of boric acid, or dusting powders, such as aristol, calomel, or acetanilid, may be employed. Patients with long prepuces who are subject to frequent attacks had better be circumcised. The long-continued administration of arsenic has been advised.

HERPES ZOSTER.

Derivation.—*Ἐρπω*, to creep; *ζωστηρ*, a girdle.

Synonyms.—Shingles; zoster; zona; cingulum.

Definition.—Herpes zoster is an acute inflammatory dis-

ease of the skin characterized by the formation of grouped vesicles along the line of a cutaneous nerve, and accompanied by neuralgic pains.



FIG. 15.—HERPES ZOSTER SUPRA-ORBITALIS.

Symptoms.—After prodromal neuralgic pains, more or less severe in character, there appear in crops irregular groups of pinhead- to pea-sized vesicles, which follow in an inter-

rupted manner the distribution of the nerve or nerves affected. When seen early, macules, papules, or vesico-papules may sometimes be distinguished. The vesicles rest upon a highly inflammatory base. The eruption is distinctly *unilateral*, bilateral cases being of great rarity.



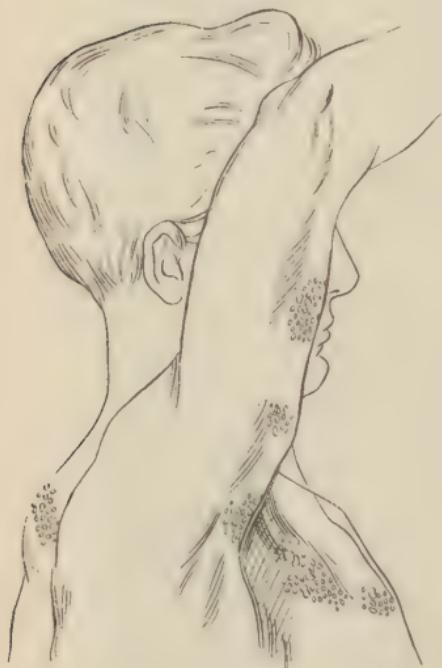

FIG. 16.—HERPES ZOSTER CERVICO-BRACHIALIS.—(After Van Harlingen.)



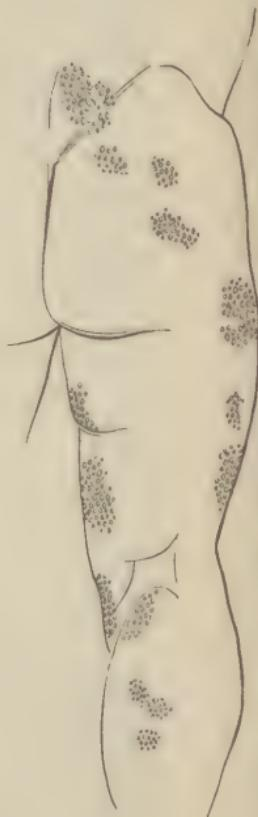

FIG. 17.—HERPES ZOSTER LUMBO-FEMORALIS.—(After Van Harlingen.)

In the course of one to two weeks the vesicles, which do not tend to spontaneous rupture, dry upon the skin as yellowish-brown crusts and fall off. As a rule, no permanent trace is left, although in some cases there may be considerable

scarring. The vesicles may become pustular, hemorrhagic, or even gangrenous.

The most frequent regions affected are those supplied by the intercostal, lumbar, and trifacial nerves, although any portion of the cutaneous surface may be involved. In *herpes zoster ophthalmicus* severe destructive inflammation of the cornea, iris, and, indeed, of the entire eye, may occur.

Pain is nearly always present. It may be slight or so severe as to prevent sleep. It is variously described as of a darting, burning, drawing, or tugging character. It may persist indefinitely after the disappearance of the eruption and may prove most refractory to treatment.

In severe cases febrile disturbance may be present. Herpes zoster seldom occurs twice in the same individual.

Etiology.—Atmospheric changes, exposure to cold and wet, and mechanical violence to nerves (injury, surgical operations, etc.) are all considered causative. The long-continued use of arsenic is said to produce zoster at times. Some authors look upon it as a specific infectious disease.

Pathology.—Zoster is due to an irritative or inflammatory condition of the central spinal or peripheral nerve apparatus. The process is usually an interstitial descending neuritis of one of the spinal ganglia. There may, however, be merely a simple inflammation of a peripheral nerve.

Diagnosis.—A *unilateral* eruption, consisting of groups of large vesicles upon an erythematous base, following the course of a cutaneous nerve and accompanied by neuritic pains, is characteristic of herpes zoster. The vesicles of zoster differ from those of eczema in being larger and in showing no tendency to rupture spontaneously.

Prognosis.—Favorable. Most cases get well spontaneously in one to three weeks. It should not be forgotten

that some cases are followed by persistent neuralgia, and that others may lead to scarring or, in the case of the ophthalmic form, to serious impairment or loss of vision.

Treatment.—*Local treatment* is concerned merely in protecting the parts from injury and infection and, to a certain extent, in the relief of pain. Ordinary dusting powders, such as oxid of zinc, starch, talcum, etc., may be employed, or, if there is much pain, morphin and camphor may be added :

R. Morph. sulph, gr. v
Pulv. camphor, gr. xx
Pulv. zinci oxid, $\frac{3}{4}$ j.

SIG.—Dust on the affected area, cover with cotton, and bandage.

The calamine lotion is often a grateful application.

An excellent method is to paint flexible collodion (containing morphin if necessary) upon the areas affected.

R. Morph. sulph, gr. x
Collodii flex, f $\frac{3}{4}$ j.

The galvanic current applied along the nerve often gives marked relief from the pain.

Internal Treatment.—The pain is often so severe as to require the use of an anodyne. The following prescription will be found of service :

R. Morph. sulph., gr. $\frac{1}{8}$
Phenacetin, gr. ij
Quinia sulph., gr. j.

SIG.—One capsule every four hours or oftener.

Phosphid of zinc in $\frac{1}{3}$ of a grain doses every three hours is warmly advocated by some. In the neuralgia persisting after the disappearance of the eruption antipyrin, quinin, iron, strychnin, arsenic, and the galvanic current are of value.

LICHEN RUBER.

Derivation.—*λεχίνη*, a lichen or moss.

Definition.—Lichen ruber is an inflammatory disease characterized by the appearance of small, flat, angular and shining, or discrete, acuminated and scaly, reddish papules, running a chronic course and attended by more or less itching.

Symptoms.—There are two varieties—lichen ruber acuminatus and lichen ruber planus. Some authors regard these forms as distinct diseases.

LICHEN RUBER ACUMINATUS (*Lichen Ruber*).

This is a very rare disease, particularly in America. It is characterized by discrete, millet-seed-sized, acuminated, scaly, reddish papules which are disseminated over the trunk with no disposition to grouping. After a duration of years the skin may become diffusely infiltrated, reddened, and scaly. There is mild or severe itching present. The disease is extremely chronic, usually compromising the general health and tending ultimately to a fatal termination.

LICHEN RUBER PLANUS (*Lichen Planus*).

Lichen planus is a not uncommon disease. It may develop gradually or rapidly, appearing as pinhead- to pea-sized flat, quadrangular or polygonal, shining, slightly umbilicated papules of a violaceous or reddish color. The lesions may be disseminated, but are more commonly closely aggregated in patches, which assume frequently a linear form. The surface of the papule is at first glazed or shining, later covered with fine whitish scales. The favorite regions are the flexor surfaces of the forearm and wrist and the dorsal surfaces of the

Thickened cuticle containing granule
Slight cell infiltration into
Widening of hair follicle



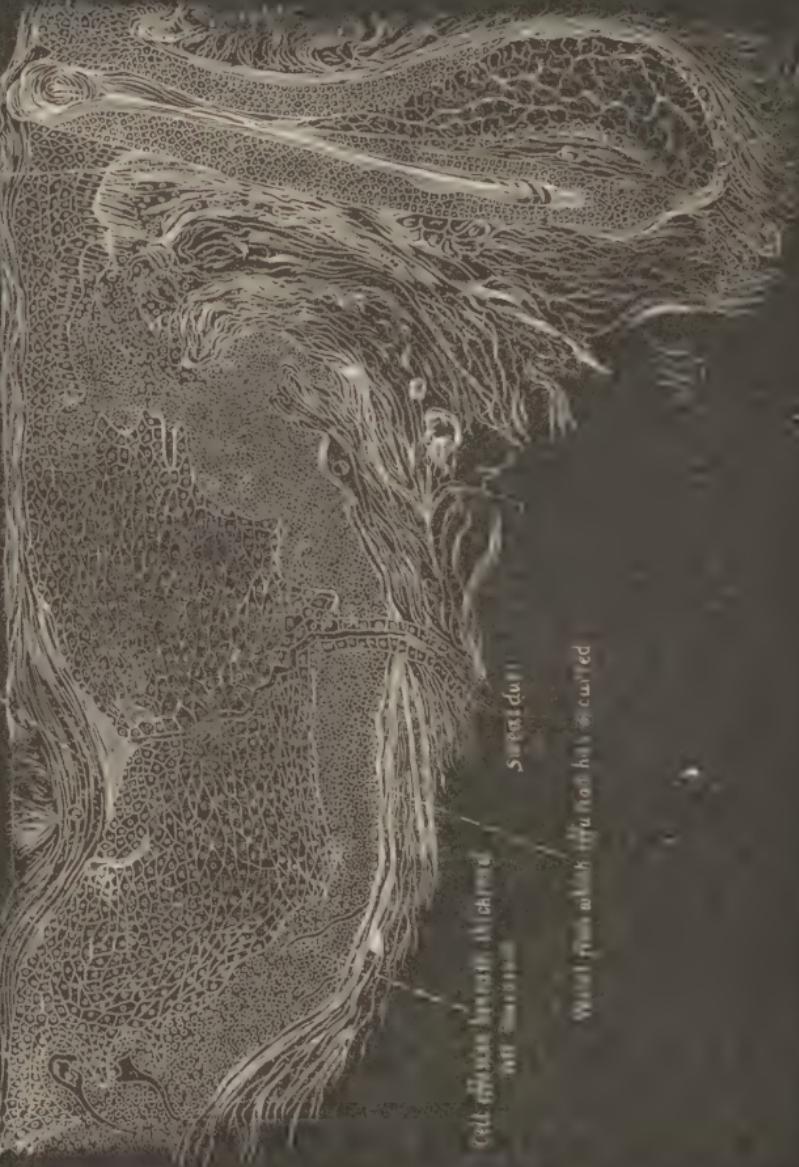

feet. When occurring upon the legs the papules are apt to become confluent, with the formation of elevated plaques of a purplish color. A brownish pigmentation often persists after the disappearance of the lesions.

Itching is, in the majority of cases, a prominent symptom. The general health remains unaffected.

Etiology.—The disease is of neurotic origin. The most common cause is nervous exhaustion resulting from worry, overwork, etc. It is most frequently observed in middle-aged individuals.

Pathology.—The pathologic process in the plane variety consists of a dilatation of the papillary blood-vessels, a dense, sharply circumscribed round-cell infiltration in the upper part of the corium, proliferation of the cells of the rete mucosum, with either flattening or elongation of the papillae. The papules are claimed by some to develop at the sites of hair follicles, by others around the sweat-ducts.

Diagnosis.—The characteristic features of the papules of lichen planus are their angularity, flatness, shining surface, violaceous color, and umbilication. These points will differentiate the disease from papular eczema, psoriasis, and the papular syphilide. The papules of eczema are rounded, somewhat acuminate, brighter red in color, and have a different history.

Prognosis.—The prognosis of the acuminate variety is extremely guarded; of the plane variety, favorable.

Treatment.—The treatment is both general and local. Attention to diet and hygiene should not be neglected. Cod-liver oil, iron, strychnin, etc., are often indicated. Arsenic is by far the most valuable remedy, exerting almost a specific influence upon the disease. In some cases, particularly when arsenic fails, mercury acts most favorably.

Locally, applications containing tar, carbolic acid, menthol, salicylic acid, mercury, etc., are to be employed. The following formula, suggested by Unna, has been successfully used:

R. Acidi carbolici, gr. x-xx
Hydrarg. bichlor., gr. ij-iv
Ung. zinci oxidii, ʒj. M.
SIG.—Apply twice a day.

LICHEN SCROFULOSUS.

Definition.—Lichen scrofulosus is a chronic inflammatory disease, characterized by millet-seed-sized, flat, reddish or yellowish, more or less grouped, scaly papules, occurring in scrofulous subjects.

Symptoms.—The disease occurs in young individuals exhibiting other evidences of the scrofulous diathesis. The papules, which are scattered over the chest and abdomen, have their origin in the hair follicles. They are pinhead-sized, pale red or yellowish, somewhat scaly, and tend to become aggregated in groups. Itching is absent.

The course of the disease is chronic, lasting for years. The disease is rare.

Treatment.—Cod-liver oil, used both internally and externally, will usually effect a cure.

PRURIGO.

Derivation.—*Prurio*, to itch.

Definition.—Prurigo is an inflammatory disease of the skin, characterized by the occurrence of pinhead- to lentil-

seed-sized pale-red papules, occurring chiefly upon the extensor surfaces of the extremities, beginning in infancy or early childhood, lasting for years or throughout a lifetime, and accompanied by intense itching.

Symptomatology.—According to the severity of the disease, two types are distinguished—*prurigo ferox* (severe prurigo) and *prurigo mitis* (mild prurigo).

The disease usually begins in the first year of life, not infrequently taking the form of an ordinary urticaria. Later there appear upon the extensor surfaces of the legs and arms, the trunk and sometimes the forehead, pinhead-sized or larger discrete, firm papules. These may be pale red or may have the natural color of the skin. The itching is intense, as a result of which the affected areas are covered with excoriations and blood crusts. After a time the skin becomes harsh, dry, greatly thickened, and sometimes pigmented. The neighboring lymphatic glands, particularly those in the inguinal regions, are often so greatly enlarged as to be apparent to the eye.

The disease is extremely rebellious, and may persist for years, or even throughout the entire lifetime of the individual. It is apt to undergo spontaneous improvement in the summer season. Prurigo is distinctly rare, particularly in this country.

Etiology and Pathology.—The disease is engendered by the environment of "misery," poor food, bad hygiene, etc. The pathology does not differ markedly from that of the chronic papular eczema.

Diagnosis.—The localization and character of the papules, the thickened skin, the marked adenopathy, the chronic course and the history of the disease render the diagnosis easy.

Prognosis.—Severe cases often persist for a lifetime.

Milder cases may, under judicious treatment, be cured. Some cases get spontaneously well around the age of puberty.

Treatment.—The therapeutic indications are to relieve the intense itching, to get rid of the eruption, and to improve the general health. Nutritious food and proper hygiene are essentials. Tonics, such as iron, cod-liver oil, and the hypo-phosphites, are often indicated. Crocker recommends for the relief of itching the tincture of cannabis indica, beginning with five-minim doses—in a child of eight, for instance—and increasing to the physiologic limit.

Locally, ointments of beta-naphthol, sulphur (5j to the ounce), and tar are of value.

Kaposi strongly advocates the following :

R. Beta-naphthol, gr. x-xxx
Petrolati, 3j.
Sig.—Rub in each night.

Baths are extremely useful, particularly the (1) alkaline bath (sodii bicarb., 5iv to thirty gallons of water) and (2) the sulphur bath (sulph. præcip. or potass. sulphid, 5iv to thirty gallons of water).

ACNE.

Derivation.—*Aχνη*, a point.

Synonym.—Acne vulgaris.

Definition.—Acne is an inflammatory disease occurring in and around the sebaceous glands, characterized by papules, tubercles, or pustules, affecting chiefly the face, and running a more or less chronic course.

Acne is an extremely common disease, comprising over seven per cent. of all dermatoses.

Symptoms.—The forehead, cheeks and chin are the regions usually affected, although the chest, shoulders and back are not infrequently involved. The lesions are papular, pustular or nodular, or a combination of these may be present. Comedones or blackheads, and oily seborrhea often coexist, the former frequently giving rise to acne lesions. The primary manifestations are pinhead- to pea-sized, bright or dark red, discrete papules appearing at the orifices of the sebaceous glands and hair follicles. These vary in number from two or three to several dozen. After a period of a few days or weeks the lesions either become pustular and discharge or undergo absorption, being followed by reddish stains or, in some cases, by scars. A new crop succeeds the old, the affection thus continuing for months or years.

According to the predominating lesions various forms of acne are distinguished.

ACNE PUNCTATA

is represented by small conical elevations with central sebaceous openings filled with dark-colored points.

ACNE PAPULOSA

consists of small reddish acuminate papules.

ACNE PUSTULOSA

is characterized by pinhead- to pea-sized pustules resulting from suppuration of the papular lesions.

ACNE INDURATA

is a pustular acne in which the lesions are large and have markedly infiltrated bases. They are nodular, deep-seated,

and often painful. When the inflammatory process involves several adjacent glands the suppurating lesions may coalesce, forming cherry- to hazel-nut sized-sebaceous abscesses. This condition is shown in the accompanying cut.



FIG. 19.—ACNE, COMEDO, AND SEBACEOUS ABSCESS.

ACNE ARTIFICIALIS

is a papular or pustular eruption produced by the internal administration of the iodids and bromids or the external use of tar (*tar acne*).

ACNE CACHECTICORUM

is an acne occurring usually upon the trunk and extremities of strumous and cachectic individuals. The lesions are large, indolent, violaceous, scar-leaving pustules.

The subjective symptoms in acne are extremely mild. Itching and burning are usually absent, but in some cases exist in a mild degree. The large indurated lesions are often painful, or rather tender to the touch.

The course of acne is chronic, the disease, untreated, tending to last for months and years. In girls periodic aggravation occurs with great constancy either before, during, or after each menstruation. Spontaneous improvement takes place between the ages of twenty-five and thirty.

Etiology.—Puberty is the most potent predisposing cause, the vast majority of cases of acne occurring between the ages of fifteen and twenty-five; after thirty acne is uncommon. The great glandular activity occurring at this period is easily subject to pathologic perversion.

Dyspepsia and constipation play an important rôle in the causation of this disease; uterine disease, menstrual irregularities, anemia, and general debility are also provocative in many cases. The bromids, iodids, and tar may call forth an acne.

Pathology.—An acne lesion consists of a perifolliculitis and a folliculitis due to the irritation of retained and decomposed sebum. There is engorgement of the surrounding vessels and an intense cell-infiltration. The process ends in resorption or suppuration, with or without destruction of the follicle.

Diagnosis.—The diagnosis of acne is, as a rule, unattended with difficulty. It may in some cases be con-

founded with the papular or pustular syphilitic. Below is appended the differential diagnosis.

ACNE.

1. Often associated comedones and oily seborrhea.
2. Occurs at age of puberty.
3. Limitation of lesions to face.
4. Course chronic, with exacerbations.
5. Lesions acutely inflammatory.
6. Lesions light or dark red.
7. No tendency to ulceration.

PAPULO-PUSTULAR SYPHILODERM.

1. Concomitant signs of syphilis present.
2. Occurs usually later.
3. Distribution general.
4. Course acute.
5. Lesions are new growths.
6. Lesions brownish-red or ham-colored.
7. Tendency to ulceration.

Prognosis.—Some cases respond rapidly to treatment; others are refractory. Very few cases are incurable. Success depends upon the detection and removal of the cause. The average case requires months for a cure. Severe cases may be followed by scarring.

Treatment.—Constitutional and local remedies are both of importance—the former to prevent the formation of new lesions and the latter to cause the disappearance of the old.

Constitutional Treatment.—There are no specifics. Treatment must be directed toward the correction of systemic errors.

Dyspepsia and constipation frequently call for treatment. For the former the bitter tonics, mineral acids, and alkalies may be used, according to the exigencies of the case. Constipation may be overcome by diet, abdominal massage, and the various laxatives. A pill of aloin, strychnin and belladonna, blue mass or calomel, cascara sagrada, the salines, etc., are all useful.

The following is an admirable combination for coexisting anemia and constipation (Startin) :

R.	Ferri sulphat.,	gr. xvij
	Magnes. sulphat.,	3j
	Acidi sulphur. dil.,	f3j
	Aquæ menth. pip., q. s. ad. f3iv.	M.
SIG.—	Tablespoonful in a goblet of water a half hour before breakfast.	

The laxative mineral waters, such as Hunyadi Janos, Friedrichshall, and Saratoga, may also be employed.

In cases attended with much pustulation, the sulphid of calcium, in $\frac{1}{16}$ - to $\frac{1}{12}$ -grain doses four times daily, is said to be serviceable. Ferruginous preparations are of value in cases complicated by chloro-anemia. Cod-liver oil and the hypo-phosphites are indicated in strumous and rachitic patients. Small doses of arsenic, strychnin, and bichlorid of mercury are of value in individuals with lowered nerve-tone.

Hygienic measures such as cold baths, outdoor exercises, and regular life are, of course, not to be neglected.

In many cases dietary restriction is necessary. Highly seasoned foods, pastries, salt meats, and alcoholic beverages are to be avoided.

Local Treatment.—The object of local treatment is to hasten the disappearance of existing lesions and to stimulate the sebaceous glands to healthy action.

The nature of the remedies to be employed depends upon the amount of inflammatory reaction present. In the vast majority of cases stimulating applications are indicated. Occasionally, however, the face is hyperemic and tender and requires the use of sedative lotions and salves.

Before the local remedies are applied the face should be

thoroughly washed with soap and hot water, with a view to opening up the follicles. For this purpose ordinary soap may be employed, or in sluggish cases soft soap or the tincture of green soap. This is advantageously followed by mopping the face for five minutes with very hot water. Comedones are to be removed either by pressure of the fingers or the use of the comedo expressor or a wàtch-key.

Salves and pastes are most conveniently applied at night. Lotions, used alone or in conjunction with ointments, may be sopped on frequently during the day.

Sulphur is by far the most generally useful and efficient remedy. It may be used in the form of a powder, ointment, paste, or lotion. When the lesions are deep-seated and the face dry, ointments are to be preferred; when superficial and the face is oily, lotions are indicated.

The following dusting powder is useful :

R.	Sulphur. præcip.,	3 ij-3 iv	
	Amyli,	3 ss	
	Ol. rosæ,	gtt. iiij.	M.

SIG.—Dusting powder.

Incorporated in a paste, sulphur may be used as in the following formula :

R.	Sulphur. præcip.,	3 j-3 ij	
Lassar's	Amyli,		
Paste	Zinci oxidii,	aa 3 ij	

Petrolati, 3 iv. M.

SIG.—Rub in at night.

One of the most eligible and efficient lotions is known as the “compound zinc sulphid lotion.” It may be used four or five times a day, and has the advantage that it may be em-

ployed upon the face without disfigurement. Its formula is as follows:

R. Zinci sulphat.,
 Potass. sulphid., aa ʒj
 Aq. rosæ, q. s. ad. fʒ iv.

(The ingredients are to be dissolved separately, heated, and then mixed. A double decomposition takes place, with the precipitation of a whitish powder. The potassium sulphid should always be fresh.)

Another useful formula is that devised by Kummerfeld :

R. Sulph. præcip., ʒ iv
 Pulv. camphoræ, gr. x
 Pulv. tragacanth., gr. xx
 Aq. calcis, fʒ ij
 Aq. rose, fʒ ij.

When oily seborrhea coexists the following may be employed :

R. Sulph. præcip., ʒj
 Ætheris, fʒ iv
 Spts. vini rect., fʒ iijs. M.

The mercurials are often serviceable in the treatment of acne. Care must be taken in changing from the sulphur to the mercurial treatment, or *vice versa*, that there be an intermission of a few days, and that the face be thoroughly cleansed, to avoid the disagreeable though temporary blackish discoloration resulting from the formation of the sulphid of mercury. The following is a much-used formula :

R. Hydrarg. chloridi corrosiv., gr. ss-ij
 Emuls. amygdal. amar., fʒ iv
 Tr. benzoin. comp., fʒ j.

The ammoniated mercury in ointment form is efficacious :

R. Hydrarg. ammoniat., gr. xxx-ʒj
 Ung. zinci oxidi, ʒj.

In addition to the above remedies, resorcin (gr. xx-xl to $\frac{3}{5}$ j), beta-naphthol (gr. x-xxx to $\frac{3}{5}$ j), and ichthyl (3j-5ij to $\frac{3}{5}$ j) may all be found useful.



FIG. 20.—KAPOSI ACNE LANCE.

In indurated acne benefit will often accrue from the use of mercurial or ichthyl plaster worn during the night. In obstinate cases incision of the lesions with expression of their contents may be resorted to.

ACNE ROSACEA.

Definition.—Acne rosacea consists of two processes—an acne and a rosacea. The latter is a chronic hyperemic disorder of the face, particularly the nose and cheeks, characterized by redness, dilatation of blood-vessels, and in some cases connective-tissue hypertrophy. The acne lesions are secondary.

Symptoms.—The disease has three stages. In the first stage there is simply a diffuse hyperemia of the part, coming on after meals, after drinking hot beverages, on exposure to cold or heat, and at the menstrual period. Oily seborrhea is often present. After some months or years the second stage develops. In this the redness is more permanent being due to enlarged capillaries and venules, which are visible coursing through the skin. At the same time papular and pustular acne lesions appear. This is the usual clinical picture of acne rosacea.

In exceptional cases the disease progresses to a third stage, which is characterized by further capillary enlargement, and

hypertrophy of the sebaceous glands and connective tissue. A lobulated or bulbous enlargement of the nose takes place,



FIG. 21.—ACNE ROSACEA.

sometimes reaching the size of a fist (*Rhinophyma*; *Acne hypertrophica*).

The course of the disease is chronic, lasting over a period of years.

Etiology.—The disease occurs in both sexes, but is usually worse in men. The most frequent causes are chronic gastro-intestinal disturbances, anemia, menstrual and uterine disorders, continued exposure to cold winds, and the excessive use of alcoholic beverages, tea, etc. The inordinate use of



FIG. 22.—ACNE HYPERTROPHICA.—(*After Van Harlingen.*)

tea is as fertile a cause in women as is the abuse of alcohol in men.

Pathology.—There is at first a dilatation of vessels, followed by permanent enlargement, and ultimately connective-tissue overgrowth. In hypertrophic cases the corium is

greatly thickened and the sebaceous glands somewhat enlarged.

Diagnosis.—The tubercular syphiloderm and lupus vulgaris may in some cases simulate acne rosacea, but the presence of hyperemia with enlargement of vessels, and of acne papules and pustules occurring upon the nose and cheeks and running a chronic course, will render the diagnosis easy. Both syphilis and lupus tend to ulcerate.

Prognosis.—Cases of moderate severity may be much benefited or even cured by judicious treatment. When connective-tissue hypertrophy has taken place the prognosis is more guarded. The disease exhibits no such tendency to spontaneous improvement as is seen in simple acne.

Treatment.—Internal and external remedies are both of importance. The cause or causes of the disease must be assiduously investigated. When the stomach is at fault the diet should be carefully regulated. Condiments, alcohol, tea, and all sorts of stimulating articles are to be prohibited.

Due attention must be paid to the condition of the bowels. In the various forms of dyspepsia nux vomica, the stomachic bitters, mineral acids, alkalies, etc., are to be prescribed.

Some cases will require the use of iron, strychnin, cod-liver oil, and like tonics.

Local Treatment.—The sulphur preparations used in the treatment of simple acne are valuable also in rosacea. Excellent results often follow the use of the “compound zinc sulphid lotion,” Kummerfeld’s solution, or Vleminckx’s solution,* diluted one to ten parts.

* R. Calcis,	3 ss	
Sulphur. sublimat.,	3 j	
Aquæ,	f 3 x.	M.

To be boiled down to six ounces and filtered.

When the capillaries are enlarged they may be destroyed by *scarification*, by *slitting* them up with a fine knife, or by insertion of the *electrolytic needle*. In hypertrophic cases *ablation* of the diseased tissues may be performed with a knife or scissors.

DERMATITIS PAPILLARIS CAPILLITII.

Synonym.—*Acne-keloid.*

Definition.—*Dermatitis papillaris capillitii* is a rare inflammatory disease, commencing upon the hairy border of the nape of the neck, characterized by papules, papillomatous vegetations and keloidal elevations.

Symptoms.—The disease begins as pinhead-sized papules upon the back of the neck, often extending into the occipital region. These may remain discrete or become confluent, forming either papillomatous outgrowths or keloidal elevations. Interspersed acne pustules are also present. Some areas exhibit permanent loss of hair, while on others tufts of hair spring up from the hypertrophied cicatricial tissue. The disease is chronic and progressive.

Treatment.—The affection is markedly refractory to treatment. Epilation, followed by the application of a dram to the ounce sulphur ointment, constitutes the best treatment.

SYCOSIS.

Derivation.—Σύκωσις, fig-like, from συκον, a fig.

Synonyms.—*Sycosis non-parasitica*; *sycosis vulgaris*; *folliculitis barbæ*; *coccogenic sycosis*.

Definition.—*Sycosis* is a chronic inflammatory disease of

the hair follicles, usually of the bearded region, characterized by papules, pustules, and tubercles perforated by hairs.



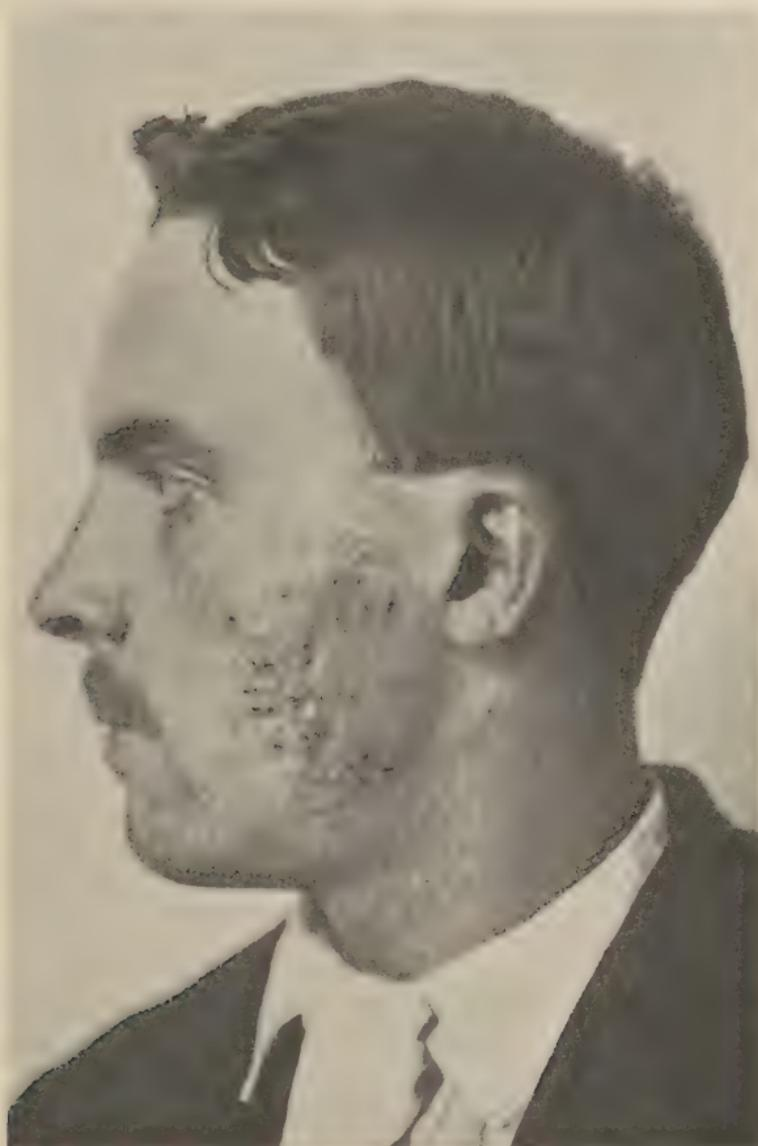

FIG. 23.—SYCOSIS.

Symptoms.—The disease commences by the formation of discrete pinhead- to pea-sized papules or pustules at the sites of hair follicles. The pustules are flat or accumulated and contain a yellowish fluid; they show no disposition to rupture, but dry into crusts. The surrounding skin is reddened, sometimes swollen and infiltrated, and the seat of a variable amount of itching, burning and pain. The pustules are discrete but may be closely aggregated. A hair perforates the center of each lesion. In the beginning the hair is firmly attached, but as suppuration becomes free it is more easily extracted. At times tubercles are present. The eruption comes out in crops, the disease lasting for months or even years.

The affection is confined to hairy regions, particularly the beard and mustache.

Etiology.—The disease obviously occurs only in adult males. It is due to invasion of the follicles by micro-organisms, chiefly the *staphylococcus aureus*, *citreus* and *albus*. Nasal discharge may produce a sycosis of the upper lip.

Pathology.—The pathologic process consists of a folliculitis and perifolliculitis, due to pyogenic cocci. The inflammation is at first perifollicular the follicle only becoming secondarily invaded by serum and pus.

Diagnosis.—Sycosis vulgaris may be confounded with tinea sycosis and pustular eczema. Below is appended the differential diagnosis.

SYCOSIS.

1. A typical case shows small discrete papules or pustules pierced by hairs.
2. Hairs firmly attached until free suppuration occurs. Roots often swollen with pus.

TINEA SYCOSIS.

1. A typical case shows large, lumpy, or nodular tumefactions.
2. Hairs broken and easily extracted. Roots usually dry.

3. Course slow. Little change from week to week.	3. Course rapid. Marked changes from week to week.
4. Mustache frequently affected.	4. Mustache practically never affected.
5. Absence of fungus in hairs.	5. Trichophyton fungus in hairs.

SYCOSIS.

1. Lesions strictly follicular, pierced by hairs.
2. Eruption limited to bearded region.
3. Absence of oozing.
4. Itching slight.

3. Course rapid. Marked changes from week to week.
4. Mustache practically never affected.
5. Trichophyton fungus in hairs.

ECZEMA PUSTULOSUM.

1. Lesions apt to be interfollicular as well.
2. Tends to spread upon non-hairy regions.
3. Oozing marked.
4. Itching more severe.

Prognosis.—Very few cases are incurable. The disease, however, is often refractory to treatment and lasts months or years. Recurrences are common.

Treatment.—Internal remedies, such as iron, arsenic, cod-liver oil, etc., are at times indicated by the general condition of the patient.

External treatment is, however, far more important. An essential step in the local treatment is the systemic *shaving* or *clipping* of the hairs. The beard should be closely clipped with scissors or, better still, shaved every two or three days. When suppuration is free daily *depilation* should be practised.

When the inflammatory signs are marked, soothing lotions such as lotio nigra or saturated solution of boric acid, or ointment of cold cream, oxid of zinc ointment, etc., may be employed. Most cases, however, require more stimulating applications.

Sulphur is here, as in most follicular inflammations, of great value. It is best employed in salve form, although lotions may also be used :

R. Sulph. præcip., gr. xxx-3j
Petrolati, 5j.

A mercurial ointment often acts efficiently:

R. Hydrarg. ammoniat.,	gr. xv-xxx
Petrolati,	3j.

The following formula is highly spoken of:

R. Ichthyol,	3j-3ij
Petrolati,	3j.

A lotion of bichlorid of mercury, $\frac{1}{4}$ to 1 grain to the ounce, sopped on frequently, is often followed by good results.

LUPOID SYCOSIS.

Synonym.—Ulerythema sycosiforme (Unna).

Definition.—An inflammatory disease of the skin, beginning as a sycosis, but leading to atrophy of the hair and sebaceous follicles and atrophic scarring. The disease is very rare.

Symptoms.—In the beginning the case can not be distinguished from an ordinary sycosis. In the course of some months or years the affected hair and sebaceous follicles undergo atrophy, producing permanent baldness of the part and a whitish atrophic scarring. The disease spreads by centrifugal extension, the advancing border being infiltrated, often serpiginous in outline and studded here and there with pustules. Flat vesicles and blebs, attended by intense itching and burning, are apt to develop over the affected area.

The disease involves with predilection the beard, and is inclined to be symmetric.

Pathology.—Obscure. Some believe that there is engrafted upon an ordinary sycosis a tuberculous infection. In

a well-marked case I found nests of dense round-cell infiltration throughout the corium, but no giant cells or tubercle bacilli.

Diagnosis.—It is most apt to be confounded with lupus vulgaris and lupus erythematosus. The chief characters of the disease are an antecedent sycosis, atrophy of follicles, atrophic scarring, centrifugal extension, and vesicle and bleb formation, the disease being limited to the bearded region.

Prognosis.—The disease is refractory to treatment and runs a course of years.

Treatment.—No treatment has been of much avail.

PSORIASIS.

Derivation.—*Φωρα*, the itch.

Synonyms.—Lepra (used by early writers).

Definition.—Psoriasis is a chronic inflammatory disease of the skin, characterized by variously sized reddish, dry, rounded, sharply defined patches, covered with abundant imbricated silvery scales.

Symptomatology.—The disease may occur at any age, but usually manifests itself first in adolescence or early adult life. It invariably begins as small reddish, pinpoint- to pin-head-sized papules, surmounted with minute scales. These increase more or less rapidly by peripheral extension, reaching the size of a dime or dollar and then remaining stationary. The patches are dry, round, sharply defined, more or less elevated and infiltrated, and covered with profuse shining, grayish, whitish, or mother-of-pearl scales, which are superimposed upon one another in an imbricated manner. When removed a reddish base is exposed which exhibits

upon scratching with the nail, punctate hemorrhage (the blood exuding from the abraded hyperemic capillary loops). Serous exudation is never present.



FIG. 24.—TYPICAL PATCHES OF PSORIASIS UPON THE FOREARMS.

The eruption attacks with predilection the extensor surfaces

of the elbows and knees, and the scalp. The trunk and other portions of the body are also frequently involved.

The disease is not attended with any constitutional disturbance. Itching is usually slight, although in some cases it is severe.



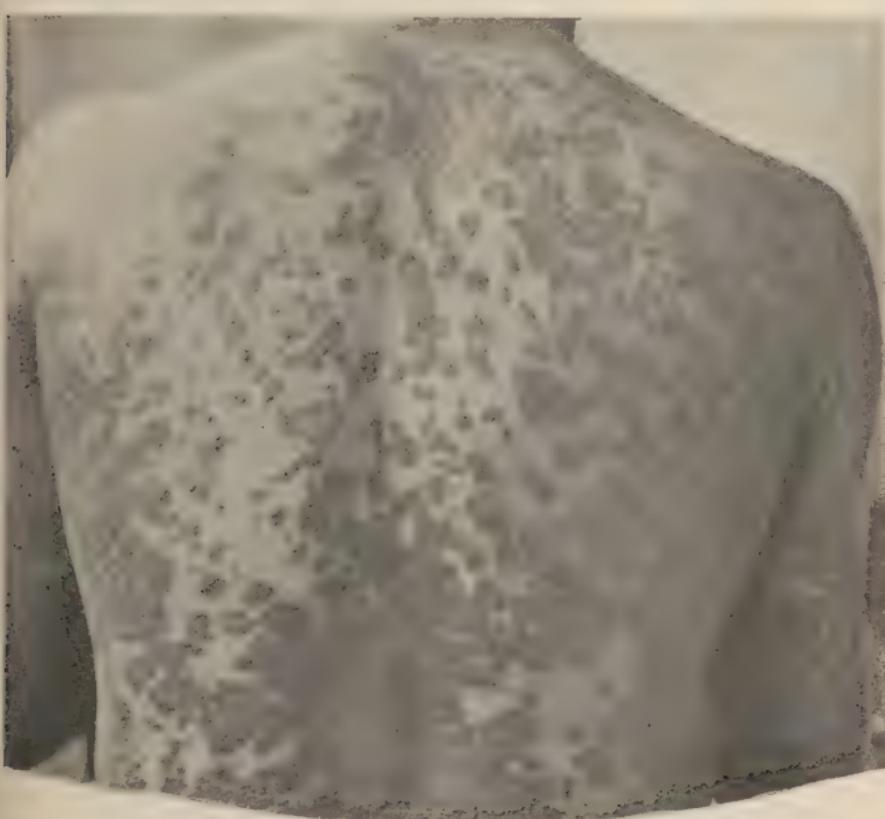

FIG. 25.—AN EXTENSIVE CASE OF PSORIASIS.

According to the size and configuration of the patches, various forms of psoriasis are distinguished.

In *psoriasis punctata* the papules are pinhead-sized.

In *psoriasis guttata* they attain the size and form of drops.

In *psoriasis nummularis* the patches reach the dimensions of coins of various sizes.

In *psoriasis circinata* or *annulata* the centers of the patches clear up, leaving ring-shaped plaques.

In *psoriasis gyrata* annular or semicircular patches coalesce, producing wavy and festooned outlines.

In *psoriasis diffusa* the patches are large and irregular, involving considerable areas of cutaneous surface.

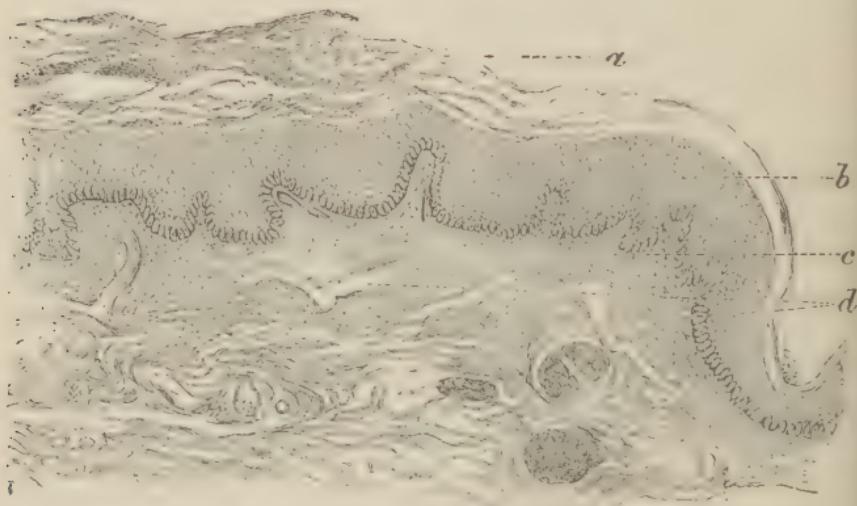

FIG. 26.—PSORIASIS. A PINHEAD-SIZED PAPULE.—(After Crocker.)

a. Scaly cap. *b.* Rete mucosum considerably thickened. *c.* Moderate cell effusion in the papillary layer. *d.* Dilated blood-vessels.

Psoriasis pursues, as a rule, an eminently chronic course. The patches, upon attaining the size of coins, are apt to persist for months or years, in fact, indefinitely. They may, however, disappear either spontaneously or under treatment. After a variable period of freedom another outbreak occurs, the patient being thus intermittently afflicted throughout his life. A few cases are permanently cured. The psoriatic

eruption often undergoes spontaneous improvement during the summer months. The disease is not contagious.

Etiology.—Obscure. The disease occurs as frequently in robust individuals as in the debilitated. Gout and rheumatism are often associated with psoriasis, and are looked upon by some authors as causal. Hereditary predisposition is observed in some cases.

Pathology.—Microscopic examination of a section of psoriatic skin shows:

1. Marked hyperplasia of the mucous layer of the epidermis.
2. Thickening of the horny layer.
3. Increased size of papillæ, due to hyperplasia of inter-papillary projections of the rete.
4. Dilatation of the blood- and lymph-vessels and round-cell infiltration in the papillary layer of the corium.

Diagnosis.—Psoriasis is usually an easily-recognized disease. The affections most likely to be confounded with it are eczema squamosum, the squamous syphilitoderm, and seborrhea of the scalp.

PSORIASIS.

1. Course chronic.
2. Involves with predilection extensor surfaces.
3. Itching moderate or absent.
4. Patches sharply defined.
5. Patches small and round.
6. Eruption always dry.
7. Patches covered with profuse shining, silvery scales.
8. Lesions remain unchanged from month to month.

SQUAMOUS ECZEMA.

1. Course acute, subacute, or chronic.
2. Involves with predilection flexor surfaces.
3. Itching severe.
4. Patches fade into healthy skin.
5. Patches large and irregular.
6. History of previous moisture.
7. Patches covered with sparse, small, yellowish scales.
8. More or less rapid changes in lesions.

PSORIASIS.

1. Negative history.
2. No concomitant signs.
3. Knees and elbows frequently involved.
4. Itching present.
5. Uniformity of lesions, variations in size.
6. Scales abundant, lamellar, and silvery.
7. Beneath scales is an unelevated, reddish patch.

PSORIASIS.

1. Occurs upon scalp and body.
2. Eruption in form of patches.
3. Scales dry and silvery.
4. Base inflammatory.
5. Apt to spread beyond hair border.

SQUAMOUS SYPHILODERM.

1. History of syphilis.
2. Concomitant signs present.
3. Rarely involved.
4. Itching absent.
5. Multiformity of lesions, uniformity in size.
6. Scales scanty and grayish.
7. Beneath scales is an infiltrated, elevated, dull-red papule.

SEBORRHEA CAPITIS.

1. Confined to scalp.
2. Eruption diffuse; involves entire scalp.
3. Scales greasy and dirty yellow.
4. Base pale.
5. Limited to hairy scalp.

Prognosis.—Favorable as far as the disappearance of the existing eruption is concerned, but unfavorable as to ultimate cure. Relapses are the rule, but few cases remaining permanently well.

Treatment.—Both internal and external measures are of importance. Of the internal remedies *arsenic* is by far the most valuable. It has distinct curative properties in many cases, but can not be regarded as a specific, inasmuch as in others it is absolutely useless. It is most likely to succeed in extensive, long-standing, indolent cases. In acute or markedly inflammatory eruptions it is likely to aggravate the disease.

Arsenic may be administered in the form of Fowler's

solution (m iij to x) or arsenious acid (gr. $\frac{1}{4}$ to $\frac{1}{10}$), and should be well diluted and taken immediately after meals.

The *alkalies* are efficient in certain cases of psoriasis, particularly in robust individuals with a gouty or rheumatic diathesis. The most eligible preparation is the liquor potassæ in ten- to twenty-drop doses, well diluted. The acetate of potash in twenty- to thirty-grain doses may also be used with good results.

Potassium iodid is at times found to be serviceable. It may be tried when arsenic fails.

Crocker speaks highly of the salicylates, particularly in rheumatic individuals.

Iron is occasionally of value, and may be employed in psoriasis in anemic and debilitated subjects.

Other remedies that have been used at different times with varying degrees of success are thyroid extract, carbolic acid, turpentine, cantharides, copaiba, etc. In obstinate cases these may be tried, and will occasionally be found to do good where arsenic and other remedies have failed.

Local Treatment.—An essential preliminary to the inauguration of topical treatment is the removal of the scales. It is useless to make liquid or unguentous applications to an impenetrable mass of scales; they must be removed so that the medicaments may be applied directly to the skin surface. Scales may be removed by washing with ordinary soap and water, by frictioning with soft soap or, best of all, by prolonged baths (simple or alkaline) with the use of soap.

The chief local remedies employed in psoriasis are tar, chrysarobin, pyrogallic acid, ammoniated mercury, salicylic acid, etc.

Tar is a valuable application and is usually well borne. Its odor and color are its chief disadvantages. It may be used

in the form of an ointment, paint, or bath. The preparations usually employed are the unguentum picis (officinal tar ointment), oleum cadini (the oil of cade), and oleum rusci (the oil of birch), in the strength of one to four drams to the ounce.

R. Ung. picis, Ol. cadini, or Ol. rusci, . . . ʒ ij
 Adipis or Collodii flex., q. s. ʒ j.
 SIG.—To be used night and morning.

The tar bath is a convenient and efficient method of using this medicament in extensive cases. The patient anoints himself with tar ointment and then steps into a warm bath, in which he remains for about a half hour.

Chrysarobin is the most rapidly efficient remedy at our disposal. It has, however, certain grave disadvantages which restrict its use to selected cases. It stains the skin temporarily and the underclothing permanently. Furthermore, it is liable to set up a severe dermatitis and a conjunctivitis, particularly when used about the face. It may be safely employed in cases with a limited number of large chronic patches upon the body or extremities. It may be incorporated in an ointment or a paint:

R. Chrysarobini, gr. x-ʒ j
 Pulv. amyli,
 Pulv. zinci oxidi, aa ʒ ij
 Petrolati, ʒ iv.

Or—

R. Chrysarobini, gr. x-ʒ j
 Liquor gutta-perchæ (traumaticin) or
 Collodii flex., f ʒ j.

The application should be at first weak and used only over a limited surface. The ointment is to be applied once or twice daily, the paint every two or three days.

Pyrogallic acid ranks in efficiency after chrysarobin, and may be used in the same manner and strength. It stains the underwear, and if used over too great an area may produce fatal poisoning.

Ammoniated mercury and *salicylic acid* both have the advantage of being free from odor and excessive irritation, and may therefore be employed with benefit upon exposed parts, such as the face and scalp.

R. Hydrarg. ammoniat. or Acidi salicylici, gr. x-xxx
Petrolati, 3j.

SIG.—Use night and morning.

PITYRIASIS RUBRA FOLLICULARIS.

Synonym.—Pityriasis rubra pilaris.

Definition.—Pityriasis rubra follicularis is a chronic inflammatory disease characterized by a generalized eruption consisting of small, follicular papules with horny centers.

Symptoms.—The affection often begins as a seborrhea sicca of the scalp or a scaliness of the palms and soles. Later there develop hard, dry, conical, brownish-red papules varying in size from a pinhead to a millet-seed and situated about the hair and sebaceous follicles. These may remain discrete or run together in patches. In a well-marked case a nutmeg-grater sensation is imparted to the finger passed over the surface.

The favorite seats of the eruption are the extensor surfaces of the extremities, particularly the backs of the hands and fingers. The eruption is often general and not uncommonly universal.

Itching is slight or absent. The duration of the disease is variable.

Treatment.—Internally, tonics are to be administered. The remedies employed locally are practically the same as those used in psoriasis—namely, pyrogallic acid, tar, mercury, etc. Baths are often of great value.

PITYRIASIS RUBRA.

Derivation.—*Πίτυρος*, bran.

Definition.—A chronic inflammatory disease of the skin, involving usually the entire surface, characterized by deep redness and profuse and continuous flaky desquamation. The disease is exceedingly rare.

Symptoms.—The affection begins as small reddish, scaly patches, which by coalescence may involve the entire body surface. The skin is uniformly reddened and is covered with whitish and grayish papery scales. Desquamation persists throughout and is a characteristic symptom. The skin is always dry, vesiculation never taking place.

Itching, burning, thickening and infiltration are slight or absent. The patient is sensitive to cold and often complains of chills. The disease lasts for months or years and tends to a fatal termination.

Etiology.—Obscure. It is more common in men than in women, and occurs in adult life.

Pathology.—There are all the signs of a chronic inflammation of the skin, followed by atrophy.

Diagnosis.—The disease may be confounded with squamous eczema, psoriasis, lichen ruber and pemphigus foliaceus.

Prognosis.—Grave.

Treatment.—Unsatisfactory. Locally, inunctions with vaselin and bland oils. Internally, such tonics as cod-liver oil, iron, and quinin.

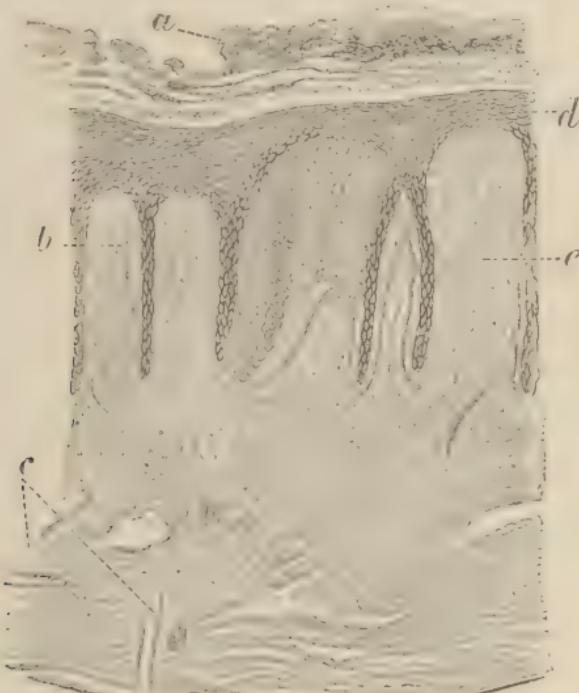

FIG. 27.—PITYRIASIS RUBRA.

a. Scales. *d.* Rete, thinner above but with enormously elongated interpapillary processes. *c.* papilla enlarged vertically and transversely. *b.* papillæ and upper part of corium infiltrated with leukocytes. *e.* Dilated blood-vessels.

DERMATITIS EXFOLIATIVA.

Synonym.—General exfoliative dermatitis.

Definition.—Dermatitis exfoliativa is an acute inflammatory disease, characterized by intense generalized redness followed by profuse desquamation, and accompanied by fever and other constitutional symptoms.

Symptoms.—The onset of the disease is sudden and attended by fever, malaise, and prostration. The eruption, which consists of an intense erythematous efflorescence, may be either diffuse or in patches. Rapid spreading over the entire body soon occurs, followed in a few days by profuse scaling of a flaky character. The skin of the palms and soles may be exfoliated *en masse* as well-marked epidermal casts. The hair and nails may also be shed. Itching and burning are present in varying degrees.

The disease runs its course in a few weeks or months, but is extremely prone to recur, at times observing well-marked periodicity.

A somewhat different type of the disease pursuing a more chronic course, develops at times from a long-standing psoriasis or eczema. The disease is distinctly rare.

Etiology.—Obscure.

Treatment.—The treatment is both internal and external. At the beginning of an attack the patient should receive a brisk saline purge. Quinin in full doses should then be administered. The patient is, of course, to be confined to bed.

Locally, emollient ointments such as are employed in eczema should be used.

In chronic cases arsenic, cod-liver oil and other tonics are of value.

PITYRIASIS ROSEA.

Synonyms.—Pityriasis maculata et circinata; herpes tonsurans maculosus.

Definition.—A self-limited inflammatory disease of the skin characterized by rose-colored erythematous squamous

patches occupying chiefly the trunk, and accompanied by mild constitutional disturbance.

Symptoms.—A primitive patch may precede the eruption by a few days to a week. The eruption comes out more or less rapidly, so that in the course of a week or ten days the trunk and thighs, which are the seats of predilection, may be profusely covered. The lesions consist of pinkish or rose-colored macules and maculo-papules, which increase in size by peripheral extension, many reaching the dimensions of a silver half-dollar. The patches are often oval, their long axes corresponding to the lines of cleavage. Central involution occurs in many patches, giving them a circinate configuration. At this stage the typical lesion presents a yellowish or fawn-colored center, with a pinkish, slightly elevated border covered with furfuraceous scales.

Itching is moderate but in some cases may be severe, particularly at night. Mild elevation of temperature with concomitant febrile symptoms are often present. The disease is rather infrequent.

Etiology.—The cause is unknown. In some respects the disease suggests an acute exanthematous disease.

Diagnosis.—The disease is to be distinguished from tinea circinata, squamous eczema, psoriasis, and the squamous syphiloderm. The acute onset, the rapid progression of the eruption, the extreme superficiality of the lesions, their peculiar shape and coloration, the definite course and spontaneous involution, will usually enable one to make the diagnosis.

Prognosis.—Always favorable. The affection is self-limited, running its course in from four to eight weeks.

Treatment.—For the relief of itching one of the following lotions may be used :

R. Acidi carbolici,	fʒj
Zinci oxidi,	ʒ ij
Glycerini,	fʒ ij
Aquæ,	fʒ vj.

Or—

R. Sodii hyposulphit.,	ʒ vj
Aquæ,	fʒ vj.

Or a salicylic acid or sulphur ointment, ten and thirty grains to the ounce respectively, may be used. It is doubtful whether treatment exerts any curative effect. Quinin and tonics are at times indicated.

ERYSIPelas.

Derivation.—*Eρυθρότ*, red; *πειλα*, the skin.

Synonym.—St. Anthony's fire.

Definition.—Erysipelas is an acute specific inflammation of the skin and subcutaneous tissue, characterized by shining redness, swelling, heat, pain and vesication, and accompanied by fever and constitutional disturbance.

Symptoms.—The disease is usually ushered in with a chill, malaise, headache, and elevation of temperature (102° to 105°). The erysipelatous eruption is highly characteristic. The affected area is sharply defined, of a shining crimson or violaceous hue, elevated above the surrounding skin, and firm, hot and tender to the touch. In addition vesicles or blebs are prone to develop. The patient complains of pain, burning or itching. The eruption tends to spread by peripheral extension, the older parts first undergoing involution. The eruption in any one locality runs its course in four or five days, ending in desquamation. The disease, however, may last for weeks owing to constant extension.

The face is by far the most frequently affected region. In this situation the eruption is extremely apt to spread over the forehead and scalp to the nape of the neck.

Erysipelas ambulans or *migrans* is a variety which tends to subside rapidly in one region, reappearing in another, the whole process continuing for several weeks.

There is a mild *recurrent* form of erysipelas which is prone to attack the cheeks and the alæ of the nose. The constitutional disturbance is mild or entirely absent. The eruption does not tend to spread beyond the face, and gets well in three or four days. It is due to micro-organismal infection through the mucous membranes of the adjacent cavities, particularly the nose.

Etiology.—The affection is due to the introduction into the skin of the *streptococcus erysipelatis*. Depression of the vital forces and the existence of wounds or abrasions act as predisposing causes. In the recurrent variety, due to nasal infection, catarrhal conditions of that organ predispose.

Prognosis.—Favorable in the vast majority of cases. In rare cases abscesses or gangrene may develop. In severe cases death may result.

Treatment.—Internally, tincture of the chlorid of iron, $\text{m}\chi$ every two or three hours; quinin, gr. ij four times a day; and stimulants. Locally, carbolized petrolatum, twenty-five per cent. ichthyol ointment, or compresses wrung out of a dram to the ounce aqueous solution of hyposulphite of soda, etc. When the extremities are involved extension may sometimes be checked by the use of tincture of iodin or the stick of nitrate of silver applied to the spreading periphery.

In the recurrent form the nose and mouth should receive careful treatment, detergent washes such as Dobell's solution being employed.

ERYSIPEROID (*Rosenbach*).

Synonyms.—Erysipelas chronicum ; erythema migrans.

Definition.—Erysipeloid is an inflammatory affection of the skin, resembling to some extent erysipelas, produced by the special micro-organism of decomposing animal matter.

Symptoms.—There are no constitutional phenomena. The disease affects the fingers and hands of scullions, butchers, fish dealers, etc. Its origin is a wound, from which a sharply defined violaceous or dark crimson zone extends. The spreading is much slower than in erysipelas. Itching and burning are often marked. The condition lasts from one to six weeks, and disappears without desquamation.

The causal micro-organism belongs to the order of Cladothrix.

Treatment.—Antiseptic ointments. Ichthyol, twenty-five per cent.; ammoniated mercury, ten per cent., etc.

DERMATITIS.

Definition.—Dermatitis or inflammation of the skin, is a cutaneous disorder characterized by heat, redness, pain and swelling, in other words, by the ordinary phenomena of inflammation. The term is restricted to acute inflammations, the result of known irritants. For purposes of classification and study, several varieties of dermatitis are distinguished :

- (a) Dermatitis traumatica.
- (b) Dermatitis calorica.
- (c) Dermatitis venenata.
- (d) Dermatitis medicamentosa.
- (e) Dermatitis gangrenosa.

DERMATITIS TRAUMATICA.

Under this head are included all forms of mechanical violence to the skin, such as contusions, lacerations, and excoriations (due to friction, scratching, etc.). The traumatism produced by scratching is of most importance to the dermatologist.

DERMATITIS CALORICA.

This form of dermatitis is due to exposure to excessive heat (*dermatitis ambustionis*, burn) or to excessive cold (*dermatitis congelationis*, frostbite, chilblain). In both forms we have, according to the severity of the inflammation, erythema, vesication, or gangrene, accompanied by severe pain.

Treatment of Burns.—Ichthyol, $\frac{1}{2}$ ij, petrolatum, $\frac{3}{2}$ j. Carron oil (equal parts of linseed oil and lime-water). Acidi carbolicum, gr. x, acidi boricum, gr. xxx, petrolatum, $\frac{3}{2}$ j. Powder or solution of bicarbonate of soda.

Treatment of Frostbite.—Rubbing with snow. Stimulating applications, such as turpentine, camphor, iodin, ichthyol, carbolized oil or ointments, etc.

DERMATITIS VENENATA.

This form of inflammation is due to the contact of deleterious animal and vegetable substances. Among these may be mentioned the acids and alkalies, croton oil, mustard, cantharides, anilin dyes, etc. The dermatologist is more particularly interested in the dermatitis produced by poisonous plants, chiefly the *Rhus toxicodendron*, poison ivy or oak, and the *Rhus venenata*, poison sumach or dogwood.

The poisonous principle in these plants is a volatile substance—*toxicodendric acid*.



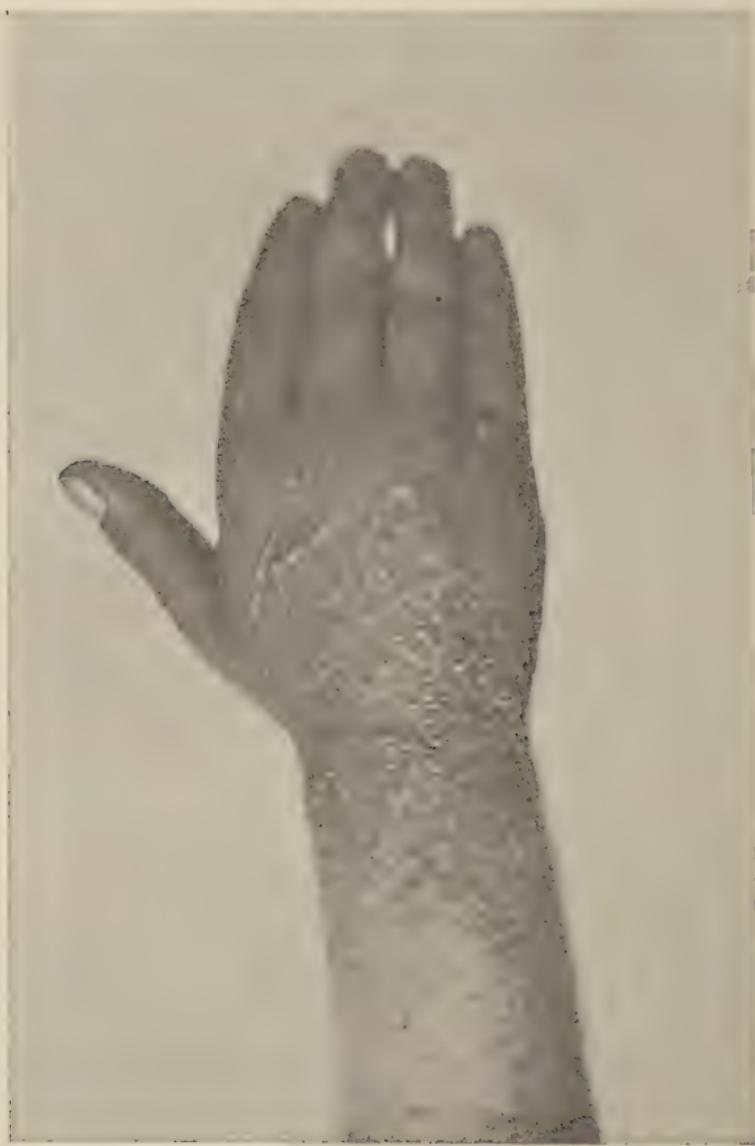

FIG. 28.—IVY POISONING.

Symptoms.—From a few hours to several days after exposure the hands, face, and genitalia (in a typical case) become the seat of innumerable vesicles and blebs, accompanied by swelling and great burning or itching. The eruption is carried to various parts of the body by auto-inoculation. The eruption lasts from one to four weeks, getting well spontaneously. Some individuals are extremely susceptible to ivy poison; so much so that proximity without contact suffices to bring on an attack. Other individuals enjoy comparative immunity. The treatment consists of the application of mildly astringent and sedative lotions and ointments. The following are among the most valuable preparations:

1. Fluid extract of grindelia robusta, fʒj to water fʒiv.
2. Saturated solution of boric acid.
3. Sodium hyposulphite, ʒj to water fʒj.
4. Bromin, mʒ x–xv to olive oil fʒj.
5. Equal parts of lotio nigra and aquæ calcis.
6. Carbolic acid, gr. x; petrolatum, ʒj.
7. Boric acid, gr. xxx; petrolatum, ʒj.

DERMATITIS MEDICAMENTOSA (Drug eruptions).

This class includes eruptions due to the ingestion or absorption of certain medicaments. Drug eruptions are favored by (*a*) idiosyncrasy, (*b*) excessive cutaneous elimination, (*c*) imperfect renal and intestinal elimination (often due to renal or cardiac disease), (*d*) large doses, (*e*) long-continued administration. Individual susceptibility is the most important factor. The eruption may be macular, papular, vesicular, urticarial, bullous, or hemorrhagic.

The following is a list of the drugs most likely to produce eruptions: Antipyrin, arsenic, belladonna, bromids, chloral, copaiba, cubebs, digitalis, iodids, mercury, opium, quinin, salicylic acid, etc.

Antipyrin.—Out of fifty-two cases collected by Spitz, forty-one were morbilliform, four urticarial, and seven erythematopapular. Eruptions prone to itch and desquamate. Not uncommon.

Arsenic.—Urticarial eruption most frequent; may, however, be erythematous, papular, or vesicular. Extensive pigmentation may follow long-continued use of arsenic; herpes zoster thought to be produced by it at times. Eruption rare.

Belladonna.—Erythematous eruption resembling scarlatina. Not uncommon.

Bromids.—Pustular (acneiform) eruption most frequent. In children, reddish-brown, fungating nodules are quite characteristic. Macular, papular, and bullous eruptions may occasionally occur. Eruption common.

Chloral.—Papular, erythematous, and urticarial eruptions most common; sometimes pustular or hemorrhagic. Eruption occasional.

Copaiba.—Usually maculo-papular; sometimes scarlatinoid or morbilliform. Eruption not uncommon.

Cubeba.—Same as copaiba. Eruption uncommon.

Digitalis.—Scarlatiniform; maculo-papular. Eruption is rare.

Iodids.—May be erythematous, papular, pustular, bullous, hemorrhagic, or urticarial. The eruption is usually pustular (acneiform); bullous eruption next in frequency. Common.

Mercury.—Erythematous (scarlatinoid) and erysipelatous. Eruption unusual.

Opium.—Maculo-papular and urticarial; may resemble measles or scarlet fever. Eruption uncommon.

Quinin.—Of sixty cases analyzed by Morrow thirty-eight were erythematous, twelve urticarial, five purpuric, and two vesicular and bullous. The erythema is usually scarlatinoid, but may be morbilliform. There is usually desquamation. Eruption rather rare.

Salicylic Acid.—Erythematous and urticarial. Occasionally purpuric, vesicular, or bullous. Eruption uncommon.

DERMATITIS GANGRENOSA.

Synonym.—Sphaceloderma.

DERMATITIS GANGRENOSUM INFANTUM.

Synonyms.—Varicella gangrenosa; multiple disseminated gangrene of the skin in infants.

Definition.—A gangrenous affection following varicella and other pustular affections in children.

Symptoms.—Following in the wake of varicella or simple pustular dermatoses, there occur crusted pea- to coin-sized pustules with inflammatory areolæ, resembling vaccination lesions. In a short time the crusts are thrown off with a slough, leaving a distinct ulceration. There may be fever, vomiting, diarrhea, lung complications, and symptoms of pyemia. Indelible scars are left.

Prognosis.—Guarded. Depends upon age, number of lesions, and character of complications.

Treatment.—Supportive. Crocker advises quinin in one-

or two-grain doses in milk every four hours. Complications should be treated as they arise. Locally, antiseptic applications.

SYMMETRIC GANGRENE.

Synonyms.—Raynaud's disease; local asphyxia; spontaneous gangrene.

Definition.—A local arterial ischemia, generally followed by asphyxia, occurring at the periphery of the circulation and producing symmetrically distributed gangrene of the skin and other tissues in the affected region (Crocker).

Symptoms.—Usually after exposure to cold the fingers and toes (and sometimes the nose and ears) become hard and livid and the seat of tingling and numbness, later, shooting pains. Slowly or rapidly a blackish discoloration sets in, the process varying in duration from a few hours to several weeks. The whole or part of the tissues then slowly sloughs away.

When the patient is debilitated or the affected areas large, death may result.

The disease is probably of neurotic origin.

Etiology.—Exposure to cold is the most frequent cause. The affection has been observed to follow diphtheria, typhoid fever, scarlatina, measles, malaria, syphilis, and diabetes.

Prognosis.—In extensive cases in the very old or young the prognosis is serious. When the affected areas are small the prognosis is good, but there is tendency to recurrence.

Treatment.—When seen early, galvanism with one electrode applied to the spine and the other immersed with the affected part in water, is the best treatment. Friction with stimulating liniments, as for frostbite, is also of value.

DIABETIC GANGRENE.

In advanced cases of diabetes mellitus localized cutaneous gangrene may occur. The process is apt to begin as a bleb, which dries, forms a crust, and is thrown off with the underlying sphacelated skin, leaving a granulating ulcer. The process is apt to attack the middle of the extremities (calves, etc.) rather than the fingers or toes.

FEIGNED ERUPTIONS.

Feigned or artificial eruptions are sometimes seen in hysterical women, criminals, mendicants, etc. They are designed to excite sympathy and charity or are prompted by some morbid idea or other. The dermatitis may be erythematous, bullous, or gangrenous, and is produced by acids, caustics, friction, etc. The peculiarities of feigned eruptions are : (a) Their oddity or deviation from the ordinary types of skin disease ; (b) their sharp definition ; (c) their limitation to regions accessible to the hands.

FURUNCULUS.

Derivation.—*Furunculus* (L.), a knave.

Synonyms.—Boil ; furuncle.

Definition.—A furuncle is an acute circumscribed inflammation of a sebaceous or hair follicle, ending in suppuration and the extrusion of a central necrotic mass.

Symptoms.—A furuncle begins as a painful, deep-seated induration, which gradually approaches the surface, showing itself as a rounded or acuminate reddish prominence. In the course of a few days softening takes place, with the formation

of a central slough or "core." The resulting depression heals up by granulation with the production of a slight scar. When no suppuration or necrosis takes place the lesion is termed a "blind boil."

Around one furuncle as a focus numerous satellites are apt to form. This may be due to external auto-inoculation or lymphatic transmission. *Furunculosis* is a condition in which there are intermittent outbreaks of boils extending over a period of weeks or months. This condition is not infrequently seen in diabetes and Bright's disease.

Etiology.—Boils are due to the introduction of specific microbes into the hair or sebaceous follicles. Impoverished health renders the soil favorable, but it does not produce furuncles *per se*. Uncleanliness, itching dermatoses (promoting scratching), and certain occupations (tar and petroleum workers) all favor the development of boils.

Pathology.—The process consists of a dense leukocytic infiltration around a sebaceous or hair follicle, with thrombotic obstruction of the capillary blood-vessels and a central necrosis. The exciting organism is a pyogenic microbe, usually the *staphylococcus pyogenes aureus*.

A similar condition affecting the sweat-glands is considered under the head of "hidradenitis suppurativa."

Diagnosis.—The ordinary characteristics of a boil are too well known to require discussion here.

Prognosis.—In single furuncles, good. Furunculosis may long remain refractory to treatment.

Treatment.—Single lesions should be incised as soon as the first evidences of suppuration occur.

Abortive applications—such as carbolic acid, nitrate of silver, tincture of iodin—fail, as a rule, to abort, although they may do good as counter-irritants. A twenty-five per cent.

ichthyol plaster protects the boil and tends to prevent auto-inoculation. An excellent method is to apply hot boric-acid compresses covered with oiled silk. The use of this lotion upon the surrounding skin lessens the liability to further follicular infection.

In the treatment of furunculosis the urine should be carefully examined to determine whether or not diabetes or Bright's disease exists. The lesions should be treated surgically as early as possible. In obstinate cases tonics and sulphid of calcium (gr. $\frac{1}{4}$ q. i. d.) may be tried.

CARBUNCULUS.

Derivation.—Diminutive of *carbo*, a live coal.

Synonyms.—Anthrax benigna; carbuncle.

Definition.—Carbuncle is an acute phlegmonous inflammation of the skin and subcutaneous tissue, characterized by multiple foci of necrosis and sloughing of the superimposed integument.

Symptoms.—There is, as a rule, but one lesion present, having for its seat of predilection the neck or back. It begins as a flat, painful infiltration, varying in size from a chestnut to an orange. The skin is of a violaceous hue and board-like. At the end of a week or ten days the overlying integument sloughs in numerous points, exposing to view grayish-yellow necrotic masses, from which a sanguous pus exudes. This cribriform appearance is characteristic of carbuncle. Later, the entire superjacent skin becomes gangrenous, and, being thrown off with the necrotic masses, leaves a gaping ulceration, which heals up by granulation with the production of a permanent scar.

The process is usually accompanied by chill, fever, and prostration. In the old and debilitated a fatal septicemia may develop.

Etiology.—Occurs usually after the fortieth year. The same predisposing causes are operative as in furuncle—namely, diabetes, general debility, etc. The exciting cause is the introduction into the skin of a pyogenic micro-organism.

Pathology.—The process begins in the sebaceous or hair follicles. Suppuration occurs simultaneously in numerous adjacent foci. The skin and subcutaneous tissue are enormously swollen and have imbedded in them the yellowish-white necrotic plugs. The process extends laterally and vertically, and ends in a gangrene of the entire area.

Diagnosis.—In the beginning only may furuncle and carbuncle be confounded :

CARBUNCLE.

1. Occurs usually in late adult life.
2. Favorite situation, neck or back.
3. Chestnut- to orange-sized.
4. Surface flat.
5. Skin board-like or brawny.
6. Multiple suppurating openings.
7. Terminates in gangrene.
8. Marked constitutional disturbance.

FURUNCLE.

1. Occurs at any age.
2. Indefinite localization.
3. Pea- to cherry-sized.
4. Surface round or conical.
5. Ordinary inflammatory induration.
6. Single opening.
7. Heals after extrusion of "core."
8. As a rule, absent.

Prognosis.—Always guarded. Carbuncle upon the head or face is more serious than in other localities. In the aged and debilitated and in diabetics and alcoholics the prognosis is grave.

Treatment.—Various methods have been employed.

Most authors favor parenchymatous injections of strong caustics rather than making crucial incisions. Crocker recommends the injection of glycerin and carbolic acid, one to two or four, as soon as suppuration begins. Wood and Taylor advise the injection of pure carbolic acid into various portions of the sloughing area. The stick of caustic potash may be bored into the openings of the carbuncle. After gangrene has occurred antiseptic applications, such as hot boric-acid compresses, are useful. When septicemic symptoms become marked it is justifiable to excise the entire affected area. This is usually followed by prompt improvement in the symptoms.

Nutritious food and stimulants are necessary to sustain the strength. Morphin and chloral are usually demanded to relieve pain and produce sleep.

EQUINIA.

Derivation.—*Equus*, a horse.

Synonyms.—Glanders; farcy.

Definition.—Equinia is a contagious specific disease derived from horses, characterized by constitutional disturbance and lesions of the respiratory and cutaneous systems.

Symptoms.—The site of inoculation is marked by an inflammatory papule or pustule, which soon degenerates into a ragged, undermined, spreading ulcer, with accompanying lymphangitis and glandular swelling. Later, numerous cutaneous and subcutaneous nodules develop, which break down and discharge (farcy buds). There is usually nasal ulceration, with a foul-smelling discharge. Most cases run an acute course, ending in death. Those that last several months

have a better chance to recover. The constitutional symptoms are fever, prostration, joint pains, and a typhoidal state.

Pathology.—The disease is due to the glanders bacillus (*Bacillus mallei*).

Prognosis.—In the acute form nearly all die; in the chronic form fifty per cent. recover.

Treatment.—Destruction of lesion by curet or caustics. In chronic cases quinin in large doses and stimulants.

ANTHRAX.

Synonyms.—Pustula maligna; charbon.

Definition.—Anthrax is a specific disease produced by the bacillus anthracis, characterized by gangrenous carbuncle-like cutaneous lesions.

Symptoms.—The lesion begins as a hemorrhagic bulla or pustule, beneath which a gangrenous eschar with a dusky red infiltrated areola forms. The surrounding skin is markedly edematous and the neighboring lymphatic glands enlarged. The lesions may be one or more, and are usually situated upon the face, hands, or neck. The constitutional symptoms consist of chill, vomiting, fever (104° or more), and pains in the head and bones. Later there may be typhoidal symptoms, and death in two or three days.

Etiology.—The disease is more often derived from the bodies of animals affected with splenic fever than from the living animals themselves; therefore butchers, tanners, wool sorters, etc., are the usual victims.

Pathology.—The exciting cause is the bacillus anthracis, which, after the first day, may be found in the blood and all the secretions.

Diagnosis.—The distinctive features are a gangrenous patch with vesicular border surrounded by great edema and infiltration, and severe constitutional symptoms. The occupation of the patient is an important factor.

Prognosis.—The disease is fatal in about thirty-three per cent. of cases.

Treatment.—Early free excision. Supportive treatment.

POSTMORTEM PUSTULE.

Synonym.—Dissection wound.

Definition.—Postmortem pustule is a condition resulting from infection from the cadaver, and is characterized by an inflammatory lesion at the point of inoculation, and occasionally lymphangitis, lymphadenitis and slight constitutional disturbance.

Symptoms.—Inoculation takes place at the site of a cut or abrasion. An itchy red spot is followed by the development of a vesico-pustule with a broad, painful, inflammatory areola. Suppuration goes on beneath the crust which reforms as soon as removed. The lymphatic vessels and glands may be affected, and there is often slight fever and malaise.

Treatment.—Curetting or cauterization of the pustule, followed by antiseptic dressings.

Postmortem tubercle will be considered under the head of “Tuberculosa Verrucosa Cutis.”

AINHUM.

Derivation.—From a native term meaning “to saw.”

Definition.—Ainhum is a tropical endemic disease characterized by a slow, spontaneous amputation of the little toe.

Symptoms.—The affection occurs almost exclusively in Africans and Hindoos. It begins as a circular furrow in the digito-plantar fold of the little toe. This slowly increases in depth until the digit is constricted as by a ligature, when the distal portion swells up and is slowly thrown off by dry gangrene. This is accomplished usually in the course of from five to ten years.

Etiology and Pathology.—Obscure.

Treatment.—In the beginning cure may result from a severing of the constricting band. In advanced cases amputation is required.

TINEA TRICHOPHYTINA.

Derivation.—*Tinea*, a moth-worm ; *οπίζ*, hair ; *φυτόν*, a vegetation.

Synonym.—Ringworm.

There are three varieties :

1. Tinea circinata—ringworm of the body.
2. Tinea tonsurans—ringworm of the scalp.
3. Tinea sycosis—ringworm of the beard.

TINEA CIRCINATA.

Synonyms.—Ringworm of the body ; herpes circinatus ; tinea trichophytina corporis.

Definition.—Tinea circinata is a contagious, vegetable, parasitic disease due to the trichophyton fungus and characterized by annular vesiculo-squamous patches upon the body surface.

Symptoms.—The disease begins as one or several rounded or irregular pea-sized, hyperemic, scaly patches. In a few days these assume a circular shape with minute papules or vesicles around the circumference.

Peripheral spreading and central healing progress hand in hand, so that the patches when fully developed are distinctly



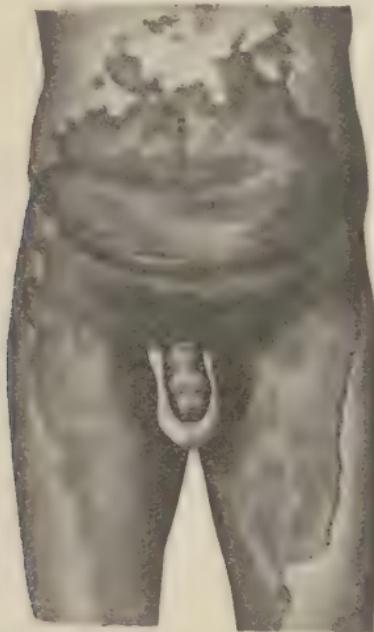

FIG. 29.—TINEA CRURIS.—(After Piffard.)

annular or ring-shaped. They are usually coin-sized, of a dull pinkish or reddish color, with slightly elevated borders which exhibit a branny desquamation. The confluence of neighboring patches may occur with the production of gyrate lesions. But two or three patches are, as a rule, present.

Itching is usually slight. The face, neck and backs of hands are the most frequent seats.



FIG. 30.—*TINEA CIRCINATA*, $\times 700$.—(*Atho Kaposi*.)

In *tinea cruris* (*eczema marginatum*, *tinea trichophytina cruris*) the clinical appearances are so much modified as to frequently simulate an eczema intertrigo. The patches are large, diffuse, of a dull or brownish-red color, with a well-defined marginated and at times slightly elevated border. Outlying circinate patches are usually present.

The eruption spreads with remarkable rapidity, successively involving the thighs, groins, genitals, mons veneris and nates. Eczema is apt to complicate the affection. The itching is often severe, particularly at night.

Tinea Trichophytina Unguium (*Onychomycosis*, *Ringworm of the Nail*).—Occasionally the nails are invaded by the ring-worm fungus. They become opaque, white, thickened, and soft or brittle. Two or three nails are usually affected. The disease runs a chronic course and is refractory to treatment.

Pathology.—The fungus is found in the epidermis, particularly in the corneous layer. Mycelium is abundant, spores scanty. The former consists of long, slender, sharply contoured, bifurcated, jointed threads. The spores are rounded, highly refractive bodies varying from $\frac{1}{1000}$ to $\frac{1}{600}$ of an inch in diameter.

Diagnosis.—*Tinea circinata* may be distinguished from eczema, psoriasis, and seborrhea by the superficial character of the lesions, their annular configuration, the history, course and finally and conclusively by the microscopic examination.

Method of Examining for the Fungus.—Epidermic scales are scraped off with a knife and placed on a microscopic slide with a drop of caustic potash (20 to 40 per cent.). A cover-glass is then applied, with sufficient pressure to flatten out the scales. The fungus is best studied with an oil-immersion lens, although it can be seen with the dry system.

Prognosis.—As a rule, the affection yields promptly to treatment. Tinea cruris is more rebellious than the ordinary form.

Treatment.—The treatment consists in the use of parasiticide ointments and lotions. Mercury, sulphur, beta-naphthol, resorcin, tar, and chrysarobin are all valuable. An efficient formula is :

R. Hydrarg. ammoniat.,	gr. xx-xl
Ung. zinci oxidii,	3j.

Hyposulphite of sodium (5j to aqua f5j) and bichlorid of mercury (gr. j-iiij to aqua f5j) are useful applications, especially in tinea cruris.

TINEA TONSURANS.

Synonyms.—Ringworm of the scalp; herpes tonsurans; tinea trichophytina capitis.

Definition.—Tinea tonsurans is a contagious vegetable parasitic disease due to the trichophyton fungus, and characterized by circumscribed areas of partial baldness, with evidence of disease of the hairs.

Symptoms.—The disease begins as small, rounded, reddened scaly patches, occurring upon any portion of the hairy scalp. Soon the follicles become invaded and circumscribed hair-fall results. Typical lesions consist of partially bald, discrete, rounded, coin-sized, slightly reddened patches covered with grayish scales. The follicles are prominent, producing a "goose-flesh" appearance. The hairs are lustreless and consist of "broken or gnawed-off stumps." They lie loosely in the follicles and are easily extracted.

In rare cases ringworm may affect the scalp diffusely, with-

out the production of circumscribed patches (*disseminated ringworm*).

The only subjective symptom is itching, which is usually of a mild character. The disease occurs almost exclusively



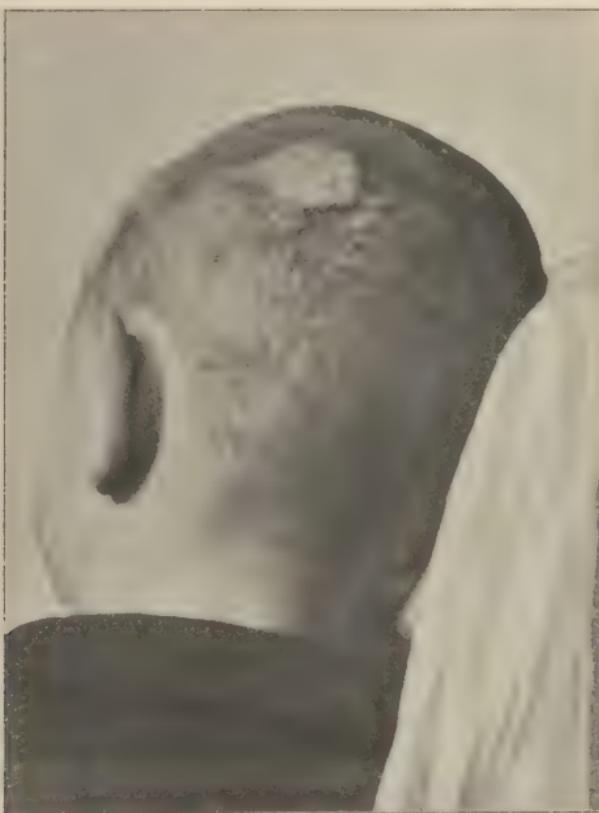

FIG. 31.—RINGWORM OF THE SCALP.

in children. In adults it is so rare as to constitute a dermatologic curiosity.

The course of the affection is extremely chronic. When cure results, full restoration of hair takes place.

Tinea kerion is a highly inflammatory ringworm termin-

ating in suppuration. The patches are reddish or yellowish, raised, edematous, and boggy; they are honeycombed with distended openings of hair follicles, through which exudes a yellowish pus. Burning, itching, tenderness, and pain are present in a variable degree. The suppuration of a ring-

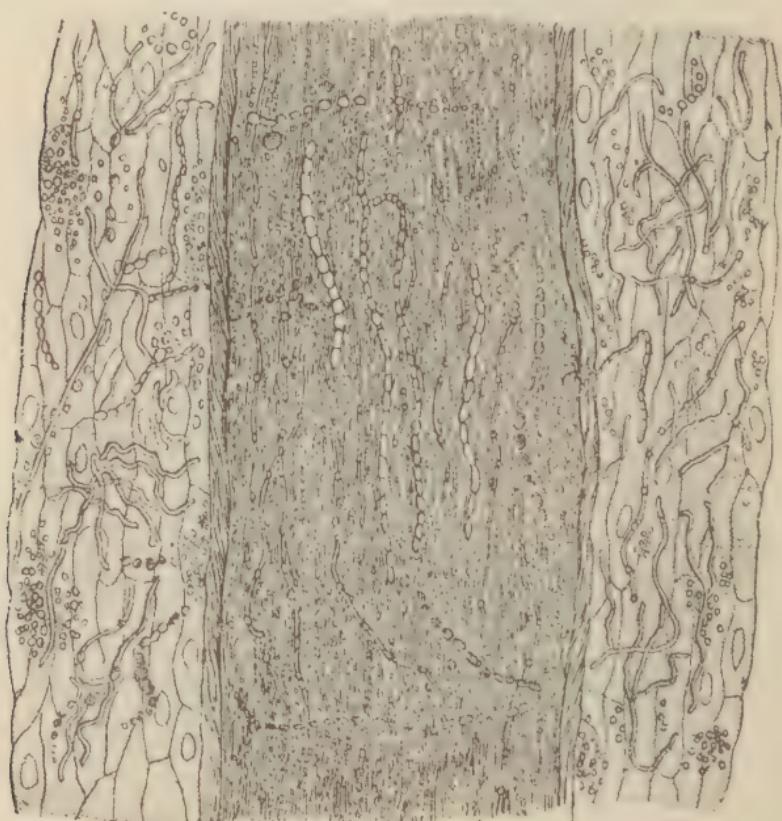

FIG. 32.—HAIR AND ROOT SHEATH IN TINEA TONSURANS. $\times 700$.
(After Kaposi.)

worm hastens its cure, but is apt to destroy the follicles and produce permanent baldness.

Etiology.—The cause of the disease is the trichophyton

fungus. Ringworm is essentially a disease of childhood. The affection is communicated from one child to another by means of caps, brushes, combs, towels, etc. It may also be contracted from the lower animals, such as the cat, dog, horse or ox.

Tinea circinata in the adult may produce tinea tonsurans in the child and *vice versa*.

Pathology.—The fungus is found in the hair, the hair-follicle, and the epidermis. In this form of the disease the spores are extremely abundant in the hair, producing under the microscope a fish-roe appearance. The mycelium is scanty or absent. The hair is prepared by immersion in liquor potassæ and is examined without staining. Only broken-off hairs are to be selected for examination.

Diagnosis.—The characteristic features of tinea tonsurans are circumscribed patches of partial baldness, grayish scales, goose-flesh appearance, broken off stumps of hair, and the presence of the fungus.

These points will enable one to distinguish the disease from eczema, psoriasis, and seborrhea. The differential diagnosis from alopecia areata is here appended:

TINEA TONSURANS.

1. Slow and insidious onset.
2. Patches are—
 - (a) Covered with "broken-off stumps."
 - (b) More or less reddened.
 - (c) Rough and scaly.
 - (d) Follicles prominent; goose-flesh appearance.
3. Trichophyton fungus present.
4. Occurs almost exclusively in children.

ALOPECIA AREATA.

1. Rapid onset.
2. Patches are—
 - (a) Totally devoid of hair.
 - (b) Pale and whitish.
 - (c) Smooth and soft.
 - (d) Follicles contracted.
3. Absence of fungus.
4. Common in adolescence and adult life.

Prognosis.—As to ultimate cure, favorable. As to duration, guarded. Most cases persist from six months to one and a half years.

Treatment.—The treatment consists of (1) daily soap and hot-water cleansing, (2) epilation of diseased hairs, and (3) application of parasiticide ointments and lotions. The scalp will bear remedies of greater strength than the non-hairy surfaces.

The choice of the parasiticide is not a matter of importance. It is the persevering and thorough use of the same that brings success.

Any of the following ointments may be used :

R.	Beta naphthol,	3j
	Petrolat.,	3j.
R.	Resorcini,	3j
	Petrolat.,	3j.
R.	Hydrarg. ammoniat.,	3j
	Petrolat.,	3j.
R.	Acidi carbolici,	gr. xx
	Petrolat.,	3j.
R.	Sulph. præcip.,	3j to 3ij
	Petrolat.,	3j.
R.	Chrysarobin,	gr. xl
	Petrolat.,	3j.

(To be used cautiously in rebellious cases.)

Or, one may employ such lotions as—

R.	Hydrarg. chlor. corrosiv.,	gr. ij–iv to aq. f 3j.
R.	Sodii hyposulph.,	3j to aq. f 3j.

The applications are to be made twice daily. Epilation is to be practised each day, the short, stumpy hairs being removed with a broad, flat-bladed forceps.

The microscope should be repeatedly brought into requisition before any case is pronounced cured.

TINEA SYCOSIS.

Derivation.—*Σύκος*, a fig.

Synonyms.—Barber's itch; parasitic sycosis; tinea trichophytina barbae; ringworm of the beard.

Definition.—Tinea sycosis is a contagious vegetable parasitic affection due to the trichophyton fungus, and attacking the hairs and hair-follicles of the bearded region.

Symptoms.—The disease begins as small, rounded, scaly, reddish patches (*tinea circinata*). The hairs and their follicles soon become invaded with the production of swelling and induration and the appearance of nodular or lumpy tumefactions. Numerous pustules mark the sites of the hair-follicles. These soon rupture and give exit to a yellowish pus, which dries in the form of crusts. The hairs are dry and brittle, and either break off or fall out.

The chin, neck, and submaxillary region are the regions most frequently affected. The upper lip is almost never attacked.

Itching and burning are present in varying degrees.

The disease, when untreated, persists indefinitely. Unless treatment is extremely thorough, relapses are liable to occur.

Etiology.—The disease is due to the invasion of the hair-follicles by the trichophyton fungus. The affection is usually

acquired in the barber shop. The disease, however, is not infrequently contracted from horses and cattle. When acquired from such sources it is apt to be more severe.



FIG. 33.—TINEA SYCOSIS.

Pathology.—Both the hair and the hair follicles contain the fungus. As in tinea tonsurans the spores greatly pre-

dominate over the mycelium. Secondary inflammation of the follicles and surrounding tissues, with swelling, infiltration, and suppuration, are present in well-marked cases.



FIG. 34.—TINEA SYCOSIS. $\times 700$.—(After Kaposi.)

Diagnosis.—The chief affection to be differentiated is ordinary sycosis.

TINEA SYCOSIS.

1. A typical case shows large, lumpy, or nodular tumefactions.
2. Hairs broken and easily extracted. Root usually dry.
3. Course rapid. Marked changes from week to week.
4. Upper lip almost never involved.
5. Trichophyton fungus in hairs.

SYCOSIS.

1. A typical case shows small, discrete pustules pierced by hairs.
2. Hairs firmly attached until free suppuration occurs. Roots often swollen with pus.
3. Course slow. Little change from week to week.
4. Upper lip frequently involved.
5. Absence of fungus in hairs.

Prognosis.—The disease is at times rebellious to treatment, although most cases get well in one or two months. Relapses are common.

Treatment.—The treatment consists of epilation and the use of parasiticide applications. Crusts should be softened with bland oils and then removed with soap and warm water, after which the part should be shaved. Shaving and epilation of the diseased hairs should then be practised upon alternate days.

The following applications are all efficient :

R. Sulphur. præcip., 3j
Petrolat., 3j.

R. Hydarg. sulphat. flav., gr. xxx
Petrolat., 3j.

R. Sodii hyposulph., 3j
Aqua, f 3j.

R. Hydarg. chlor. corrosiv., gr. j
Aqua, f 3j.

These should be applied two or three times a day.

TINEA VERSICOLOR.

Synonyms.—Pityriasis versicolor; chromophytosis.



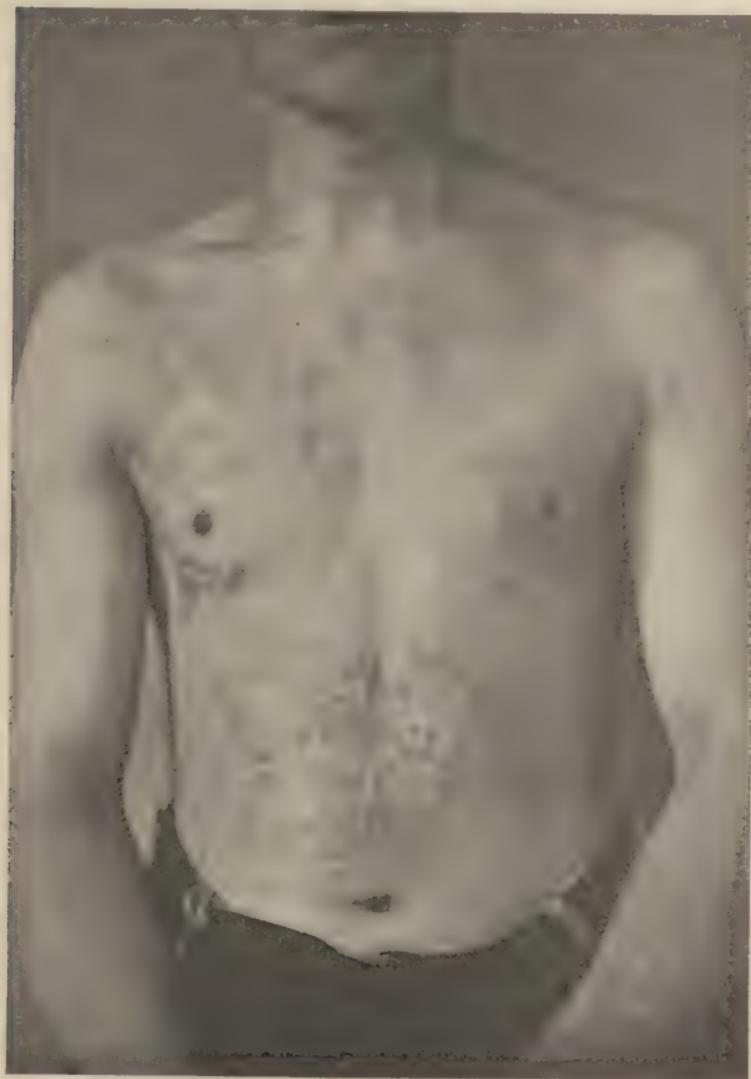

FIG. 35.—TINEA VERSICOLOR.

Definition.—Tinea versicolor is a vegetable parasitic dis-

case, due to the *microsporon furfur*, characterized by furfuraceous, yellowish, macular patches, occurring chiefly upon the trunk.

Symptoms.—The disease begins as pinhead- to pea-sized yellowish macules, scattered over the affected region. These, in the course of a few weeks or months, increase in size and coalesce, with the production of large patches. The patches are irregular in shape with sharply defined edges. The color is usually fawn-hued, although it may vary from a pale yellow to a brown: Occasionally it has a distinct pinkish tint. The affected area is covered with a fine, furfuraceous, mealy scaling. When this is not apparent it may be made evident by scratching the surface with the finger-nail.

The eruption is usually confined to the trunk, particularly the chest and interscapular region. The neck, axilla, arm, and in rare cases the face, may also become involved. Itching of a mild character is usually present.

Tinea versicolor pursues a chronic course, lasting, untreated, for months and years. The disease, with rare exceptions, is confined to adults. It is but slightly contagious.

Etiology.—The disease is due to the presence and growth in the skin of the *microsporon furfur*.

Pathology.—The corneous layer is permeated with a luxuriant growth of mycelium and spores. The mycelium consists of short, jointed, and angular threads, which may be clear or contain spores. The spores are rounded, highly refractive bodies, varying in size from a nine-hundredth to a three-hundredth of an inch in diameter. In *tinea versicolor* there is a characteristic tendency of the spores to become aggregated in masses.

Diagnosis.—*Tinea versicolor* may easily be distinguished from chloasma, vitiligo, and the macular syphiloderm by at-

tention to the character and distribution of the eruption. In doubtful cases the microscope will decide the question.

Prognosis.—The disease responds promptly to treatment. Relapses are not infrequent.

Treatment.—The treatment is rapidly efficient, a few weeks sufficing in most cases to establish a cure.

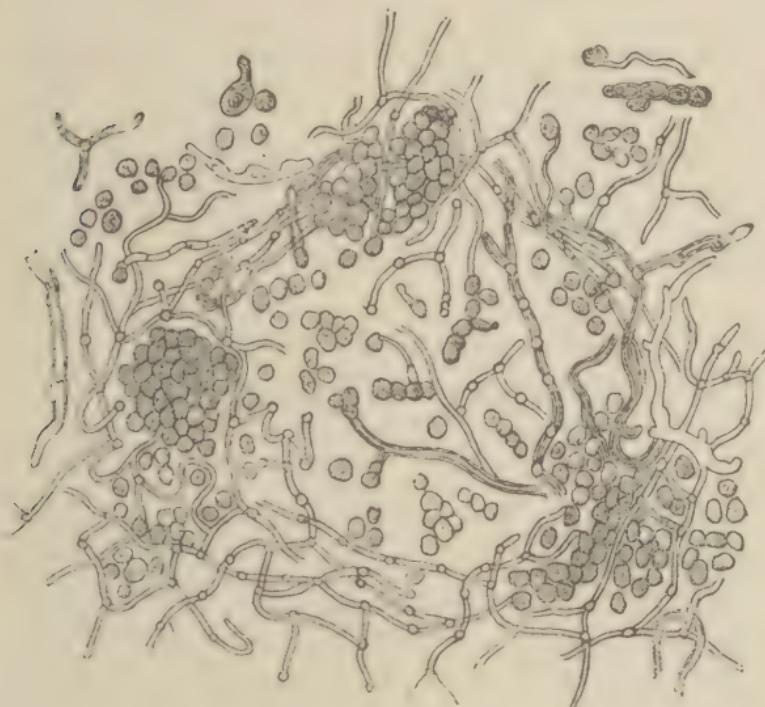

FIG. 36.—MICROSPORON FURFUR. $\times 700$.—(After Kaposi.)

The treatment consists of friction with soap and hot water (or, better still, *sapo mollis*), followed by the application of a parasiticide.

Lotions or ointments may be employed. Sulphur, mercury, tar, resorcin, etc., are among the most efficacious remedies.

R. Sulph. præcip., 3j
 Acidi salicylici, gr. xx
 Adipis benzoat., 3j.
 SIG.—Rub in twice a day.

Solutions of hyposulphite of sodium (3j to f3j) and bichlorid of mercury (gr. j–iv to f3j) are easy of application and eminently useful.

It is well to continue the treatment for some time after apparent cure in order to preclude the possibility of relapse.

TINEA FAVOSA.

Derivation.—*Favus*, a honey-comb.

Synonym.—Favus.

Definition.—Tinea favosa is a contagious vegetable parasitic disease, due to the Achorion Schönleinii, characterized by cup-shaped, sulphur-yellow crusts perforated by hair.

Symptoms.—The usual seat of the disease is the scalp. The disease begins as a diffuse or circumscribed superficial inflammation with scaling, soon followed by the appearance of pinhead-sized, yellowish crusts seated about the hair-follicles. The crusts increase to the size of peas, when they acquire the characteristics of the “favus-cup” or scutulum. The typical favus-cup is split-pea sized, rounded, umbilicated, penetrated by a hair, and of a sulphur-yellow color. It is usually friable, crumbling between the fingers like dry mortar. When dislodged from its bed there is exposed to view a reddened, shining, atrophic, cup-shaped, often suppurating excavation which heals up with the production of a scar. As a consequence, more or less permanent baldness results.

The crusts may be discrete or confluent, forming thick,



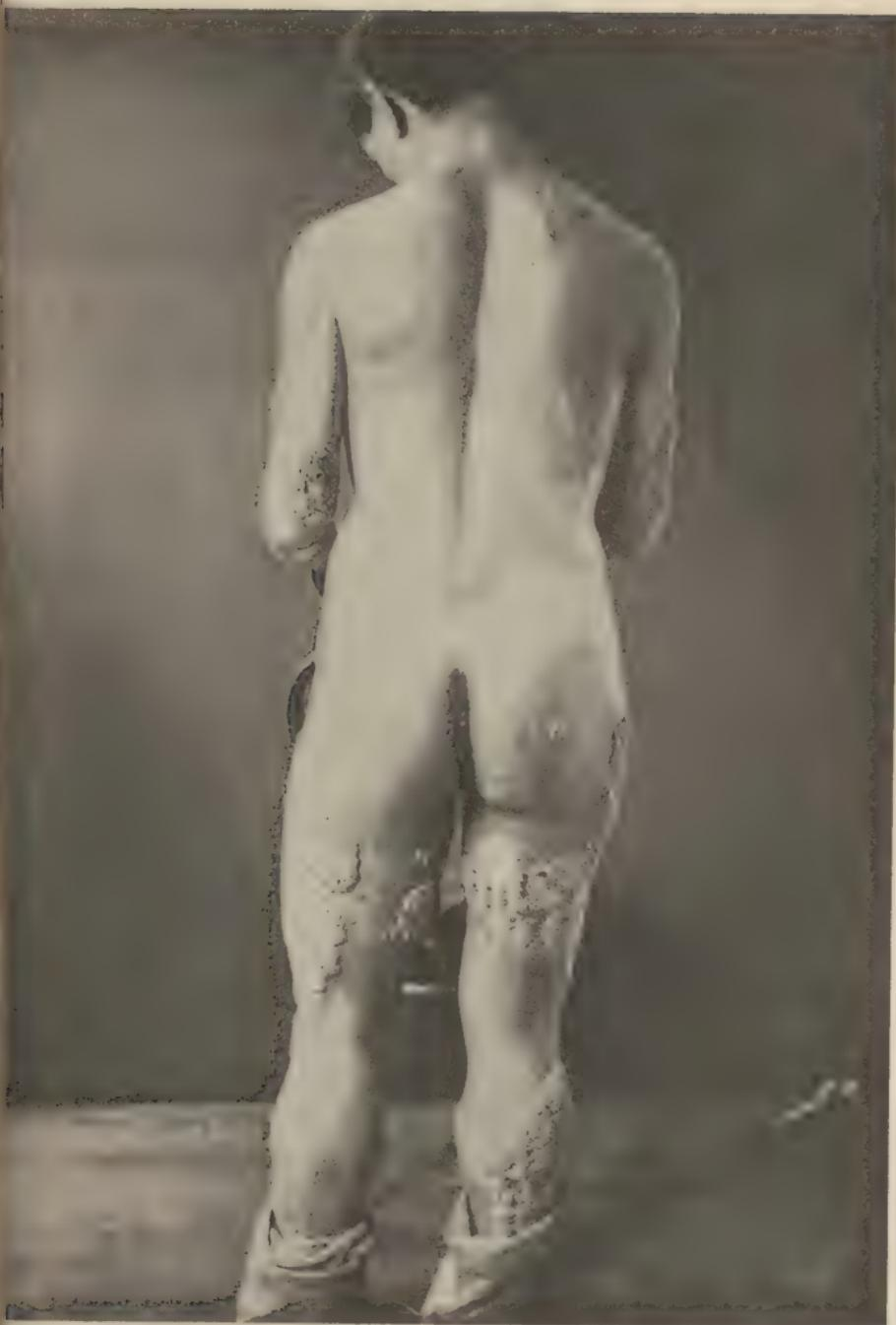

FIG. 37.—TINEA FAVUS OF THE BODY SURFACE.

irregularly shaped masses of a honey-comb appearance. In well-marked cases, a peculiar mouse-like or damp-straw odor is present, which is quite characteristic of the disease.

The hairs are dry, lusterless, and brittle, and are apt to split longitudinally, break off, or fall out.

Itching, variable in degree, occurs in most cases.

Favus occasionally attacks the non-hairy portion of the body (*tinea favosa epidermis*). It may also affect the nails (*tinea favosa unguium, onychomycosis favosa*) causing them to become thickened, yellowish, opaque, and brittle.

The course of the disease is extremely chronic, lasting years, and in some cases a lifetime. The affection is contagious, but not to the same extent as ringworm.

Etiology.—The cause of the disease is a vegetable organism known as the *Achorion Schönleinii*. The disease usually begins in childhood. It exists chiefly among the foreign poor. It is not infrequently contracted from cats and other lower animals.

Pathology.—The fungus occurs in the hair, hair-follicles, and epidermis. The favus crust is made up almost entirely of fungus. The favus mycelium consists of slender threads, which appear as flattened tubes, either clear or containing spores. The threads are broader and the joints more numerous than in ringworm. The spores are rounded, highly refractive bodies, varying in size from $\frac{1}{900}$ to $\frac{1}{400}$ of an inch in diameter. They differ from the spores of ringworm in their greater variability both as to size and shape. Both spores and mycelium are abundant. Secondary inflammatory changes occur in the corium.

Diagnosis.—*Tinea favus* is to be differentiated from *tinea tonsurans* and *pustular eczema*. The sulphur-yellow, cup-shaped, friable crusts, the scarring, the peculiar odor and the



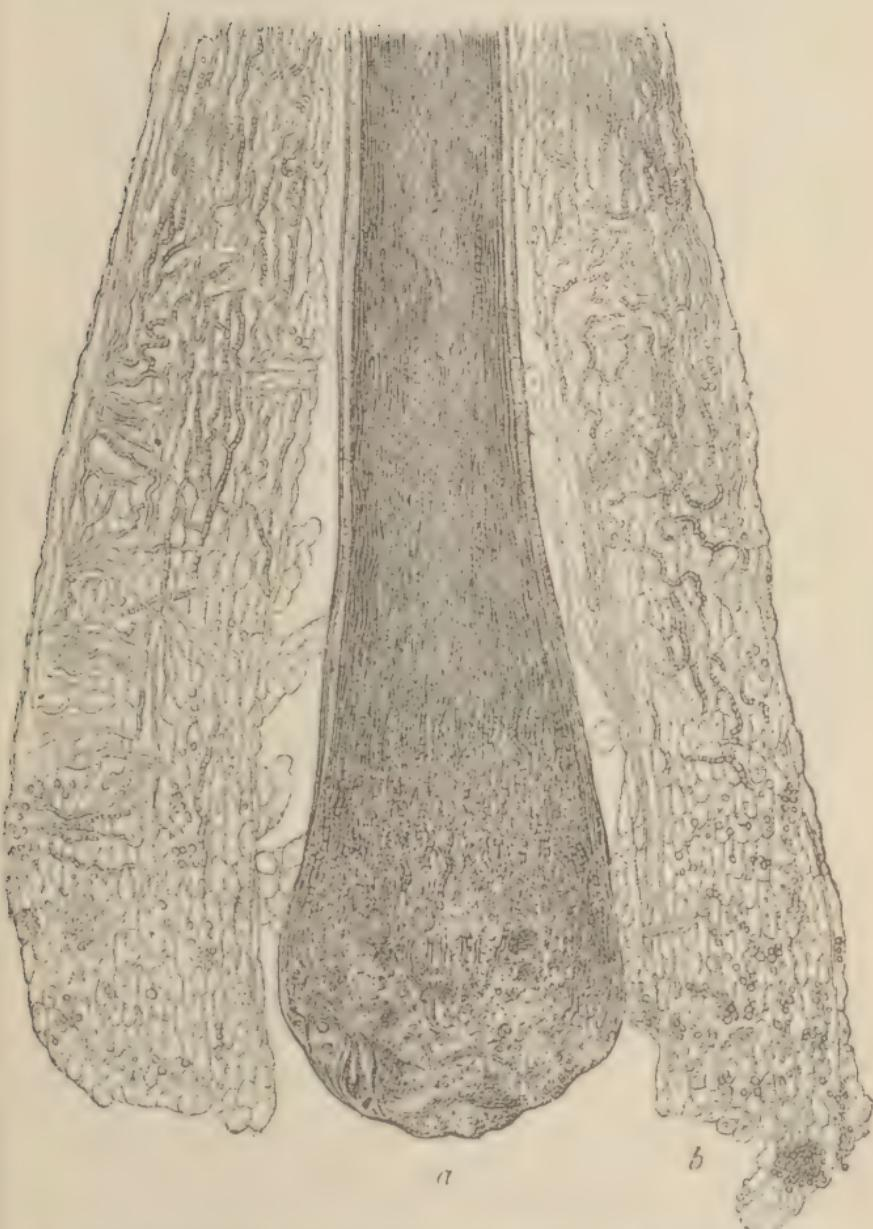

FIG. 8.—HAIR SHAFT AND HAIR BULB IN FAVUS. $\times 700$.—(After Kaposi.)
a. Hair bulb. *b*. Root-sheaths, both abundantly infiltrated with fungus.

history will usually enable one make the diagnosis. Absolute proof is afforded by the microscope.

To examine for fungus, a fragment of crust or a hair is moistened in liquor potassæ and examined under a microscope, without preliminary staining.

Prognosis.—Favus of the scalp is extremely rebellious, lasting often for years. In long-standing cases extensive



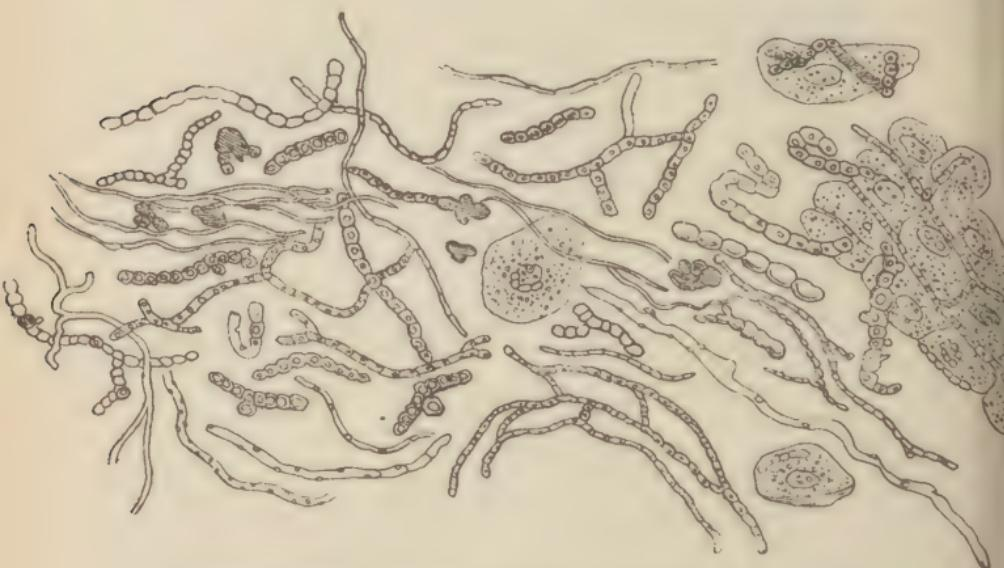

FIG. 39.—FUNGUS ELEMENTS FROM A FAVUS SCUTULUM. $\times 700$.
(After Kaposi).

scarring and permanent hair loss are apt to occur. Favus of the body responds readily to treatment.

Treatment.—The treatment of favus of the scalp consists of epilation of the diseased hairs and the use of parasiticide ointments and lotions. The hair should be closely cropped and the crusts removed by softening with oils and subsequent soap and water cleansing. The systematic extraction of the diseased hairs with an appropriate forceps is an essential part

of the treatment. The parasiticide applications should be made twice daily.

Among the more important remedies may be mentioned the following:

R. Hydrarg. chlor. corrosiv., gr. iij-iv
Aqua, f $\frac{3}{4}$ j.
R. Sulph. præcip., 3j-ij
Petrolat., 3j.
R. Hydrarg. oleat., 10-20 per cent.
R. Sodii hyposulph., 3j
Aqua, f $\frac{3}{4}$ j.
R. Chrysarobin, 3j
Petrolat., 3j.

(To be used with caution.)

The treatment is long and tedious, and is apt to tax the perseverance of the patient. The microscope should be repeatedly used before a case is pronounced cured. Treatment should be continued after apparent cure to guard against relapse.

Favus of the body is seldom rebellious, and may be treated with milder remedies than scalp cases. The crusts should be softened and removed and a mercurial or sulphur ointment rubbed in.

Favus of the nails is, as a rule, obstinate to treatment. The nail should be frequently pared and scraped and parasiticide ointments rubbed in twice daily.

ERYTHRASMA.

Definition. -Erythrasma is a rare vegetable parasitic disease, due to the microsporon minutissimum, characterized

by reddish or brownish patches occurring in the axillary, inguinal and genito-crural regions.

Symptoms.—The disease occurs as small, rounded or irregular, well-defined, slightly furfuraceous patches of a reddish or brownish color. The axillary, inguinal, genito-crural and natal folds are the usual regions involved. The disease is slowly progressive and may last for years. It is accompanied by slight itching.

Etiology and Pathology.—The disease is due to the *microsporon minutissimum*, which consists of interlacing, jointed, bifurcating mycelial threads, and according to some, minute spores. The mycelium and spores are about one-third the size of the ringworm fungus.

Diagnosis.—The disease may be distinguished from tinea versicolor by the absence of the eruption on the trunk, the redder color of the lesions and the differences in the microscopic appearances.

Treatment.—The disease is amenable to the same treatment that is prescribed for tinea versicolor.

ACTINOMYCOSIS.

Derivation.—*Axtīt*, ray; *μύζη*, mushroom.

Synonym.—Lump-jaw.

Definition.—Actinomycosis is a parasitic disease occurring in the lower animals and man, due to the ray fungus and characterized by deep subcutaneous tumors or swellings which break down and suppurate.

Symptoms.—The face and neck are the parts usually involved, the parasite gaining entrance to the tissues around carious teeth. The onset of the disease is insidious, weeks

or months elapsing before the appearance of cutaneous manifestations.

The lesions consist of deep-seated tumors or swellings

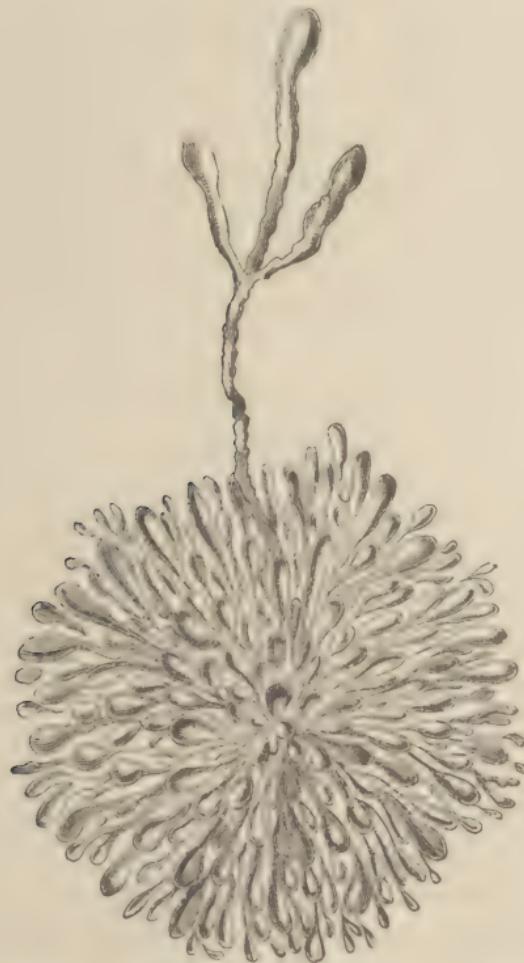

FIG. 40.—A MASS OF ACTINOMYCES SHOWING THE RAY ARRANGEMENT.
(After Ponfick.)

which, approaching the surface, become red or livid in color, and, breaking down, discharge a bloody sero-pus con-

taining characteristic yellow granules. These granules are made up almost exclusively of fungus. Sinuses with uneven nodular edges persist for an indefinite period.

Etiology and Pathology.—The disease is due to the invasion of the organism by the *actinomyces*, or “ray fungus.” The fungus consists of club-shaped threads radiating from a common center.

Treatment.—The administration of large doses of potassium iodid has proven successful in many cases and should be given thorough trial. Locally, irrigation with corrosive sublimate solutions are advised. In obstinate cases the parts should be thoroughly curetted.

MYCETOMA.

Derivation.—*Mycetoma*, a fungus.

Synonyms.—Podelcoma; fungus foot of India; Madura foot.

Definition.—Mycetoma is an endemic disease, due to the presence of a vegetable fungus, characterized by disintegration of the tissues chiefly of the foot and hand.

Symptoms.—The disease occurs most frequently in India. In a typical case the foot is swollen and infiltrated and beset with pea- to nut-sized isolated tubercles or nodules. These break down with the formation of sinuses which connect with the deeper structures and which give exit to a thin, sero-purulent fluid containing whitish or blackish granules.

The course is chronic, the disease lasting for years.

Treatment.—Complete removal by means of the knife or curet is the only successful treatment.

SCABIES.

Derivation.—*Scabere*, to itch.

Synonym.—Itch.

Definition.—Scabies is a contagious animal parasitic disease due to the *sarcopetes scabiei*, characterized by burrows and a multiform eruption, and attended by severe itching.

Symptoms.—The itch mite in burrowing into the skin produces at the point of entrance a small papule, vesicle or pustule. Later, a burrow or cuniculus is formed at this site. The burrow is a straight, tortuous or zigzag, grayish or blackish, linear, epidermal elevation varying in length from $\frac{1}{8}$ to $\frac{1}{2}$ of an inch.

In a well-marked case of itch there may be seen, in addition to the burrows, a multiform eruption consisting of papules, vesicles, pustules, crusts, excoriations (scratch marks) and thickening, occupying certain definite regions where the skin is thin. These are the interdigital spaces, the flexor surface of the wrist and arm, the anterior and posterior axillary folds, the mammae and nipples (in women), the umbilicus, the buttocks, the penis, the inner side of the thighs and legs and the toes (particularly in infants). The face is exempted except occasionally in infants.

The eruption is attended by intense itching, which is distinctly worse at night. The irresistible scratching leads to the production of the secondary inflammatory symptoms.

In children and individuals with sensitive skin the eruption may reach a high grade of inflammation. In predisposed subjects an eczema may be superadded to the scabies.

The disease develops rapidly in the course of one to two weeks. It is progressive, exhibiting no tendency to spontaneous cure. In untreated cases it may last many months.



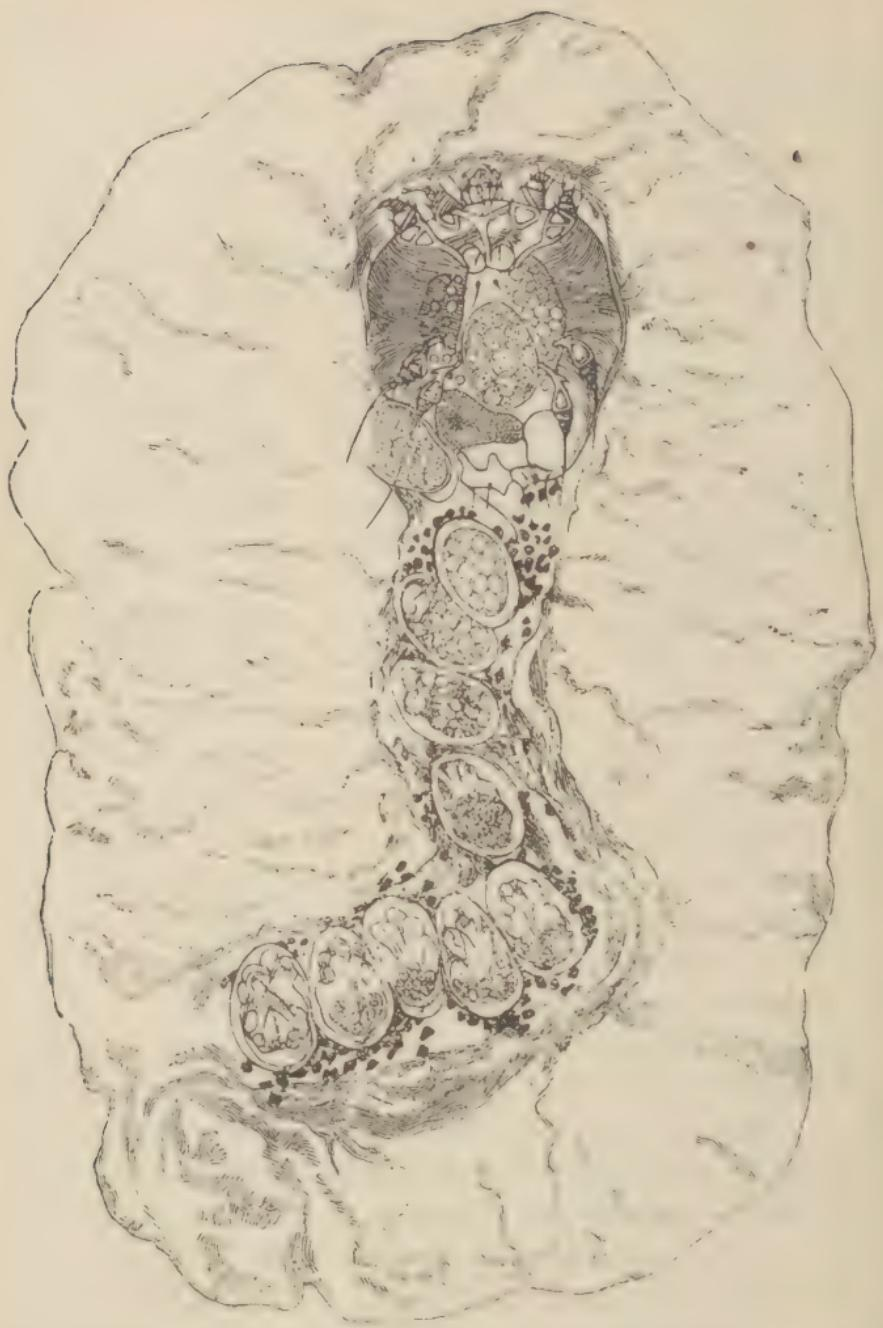

FIG. 41.—SECTION OF EPIDERMIS SHOWING BURROW WITH CONTAINED PARASITE AND OVA.

Etiology.—The disease is due to the invasion of the skin by the *sarcop巒* or *acarus scabiei*. It is highly contagious. The disease may be transmitted by direct bodily contact or

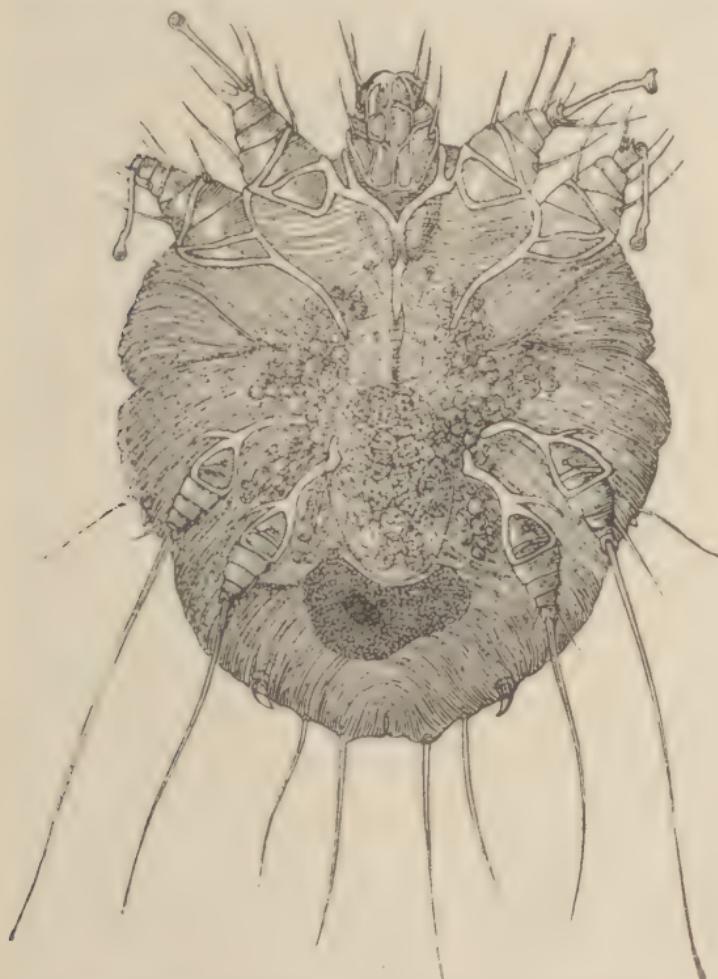

FIG. 42.—MAURE PREGNANT FEMALE ACARUS. (300.—After Kaposi.)

through the intermediation of such articles as the bedclothes. It occurs at any age and is particularly common among the lower classes.

Pathology.—The burrow consists of a narrow tract through the epidermis made by the penetration of the impregnated female acarus. The mite deposits a half dozen or more eggs and specks of excrement along the course of the tract, and, after reaching the mucous layer, perishes. The ova hatch out in eight or ten days and, effecting their egress from the burrow, start cuniculi of their own.

The itch-mite is a yellowish-white ovoid body just about visible to the eye. The female is twice the size of the male.

Diagnosis.—Scabies consists of the burrows plus an artificial inflammation of the skin produced by the parasite and the scratching.

The characteristic features of the disease are the presence of the burrows, a multiform eruption distributed in a peculiar manner over the surface of the body, the intense itching worse at night, and the history.

Scabies may be distinguished from vesicular or pustular eczema by the presence of the mite and the burrows, the peculiar distribution of the lesions, the progression of the eruption from day to day, and the history of contagion.

From pediculosis corporis the disease may be differentiated by the character of the eruption and the regions affected.

Prognosis.—Favorable. The disease, no matter of what duration, is speedily curable.

Treatment.—The objects of treatment are twofold—to kill the parasite and to subdue the accompanying dermatitis. The itch-mite is easily destroyed by such remedies as sulphur, beta-naphthol, balsam of Peru, styrax, tar, staphisagria, etc.

Sulphur is one of the most reliable remedies and is best applied in ointment form. It may be used in conjunction with balsam of Peru, as in the following formula:

R. Sulph. præcip.,	$\frac{3}{2}$ j-ij
Balsam peruv.,	$\frac{3}{2}$ ss-j
Adipis,	$\frac{3}{2}$ iss.

Beta-naphthol possesses the advantage of being free from odor and more cleanly. It may be used alone ($\frac{3}{2}$ j to $\frac{3}{2}$ j) or combined with sulphur.

Styrax is less irritating than sulphur and is useful in the itch of children :

R. Styracis liq.,	$\frac{3}{2}$ ss
Adipis,	$\frac{3}{2}$ iss.

The treatment is to be inaugurated by a protracted hot bath with the vigorous use of soap. The body from neck to foot is then to be thoroughly anointed with the ointment. This may be rubbed in twice a day for three days or nightly for one week. At the end of this time another bath should be taken and the underclothing and bed linen changed and sterilized. Ordinarily, such a treatment will suffice to produce a cure ; occasionally, it must be repeated.

Care should be exercised not to *overtreat* cases. The persistence of itching is not always an index of the continuance of the scabies, but is more likely to result from the dermatitis, which is, perhaps, being aggravated by the parasiticide application. In such a case a sedative ointment or lotion should be substituted.

PEDICULOSIS.

Derivation.—*Pediculus*, a little foot.

Synonyms.—Lousiness ; phthiriasis.

Definition.—Pediculosis is a contagious animal parasitic disease, characterized by the presence of pediculi, hemorrhagic points and scratch marks.

Symptoms.—There are three varieties :

1. Pediculosis capitis.
2. Pediculosis corporis.
3. Pediculosis pubis.

PEDICULOSIS CAPITIS.

Pediculosis capitis or capillitii is due to the invasion of the scalp by the pediculus capitis, or head-louse.

It is characterized by severe itching, which excites scratching and leads to the formation of excoriations with serous, purulent or sanguineous exudation. This dries in the form of crusts and mats the hair together. A foul odor is usually present. Owing to the irritation the post-cervical glands may become enlarged and in some cases suppurate. The occipital region is the most frequent seat of this particular dermatitis.

Scattered papules, pustules and excoriations are frequently seen about the face and neck.

Pediculi are present in varying numbers and ova or "nits" in abundance. Ova are grayish, translucent, pyriform bodies attached to the hair by a membranous sheath. They hatch out in from three to eight days. Pediculosis capitis is far more common in children than in adults.

Diagnosis.—Owing to the presence of the pediculi and the "nits," the diagnosis is, as a rule, easy. Every pustular eczema in the occipital region should be regarded with suspicion, and warrants a search for pediculi and ova.

Treatment.—The object of treatment is to kill the pediculi, devitalize the ova and subdue the accompanying inflammation. Among the most popular and efficacious remedies is petroleum, either pure or with equal parts of olive oil, and

balsam of Peru. It should be thoroughly applied to the scalp for one or two nights, followed in the morning by a shampoo of the scalp with soap and water or tincture of green soap. Other remedies, such as coccus indicus, staphisagria (f_3ij to f_3iv dilute acetic acid), or corrosive sublimate (gr. j–iv to f_3j), may be employed.

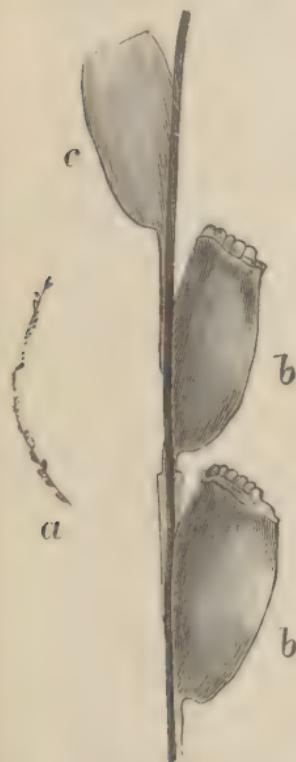

FIG. 43.—OVA OF PEDICULI CAPITIS.

a. Hair, with numerous ova upon it. b, b. Magnified ova attached to hair: operculum attached. c. Empty ovum, operculum fallen off.



FIG. 44.—MALE PEDICULUS CAPITIS.
(After Küchenmeister.)

Where there is much pustulation and crusting the following ointment may be applied :

R. Hydrarg. ammoniat.,	gr. xxx
Petrolati,	$\frac{3}{4}$ j.

For the removal of "nits," alkaline solutions (such as car-

bonate of soda, borax, etc.) or acid solutions (dilute acetic acid) should be frequently applied.

There is rarely need of sacrificing the hair in women, although this may be done in children.

PEDICULOSIS CORPORIS.

This is produced by the pediculus corporis or vestimenti, a parasite larger than the scalp louse. It resides in the seams of the underclothing, where the ova are deposited. They hatch out in about six days. The louse is merely present upon the skin when foraging.

The perambulation of the parasite produces intense itching which gives rise to violent scratching. As a result linear scratch marks, blood crusts, and in chronic cases pigmentation and thickening may be seen. The parts affected are those coming in contact with the seams of the undergarments—namely, the scapular region, the chest, waist, and thighs. Hemorrhagic puncta mark the sites from which pediculi have extracted blood.

FIG. 45.—FEMALE PEDICULUS CORPORIS.
(After Küchenmeister.)

The disease is common among the poorer classes in adults of middle or advanced age. It is rare in children.

Diagnosis.—The characteristic features are the presence of excoriations, nail marks, blood crusts, and hemorrhagic puncta upon the scapular region and around the waist. Careful search in the seams of the undergarments will usually reveal the existence of pediculi.

Treatment.—The most important part of the treatment is the sterilization of the clothes and the bed linen. These should be thoroughly boiled or baked.

A lotion of carbolic acid or thymol will relieve the itching quite effectually.

Where sterilization of the clothing can not be carried out it is best to prescribe an ointment of sulphur ($\frac{3}{j}$ to $\frac{5}{j}$) or staphisagria ($\frac{3}{ij}$ to $\frac{5}{j}$).

PEDICULOSIS PUBIS.

The pediculus pubis, or crab louse, is responsible for this form. It is the smallest of the pediculi, and is found clinging tenaciously to the hair with the head buried in the follicular orifice. The "nits" are seen attached to the hair shaft.

Itching about the genitalia, variable in degree, is the most prominent symptom. Hemorrhagic puncta, papules and excoriations may also be present.

The pubis and perineum are the usual regions involved. Occasionally the axillæ and sternal region are attacked, and in rare cases the beard, eyebrows or eyelashes.

The disease is almost exclusively observed in adults and is usually contracted during sexual congress.

Diagnosis.—The diagnostic features are itching about the genitalia and the presence of pediculi and ova.

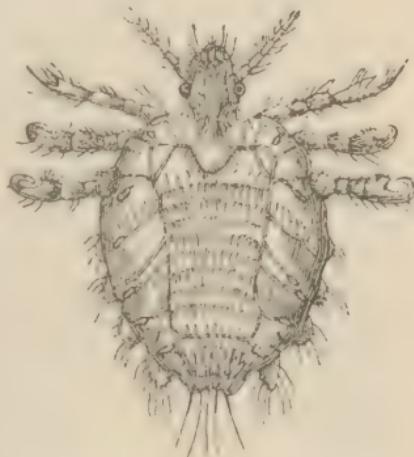

FIG. 46.—*PEDICULUS PUBIS.*
(After Schmarda.)

Treatment.—The parts should be washed with soap and water twice daily. Lotions, being more cleanly than ointments, are preferable. Corrosive sublimate, the tincture of coccus indicus or the fluid extract of staphisagria are all excellent applications:

R. Hydrarg. bichlorid.,	gr. xij
or	
Ext. staphisagriæ fld.,	fʒ ij
Acidi acetici dil.,	fʒ vj.

White precipitate (ʒj-ʒj) or mercurial ointment are both effective. Vinegar, dilute acetic acid, and soda and borax solutions are of value in effecting the removal of the nits.

CYSTICERCUS CELLULOSÆ CUTIS.

Symptoms.—*Cysticerci* are occasionally observed in the skin as rounded, firm, elastic, pea- to walnut-sized tumors. They occur upon the trunk and extremities, where they may remain unchanged for years.

They are to be distinguished from gummata, sarcomata, etc. The contents, under the microscope, are seen to contain the parasites.

DRACUNCULOSIS.

Synonyms.—*Filaria medinensis*; Guinea worm.

Symptoms.—The lesions, which consist of pea-sized or larger vesico-papules, are due to the presence of the *dracunculus medinensis*. The worms may at times be felt beneath the skin as a coil of soft string. They are swallowed in their larval form in drinking water, and migrating through the

tissues, endeavor to effect an exit through the skin. The foot is the region usually affected.

The mature female is a cylindric nematode, twenty-five to thirty inches in length and $\frac{1}{10}$ of an inch wide. The disease is met with only in tropical countries.

Treatment.—The best treatment is the injection of a solution of 1 : 1000 bichlorid of mercury, followed in a few days by incision and extraction of the dead worm.

IXODES.

Synonym.—Wood-tick.

Symptoms.—These parasites reside but temporarily upon the skin. The proboscis of the tick is inserted into the skin for the purpose of sucking the blood. The animal may thus remain for several days, until the body swells to the size of a pea or bean.

Treatment.—Forcible attempts at removal of the invader should be avoided, as the mandibles might thus be detached in the skin, giving rise to pain and subsequent inflammation. A drop of turpentine or benzine placed upon the head kills the parasite, thus causing it to relinquish its hold.



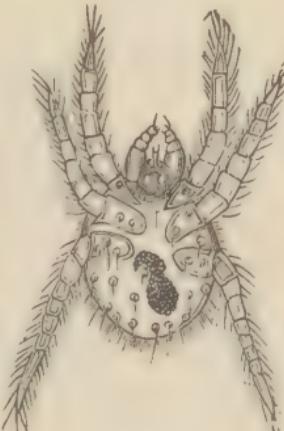

LEPTUS.

Synonyms.—Harvest-bug; leptus autumnalis; mower's mite.

Symptoms.—The *leptus* is a minute, brick-red or yellowish-red insect found in summer and autumn upon bushes and

FIG. 47.—LARVA OF THE LEPTUS. — (*Küchenmeister.*)

grass. It attacks man by burying its head in the follicular orifices particularly of the lower limbs.

Treatment.—This consists in the application of carbolized oil, balsam of Peru, sulphur ointment, etc.

ŒSTRUS.

Synonyms.—Gad-fly ; bot-fly.

Symptoms.—The larvæ or ova of the gad-fly are deposited in the skin by the adult insect. A painful furuncular swelling occurs which goes on to suppuration. The larvæ may be expressed with the pus. The affection is common in the tropics.

Treatment.—The furuncular openings should be syringed with a solution of carbolic acid.

PULEX PENETRANS.

Synonyms.—Sand-flea ; jigger.

Symptoms.—The minute sand-flea penetrates the skin, usually of the toes, giving rise in about a week to painful edema, pustulation and at times ulceration and gangrene.

The affection is confined to tropical countries.

Treatment.—The insect should be extracted with a blunt needle. The application of chloroform will kill the parasite.

PULEX IRRITANS.

Synonym.—Common flea.

Symptoms.—The flea-bite consists of a hemorrhagic punc-

tum with an erythematous halo. In individuals with sensitive skin a wheal develops.

Treatment.—Lotions of ammonia, thymol or carbolic acid.

CIMEX LECTULARIUS.

Synonym.—Bed-bug.

Symptoms.—This parasite preys upon the skin sucking the blood of the individual attacked. An inflammatory papule or wheal with a central hemorrhagic punctum marks the site of the bite.

Treatment.—Consists of applications of ammonia water, carbolic acid solution, etc.

CULEX.

Synonyms.—Gnat; mosquito.

Symptoms.—The lesion produced by the mosquito consists of an erythematous spot or a wheal.

Treatment.—A solution of carbolic acid or ammonia will relieve the itching.

CLASS IV.—HEMORRHAGIÆ—HEMORRHAGES.

PURPURA.

Derivation.—*Πορφύρα*, purple.

Definition.—Purpura is a hemorrhagic disease characterized by the appearance on the skin of variously sized and shaped reddish-purple macules, not disappearing under pressure.

Symptoms.—There are three chief varieties, distinguished by the premonitory and concomitant constitutional symptoms, by the extent of hemorrhagic extravasation and by the cause:

1. Purpura simplex.
2. Purpura rheumatica.
3. Purpura hemorrhagica.

PURPURA SIMPLEX.

The eruption usually comes out suddenly and consists of pinhead- to pea- or bean-sized, round, oval, or irregular claret-red or purplish spots. They are circumscribed, smooth and non-elevated, and are symmetrically distributed, tending particularly to occur upon the lower extremities. Subjective symptoms are, as a rule, absent. There is commonly no systemic disturbance, and the disease tends to a favorable termination in the course of a few weeks.

PURPURA RHEUMATICA (*Peliosis Rheumatica*).

This form is ushered in with fever, lassitude, anorexia, and severe rheumatoid pains particularly in the lower extremi-

ties, the joints of which may be swollen. The eruption consists of well-defined, split-pea- to fingernail-sized hemorrhagic patches, which may be slightly elevated or level with the skin. At first of a pinkish, reddish, or purplish color, they later pass through the color transitions of all ecchymoses. The eruption is more or less generalized, but is most marked upon the extremities. The disease may last a few weeks or persist, in the form of relapses, for several months. It is sometimes associated with erythema multiforme.

PURPURA HEMORRHAGICA (*Morbus maculosus Werlhofii*;
land scurvy).

The onset of the hemorrhagic form is signalized by the occurrence of fever and symptoms of systemic depression. The eruption consists of hemorrhagic patches varying in size from a small coin to the palm of the hand, which come out suddenly and in considerable numbers. The trunk and extremities are the regions usually involved. At the same time bleeding from the mouth, gums, nostrils, bowels, bladder, etc., may take place. The disease may terminate in a fortnight or may continue for weeks. In a certain number of cases it proves fatal.

Etiology.—The causes of purpura are obscure. The disease especially the hemorrhagic type occurs more often in debilitated individuals. Some look upon the vasomotor apparatus as the agency primarily at fault; others believe purpura to be an infectious disease. Such drugs as arsenic, potassium iodid, chloral, quinin, and the salicylates may produce hemorrhagic eruptions.

Pathology.—As a result of an alteration in the blood or blood-vessel walls, an extravasation of blood takes place into the tissues. After a variable period of time this undergoes

resorption, the changes in the blood-pigment producing the varying colorations. The process is not attended with inflammation.

Diagnosis.—The evident hemorrhagic nature of the lesions and their failure to disappear upon pressure distinguish them as purpuric. Purpura hemorrhagica may be confounded with scorbutus:

SCORBUTUS.

1. Occurs in those subject to lack of vegetable food and to bad hygiene.
2. Definite premonitory symptoms: weakness, impaired circulation, etc.
3. Onset slow.
4. Gums spongy, swollen, and bleeding; teeth loose.
5. Severe muscular pains.
6. Brawny infiltration of lower extremities.
7. Hemorrhages from mucous membranes not as a rule profuse.

PURPURA HEMORRHAGICA.

1. No such etiologic relationship.
2. Premonitory signs slight or absent.
3. Onset sudden.
4. Gums often bleeding but not swollen.
5. Less marked.
6. Not present.
7. Hemorrhages from mucous membranes often so severe as to prove fatal.

Prognosis.—In purpura simplex and rheumatica the prognosis is favorable, recovery taking place in several weeks or months. In purpura hemorrhagica the prognosis is more guarded, a certain number of cases succumbing to internal hemorrhage.

Treatment.—The treatment of purpura must be adapted to the exigencies of the individual case. Ergot, tincture of the chlorid of iron, quinin, turpentine and the mineral acids are useful in all forms of the disease. In purpura rheumatica and hemorrhagica the patient should be confined to his bed

and placed upon a nutritious and easily assimilable diet. Locally, astringent lotions, and ice if necessary, may be employed.

CLASS V.—HYPERTROPHIÆ—HYPERTROPHIES.

LENTIGO.

Derivation.—*Lens*, a lentil.

Synonyms.—Freckles; ephelides.

Definition.—Lentigo consists of pinhead- to pea-sized, yellowish, brownish or blackish spots of pigment, occurring chiefly on the face and hands.

Symptoms.—The lesions, commonly known as freckles, are pinhead- to pea-sized, round, oval or irregular, and of a yellowish, brownish or blackish color. They occur chiefly upon the face and the backs of the hands, although they are occasionally observed in the trunk. They are more common during adolescence than at any other period, and are most marked in individuals of blond complexion particularly red-haired subjects. They ordinarily make their appearance during the summer and fade partially or completely during the cold seasons.

Etiology.—The condition is due to exposure to the light and heat of the solar rays. Some writers believe that a congenital predisposition is necessary.

Pathology.—Freckles are due to an increased deposition of pigment in circumscribed areas of cells in the basal layer of the epidermis.

Prognosis.—A disappearance of the freckles may be brought about by treatment, but they are extremely apt to return.

Treatment.—The object of treatment is to produce an exfoliation of the epidermal cells containing the pigment. For this purpose solutions of corrosive sublimate, acetic acid and like preparations are used. Bulkley advises the following:

R. Hydrarg. chlor. corrosiv.,	gr. vj
Acidi acetic. dil.,	fʒ ij
Boracis,	gr. xl
Aq. rosæ,	fʒ iv. M.

SIG.—Apply night and morning; at first gently, later vigorously.

Hardaway obtains satisfactory results from the use of the electrolysis needle.

CHLOASMA.

Derivation.—*Xλοάζω*, to be pale green.

Definition.—Chloasma is characterized by yellowish, brownish or blackish pigmentation of the skin, occurring in variously sized and shaped patches or as a diffuse discoloration.

Symptoms.—The patches may be any size from a coin to the palm of the hand or larger. They are irregular or rounded, with fairly defined borders. They are usually fawn-colored, yellowish, brownish or blackish (melanoderma). In the diffuse form the color merges imperceptibly into the surrounding skin.

The affection is most frequently seen upon the face.

Etiology.—There are two varieties:

1. Idiopathic chloasma, due to external causes.
2. Symptomatic chloasma, due to internal causes.

Under *idiopathic chloasma* may be included all of the pigmentations that result from the use of local irritants, such as sinapisms, blisters, scratching, pressure, friction, solar rays, etc.

Symptomatic chloasma includes in its category the pigmentation seen in association with visceral and general diseases, such as uterine disease and pregnancy, Addison's disease, tuberculosis, cancer, malaria, etc. In these cases the pigmentation is usually diffuse and may involve large areas of cutaneous surface.

Chloasma Uterinum.—This is most commonly seen during pregnancy, although it is often observed in pathologic conditions of the uterus and the ovaries. The patches are yellowish or brownish in color and are usually located about the forehead and eyelids.

In *Addison's disease* the pigmentation is of a brownish, olive-greenish or bronze tint. The prolonged administration of *silver* may produce a permanent bluish-gray or slate-colored discoloration of the skin (*argyria*).

A diffuse brownish pigmentation results in rare cases from the long-continued use of *arsenic*.

Pathology.—The only change is an increased deposition of pigment in the mucous layer of the epidermis. It is not improbable that pathologic conditions of the sympathetic nervous system play an important rôle in symptomatic chloasma. Thus, in pigmentation resulting from affections of the abdominal viscera the solar plexus is probably implicated.

Diagnosis.—Chloasma may be distinguished from *tinea versicolor* by the presence of the former upon the face, the paucity of patches, the absence of furfuraceous scaling and the absence of a fungus parasite.

Prognosis.—Depends upon the removability of the cause. Local applications have, as a rule, but a temporary influence.

Treatment.—If the pigmentation be due to a systemic cause, this should naturally be treated.

Locally, the same measures are employed as in the treatment of lentigo. Duhring recommends:

R.	Hydrarg. chlor. corrosiv.,	gr. vij
	Tr. benzoin. comp.,	fʒ iss
	Emuls. amygdal. amar.,	fʒ iiij.

M.

SIG.—Apply night and morning.

Or the following ointment, recommended by Kaposi, may be employed:

R.	Hydrarg. ammoniat.,	
	Sodæ biborat.,	aa ʒj
	Ol. rosmarin.,	mʒ x
	Ung. simpl.,	ʒj.

NÆVUS PIGMENTOSUS.

Derivation.—*Nævus*, a mark.

Synonym.—Pigmentary mole.

Definition.—A circumscribed pigmentary deposit, usually congenital, with or without associated hypertrophy of other cutaneous structures.

Symptoms.—A “mole” may consist merely of a circumscribed deposit of pigment or there may be, in addition, hypertrophy of the papillæ, of the hairs and of the connective tissue. Nevi vary in size from a pea to the palm of the hand or larger, are rough or smooth, elevated or non-elevated and of a brownish or blackish color.

According to the cutaneous structures involved, various forms of pigmentary nevi are distinguished.

Nevus spilus is a term given to a smooth, flat, pigmented nevus devoid of hair.

Nevus pilosus is a pigmented nevus covered with a growth of downy or stiff hairs.

Nevus verrucosus is a pigmented nevus with an irregular or wart-like surface.

Nevus lipomatodes is an elevated pigmented nevus with connective tissue and fat hypertrophy.

Etiology.—Obscure. Hairy moles are apt to be congenital, non-hairy ones acquired.

Pathology.—There is increased pigment deposit in the cells of the rete mucosum and also in the corium. In nævus verrucosus the papillæ are greatly hypertrophied. There is often more or less connective tissue hypertrophy.

Treatment.—The growths may be removed by means of the knife, caustics or electrolysis. The last named is particularly useful in the treatment of hairy moles.

CALLOSITAS.

Derivation.—*Callus*, hard flesh.

Synonyms.—Callus; callosity; tylosis.

Definition.—Callositas consists of hard, circumscribed thickenings of the epidermis, usually involving the hands and feet and due to hypertrophy of the stratum corneum.

Symptoms.—The condition occurs as slightly elevated, dense, horny patches of variable size, grayish or yellowish in color. The favorite seats are the palms, soles, fingers and toes. Inflammation is, as a rule, absent, although it may be

present and terminate in abscess. When located upon the soles considerable pain in walking is often caused.

Etiology.—The cause of callus is the continued application of pressure or friction: upon the hands, from the use of various tools; upon the feet, from improperly fitting shoes.

Pathology.—The condition is due to a hypertrophy of the horny layer of the epidermis.

Treatment.—When treatment is desired the hardened skin may be pared off with a sharp knife, after preliminary softening by means of hot water or poultices. Instead of this a ten to twenty-five per cent. salicylic acid plaster may be worn for several weeks. The plaster should be changed daily and the softened epidermis removed. An efficient treatment is cauterization with the stick of nitrate of silver two or three times a week, the hardened skin being shaved off at each application.

In occupation callosities change of work is often followed by spontaneous involution.

CLAVUS.

Derivation.—*Clavus*, a nail.

Synonym.—Corn.

Definition.—Clavus is a small, circumscribed, deep-seated, painful, horny growth, usually situated upon the toes.

Symptoms.—The usual seat of corns is the dorsal surface of the toes. They are pea-sized, rounded, dense, horny formations, and may be single or multiple. Occurring between the toes, maceration of the epidermis takes place with the production of a *soft corn*. Corns are painful upon pressure, and often spontaneously painful.

Etiology.—Continued pressure or friction from improperly fitting shoes.

Pathology.—There is hypertrophy of the horny layer, as in callus; but there is also a central conical core, the apex of which rests upon the papillary layer of the skin. It is on account of the latter condition that pressure produces pain.

Treatment.—The removal of the cause and the use of properly fitting footwear are important therapeutic measures.

Corns may be removed by paring off the hypertrophied epidermis, after having previously softened it with soap and hot water. The central core may be excised with a small scalpel. To prevent return a perforated felt plaster should be worn and daily soaping of the part resorted to.

Instead of using the knife, keratolytic substances, such as salicylic acid, may be used. This may be used as a plaster or in collodion:

R. Acidi salicylici,	3j
Ol. ricini,	m _x
Collodii,	f3j.

The collodion should be painted on twice a day, a hot foot bath being taken every few days to remove the softened epidermis. Soft corns may be treated with the stick of nitrate of silver and the interposition of absorbent cotton.

CORNUS CUTANEUM.

Derivation.—*Cornu*, a horn.

Synonym.—Cutaneous horn.

Definition.—Cornu cutaneum is a circumscribed horny outgrowth of the skin of variable size and shape. The condition is very rare.

Symptoms.—Cutaneous horns are hard, dry, laminated excrescences, not differing materially from the horns of lower animals. They are grayish, yellowish or brownish in color,



FIG. 48.—CUTANEOUS HORNS.—(*After Van Harlingen.*)

usually conical and tapering, and are apt to be curved or twisted rather than straight. They are commonly small, about one inch in length, although horns twelve inches long have been observed. They are usually single.

The horn is concave at its skin insertion, the concavity resting upon normal or hypertrophied papillæ. There is, as a rule, no pain unless the part is injured, when inflammation and suppuration may result. When the horn is shed, as occasionally takes place, reformation usually occurs. Quite a proportion of cases terminate in epithelioma.

The scalp and face are the seats of predilection.

Etiology.—The causes are not known. The condition rarely occurs before the age of forty. Horns may have their origin in sebaceous cysts, warts, or scars.

Pathology.—Horns are made up of densely laminated corneous cells arranged concentrically in columns. The growth has its origin in the rete mucosum ; the papillæ at the base are often hypertrophied. Epitheliomatous degeneration not infrequently takes place.

Treatment.—Extirpation, followed by cauterization of the base.

ICHTHYOSIS.

Derivation.—*Iχθύς*, a fish.

Synonyms.—Fish-skin disease ; xeroderma.

Definition.—A congenital chronic hypertrophic disease, characterized by dryness and scaliness of the skin and a variable amount of papillary hypertrophy.

Symptoms.—Two forms of the disease are distinguished, ichthyosis simplex and ichthyosis hystrix.

Ichthyosis simplex is the common variety encountered. There may be merely dryness and harshness of the skin, with fine, furfuraceous scaling (*xeroderma*). Frequently, however, the disease is more marked, exhibiting variously sized reticulated scales, which may be small and thin or large and thick,

resembling fish-scales. Upon the arms and legs the epidermis forms diamond-shaped or polygonal plates, bounded by the natural furrows of the skin.

Ichthyosis hystrix is a rarer and more severe variety. It is



FIG. 49.—ICHTHYOSIS.—(After Jackson.)

characterized by papillary hypertrophy, showing itself clinically as irregular or linear, corrugated, warty or spinous, horny patches.

Ichthyosis simplex involves more or less the entire body-surface. It is most marked, however, upon the extensor sur-

faces of the arms and legs. Ichthyosis hystrix affects only limited areas of the skin, such as the arm, neck, axilla, umbilicus, etc.

The course of ichthyosis is eminently chronic. The disease begins usually in the first or second year of life, increases in severity until adult age is reached, and then remains stationary, thus continuing throughout the patient's lifetime.

Ichthyosis is markedly influenced by the seasons. It is always worse in cold than in hot weather. In the spring and summer, when perspiration is increased, great improvement takes place.

The disease is not inflammatory, and there is, as a rule, no itching. It is, however, not infrequently complicated by eczema.

Etiology.—Ichthyosis is a congenital disease, although it does not, as a rule, manifest itself before the first or second year. An hereditary influence exists in many cases.

Pathology.—The pathologic process consists of a hyperplasia of the cells of the corneous and mucous layers of the epidermis. The papillary layer of the corium is in many cases also hypertrophied.

Diagnosis.—The characteristic features of ichthyosis are: the harsh, dry skin; furfuraceous scales and polygonal plates; the localization of the eruption; the history and the absence of inflammatory symptoms.

Prognosis.—The prognosis is unfavorable as to cure. Considerable relief, however, may be afforded by proper treatment.

Treatment.—Internal treatment is of little or no value. External treatment is to be solely relied upon. This has for its object the removal of the epidermal scales and the softening of the skin with unguentous substances.

Baths are of great value and are to be employed frequently. Either a simple warm bath or an alkaline bath (sodium bicarb., ʒiv-ʒvijj to bath) may be used. In mild cases frequent bathing followed by the inunction of some oily or fatty substance will be all-sufficient. For this purpose, petroleum, adipis, olive oil, oil of sweet almonds, diluted glycerin, etc., may be employed. A simple and efficient inunction consists of :

R. Lanolini,
Petrolati, aa ʒj.

In severe cases the following plan is advised : Friction with soft soap twice daily for four or five days, followed by a bath and the inunction of a simple ointment.

Iodid of potassium in ointment form has been highly spoken of.

R. Potass. iodid.,	gr. xx
Olei bubuli,	
Adipis,	aa ʒss
Glycerinæ,	fʒj. M.
Ft. ung.	

—Milton.

In ichthyosis hystrix, caustics, the Pacquelin cautery or the knife may be necessary to remove the hypertrophic tissues.

VERRUCA.

Derivation.—*Verruca*, an excrescence.

Synonym.—Warts.

Definition.—Verruca consists of a pinhead- to bean-sized circumscribed elevation of the skin due to epidermal and papillary hypertrophy.

Symptoms.—Various forms of warts are distinguished.

Verruca Vulgaris.—This is the common wart seen upon the hands. It is a pea-sized, rounded, rough or smooth, broad-based elevation, yellow or brownish in color. It may occur singly or in numbers.

Verruca Plana—This is distinguished from the ordinary wart by being flat and broad. Flat warts are pea- or fingernail-sized, but slightly elevated and of a brownish or blackish color. They occur in numbers, usually upon the backs of elderly individuals (*verruca senilis*). Occasionally numerous small flat warts occur upon the face.

Verruca Filiformis.—These warts are slender, thread-like outgrowths about $\frac{1}{8}$ of an inch in length, occurring chiefly upon the face, eyelids and neck.

Verruca Digitata.—These are slightly elevated pea- to fingernail-sized excrescences, with numerous digitations branching out from the base. The scalp is the most common site.

Verruca Acuminata (Pointed Condyloma, Venereal Warts).—These are pinkish or reddish, sessile or pedunculated, pointed vegetations occurring about the muco-cutaneous surfaces (penis, labia, anus, mouth, etc.) of young individuals. Occurring upon the genitals, they are bathed in an offensive puriform secretion. These warts grow rapidly, not infrequently reaching the size of an egg. They bear at times strong resemblance to a raspberry, cauliflower or cockscomb.

Etiology.—It is probable that at least some forms of warts are due to micro-organisms, and that they are auto-inoculable and contagious.

Venereal warts are caused by contact with irritating secretions which contain, in all probability, the causal micro-organisms.

Pathology.—Warts consist of a hyperplasia of the papillæ of the corium and the overlying layers of the epidermis. A vascular loop is found in the center of each wart.

In the acuminate variety the connective tissue and vascular hypertrophy is marked, while the horny layer is but slightly hyperplastic.

Treatment.—Warts may be removed by caustics, excision, erosion or electrolysis. The best caustics to be employed are nitric acid, caustic potash, chromic acid, or glacial acetic acid. These should be cautiously applied from time to time until the disappearance of the wart. An excellent method is to scrape away the wart with a curet and apply the stick of nitrate of silver to the base.

Salicylic acid in collodion or alcohol is often successful in causing the disappearance of warts.

R. Acidi salicylici, 3j
Spts. vini rect., f3j.

SIG.—Apply two or three times a day.

Or—

R. Acidi salicylici, 3j
Collodii flex., f3j.

SIG.—Apply twice a day.

The use of a 1 : 500 corrosive sublimate solution is sometimes efficacious, as is also an alcoholic solution of resorcin thirty grains to the ounce.

Filiform or digitate warts may be snipped off with a curved scissors, the base being subsequently cauterized.

Venereal warts may be washed with solutions of alum, tannin or chlorinated soda, and then dusted with calomel, or they may be cauterized with nitric, carbolic or chromic acid. Cleanliness should be rigorously enjoined.

MOLLUSCUM EPITHELIALE.

Derivation.—*Molluscus*, soft.

Synonym.—*Molluscum contagiosum*.

Definition.—*Molluscum epitheliale* is an epithelial disease



FIG. 50.—MOLLUSCUM EPITHELIALE.—(After Allen.)

characterized by pinhead- to pea-sized or larger, smooth, semi-globular, waxy-white or pinkish elevations.

The disease is uncommon.

Symptoms.—The lesions are discrete, usually split-pea-

sized, of the color of the skin or pinkish, with often a distinct waxy appearance. The summits are somewhat flattened and contain a central, darkish opening from which a cheesy secretion may be expressed. They are usually situated upon the face, particularly about the eyelids, cheeks and chin. They increase slowly in size, eventually terminating in sup-

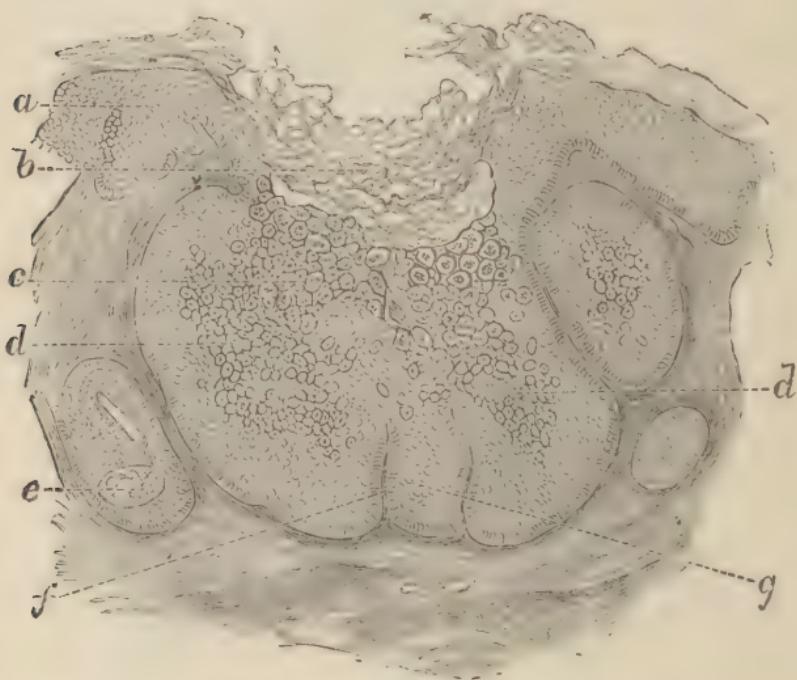

FIG. 51.—MOLLUSCUM EPITHELIALE. $\times 125$.—(After Crocker.)

puration and disintegration. As a rule no scarring is left. The lesions are few, a half-dozen or more being the usual number present.

Etiology.—The disease occurs chiefly in the children of the poorer classes. It is probably contagious.

Pathology.—The disease consists of an enormous hyperplasia of the cells of the rete mucosum, the process in all

probability beginning in the hair-follicles. The center of the molluscum tumor is made up of a number of lobules filled with ovoidal or rounded, fatty-looking, degenerated epithelial cells, designated as "molluscum bodies."

Diagnosis.—The characteristic features of the disease are : the size of the lesions, their waxy appearance, the presence of a central orifice giving exit to a whitish secretion, and the history and course of the affection.

Prognosis.—The condition sometimes disappears spontaneously. It is readily amenable to treatment.

Treatment.—The tumors may be destroyed by incision, expression of their contents and cauterization of the cavity with the stick of the nitrate of silver.

Again, they may be curetted away or snipped off with a pair of curved scissors. Pedunculated growths may be ligated. Where the lesions are small, the following ointment may be used :

R. Hydrarg. ammoniat.,	3j
Ung. zinci oxid.,	3j.

COMEDO.

Derivation.—*Comedo*, glutton ; spendthrift.

Synonyms.—Blackheads ; flesh-worms.

Definition.—Comedo is a condition characterized by black, pinhead-sized, sebaceous plugs lying in the mouths of the excretory ducts.

Symptoms.—Comedones appear as yellow, brown, blue or black points involving chiefly the nose, forehead and cheeks. They may, however, occur upon other parts of the body. When the comedo is squeezed out one sees a yellowish-

white, maggot-like body with a dark external point. The dark color is due partly to dust from without and partly to chemical changes in the secretion. Comedones are liable to undergo inflammation and give rise to acne papules or pustules.

Crocker mentions a variety of comedo (*grouped comedones*)



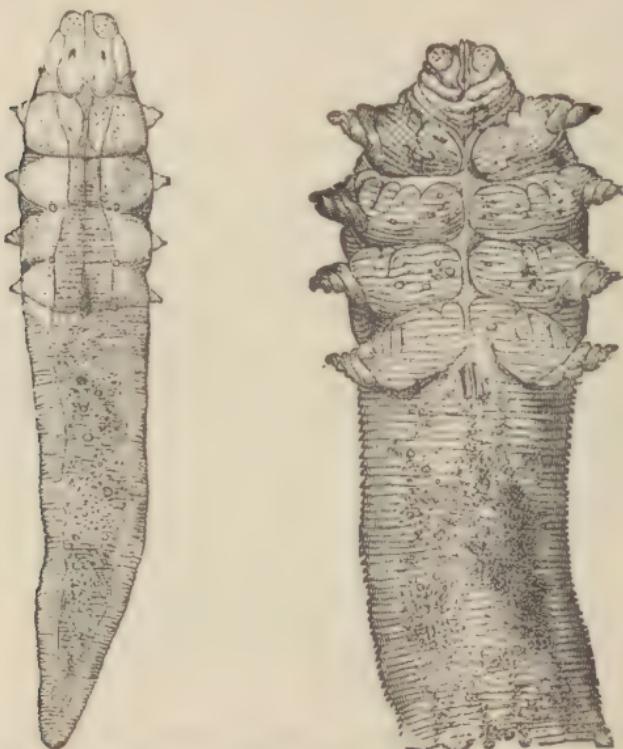

FIGS. 52 and 53.—*DEMODEX FOLLICULORUM*. Highly magnified.—(After Nayler.)

characterized by closely aggregated, often symmetric lesions, occurring upon the temples and cheeks of children and not subject to inflammation.

Etiology.—Puberty, dyspepsia, anemia, constipation and menstrual disturbance are frequent causes. They probably produce a lack of tonicity in the follicular walls.

Comedones are often produced artificially by deposition from the atmosphere of various solid impurities. Thus, tar, brass and iron workers are frequent sufferers from this affection.

Pathology.—Unna claims that there is a thickening of the corneous layer of the external surface and consequently a closure of the duct. The horny lining of the ducts undergo similar change, and scales are thrown into the canal, which, combining with the sebum, form the comedo.

The *acarus*, or *Demodex folliculorum*, is sometimes accidentally present in comedones.

Prognosis.—Favorable. The condition is apt to recur.

Treatment.—The systemic treatment aims at a correction



FIG. 54.—CLOVER'S ACNE PRESSER.

of the predisposing causes. Strychnia, iron, cod-liver oil and the hypophosphites are often required.

Locally, applications designed to remove the plugs are indicated. The larger ones should be squeezed out either with the fingers or a comedo extractor. Soaps containing sand or chalk are sometimes used. The tincture of green soap (*tincture saponis viridis*) is an excellent remedy in sluggish cases. Equal parts of alcohol and ether make a nice seaceous solvent.

The appended formula is at times very efficacious :

R.	Sulph. præcip.,	3j
	Saponis mollis,	3j
	Pulv. cretæ,	3j-ij
	Ung. zinci oxidi,	3j.

Or the following lotion may be used :

R. Acidi borici, 3j
Spts. vini rect., fʒ iiij.

MILIUM.

Derivation.—*Milium*, a millet-seed.

Synonyms.—Grutum; strophulus albidus.

Definition.—A condition characterized by the formation of small, round, yellow or pearly-white sebaceous bodies just beneath the epidermis.

Symptoms.—The lesions are most commonly found upon the forehead and cheeks. They vary in size from a millet-seed to a pinhead, are translucent and project slightly above the level of the skin. They at times undergo calcareous change, producing the so-called *cutaneous calculi*.

Etiology.—They occur in infants and young adults. Causes obscure. Develop at times under scars and in the sites of former attacks of erysipelas and pemphigus.

Pathology.—Milia are believed to be due to the retention of sebaceous matter in superficially seated glands. Under the microscope they are found to consist of concentric layers of epithelial cells around a central core of fat and cells, and surrounded by a thin capsule.

Treatment.—In infants, soap and water are all that is necessary to remove the bodies. In adults the lesions should be incised and the contents expressed. If they recur the sac should be touched with the tincture of iodin. Hardaway recommends electrolysis.

CYSTIS SEBACEA.

Derivation.—*Στεαρο*, fat.

Synonyms.—Wen ; sebaceous cyst or tumor ; atheroma ; steatoma.

Definition.—A wen is a cyst containing sebaceous matter.

Symptoms.—The cysts are pea- to egg-sized, rounded or oval tumors. The seats of predilection are the scalp, face, neck and back. They are painless unless inflamed and the overlying skin is pale. They may remain stationary for years, may grow slowly, or may undergo inflammation and rarely suppuration.

Pathology.—They are due to accumulations of sebaceous matter in the glands ; in other words, they are retention cysts.

Treatment.—The overlying skin should be incised and the tumor with its capsule carefully dissected out. If the capsule is allowed to remain, recurrence invariably follows.

KERATOSIS PILARIS.

Derivation.—*Κέρας*, a horn.

Synonyms.—Lichen pilaris ; pityriasis pilaris.

Definition.—Keratosis pilaris is a hypertrophic affection characterized by pinhead-sized epidermal accumulations at the mouths of hair-follicles.

Symptoms.—The extensor surfaces of the arms and thighs are the usual seats of the eruption. The lesions consist of closely aggregated pinhead-sized, conical elevations corresponding to the orifices of the hair-follicles. A hair pierces each elevation or is buried within it. The lesions are grayish, whitish or blackish in color, and are made up of epidermal

cells and sebum. The skin is dry and rough and feels to the hand passed over it not unlike a fine nutmeg-grater.

As a rule, itching is absent. The course of disease is chronic.

Etiology.—Puberty and infrequent bathing seem to be causal factors. Hyde believes the affection to be more common in people of unusual physical vigor.

Pathology.—The condition consists of an accumulation of horny cells and seaceous material at the orifices of the hair follicles.

Diagnosis.—Keratosis pilaris is, as a rule, easy of diagnosis. It may be distinguished from "goose flesh" (*cutis anserina*) by the permanence of the lesions as compared with their evanescence in the latter affection.

The lesions of the small papular syphiloderm are more generally distributed, tend to group, and are deeper seated and less scaly than those of keratosis pilaris.

Prognosis.—Favorable.

Treatment.—Simple or alkaline warm baths, with the use of ordinary soap or *sapo mollis*, will usually suffice. In some cases this may be followed by the inunction of one of the simple ointments.

Later, daily cold sponge baths and friction.

KERATOSIS FOLLICULARIS.

Synonyms.—*Psorospermosis*; Darier's disease (*psorospermose folliculaire végétante*).

Definition.—Keratosis follicularis is a hypertrophic affection characterized by pinhead- to pea-sized, dark-colored, acuminate or rounded papules, marking the sites of horny

plugs imbedded in funnel-shaped dilatations of the pilo-sebaceous follicles.

Symptoms.—The disease is exceedingly rare. The favorite seats of the eruption are the scalp, face, chest, loins and inguinal region. The dark-colored papules are surmounted here and there by horny, spinous projections, which, when removed, leave pit-like depressions. Papillomatous vegetations are prone to occur upon opposing skin surfaces, as in the inguinal region. These vegetations are bathed in a purulent secretion, which emits an extremely offensive odor. The disease runs a chronic and progressive course.

Etiology.—The disease is more common in males than in females, and occurs chiefly in childhood and adolescence. Heredity and contagion are possible causal factors.

Pathology.—The disease is primarily a hyperkeratosis of the hair and sebaceous follicles, with secondary hyperplasia of the interpapillary projections of the rete mucosum.

Prognosis.—No cures have been reported, but improvement may take place under treatment.

Treatment.—Frequent baths and inunctions with *sapo mollis* may be employed, followed by the use of a salicylated dusting powder.

HYPERTRICHOSIS.

Derivation.—*Υπερ*, in excess; *πολλός*, hair.

Synonyms.—Hirsuties; hairiness; hypertrophy of the hair; superfluous hair.

Definition.—Hypertrichosis is a condition characterized by excessive hair-growth either as regards number or size.

Symptoms.—Hair may grow to an unnatural degree upon parts normally the seat of hair, as the mustache, beard, eye-

brows, etc., or there may be an abnormal growth upon non-hairy regions. In the latter case the lanugo hairs of the part are hypertrophied. This is the condition so frequently seen upon the upper lips and chins of women.

Excessive hair-growth occurring upon moles constitutes the so-called *nævus pilosus*.



FIG. 55.—RUSSIAN "DOG-FACED MAN," AN EXAMPLE OF EXCESSIVE HIRSUTIES.

Etiology.—The cause of hirsuties is obscure. Heredity is observed in the most extensive cases. The condition may be congenital or acquired ; when acquired it is apt to develop after the menopause. Diseases of the uterus and appendages may be causative in some cases. Cutaneous irritation or stimulation may also give rise to this condition.

Treatment.—The cases in which treatment is usually demanded are women with superfluous facial hair-growth.

Superfluous hair may be temporarily removed by *shaving*, *extraction* or the use of *depilatories*. The sulphid of barium



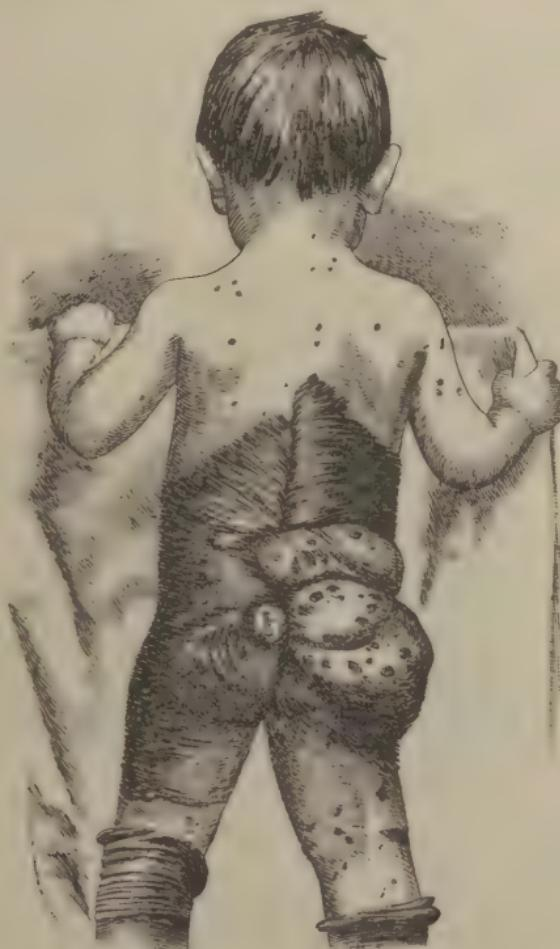

FIG. 56.—NAEVUS PILOSUM ET LIPOMATODES.—(After Hyde.)

depilatory, recommended by Duhring, is one of the best:

R. Barii sulphid.,	3 ij
Pulv. zinci oxid,	
Pulv. amyli,	aa 3 ij.

This is made into a paste with a little water and spread on the hairy region for ten to fifteen minutes. As soon as burning is experienced it should be removed and followed by a bland ointment. Such applications must be repeated every few days, according to the needs of the case.

The only satisfactory treatment of hirsuties, however, is by means of *electrolysis*. This consists in the insertion of a fine needle into each hair follicle, and then turning on an electric

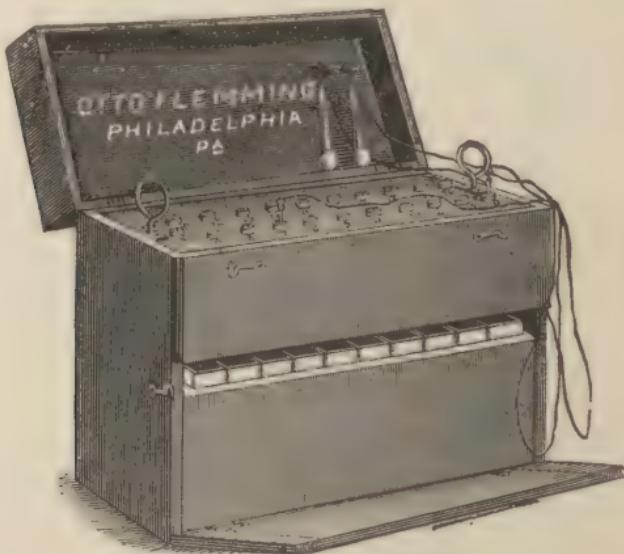

FIG. 57.—TWENTY-CELL GALVANIC CURRENT FOR ELECTROLYSIS.

current to destroy the hair papilla. The operation is somewhat painful, but nearly always within the limit of toleration.

Stiff hairs alone are to be extirpated. The removal of downy or lanugo hairs is not to be attempted, as the result is likely to be unsatisfactory. The *operation* is performed in the following manner: A fine needle (irido-platinum needle or a fine jeweler's broach), held firmly in a specially devised

holder, is attached to the *negative* pole of a galvanic battery. The needle is gently inserted into the hair follicle down to the papilla. The patient holds a sponge electrode (*positive pole*), and makes the current by bringing it in contact with the palm of the other hand. In ten or twenty seconds a frothing occurs at the mouth of the follicle. The current is then broken by the release of the positive electrode, and the needle is withdrawn. If the papilla has been destroyed, the hair will come out upon the slightest traction with a forceps. If it remains firm, the operation must be repeated. A current of from one to two milliamperes is usually required.

A wheal-like elevation soon develops at the site of the operation, but disappears in the course of a few hours. Occasionally pustulation occurs.

To avoid *scarring*, attention should be paid to the following points:

(1) The use of a fine needle; (2) the avoidance of too prolonged a current; (3) the avoidance of too strong a current; (4) care not to operate at the same sitting upon hairs in too close proximity.

Hot water, calamin lotion, or a 1 : 1000 solution of corrosive sublimate, sopped on after the operation, lessens the inflammation and the tendency to suppuration and scarring.



FIG. 58.—ELECTROLYSIS NEEDLE-HOLDER.
—(Duhring.)

ELEPHANTIASIS.

Derivation.—*Ἐλέφας*, an elephant.

Synonyms.—Elephantiasis arabum; pachydermia; elephant leg; Barbadoes leg.

Definition.—Elephantiasis is a chronic hypertrophic disease of the skin and subcutaneous tissue due to obstruction



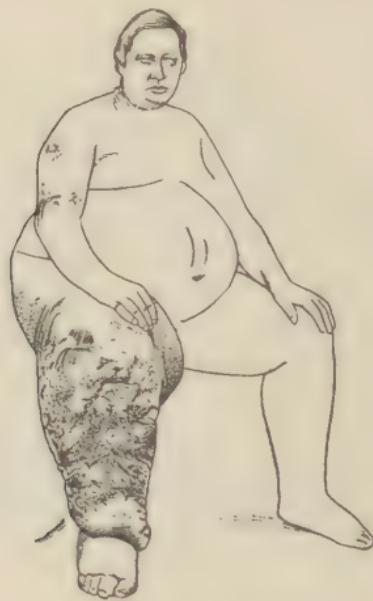

FIG. 59.—ELEPHANTIASIS.

of the lymphatic channels, resulting in enormous enlargement and thickening of the part, with papillary outgrowth.

Symptoms.—The most frequent seats of elephantiasis are the leg and foot, although the penis, scrotum, clitoris, and other parts are at times involved.

The affection usually begins as an erysipelatous inflammation, accompanied by fever, lymphangitis, pain, swelling and

heat, and followed by more or less permanent enlargement of the part. Such attacks recur at intervals of a few months, the affected area each time becoming larger. Finally a state of chronic hypertrophy is reached, the limb is greatly enlarged, the skin and subcutaneous tissue are enormously thickened and the surface pigmented and covered with papillomatous growths and fissures. The maceration of the epidermis and the collection of decomposing sweat, sebum and effete products give rise to an offensive odor.

There is, as a rule, no pain, although during the acute exacerbations it may be severe. The enormous weight of the hypertrophied part may make locomotion difficult or even impossible. The course of the affection is chronic.

Etiology.—The disease is most common in tropical countries, where it occurs chiefly in those subject to bad hygiene and poor food. It is due to inflammation and obstruction of the lymphatic vessels by the *filaria sanguinis hominis*. Sporadic cases may be due to obstruction of the lymphatics from other causes, such as recurrent erysipelas, ulcers, cicatrices, tumors, etc.

Pathology.—There is a hyperplasia, participated in by the subcutaneous tissue and all of the layers of the skin. The chief change is in the subcutaneous tissue, which is enormously hypertrophied and traversed by irregular bundles of connective tissue. Where the surface of the skin is warty, the papillæ are greatly elongated. Both blood-vessels and lymphatics are enormously distended, the latter leading to dilated lymph-spaces. The neighboring lymphatic glands are enlarged. In advanced cases the muscles undergo fatty degeneration and the bones become enlarged.

Diagnosis.—The history of recurrent erysipelatous inflammation, with slowly progressing hypertrophy, is peculiar

to elephantiasis. In advanced cases the appearances are unmistakable.

Prognosis.—In the beginning the process may at times be arrested. When the growth is far advanced, treatment accomplishes but little.

Treatment.—The erysipelatous attacks are to be treated by rest, hot or cold applications and the internal administration of salines and quinin.

Good food and hygiene, tonics and change of climate are important matters in endemic cases. Elastic compression by means of a well-applied rubber bandage is the most efficient therapeutic measure. Green soap and the mercurial ointments may be rubbed into the skin.

In advanced elephantiasis of the leg one may resort to stretching or partial exsection of the sciatic nerve, or digital or instrumental compression or even ligation of the femoral artery.

Elephantiasis of the scrotum is best treated by amputation.

DERMATOLYSIS.

Synonyms.—*Cutis pendula*; *fibroma pendulum*; *lax skin*; “*elastic skin*.”

Definition.—Dermatolysis is a rare disease, characterized by hypertrophy and laxity of the skin and subcutaneous tissues, with a tendency to hang in folds.

Some writers apply the name dermatolysis to an abnormal laxity and elasticity of the skin without hypertrophy, as seen in the so-called “*elastic-skin men*.”

Symptoms.—The condition may be congenital or acquired, and may be slight in extent or involve large areas.

The subcutaneous tissue and the skin, with its component structures, hair, glands, etc., are all hypertrophied. In marked cases the skin, which is often rugose and pigmented, hangs in huge folds like a garment.

There are no subjective symptoms except the inconvenience occasioned by the size and weight of the growth.

Etiology.—Obscure. The condition is allied to fibroma molluscum.

Pathology.—There is hypertrophy of all of the structures of the skin and subcutaneous tissue.

In the so-called "elastic skin," the elastic tissue is normal but the connective-tissue fibers are converted into a myxomatous-looking tissue.

Treatment.—The mass is to be excised when its location and extent permit. There is no tendency to recurrence.

ONYCHAUXIS.

Derivation.—*ὢνυξ*, a nail; *ωβεῖω*, to grow.

Synonym.—Hypertrophy of the nail.

Definition.—Onychauxis is an increase in the size of the nail, either in length, breadth or thickness.

Symptoms.—Hypertrophy of the nail may be congenital or acquired, idiopathic or symptomatic, as in ichthyosis or syphilis. The nail may be merely enlarged or there may be coincident structural changes. Thus, the nail may become roughened, furrowed and opaque, and have a yellowish, brownish or blackish hue.

Lateral growth may result in inflammation of the surrounding tissues (*paronychia*), or the matrix itself may undergo inflammation (*onychia*).

Onychogryphosis is a term used to denote nails which have become curved and claw-like.

Etiology.—In acquired cases the condition is usually a manifestation of psoriasis, ichthyosis, leprosy, syphilis, etc.

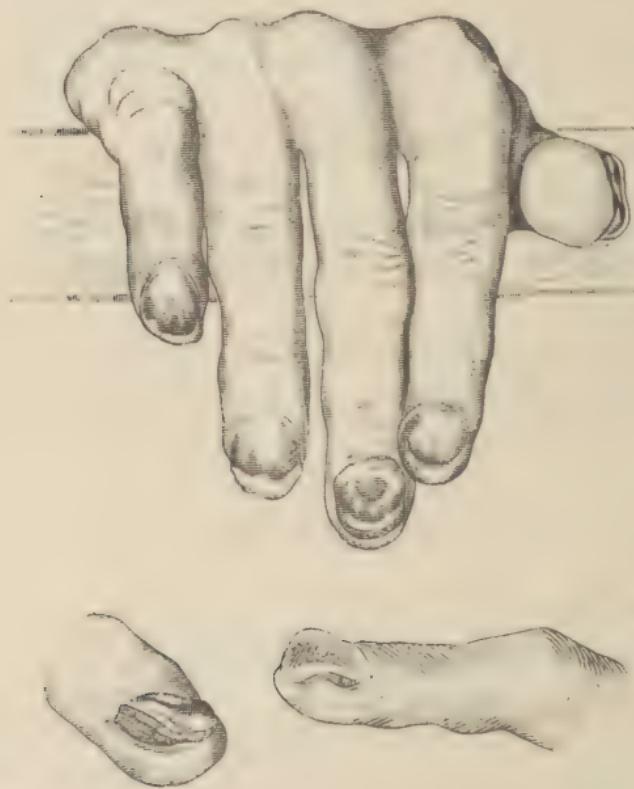

FIG. 60.—HYPERSTROPHY OF NAIL.—(After Van Harlingen.)

Treatment.—The excessive nail tissue should be removed with a knife or scissors. Symptomatic cases should be treated in connection with the associated disease.

In paronychia the imbedded nail edge should be trimmed off and cotton packed in between the nail and the soft parts.

CLASS VI. ATROPHIÆ—ATROPHIES.

ALBINISMUS.

Derivation.—*Albus*, white.

Synonym.—Albinism.

Definition.—Albinism is a congenital affection characterized by partial or complete absence of pigment in the skin, hair and eyes.

Symptoms.—In complete albinism the skin is preternaturally white, and the entire hair of the body is fine, silky and of a whitish or yellowish-white color. The irides have a pinkish or pale bluish hue, and the pupils, owing to the lack of pigment in the choroid, show the orange-red color of the fundus. Photophobia, nystagmus and nictitation occur as a result of absence of the protective pigment, and are of considerable annoyance to the patient.

Partial albinism occurs chiefly in negroes, where it manifests itself as variously sized and shaped depigmented, milky-white patches. The hairs upon such patches are also white. The term "piebald" is commonly applied to such individuals. "Albinœs" not infrequently exhibit physical and mental inferiority.

Etiology.—Unknown. Heredity seems to be a factor, inasmuch as several children in the same family are usually affected.

Pathology.—The skin is normal, with the exception that there is absence of pigment in the rete mucosum.

Treatment.—Treatment is entirely without avail.

VITILIGO.

Derivation.—*Vitium*, a blemish.

Synonyms.—Leukoderma; acquired piebald skin.

Definition.—Vitiligo is an acquired pigmentary affection characterized by variously sized and shaped whitish patches with hyperpigmented borders.

Symptoms.—The condition manifests itself as rounded, oval or irregular milk-white or pinkish-white spots, which tend slowly or rapidly to spread, at times coalescing and producing large patches. These are smooth, soft, sharply defined and neither elevated nor depressed. The surrounding skin shows increased pigmentation, being usually brownish-yellow in color. The hairs upon the affected areas may or may not turn white.

The disease progresses slowly, becoming conspicuous only after a duration of years. In rare cases the affection may involve the greater part, or indeed the whole of the body. Vitiligo lasts throughout life.

The eruption may occur upon any portion of the cutaneous surface, although it is prone to elect the backs of the hands and the trunk.

There are no subjective symptoms. Disfigurement is the sole inconvenience. The affection is frequent in negroes, in whom it produces a most striking appearance.

Etiology.—Vitiligo occurs in adult life. In many cases there is no ascertainable cause. It is due, in all probability, to a disturbance of innervation. It is occasionally associated with morphea, alopecia areata and exophthalmic goiter.

Pathology.—The skin is normal, with the exception of an unequal distribution of coloring-matter. In the white spots

there is total absence of pigment, whereas in the darkened borders the pigment is abnormally increased.



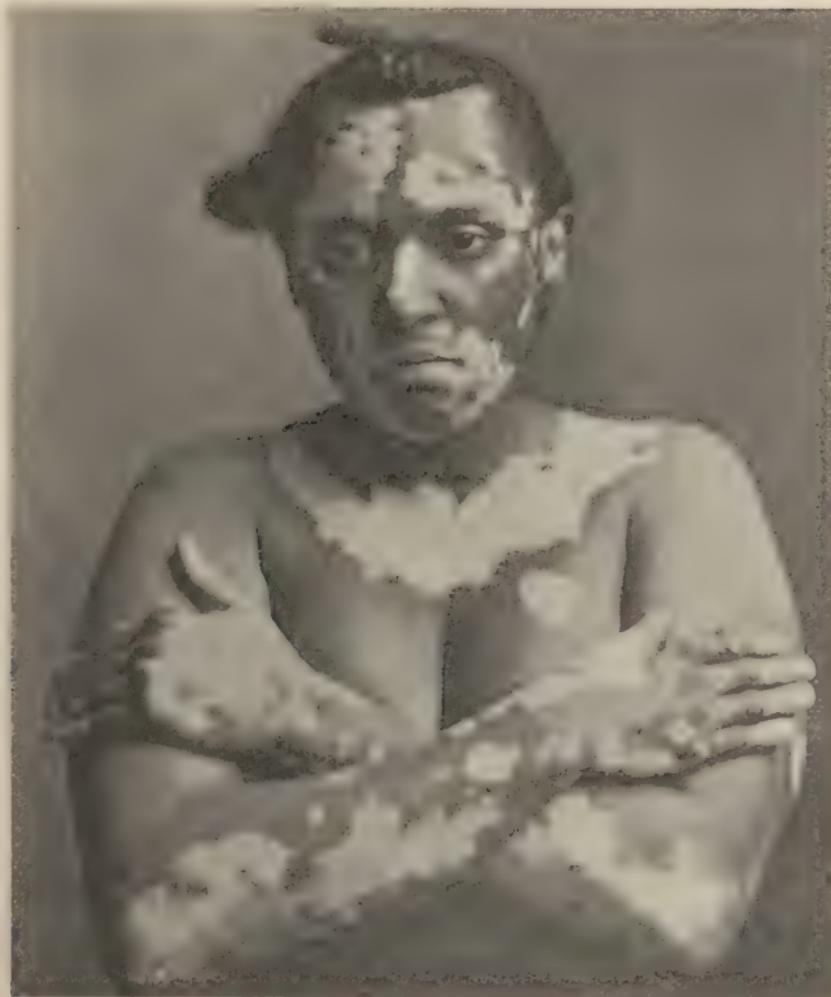

FIG. 61.—VITILIGO IN A COLORED WOMAN.

Diagnosis.—Vitiligo is to be distinguished from chlosma, tinea versicolor, morphea and leprosy :

VITILIGO.	CHLOASMA.	TINEA VERSI-COLOR.	MORPHEA.	LEPROSY.
Patches are smooth and white with hyperpigmented borders.	Patches are brownish-yellow; no white spots.	Patches are brownish-yellow; furfuraceous scaling; fungus.	Structural changes in the corium.	May be whitish or yellowish, but are anesthetic.

Prognosis.—In rare cases spontaneous recovery has been observed, but the affection may be said to be practically incurable.

Treatment.—From what has been said, it is evident that the treatment is highly unsatisfactory. Duhring advises the long-continued administration of arsenic. Locally, lotions of corrosive sublimate or acetic acid, as recommended in chloasma, may be applied to the pigmented borders with a view of dissipating the color and lessening the contrast.

ATROPHIA CUTIS.

Derivation.—*A*, primitive, *τροφή*, nutrition.

Synonyms.—Atrophy of the skin; atrophoderma.

Definition.—Atrophy of the skin is a condition characterized either by diminution in the bulk of the skin or degeneration of its component structures.

Symptoms.—Under the general heading of cutaneous atrophy several varieties are to be considered.

ATROPHIA SENILIS (*Senile Atrophy*).

This term is applied to the degenerative cutaneous changes that occur in old age. The skin is thin, dry, shriveled, pig-

mented in spots and covered with branny scales. The hair, and the sweat and sebaceous glands may disappear or the last named may undergo degeneration.

ATROPHODERMA NEURITICUM (*Glossy Skin*).

Glossy skin is a rare atrophic affection occurring usually upon the fingers, and characterized by a smooth, tense, pinkish, shining appearance with loss of hair and incurvation of



FIG. 62.—ATROPHY OF SKIN.—(After Van Harlingen.)

the nails. It is accompanied and preceded by considerable burning pain, and is due to injury or disease of a nerve. The treatment consists of protection from cold and traumatism, the condition tending itself to spontaneous recovery.

GENERAL IDIOPATHIC ATROPHY.

This is an extremely rare affection involving large areas of skin, such as an entire limb. The skin is thinned, dry and

scaly and exhibits a marbling of purplish or reddish-brown spots or streaks, often ending in pigmentation. The disease is slowly progressive.

STRIÆ ET MACULÆ ATROPHICÆ (*Atrophic Lines and Spots*).

This form of atrophy may be idiopathic or symptomatic.

In the idiopathic variety there develop without known cause erythematous spots and lines, which, after a variable duration, terminate in atrophy. When fully developed, the atrophic areas are from one to two inches in length, and are white, glistening, depressed, perceptibly thinned and of a whitish or bluish-gray color. They are usually seen about the buttocks, trochanters, pelvis and thighs. The symptomatic variety is exemplified in the so-called *lineæ albicantes* of pregnancy. The fibers of connective tissue are separated and the papillæ effaced.

XERODERMA PIGMENTOSUM.

Derivation.—Ξηρός, dry; δέρμα, skin.

Synonyms.—Atrophoderma pigmentosum; angioma pigmentosum et atrophicum; Kaposi's disease.

Definition.—Xeroderma pigmentosum is a rare congenital disease characterized successively by pigmentation, telangiectasis, cutaneous atrophy and malignant papillary tumors, ending fatally.

Symptoms.—The disease usually begins in the first or second year of life and is slowly progressive. In the beginning, freckle-like pigmentations appear upon the face, neck and backs of hands. Later, atrophic depressions, telangiectases and diffuse atrophy make their appearance. In the

course of a few years warty growths occur upon the pigmented spots and develop into epitheliomatous, sarcomatous or angiomatic tumors. The disease terminates fatally after a lapse of some years.

Etiology.—Congenital predisposition is the only known cause. Several children in the same family are usually affected.

Pathology.—Crocker believes the disease to be “an atrophic degeneration of the skin, dependent upon a primary neurosis to which there is a congenital predisposition.”

Prognosis.—Nearly all cases terminate fatally.

Treatment.—Local applications may be employed to ameliorate the condition of the skin, and when advisable the growths may be removed surgically.

SCLEREMA NEONATORUM.

Derivation.—Σκληρός, hard; νέον, lately.

Synonyms.—Scleroderma neonatorum; sclerema of the new-born.

Definition.—Sclerema neonatorum is a disease occurring at or shortly after birth, characterized by induration of the skin and subcutaneous tissue and local and general circulatory disturbance.

Symptoms.—The disease begins usually in the lower extremities and spreads upward, involving the trunk, arms and face. The skin is reddish, purplish or mottled, edematous, hard, rigid and cold. The rigidity, which resembles “rigor mortis,” renders motion of the joints almost impossible. Respiration is feeble, the pulse weak and the temperature subnormal. The infant is unable to take nourishment

and death results in a few days or weeks. In very rare instances recovery may spontaneously take place.

Etiology.—Obscure. Occurs most frequently in premature children. The immediate cause is a faulty capillary circulation due to pneumonia, feeble vitality, etc.

Treatment.—The treatment consists of: (1) Keeping up the body temperature (by means of an incubator, wrapping in wool or hot baths); (2) maintaining nutrition (by feeding through a tube, etc.); (3) centripetal friction with warm oils.

SCLERODERMA.

Derivation.—*Σκληρός*, hard; *δέρμα*, the skin.

Synonyms.—Hidebound disease; sclerema adultorum; sclerasis; dermatosclerosis.

Definition.—Scleroderma is a disease characterized by circumscribed or diffuse induration, rigidity and stiffening of the integument, terminating in atrophy.

Symptoms.—The disease is exceedingly rare. The skin manifestations may be preceded or accompanied by disturbance of cutaneous sensibility, such as pain, prickling, tingling, formication, etc., and by muscular cramps. The disease begins as a pronounced stiffening or hardening of the skin, which progresses gradually, or more rarely rapidly, until marked induration results. In some cases an edematous stage may precede the induration. When the disease is typically developed, the skin is thickened, tense, hard and immovable, acquiring in an advanced stage the feel of frozen skin, leather or even wood. It is bound down to the structures beneath, and is incapable of being pinched up. There is usually pigmentation of a yellowish or brownish hue.

After a variable duration the stage of induration passes on to the stage of atrophy. The skin then becomes thinned, shiny and tensely stretched over the bony prominences. The phalangeal joints are apt to become ankylosed in a semiflexed position (*sclerodactylye*).

The course of the disease is chronic, although in rare cases

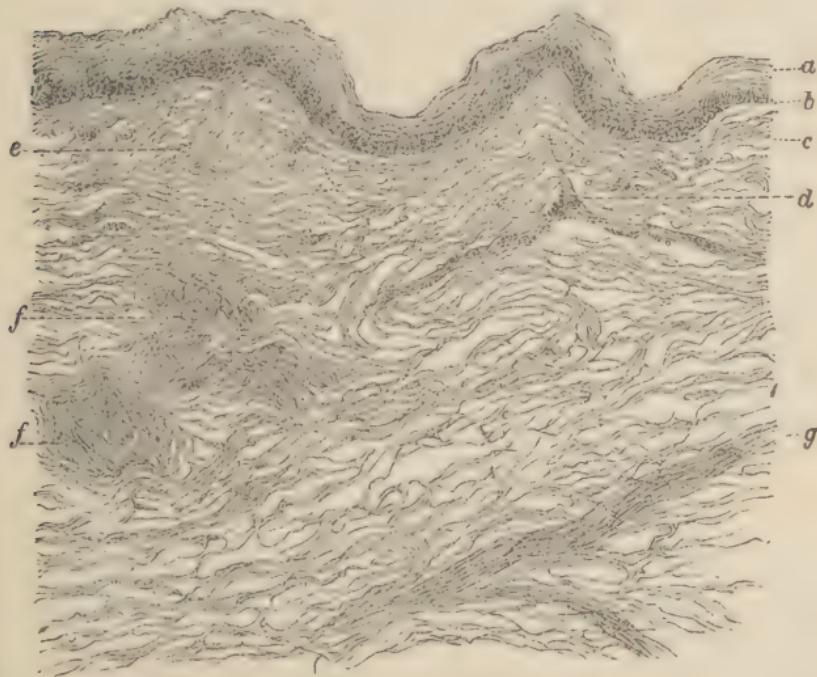

FIG. 63.—SCLERODERMA.

- a. Epidermis. b. Rete Malpighii, greatly pigmented. c. Cutis, very vascular.
- d. Pigment stripe from an obliterated vessel. e. Masses of pigment. f. Sections of muscular fibers. g. Longitudinal bands of the same.

it may be acute. The general health is, as a rule, not compromised. The parts most affected are the neck, face, forearms, chest and lower extremities.

Etiology.—Scleroderma occurs chiefly in early adult and middle age, and is far more common in women than in men.

Exposure to cold and wet, rheumatism and nerve shocks have been causal in many cases. The disease is brought about through the implication of the nervous system.

Pathology.—The chief changes noted in scleroderma are : an increase and condensation of the connective tissue in the corium and subcutaneous tissue, an increase in the elastic tissue and a diminution in the caliber of the blood-vessels. Later there is atrophy of the subcutaneous tissues.

Diagnosis.—The peculiar immobile, indurated, tightly adherent condition of the skin is highly characteristic of the disease. Morphea is looked upon by most writers as a circumscribed form of scleroderma.

Prognosis.—Unfavorable ; a few cases undergo spontaneous involution ; the majority persist throughout life.

Treatment.—Internal treatment is to be based upon general principles, arsenic, quinin and cod-liver oil being frequently of value. Locally, baths, massage with oily substances and electricity may be employed with benefit.

MORPHEA.

Derivation.—*Mop̄ēj*, a blotch.

Synonyms.—Circumscribed scleroderma ; keloid of Addison.

Definition.—Morphea is a disease characterized by rounded or oval, well-defined, firm, coin-sized or larger patches of a whitish-yellow or pinkish color surrounded by a violaceous zone.

Symptoms.—Discrete, rounded, oval or elongated patches, varying in size from a pea to the palm of the hand, develop slowly upon the face, neck, chest, abdomen or extremities.

When fully formed they are, as a rule, firm to the touch, but not hard. The color is pale pinkish, yellowish, violaceous or whitish. The surface is often shiny with a polished ivory appearance. Around the patches is a zone of a lilac or violaceous hue, due to dilated blood-vessels, or there may be yellowish or brownish pigmentation.

The course is variable, but as a rule chronic. The patches may undergo involution or may terminate in atrophy, leaving the integument whitish, thinned, shriveled and bound to the tissues beneath.

Etiology.—As in scleroderma, the nervous system is probably the seat of the disorder.

The disease occurs more frequently in women than in men. Many writers look upon morphea and scleroderma as identical.

Pathology.—Microscopically, there is seen an exudation around the sweat and sebaceous glands and blood-vessels, lessening the caliber of the latter. An atrophy or flattening of the papilla with an increase and condensation of the connective tissue take place, later resulting in atrophy.

Diagnosis.—There should not be much difficulty in distinguishing the patches of morphea from those of vitiligo and nerve-leprosy. The patches of vitiligo show no structural changes; neither do those of nerve-leprosy, which are, in addition, anesthetic.

Prognosis.—Guarded. Patches may disappear spontaneously, but are more likely to persist indefinitely.

Treatment.—The treatment is practically that of scleroderma—namely, tonics, massage and electricity.

CANITIES.

Derivation.—*Canus*, white.

Synonyms.—Grayness of the hair; whitening of the hair.

Definition.—Canities is an atrophic pigmentary affection of the hair characterized by circumscribed or general graying or whitening.

Symptoms.—When occurring in advanced years the condition is to be looked upon as physiologic (*canities senilis*). Not infrequently it occurs in early adult life (*canities prematura*). It may involve the entire hair of the head or only small patches, forming tufts of gray or white hair. The loss of pigment, as a rule, takes place slowly; it must be admitted, however, that in rare cases it is possible for hair to “turn white in a single night.” The condition persists throughout life.

Etiology.—Physiologic whitening of the hair is due to senility. The premature forms may be due to heredity, psychic shocks (fright, fear, etc.) and functional and organic nervous diseases.

Pathology.—The microscope shows partial or complete loss of pigment in the hair-substance. Sudden graying is supposed to be due to the sudden appearance of air-bubbles in the shafts of the hair.

Treatment.—Internal remedies are of little or no value. The whitened hairs may be dyed with:

R.	Argent. nitrat.,	gr. xv
	Ammon. carb.,	gr. xxij
	Ung. adipis,	ʒj.

For black shade (Kaposi).

R.	Acidi pyrogall.,	gr. xv
	Aq. cogn.,	ʒss
	Aq. ros.,	fʒiss.

For brown shade (Kaposi).

ALOPECIA.

Derivation.—*Ἀλωπηξ*, a fox.

Synonyms.—Baldness; calvities.

Definition.—Alopecia is a physiologic or pathologic deficiency or loss of hair, either partial or complete. The forms of alopecia may be classified as follows:

- I. Congenital alopecia.
- II. Senile alopecia.

III. Premature alopecia.	<i>(a)</i> Idiopathic.	Hereditary predisposition.	(1) Local disease.	Seborrhea. Eczema seborrhœicum. Psoriasis. Erysipelas. Lupus erythematosus. Syphilitic dermatitis. Folliculitis. Tinea tonsurans. Tinea favosa, etc.		
	<i>(b)</i> Symptomatic.					
	(2) General diseases.					
	Acute.		Chronic.	Typhoid fever. Variola. Scarlatina. Pregnancy, etc.		
	Chronic.		(2) General diseases.	Syphilis. Leprosy. Myxedema. Neurasthenia. Chronic intoxications. Anemia. Diabetes. Cancer. Uric acid diathesis. Phthisis, etc.		

CONGENITAL ALOPECIA.—This commonly manifests itself either as a scanty growth, a development only in certain localities or as a retarded appearance of the hair. In rare cases there may be complete absence of the hair, due to arrested development of the follicles. In such cases hereditary predisposition is usually present and there is apt to be, in addition, delayed or defective dentition.

SENIILE ALOPECIA.—As the name indicates, this form of baldness is observed in the aged. With the atrophic skin

changes that accompany senility there takes place a gradual thinning of the hair, beginning upon the vertex of the scalp, the frontal and the temporal regions, and slowly leading to a more or less complete baldness of the calvarium.

PREMATURE ALOPECIA.—This form of alopecia occurs in individuals chiefly between the ages of twenty and thirty-five. It may be either idiopathic or symptomatic.

In the *idiopathic* variety the scalp presents no abnormal condition. At first only a few hairs fall from time to time, being replaced by a shorter and finer growth. Later these fall and are followed by still finer hairs. In this manner the entire hair of the scalp may be lost. The affection occurs in both sexes, although much less frequently in women than in men. Heredity appears to be a strong predisposing factor.

The *symptomatic* form results from various local and general diseases. Rapid falling of the hair (*defluvium capillorum*) follows acute diseases, such as typhoid fever, small-pox, etc. Full regeneration of the hair follows the restoration to health.

Rapid and extensive loss of hair occurs with great frequency in the early stages of syphilis. The most prolific cause of premature alopecia is chronic dry seborrhea (*dandruff*) of the scalp. This affection, after a long duration, leads to atrophy of the hair-follicles.

Other local diseases, such as lupus erythematosus, erysipelas, psoriasis, eczema, tinea tonsurans, tinea favosa, etc., may all produce more or less marked alopecia.

Prognosis.—In congenital and senile alopecia treatment is of little or no avail. In idiopathic premature alopecia the prognosis should be extremely guarded. In symptomatic alopecia, particularly when there is a removable cause and no hereditary predisposition, the prognosis may be considered more favorable.

Treatment.—Internal treatment is to be employed whenever the condition depends upon a systemic cause. Such tonics as iron, strychnin, phosphorus, arsenic and cod-liver oil may often be prescribed with advantage.

Local treatment is of great importance, particularly when dandruff is present. It consists of the proper cleansing of the scalp and the stimulation of the sebaceous glands to healthy action.

The tincture of green soap makes an admirable shampoo for the removal of epithelial and sebaceous debris. This may be advantageously followed by such a hair-wash as :

R.	Resorcini,	3ij
	Acidi salicylici,	gr. xxx-3j
	Ol. ricini,	fʒ ss-fʒ iss
	Spts. vini rect.,	q. s. ad fʒ vj
	Ol. bergamott.,	fʒ j.
		M.

SIG.—Rub into the scalp each night.

When the scalp is accessible, ointments may be used :

R.	Sulph. præcip.,	gr. xxx-3j
	Petrolati,	ʒ ss
	Ol. bergamott.,	mxxx.

ALOPECIA AREATA.

Derivation.—*Αλωπηξ*, a fox.

Synonyms.—Alopecia circumscripta ; area Celsi.

Definition.—Alopecia areata is a disease of the hairy system characterized by the more or less sudden occurrence of round or oval, circumscribed, bald patches, in rare cases coalescing and producing total baldness.



FIG. 64.—ALOPECIA AREATA IN MOTHER AND CHILD.

Symptoms.—The disease is usually limited to the scalp, but may affect the beard, eyebrows, eyelashes and, in rare instances, the entire cutaneous surface.

As a rule, one, two or more patches are present upon the scalp. They are circumscribed and rounded, and vary in size from a coin to the palm of the hand. The skin is



FIG. 65.—SAME CHILD, FOUR MONTHS AFTER INSTITUTION OF TREATMENT.

smooth, soft, of a dead-white color and totally devoid of hair. Occasionally the patches are pinkish as a result of slight hyperemia. The follicular openings are contracted and less prominent than in the healthy scalp. To the feel the skin is thin, soft and pliable. In the beginning the patches are level or slightly elevated, whilst later they are sometimes slightly depressed.



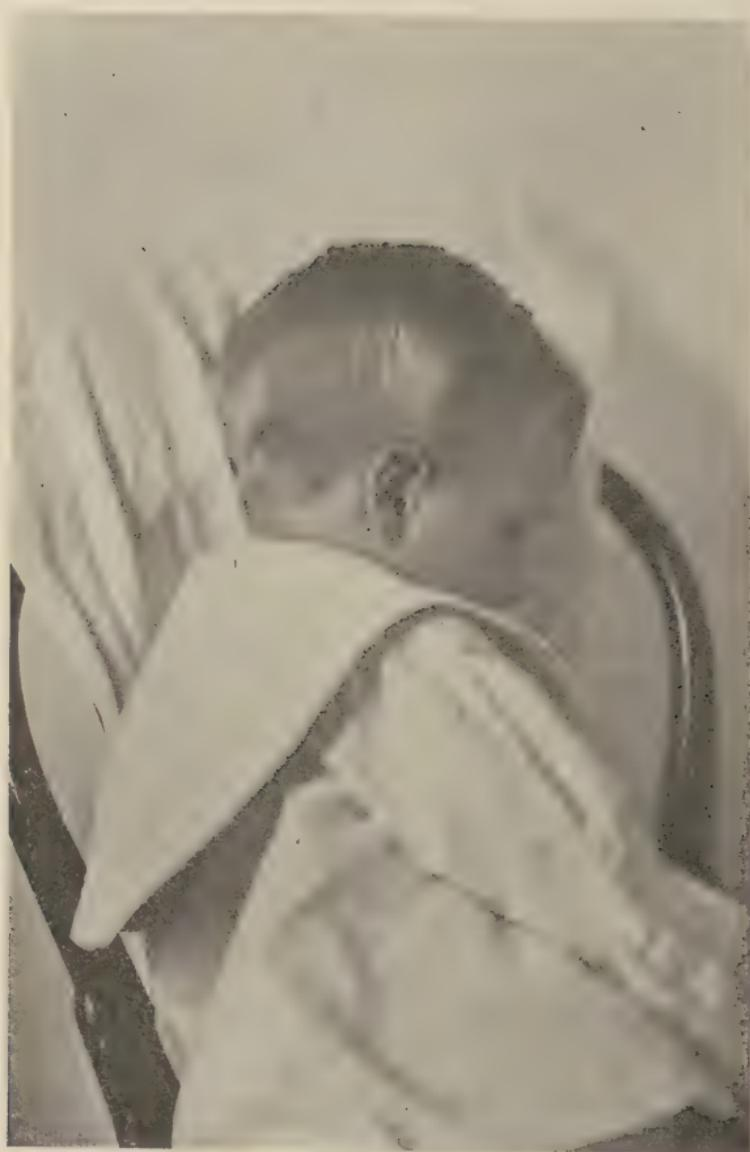

FIG. 66.—SAME CHILD, TEN MONTHS AFTER INSTITUTION OF TREATMENT.

The course of the disease is extremely variable. In some cases the bald patches develop suddenly in the course of a few hours. In other cases the hair loss is gradual, extending over a period of a few days or weeks. The areas then spread by peripheral extension until they reach a certain size, when they remain stationary.

The duration of the disease varies greatly. Recovery seldom occurs in less than a few months, while many cases last several years. In young individuals the hair almost invariably returns sooner or later. In adults the baldness may persist and prove refractory to all treatment.

When regrowth occurs, the patch is first covered by fine, downy, whitish hairs, which are either shed or later converted into coarse and pigmented hairs.

As a rule, there are no subjective symptoms.

Etiology.—The disease is said to have its origin in a functional nerve disturbance, interfering with the innervation of the hair-follicles. It has been noted to follow psychic shocks (fright, etc.), injuries to the scalp and section of nerves.

French writers insist upon the parasitic nature of alopecia areata and cite epidemics of this disease in support of its contagious character.

It is probable that there are two varieties, the one neurotic and the other parasitic.

Pathology.—The affected hairs show an atrophy of the shaft and the bulb. The skin changes are at first mildly inflammatory, later atrophic.

Diagnosis.—Alopecia areata is chiefly apt to be confounded with tinea tonsurans.

ALOPECIA AREATA.

1. Rapid onset.
2. Patches are :
 - (a) Totally devoid of hair.
 - (b) Pale or whitish in color.
 - (c) Smooth and soft
 - (d) Follicles contracted.
3. Absence of fungus.
4. Common in adolescence and adult life.

RINGWORM.

1. Slow, insidious onset.
2. Patches are :
 - (a) Covered with broken-off stumps.
 - (b) More or less reddened.
 - (c) Rough and scaly.
 - (d) Follicles prominent; "goose-flesh" appearance.
3. Trichophyton fungus present.
4. Occurs almost exclusively in childhood.

Prognosis.—In children recovery almost invariably takes place. In young adults the prognosis is guardedly favorable, while in advanced adults it is unfavorable. The duration of the disease is uncertain and relapses are not uncommon.

Treatment.—The internal treatment consists of the use of such tonics as iron, quinin, strychnin, cod-liver oil, phosphorus and arsenic. Duhring considers arsenic to be "especially serviceable."

The local treatment has for its object the stimulation of the scalp and the consequent increased blood-supply to the follicles. Among the many medicaments which have been advised are alcohol, cantharides, capsicum, the essential oils, turpentine, carbolic acid, ammonia, sulphur, iodin, mercury, beta-naphtol, etc.

The following lotion will be found of value :

R. Tinct. cantharidis,

Tinct. capsici, aa fʒ iss

Ol. ricini, fʒ ij

Aq. cologn., fʒ j.

M.

SIG.—Brush in vigorously once or twice a day.

Instead of lotions, ointments such as the following may be employed :

R. Beta-naphtol, gr. xxx
Petrolati, ʒ ss
Ol. bergamott., m xxx. M.
SIG.—Rub in thoroughly twice a day.

The faradic current applied with a wire-brush electrode is often useful. In obstinate cases blistering of the affected areas may be resorted to.

ATROPHIA PILORUM PROPRIA.

Synonym.—Atrophy of the hair.

Definition.—An idiopathic or symptomatic atrophy of the hair, characterized by diminution of size, dryness, brittleness and tendency to splitting.

Symptoms.—Symptomatic atrophy of the hair occurs in seborrhea, ringworm, phthisis, syphilis, the various fevers, etc.

The idiopathic form is exemplified in the following afflictions :

FRAGILITAS CRINUM.

This condition is marked by a brittle condition of the hair shaft. Commonly the caliber of the hair varies at different points, due to the presence of uneven and irregular formations. There is, in addition, tendency to splitting of the hair into two or more filaments.

TRICHORRHESIS NODOSA.

This condition is most frequently observed in the beard and mustache. It is characterized by spindle-shaped, bulbous,

translucent swellings along the hair shaft. Rupture takes place at the points of distention, the hairs frequently breaking off and leaving brush-like stumps.



FIG. 67.—TRICHLORRHESIS NODOSA.—(After Crocker.)

Treatment.—The treatment is not very satisfactory. Repeated cutting or shaving of the hair is sometimes followed by improvement.

ATROPHIA UNGUIS.

Synonyms.—Onychatrophia; atrophy of the nail.

Definition.—A congenital or acquired condition, characterized by decreased size or thickness of the nail, softening, splitting, crumbling and discoloration.

Symptoms.—In congenital atrophy the nails may be absent, defective, or distorted. In acquired atrophy, which is more common, the nail may be thin, opaque, narrow, friable, furrowed, laminated and otherwise distorted. Acquired atrophy results from wasting general diseases, syphilis and nerve injuries, and from such local disorders as psoriasis and eczema. When the nail is invaded by the fungus of ringworm or favus it is termed *onychomycosis*.

Treatment.—The treatment varies according to the cause. Syphilis and other constitutional diseases must receive their appropriate treatment. In other cases trimming and

scraping of the nails and friction with green soap are often of value. In onychomycosis mercurial preparations are of particular efficiency.

CLASS VII.—NEOPLASMATA—NEW GROWTHS.

KELOID.

Derivation.—*Xηλη*, a claw.

Synonyms.—Cheloid; keloid of Alibert.

Definition.—Keloid is a connective-tissue new growth, appearing as variously sized and shaped, smooth, firm, reddish, cicatriform elevations.

Symptoms.—The disease usually begins as a small pea-sized nodule, which, during the course of years, slowly increases in size. The shape is variable, being at times ovalish, cylindrical, crab-shaped or streaked. The growth is well defined, firmly implanted in the skin, smooth, firm and dense, with a shining pinkish or reddish color. Pain and tenderness are occasionally experienced.

The favorite situation is upon the trunk, particularly over the sternum.

Etiology.—Spontaneous keloid, or that form developing upon normal skin, is obscure as to origin. Cicatricial or false keloid springs up at the site of wounds, such as burns, cuts, eech bites, acne and variola lesions, etc.

Keloid is much more frequent in the colored than in the white race.

Pathology.—Keloid is made up of dense bundles of white fibrous tissue, running parallel with the axis of the tumor. The growth has its seat in the corium.

Prognosis.—Spontaneous involution occurs occasionally, although the growth is apt to persist throughout life.

FIG. 68.—SECTION OF A KELOID FROM THE FOREHEAD.

a. Epidermis. *b.* Rete Malpighii. *c.* Tissue of the cutis. *d.* Remnant of the cutis. *e.* Tense fibrous keloid tissue. *f.* Cell infiltration around the vessels.

Treatment.—Usually unsatisfactory. Excision is nearly always followed by recurrence. Multiple scarifications and electrolysis have been advised.

Benefit sometimes follows the long-continued application of lead or mercurial plaster.

FIBROMA.

Derivation.—*Fibra*, a fiber.

Synonyms.—Molluscum fibrosum; fibroma molluscum; molluscum pendulum.

Definition.—Fibroma is a connective-tissue growth situated in the corium and subcutaneous tissue, characterized by sessile or pedunculated, soft or firm, rounded, painless tumors, varying in size from a split pea to an egg, or larger.

Symptoms.—Fibromata occur either singly or, more



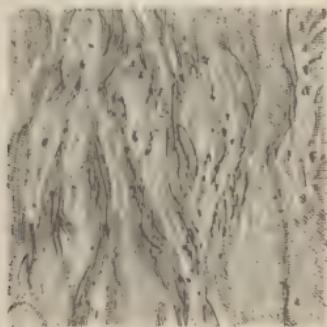

FIG. 69.—FIBROMA.

commonly, in numbers, when they are distributed over the greater part of the body. They vary in size from a pea to a cherry or even a pear. They have a uniformly soft consistency and are frequently pedunculated. The overlying skin may be normal, pinkish or reddish, stretched, hypertrophied or atrophied. The tumors are painless. Pendulous growths of great size occasionally ulcerate.

Etiology.—Obscure. Hereditary predisposition is the only known cause.

Pathology.—Recent tumors are made up of gelatinous young connective tissue; old tumors of dense, closely packed,

fibrous tissue. The growths are situated in the corium and subcutaneous tissue.

Diagnosis.—Molluscum fibrosum is to be distinguished

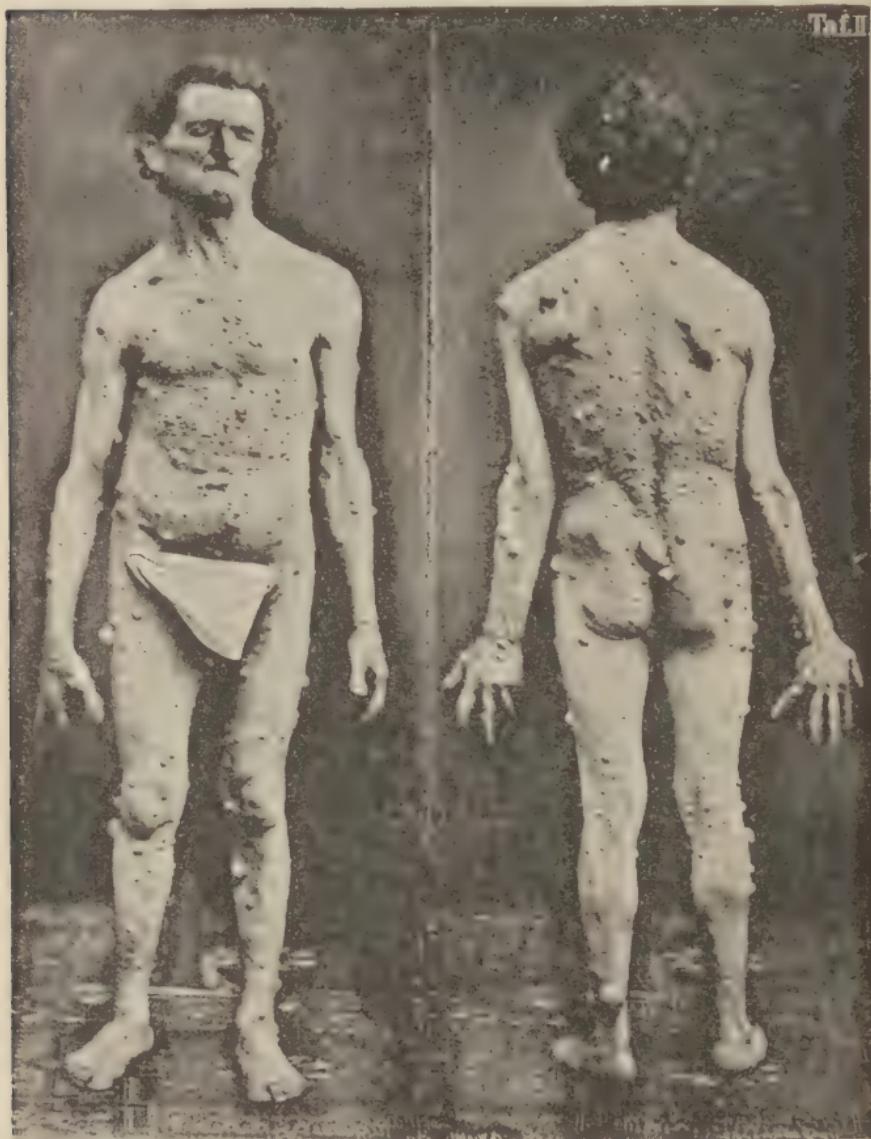

FIG. 70.—FIBROMA MOLLUSCUM.—(After Recklinghausen.)

from lipoma and neuroma. Lipomata are lobulated and softer, and neuromata are accompanied by pain.

Prognosis.—The tumors tend to increase in size and number, and persist throughout life.

Treatment.—Pedunculated tumors may be removed by means of the ligature or galvano-cautery. Others, if not too numerous, may be excised with the knife.

NEUROMA.

Derivation.—*Nεῦρον*, a nerve.

Synonym.—Nerve tumor.

Definition.—Neuroma of the skin is an affection characterized by one or more pinhead- to hazel-nut-sized tubercles, made up of connective tissue and nerve-fibers, and accompanied by severe paroxysmal pain.

Symptoms.—The condition is exceedingly rare. The nodules are purplish or pinkish, elastic and immovable, both painful and tender on pressure. The accompanying paroxysmal pain is often excruciating.

Pathology.—The growths are really neuro-fibromata, consisting of a mixture of connective tissue and medullated and non-medullated nerve-fibers. The tumors are seated in the corium.

Treatment.—Excision of the nerve-trunk leading to the growths has been twice tried, resulting in one case in temporary and in the other case in permanent amelioration.

XANTHOMA.

Derivation.—Ξανθός, yellow.

Synonyms.—Xanthelasma ; vitiligoidea.

Definition.—Xanthoma is a connective-tissue new growth,

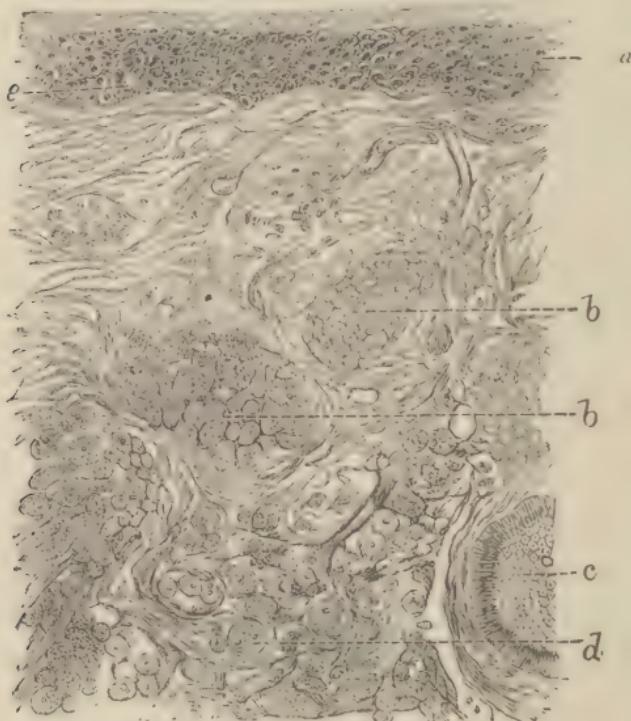

FIG. 71.—LARGE XANTHOMA PLAQUE FROM EYELID.—(After Crocker.)

- a. Rete Malpighii, many of the cells of which are undergoing vacuolation as at *c*.
- b. b. Cylindrical masses of xanthoma cells formed around a vessel.
- c. Hair follicle.
- d. Multi-nucleated granular xanthoma giant cell.

characterized by circumscribed flat or slightly raised yellowish patches or tubercles, commonly situated on the eyelids.

Symptoms.—There are two varieties—the macular (*xanthoma planum*) and the tubercular (*xanthoma tuberosum*).

XANTHOMA PLANUM

Occurs usually upon the upper eyelids as pea-sized or larger, soft, smooth, flat or slightly elevated, circumscribed patches of a "chamois leather" color.

XANTHOMA TUBEROSUM

Occurs upon the neck, body or extremities as pinhead- to pea-sized or larger, rounded, raised, yellowish patches or tubercles.

The two forms occasionally coexist. When the lesions are numerous and wide-spread the designation *xanthoma multiplex* is employed.

A form of xanthoma known as *xanthoma diabetorum* occurs in individuals suffering from glycosuria.

Etiology.—Xanthoma occurs usually in middle life, and is more common in women than in men. There is often an antecedent history of jaundice, particularly in the tuberous variety.

Pathology.—Pollitzer's investigations would seem to prove that the chief pathologic process in xanthoma planum is a fatty degeneration of embryonically misplaced muscle fibers in the skin.

Microscopic sections show a connective-tissue new growth, in the interstices of which are nests of large epithelioid, fatty degenerated and infiltrated cells.

Prognosis.—After progressing to a certain size the lesions remain stationary for an indefinite period.

Treatment.—Whenever desired the growths may be removed by means of the knife, galvano-cautery or electrolysis.

MYOMA.

Derivation.—*Mυῶν*, muscle.

Synonyms.—Myoma cutis; dermatomyoma; liomyoma cutis.

Definition.—Myoma cutis is a rare affection, characterized by single, or more rarely multiple, smooth, pale red, pea- to bean-sized tumors, made up of smooth muscle fibers.

Symptoms.—Simple myoma (liomyoma) is rare and appears as small, pea-sized, pale red elastic growths, occurring most frequently upon the upper extremities.

Dartoid myoma (more common) appears usually as a soli-



FIG. 72.—MYOMA.

tary hazel-nut- to orange-sized, sessile or pedunculated tumor, occurring upon the breasts, scrotum or labia majora.

Pathology.—The tumors consist chiefly of unstriped muscular fibers, but may contain fibrous connective tissue (*fibromyoma*), vascular tissue (*angiomyoma*, *myoma telangiectodes*) or lymphatic tissue (*lymphangiomyoma*).

Treatment.—When practicable, excision may be advised.

NÆVUS VASCULOSUS.

Synonyms.—Nævus sanguineus; angioma.

Definition.—Vascular nevi are congenital formations composed chiefly of blood-vessels, having their seats in the skin and subcutaneous tissue.

Symptoms.—There are two varieties:

1. *Port-wine Mark, Nævus Flammeus, Angioma Simplex.*—

Flat, non-elevated, smooth patches of a reddish or purplish color.

2. *Angioma Cavernosum, Nævus Tuberousus.*—Circumscribed, elevated, erectile, pulsating, purplish tumors, with a rugose or smooth surface.

Both varieties are seen most frequently upon the head and face.

Pathology.—In the flat or simple angioma there is a new growth, involving chiefly the capillaries of the corium. In angioma cavernosum there is a hypertrophy of the blood-vessels (both arteries and veins), of the corium and of the subcutaneous tissue, with a variable amount of connective-tissue overgrowth.

Treatment.—Pinhead-sized nevi are best treated by electrolysis, the thermo-cautery or nitric acid applied upon a pointed stick. For the "port-wine mark" electrolysis is by far the most valuable procedure.

Cavernous angioma may be treated by vaccination, ligation, galvano-cautery, electrolysis or excision.

TELANGIECTASIS.

Definition.—Telangiectasis is a term applied to a vascular new growth or enlargement of capillaries developed in adult life.

Telangiectases are *acquired* growths; nevi are *congenital* growths.

Symptoms.—They occur either in circumscribed, elevated, pea-sized patches, with radiating capillaries (*nævus varaneus, spider nevus*), or as a generalized dilatation of ves-

sels (*rosacea*). The latter is apt to be complicated by acne lesions. The face and chest are the regions usually affected.

Treatment.—The condition is most successfully treated by electrolysis.

LYMPHANGIOMA.

Derivation.—*λυμφαγγεῖα*, lymph-vessels.

Symptoms.—The disease is extremely rare. There are two varieties :

LYMPHANGIOMA CIRCUMSCRIPTUM (*lymphangiectodes*) is characterized by numerous small, closely aggregated, deep-seated, translucent vesicles, which have either the normal tint of the skin or are yellowish or pinkish. They are usually seated upon the upper parts of the extremities.

The disease, as a rule, makes its appearance in infancy or early childhood.

LYMPHANGIOMA TUBEROSUM MULTIPLEX appears as numerous, scattered, pea- to bean-sized, elevated, brownish-red, glistening tubercles, occurring most frequently upon the trunk. The tubercles are somewhat painful on pressure.

Pathology.—Lymphangioma shows, under the microscope, both dilatation of preexisting lymph-channels and formation of new lymphatic vessels and spaces.

Treatment.—When desirable, extirpation by means of electrolysis or excision.

RHINOSCLEROMA.

Derivation.—*Pīs*, or *βīv*, the nose ; *σκληρός*, hard.

Definition.—Rhinoscleroma is a rare disease, affecting the skin and mucous membrane of the nose, and characterized

by irregularly shaped, flattened new growths of almost stony hardness.

Symptoms.—The growth, which begins usually upon the alæ of the nose, consists of circumscribed, dense, hard nodules, which tend to become confluent. The overlying skin is normal in color or may be reddened. The disease runs an extremely slow course, the growths gradually encroaching upon the nares until partial or complete stenosis is

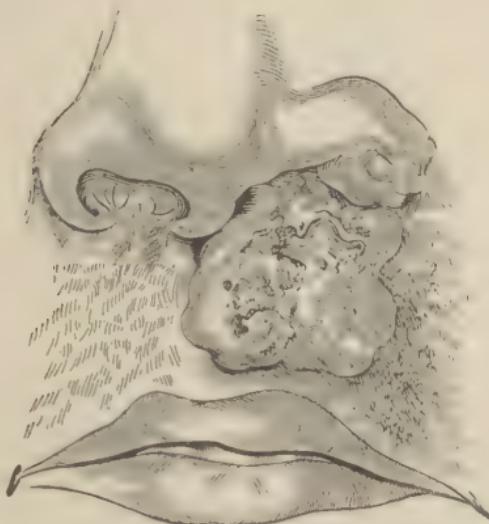

FIG. 73.—RHINOSCLEROMA.—(After Hebra.)

produced. Ulceration rarely, if ever, occurs. There are no subjective symptoms.

Pathology.—The growth is looked upon as an infectious granuloma. Bacilli have been isolated which are believed to be causative. The microscope shows a dense cell infiltration.

Prognosis.—Unfavorable. The affection usually persists throughout life.

Treatment.—Antiseptic tampons or tents are valuable to

preserve the caliber of the nasal orifices. Caustics and the knife have been used, but the results of treatment are unsatisfactory. Excision is followed by recurrence.

LUPUS ERYTHEMATOSUS.

Derivation.—*Lupus*, a wolf.

Synonyms.—Lupus erythematoses; seborrhea congestiva; lupus non-exedens.

Definition.—Lupus erythematosus is a cutaneous new growth characterized by well-defined reddish patches covered with yellowish or grayish adherent scales.

Symptoms.—The disease begins as one or more rounded or oval, pinhead- to pea-sized erythematous spots, which increase in size, either by peripheral extension or by coalescence of neighboring lesions. When fully developed, the disease appears as one or more sharply marginated, reddish or violaceous patches, varying in size from a small coin to the palm of the hand. The surface is covered by grayish or yellowish scales, firmly adherent to and dipping down into the patulous and distended openings of the sebaceous glands. The border of the patch is somewhat elevated, while the central portion is slightly depressed. Whitish atrophic scarring is usually present and is characteristic of the disease. There is more or less infiltration and thickening. The subjective symptoms consist of moderate itching and burning.

The region most frequently affected is the face, particularly the cheeks and nose. The lips and, more rarely, the buccal mucous membrane may also be attacked.

The disease pursues a slow course, lasting months, and at

times years. Occasionally involution of the patches occurs, with or without the persistence of scars.



FIG. 74.—LUPUS ERYTHEMATOSUS, THE SO-CALLED "BUTTERFLY-SHAPED PATCH."

Etiology.—The cause is obscure. Erythematous lupus is essentially a disease of adult life. It is more common in women than in men. Disorders of the sebaceous glands act

as predisposing causes, and a seborrhea not infrequently precedes its development.

Pathology.—*Lupus erythematosus* is considered by some

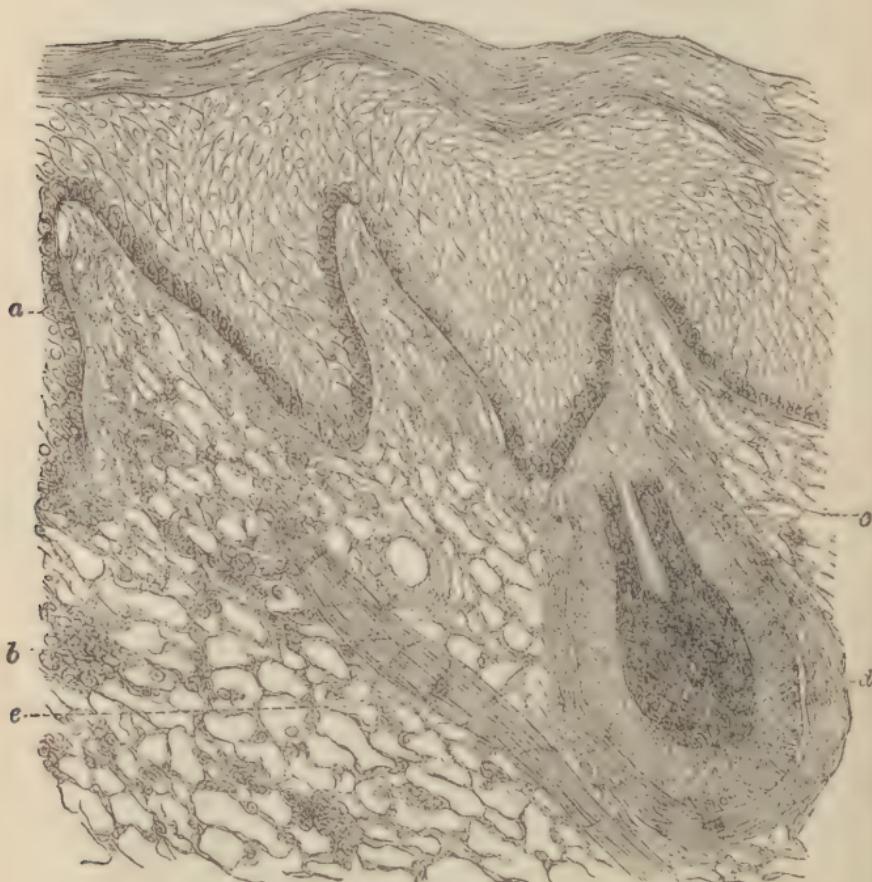

FIG. 75.—*LUPUS ERYTHEMATOSUS*.—(After Neumann.)

a. Enlarged papillæ with cell infiltration. *b.* Great accumulation of cells.
c. Hair. *d.* Sebaceous gland with infiltration. *e.* Arrector pili.

as a new growth, by others as a chronic inflammation. There is visible under the microscope a dense, small cell infiltration in the upper layers of the corium, particularly around the

blood-vessels. Some of these cells are observed later to undergo granular and fatty degeneration. The sebaceous glands are hypertrophied. The layers of the epidermis are atrophic.

Diagnosis.—*Lupus erythematosus* may be distinguished from *lupus vulgaris* as follows:

LUPUS ERYTHEMATOSUS.	LUPUS VULGARIS.
1. Develops in adult life.	1. Develops in childhood or youth.
2. Disease is superficial.	2. Disease is deep-seated.
3. The lesions are well-defined scaly patches.	3. The lesions are discrete papules and tubercles.
4. Sebaceous ducts patentous or distended.	4. Sebaceous system not involved.
5. Ulceration never occurs.	5. Ulceration with scarring nearly always present.

Prognosis.—Favorable as to ultimate cure, but guarded as to duration of disease.

Treatment.—But little reliance is to be placed upon internal treatment, although such drugs as iodin, arsenic, cod-liver oil, etc., are occasionally of value.

The local treatment consists of the use of sedative or stimulating applications, caustics or surgical manipulation according to the nature of the case.

Inasmuch as a certain number of cases get spontaneously well with little or no scarring, the milder remedies should always be given a fair trial before proceeding to the use of caustics and the like.

Most cases do well under stimulating applications. An admirable method is to vigorously rub into the part, every day or every other day, *sapo viridis* or the tincture of green soap. This may be followed by a soothing ointment.

Sulphur, either in ointment ($\frac{3}{j}$ to $\frac{3}{ij}$ of precipitated sulphur to $\frac{3}{j}$) or lotion, is a most efficient remedy.

A combination of sulphur and tar makes a useful formula:

R.	Sulph. præcip.,	$\frac{3}{j}$	
	Ol. cadini,	$\frac{f}{3}j$	
	Ung. zinci oxidii,	$\frac{3}{j}$	M.

SIG.—Apply twice a day.

Crocker speaks well of the use of collodion either alone or with salicylic acid (gr. x–xxx to $\frac{3}{j}$) incorporated in it.

Plasters are frequently of great value. Those most employed are the ordinary mercurial plaster and a ten to twenty per cent. salicylic acid plaster.

When these remedies fail, and when the affection is severe and of long standing, one may cautiously resort to the use of such caustics as pure carbolic or trichloracetic acid, liquor potassæ, nitrate of silver, etc.

Scarification and superficial curetting are often followed by good results.

LUPUS VULGARIS.

Derivation.—*Lupus*, a wolf.

Synonyms.—Lupus exedens; lupus exulcerans; noli-me-tangere; tuberculosis of the skin (one form).

Definition.—Lupus vulgaris is a tuberculous cellular new growth, characterized by reddish or brownish patches consisting of papules, nodules and flat infiltrations, usually terminating in ulceration and scarring.

Symptoms.—The disease commonly begins as numerous pinpoint- to pinhead-sized, grouped or disseminated, reddish, yellowish or brownish flat papules. They are softer than the

surrounding skin, in which they appear to be imbedded. Hutchinson has likened their appearance to "apple jelly."

These papules develop later into pea-sized or larger tuber-



FIG. 76.—*LUPUS VULGARIS.*

cles or nodules, which ultimately become aggregated in variously sized and shaped patches covered with imperfectly formed epidermis. After a variable duration the nodules

coalesce chiefly by individual extension, forming dull red, raised, soft patches.

The lupus nodules or patches may remain stationary for

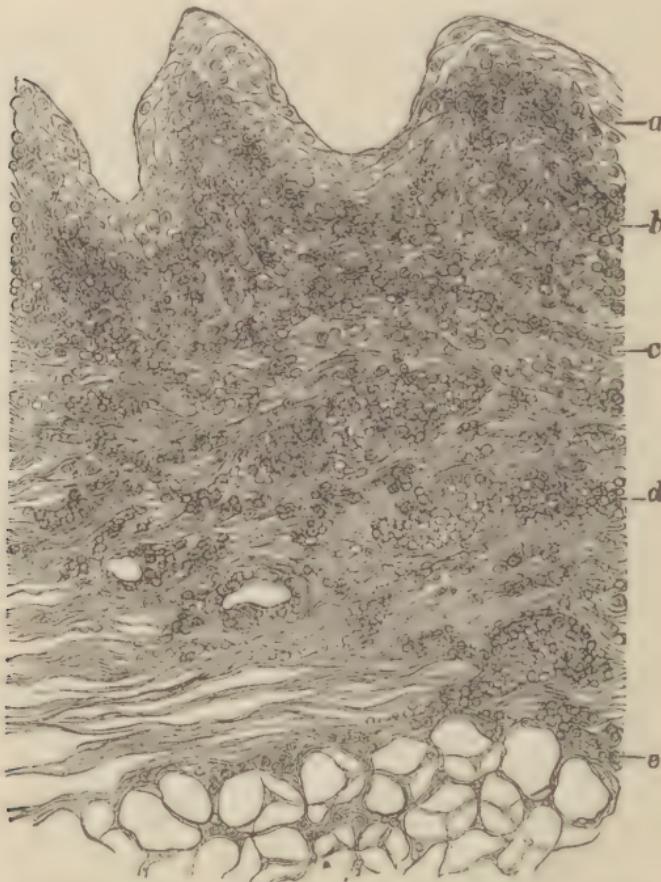

FIG. 77.—SECTION OF A LUPUS TUBERCLE FROM THE CHEEK.—(After Neumann.)

a. Rete Malpighii. *b.* Cell infiltration of the papilla. *c* and *d.* Accumulation of cells in the upper and lower layers of the cutis. *e.* The same in the panniculus adiposus.

some time, but sooner or later undergo retrogressive change. The lesions may disappear by absorption, leaving a somewhat scarred, scaly and atrophic skin (*lupus exfoliativus*), or, as is

the more usual course, by ulceration, with resulting crusts and cicatrices (*lupus exedens*, *lupus exulcerans*).

At times exuberant granulations spring up upon the borders of the ulcer (*lupus hypertrophicus*), or there may develop even papillomatous outgrowths (*lupus papillomatous*).

The most frequent seat of lupus is upon the face particularly the nose, cheeks and ears. The trunk and extremities may also be involved. Besides the skin, lupus occasionally attacks the mucous membrane and cartilage of the nose, mouth, pharynx, larynx or ears.

Subjective symptoms are, as a rule, wanting, although there may be slight pain.

The course of the disease is eminently chronic, the affection persisting for years, and frequently a lifetime.

Etiology.—The vast majority of cases begin before the age of twenty, and many before the age of ten. The disease, however, is never congenital.

Lupus vulgaris is due to the invasion of the skin by the tubercle bacillus. •

Pathology.—A section of lupus tissue shows, under the microscope, sharply circumscribed nests of cell infiltration in the deeper layers of the corium. Epithelioid cells are present in varying numbers and giant cells in abundance. Tubercle bacilli are few and only discoverable by examination of many sections. When ulceration occurs, the center of the nodules undergo coagulation necrosis and fatty degeneration.

Diagnosis.—The diseases most apt to be confounded with lupus vulgaris are the tubercular syphiloderm, lupus erythematosus and epithelioma.

LUPUS VULGARIS.

1. Develops usually before the age of puberty.
2. Course slow.
3. History, perhaps, of scrofulous hereditary tendency.
4. Concomitant signs of tuberculous diathesis.
5. Nodules soft.
6. Ulcers are comparatively superficial, with irregular, undermined edges; discharge slight; crusts scant and reddish-brown.
7. Scars yellowish, shrunken and hard.
8. Refractory to all but destructive measures.

TUBERCULAR SYPHILODERM.

1. Develops after the age of puberty.
2. Course rapid.
3. History of infection.
4. Concomitant signs of syphilis.
5. Nodules hard.
6. Ulcers are deep, with sharp-cut edges; discharge copious; crusts bulky and greenish.
7. Scars whitish, soft and smooth.
8. Rapid healing under the iodids and mercury.

The differential diagnosis from lupus erythematosus will be found under that disease.

LUPUS VULGARIS.

1. Develops usually before puberty.
2. Course extremely slow.
3. Little or no pain.
4. Ulcers multiple and superficial.
5. Edges and base soft.

EPITHELIOMA.

1. Develops in middle and advanced life.
2. Course more rapid.
3. Usually painful.
4. Ulcers single and deep.
5. Edges and base hard. Characteristic pearly border.

Prognosis.—The disease runs an eminently chronic course. The prognosis depends upon the age of the patient and the form, extent and duration of the disease. Occurring in small circumscribed patches the prognosis is favorable.

Treatment.—General hygienic measures, such as nutritious diet, fresh air, exercise, etc., should receive attention.

In many cases the administration of such remedies as cod-liver oil, iodid of iron, etc., is indicated, although no direct curative influence is to be expected from their use. Thyroid extract and tuberculin have been used in some cases with encouraging results. Their curative value, however, is at the present time still conjectural.

Local treatment has for its object the extirpation of the lupus tissue with as little resultant scarring as possible.

Before resorting to chemical caustics or surgical interference, it is well in some cases to employ milder measures.

In hyperemic cases the condition is sometimes improved by the continued application of calamin lotion. Mercurial plas-



FIG. 78.—DERMAL CURETS.

ter occasionally exerts a beneficent influence in the disease. A salicylic acid (twenty per cent.), creosote (forty per cent.) or resorcin plaster may be used with good results.

Most cases, however, require more heroic treatment.

The solid stick of nitrate of silver is useful in the treatment of small discrete lesions. It is bored into the tissue until the nodule is destroyed. Every few days new lesions are attacked.

Pyrogallic acid is a slow but practically painless caustic. It may be used in ointment or as a paint.

Brocq advises the following:

R. Acidi pyrogallici,
Acidi salicylici, ää gr. 1
Collodii, f 3j. M.

SIG.—Paint on the part every day until a slough is produced.

Arsenious acid is a rapid caustic, exerting a selective action upon diseased tissue. It is, however, very painful, and can only be used over small areas, on account of the danger of absorption.

R. Acidi arseniosi, gr. xx
Pulv. acacie, 5 j.
Aquæ, q. s. ft. past. M.

SIG.—Spread on lint and apply for twenty four hours. Then poultice until slough comes away.

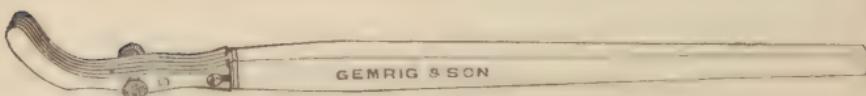

FIG. 79.—MULTIPLE SCARIFIER.

Chlorid of zinc is an efficient caustic, not so painful as arsenic. It does not, however, select diseased tissue.

R.	Zinci chloridi,	$\frac{3}{3}$	xvj
	Pulv. opii,	$\frac{3}{3}$	iss
	Acidi hydrochlorici,	f $\frac{3}{3}$	vj
	Aq. bullientis,	f $\frac{3}{3}$	xx.
	(Middlesex Hospital formula.)		M.

SIG.—To one ounce of the solution add two drams of wheaten flour.
Spread the paste upon lint and apply for twenty-four hours.

Curetting is an extremely valuable procedure. It is often supplemented by the use of a caustic or the application of the Pacquelin cautery.

Scarification is a most useful measure, particularly in diffuse superficial patches. Numerous parallel incisions crossed at right angles by others, are made through the skin by means of a sharp scalpel or scarifier. This is often advantageously followed by the application of an iodoform ointment or a bichlorid lotion.

The *galvano-cautery* and the *Pacquelin cautery* find a distinct field of usefulness in the treatment of certain forms of this disease.

SCROFULODERMA.

Derivation.—*Scrofa*, a sow.

Definition.—Scrofuloderma is a tuberculous affection of the skin and subcutaneous tissues, originating in the lymph-glands and terminating in ulceration of the integument.

Symptoms.—The affection begins in one or more lymph-glands which become swollen constituting variously sized tumors, unaccompanied by redness or pain. Later these glands undergo caseation and suppuration, the overlying skin becoming tense, violaceous and riddled with sinuses, which permit the escape of a caseous, sanguous pus.

The scrofulous ulcer is usually almond-shaped, with thin, violaceous, undermined edges and an uneven base made up of pale, flabby granulations.

The course is slowly progressive. When cicatrization occurs the scars are seen to be irregular, knotty and hard.

The most common seat of the disease is about the face and neck.

Conjunctivitis, keratitis, blepharitis, rhinorrhea, otorrhea, bone trouble, etc., are at times associated with the lymphatic and cutaneous involvement.

Etiology.—Scrofuloderma is a form of cutaneous tuberculosis and is due to the tubercle bacillus.

Diagnosis.—From lupus vulgaris, scrofuloderma may be distinguished by the absence of outlying tubercles and patches. From syphilis it may be distinguished by the peculiar character of the scrofulous ulcer, the history, course and presence of other signs of struma.

Treatment.—The constitutional treatment consists of good food, proper hygiene and the use of such tonics as cod-liver oil and iodid of iron.

The local treatment has for its object the destruction of the ulcers. This may be accomplished by the use of the curet or caustics.

VERRUCA NECROGENICA.

Synonyms.—Tuberculosis verrucosa cutis; postmortem wart; anatomic tubercle.

Definition.—Verruca necrogenica is a tuberculous disease, occurring usually about the knuckles, characterized by one or several verrucous nodules.

Symptoms.—The affection begins at the site of an abrasion as an inflammatory vesico-pustule; this slowly increases in size, and is attended by burning and itching. The fully developed lesion is usually bean-sized, flattened and covered with a horny or warty surface or with crusts. The fingers and knuckles are the favorite seats.

A somewhat similar condition, described under the name of *tuberculosis verrucosa cutis*, is characterized by circumscribed warty plaques of a violaceous color occurring most commonly upon the forearms and legs.

Etiology.—The affection occurs in physicians, dissecting-

room attendants and those coming in contact with the cadaver.

Pathology.—The disease is produced by inoculation with the tubercle bacillus. This organism is found in the tissues.

Prognosis.—Unless proper treatment is instituted the disease is progressive.

Treatment.—The treatment consists of destruction of the diseased tissues by means of the curet or such caustics as



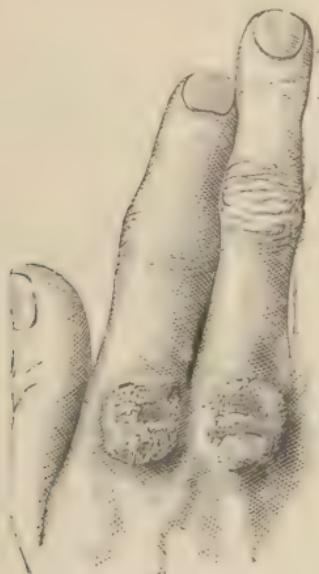

FIG. 80.—VERRUCA NECROGENICA.—(After model in Guy's Museum.)

nitric acid, caustic potash, etc. The preliminary application of a twenty-five per cent. salicylic acid plaster facilitates the treatment.

SYPHILODERMA.

Derivation.—Σῦς, and φίλος, a companion of swine.

Synonyms.—Syphilis cutanea; dermatosyphilis; syphilis of the skin; lues.

Definition.—Syphilis is a chronic, specific, contagious, hereditary disease, involving with predilection the skin and nervous system, but capable of affecting any organ or tissue.

Symptoms.—Syphiloderma constitutes about ten per cent. of all skin affections.

The eruption of syphilis may be macular, papular, vesicular (rare), pustular, bullous, tubercular, gummatous or mixed.

General characteristics of syphilitic eruptions:

1. **Distribution.**—Early or secondary eruptions are generalized and symmetric. The late or tertiary eruptions are circumscribed and asymmetric.

2. **Color.**—The color is brownish or yellowish-red, often ham- or copper-colored. The lesions have a cold, non-inflammatory appearance.

3. **Absence of subjective symptoms.**—Itching, burning and pain are, as a rule, absent.

4. **Polymorphism or multiformity.**—Several types of lesions are often seen associated, such as papules and pustules.

5. **Configuration.**—Papular and tubercular eruptions, particularly the latter, are apt to assume a circular, crescentic or serpiginous arrangement.

The early eruptions of syphilis are often preceded by fever, lassitude, headache, muscular and osseous pains, and accompanied by anemia, enlargement of lymphatic glands, con-

gestion and ulceration of throat, mucous patches, alopecia, etc.

The early eruptions may be distinguished from the late eruptions as follows:

EARLY ERUPTIONS.

1. Accompanied by constitutional disturbances, sore throat, alopecia, etc.
2. Eruption generalized and symmetric.
3. Lesions comparatively superficial and not destructive.
4. Eruption macular, papular or pustular.

LATE ERUPTIONS.

1. Accompanied by osteoscopic pains and stigmata of former lesions.
2. Eruption circumscribed and asymmetric.
3. Lesions deep-seated and destructive.
4. Eruption tubercular, gummatous and ulcerative.

SYPHILODERMA ERYTHEMATOSUM (*Macular Syphiloderm, Roseola*).—The macular syphilide is the most frequent form assumed by the early eruption. It develops, usually, from six to eight weeks after the initial lesion. It is characterized by rounded, oval or irregular, pea- to fingernail-sized, ill-defined macules, which are at first of a rose-red color, later becoming violaceous, brownish or yellowish. The trunk, particularly the anterior surface, and the extremities are most abundantly involved. The face is usually exempted. The eruption lasts from one to four weeks. Papular lesions may also be present.

Diagnosis.—The macular syphiloderm is to be differentiated from measles, tinea versicolor and the rashes due to copaiba and other drugs.

MACULAR SYPHILODERM.	MEASLES.	TINEA VERSICOLOR.	DERMATITIS MEDICAMENTOSA (COPAIBA, QUININ).
(1) Associated symptoms of syphilis, mucous patches, alopecia, enlarged glands, etc.	(1)	(1)	(1)
(2) Fever occasional and usually slight.	(2) Considerable fever, and catarrhal symptoms involving eyes, throat and chest.	(2)	(2) Fever occasional.
(3) Eruption chiefly on trunk and extremities; face usually free.	(3) Face first involved; later trunk and extremities.	(3) Eruption confined to chest, shoulders and back.	(3) Face often involved.
(4) Eruption consists of pea- to finger-nail-sized, oval or rounded macules, at first rose-red, later violaceous, brownish or yellowish.	(4) Eruption consists of pinkish-red irregular macules or maculo-papules, at times crescentically arranged; appearance "blotchy."	(4) Eruption consists of large, irregular, yellowish-brown macules. Furfuraceous scaling Fungus present.	(4) Eruption erythematous or urticarial.
(5) Itching absent.	(5) Itching moderate.	(5) Itching moderate.	(5) Itching severe.

SYPHILODERMA PAPULOSUM occurs as two varieties—the large and the small papular syphilide.

The SMALL PAPULAR SYPHILODERM (*miliary papular syphilide*) may occur as an early or late manifestation. It is characterized by a profuse eruption, most abundant upon the trunk, arms and thighs, consisting of disseminated or grouped, pinhead- to millet-seed-sized, rounded or acuminated firm papules, with vesicular, pustular or scaly summits. The color is at first bright red, later brownish-red. Small pustules or large papules may be interspersed.

Diagnosis.—The miliary papular syphiloderm may be distinguished from lichen scrofulosorum, psoriasis punctata, keratosis pilaris and lichen ruber by the distribution and

extent of the eruption, the presence of interspersed large papules and pustules, and the associated symptoms of syphilis.



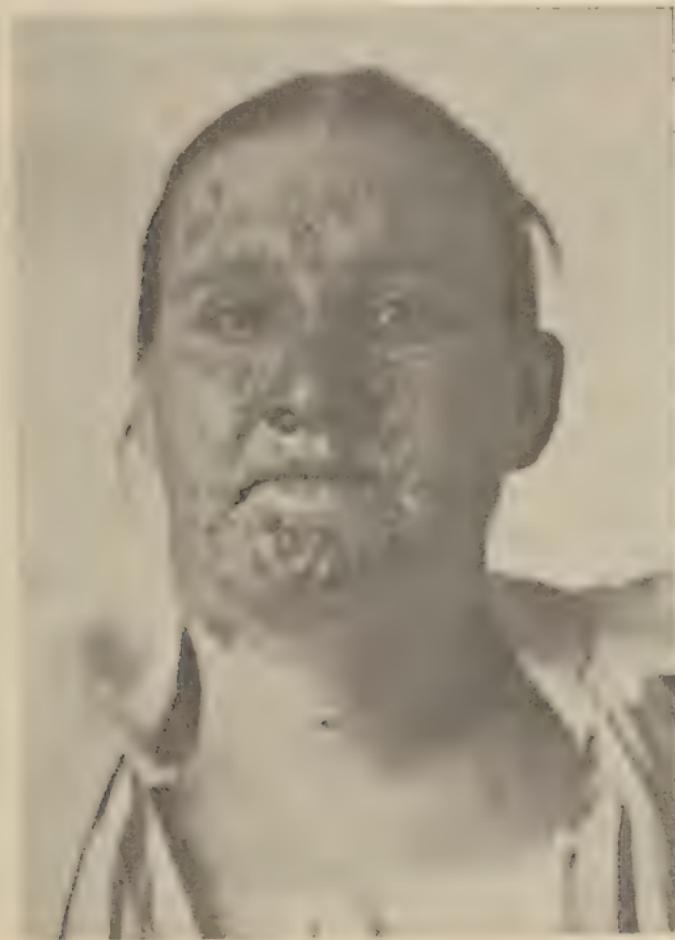

FIG. 81.—SYPHILODERMA PAPULO-TUBERCULOSUM.

The LARGE PAPULAR SYPHILODERM (*lenticular papular syphilide*) is an extremely common manifestation of syphilis, following often upon the macular eruption. It is character-

ized by pea- to fingernail-sized, rounded or oval, convexly flat, firm, brownish-red papules. The lesions develop slowly; are at first smooth, later scaly. The eruption is usually extensive, the forehead, nape of neck, chin, arms, genitals, etc., often being involved. The eruption persists for several weeks or months, responding rather readily to treatment.

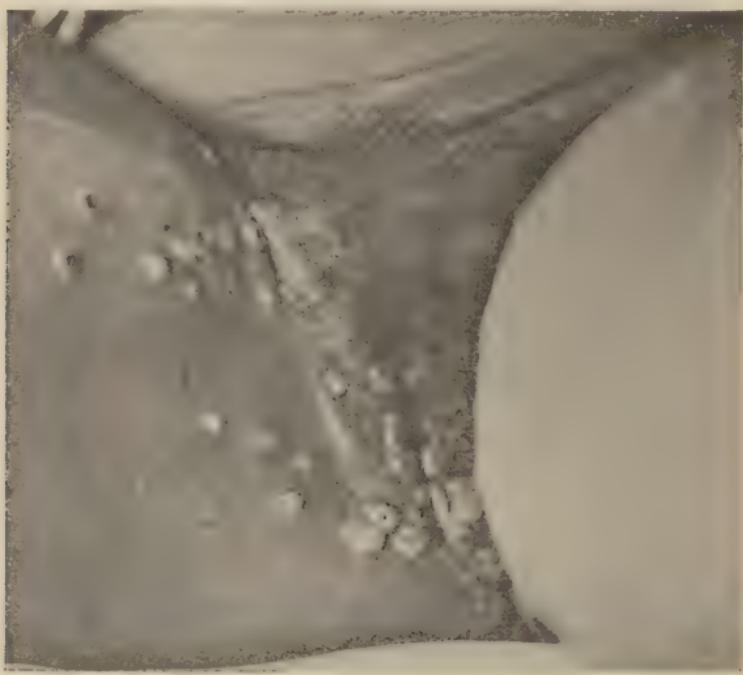

FIG. 82.—MOIST PAPULES.

The large, flat, papular syphiloderm may undergo certain changes, giving rise to (1) the moist papule and (2) the squamous papule.

The *moist papule* (*mucous patch, flat condyloma*) is a modified, large papular syphilide, occurring upon opposing skin surfaces such as the nates, perineum, genitalia, etc. It

differs from the dry papule in being moist, softer and flatter, and covered with a grayish mucoid pellicle made up of macerated epidermis. Large flat patches are occasionally formed through the coalescence of neighboring lesions. Moist papules occasionally become hypertrophic and covered with warty papillary growths (*hypertrophic or vegetating papules*).

The PAPULO-SQUAMOUS SYPHILODERM (*squamous syphilide*) results when the papules begin to desquamate. The lesions are flattened and covered with thin, scanty, dirty-grayish scales. The eruption is rarely extensive. It may occur anywhere upon the body, but shows a predilection for the palms and soles (*palmar and plantar syphiloderm*), where it constitutes an obstinate manifestation. When both palms or soles are affected the eruption is probably an early one; when unilateral it is late.

Diagnosis.—The disease most apt to be confounded with the papulo-squamous syphiloderm is psoriasis.

PAPULO-SQUAMOUS SYPHILODERM.

1. History of syphilis.
2. Concomitant signs present.
3. Favorite seats, palms and soles.
4. Itching absent.
5. Multiformity of lesions; uniformity in size.
6. Scales scanty and dirty-grayish.
7. Beneath the scales, infiltrated, dull red papules.

PSORIASIS.

1. History negative.
2. No associated signs.
3. Favorite seats, knees and elbows.
4. Itching present.
5. Uniformity of lesions; great variation in size.
6. Scales abundant, lamellar and silvery.
7. Beneath the scales, flat, reddish patches.

SYPHILODERMA VESICULOSUM.—The vesicular syphilide is

by far the rarest of all the cutaneous manifestations of syphilis. It occurs as small miliary or larger pea-sized (*varicelliform syphilide*), occasionally umbilicated vesicles, developing usually upon regions where the skin is thin. Papules and pustules may also be present. The eruption is an early one and runs a rapid course.

SYPHILODERMA PUSTULOSUM may be divided into four sub-varieties: (1) Small acuminated pustular syphilide, (2) large acuminated pustular syphilide, (3) small flat pustular syphilide, (4) large flat pustular syphilide.

The **SMALL ACUMINATED PUSTULAR SYPHILODERM** (*miliary pustular syphilide*) occurs as an early or late secondary manifestation. It is usually profusely generalized, consisting of small, disseminated or grouped, pinhead- to millet-seed-sized, acuminated pustules seated upon a dull red papular base. The lesions are located at the mouths of hair follicles, and are seen to be perforated by hairs. They soon dry to crusts, which fall off, leaving a fringe-like annular epidermal exfoliation around the base, which has been termed the "collarette." Miliary papules may also be present. The favorite regions are the arms, thighs, chest and back.

The **LARGE ACUMINATED PUSTULAR SYPHILODERM** (*acneiform syphilide*, *varioliform syphilide*) is a rather uncommon manifestation, occurring early and running a rapid and benign course. It consists of split-pea-sized or larger acuminated pustules, somewhat resembling acne or variolous lesions. The pustules dry to crusts, beneath which superficial ulceration takes place. The favorite regions are the scalp, face and trunk; more rarely the extremities.

Diagnosis.—Acne and small-pox are to be differentiated from this form of syphilide.

PAPULO-PUSTULAR SYPHILODERM.

1. Concomitant signs of syphilis.
2. Occurs usually in adult life.
3. Course acute.
4. Distribution general.
5. Color brownish-red or ham-colored.
6. Tendency to ulceration.

ACNE.

1. Absent.
2. Occurs at age of puberty.
3. Course chronic, with exacerbations.
4. Limitation of lesions to face.
5. Color light or dark red.
6. No tendency to ulceration.

Small-pox may be distinguished by the more severe constitutional disturbance, the early shot-like induration, the course of the lesions, their umbilication, and the absence of concomitant signs of syphilis.

The SMALL FLAT PUSTULAR SYPHILODERM (*impetigo-form syphilide*) is characterized by small, flat, pea-sized pustules, grouped in irregular clusters and occurring in the first year of the disease. Crusting occurs early and is profuse (*pustulo-crustaceous syphilide*), the color being yellowish, greenish or brownish. Beneath the crusts superficial or deep ulceration occurs. The favorite seats are the nose, mouth, beard, scalp and genitals.

Diagnosis.—The small, flat, pustular syphilide may be differentiated from contagious impetigo and pustular eczema by the history and course of the disease, the occurrence of ulceration and the concomitant signs of syphilis.

The LARGE FLAT PUSTULAR SYPHILODERM (*ecthyma-form syphilide*) occurs as a generalized eruption consisting of large fingernail-sized, flat pustules seated upon a dark red base. The pustules tend rapidly to crust.

There are two varieties—the superficial and the deep. The superficial form is characterized by flat, roundish or oval, brownish crusts, beneath which is a superficial ulceration.

This is a common and benign manifestation occurring during the first year of the disease. The favorite seats are the back, shoulders and extremities.

In the deep form, or *rupia*, the crusts are more bulky, conical, of a greenish or blackish color, and concentrically stratified, like the layers of an oyster-shell. Beneath the crust is a deep, punched-out ulcer covered with a greenish-yellow, puriform secretion. It is a late and malignant form.

SYPHILODERMA TUBERCULOSUM (*Tubercular Syphilide*).—This is a late or tertiary manifestation occurring usually between two and ten years after infection. It is characterized by disseminated or grouped pea- to hazel-nut-sized, rounded or acuminate, smooth, firm, deeply seated nodules. The color is brownish-red, coppery or yellowish-brown. The lesions are, as a rule, comparatively few and tend to become aggregated in groups, arranging themselves in circles or segments thereof. The coalescence of neighboring groups may produce patches of serpentine configuration (*serpiginous tubercular syphiloderm*). The eruption develops most frequently upon the face, particularly about the forehead and nose.

Tubercles disappear either by absorption, leaving a brownish stain, or by ulceration, with the production of scars. The ulcer is deeply punched out, with sharp-cut edges, often crescentic in shape and covered with a grayish-yellow, gummy secretion, which dries into brownish or greenish crusts.

Diagnosis.—The tubercular syphiloderm is to be distinguished from lupus vulgaris, leprosy and epithelioma, particularly the first named.

TUBERCULAR SYPHILODERM.

1. Develops after the age of puberty.
2. Course more or less rapid.
3. History of infection.
4. Concomitant signs of syphilis.
5. Nodules hard.
6. Ulcers are deep, with sharp-cut edges. Discharge copious, crusts bulky and greenish.
7. Scars whitish, soft and smooth.
8. Rapid healing under iodids and mercury.

LUPUS VULGARIS.

1. Develops usually at or before puberty.
2. Course chronic.
3. History negative.
4. Concomitant signs, perhaps, of tubercular diathesis.
5. Nodules soft.
6. Ulcers superficial, with soft, irregular, undermined edges. Discharge slight, crusts scanty and reddish-brown.
7. Scars yellowish, shrunken and hard.
8. Refractory to all but destructive measures.

SYPHILODERMA GUMMOSUM (*Gummatous Syphilide*).—This is a tertiary manifestation occurring some years after the contraction of the disease. It is characterized by a circumscribed infiltration in the subcutaneous tissue, manifesting itself clinically as one or several slightly raised, rounded or flat, painless tumors (*gumma*, *gummy tumor*, *syphiloma*).

The overlying skin is in the beginning normal, becoming pinkish or reddish only when ulceration is threatened. The deposit is at first pea-sized, but in the course of several weeks or months reaches the dimensions of a hazel-nut or walnut. It then softens, breaks down and ulcerates, destroying the skin, subcutaneous tissue, and at times other structures. The scarring is always smoother and less disfiguring than anticipated.

Diagnosis.—The gumma may be distinguished from furuncle, carbuncle, abscess, carcinoma, fibroma, lipoma, etc., by the origin, course and appearance of the lesion and the associated history.



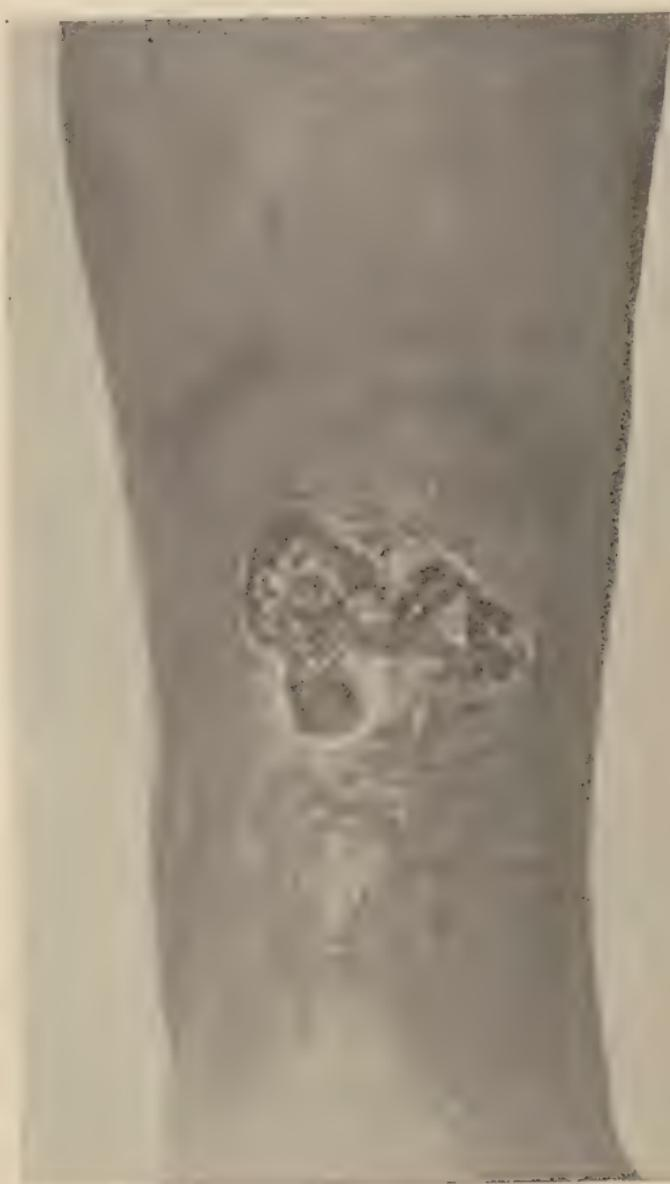

FIG. 83.—ULCERATING GUMMATOUS SYPHILODERM OF LEG.

SYPHILODERMA BULLOSUM (*bullosus syphilide, pemphigus syphiliticus*) occurs as an early symptom in hereditary syphilis and as a late manifestation in the acquired form. The blebs



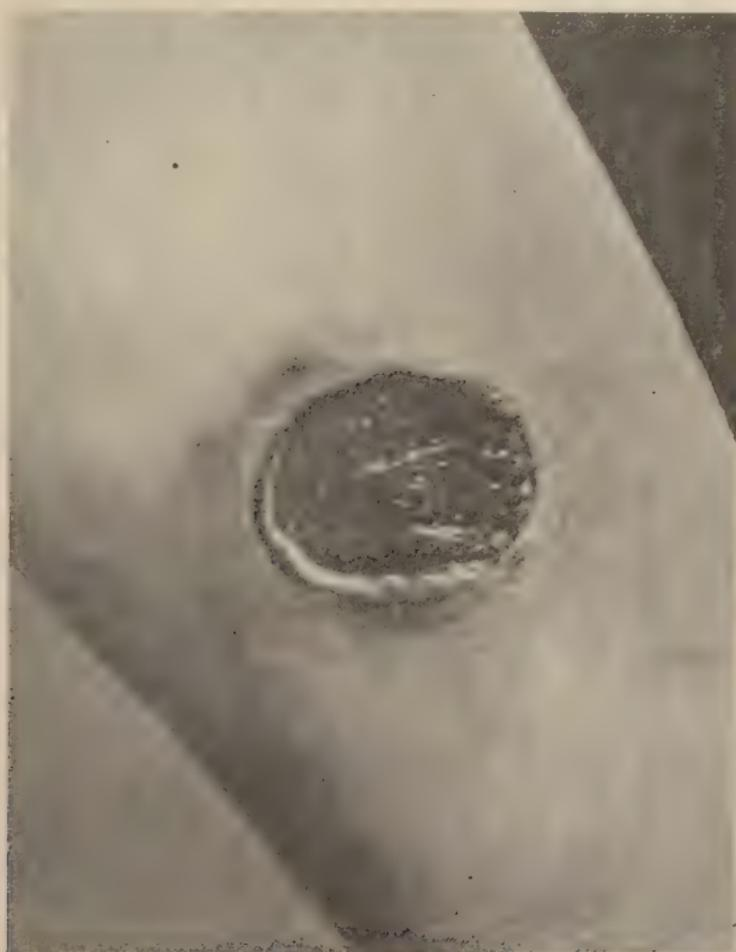

FIG. 84.—SYPHILITIC LEG ULCER.

are discrete, disseminated, round or oval, pea- to walnut-sized, and surrounded by a slight areola. The contents are at first serous, rapidly becoming purulent, and drying into

brownish or greenish crusts. The crusts may be large, bulky and raised or papular, as seen in the large, flat pustular syphiloderm. Beneath the crusts are erosions or ulcers, which heal with the formation of pigmented cicatrices. The bullous syphilide usually occurs in broken-down, cachectic individuals.

HEREDITARY SYPHILIS.

While infants are occasionally born with the syphilitic eruption upon them, it is far more common for it to develop some weeks after birth. Nearly all cases exhibit the secondary outbreak before the end of the second month, and practically never after the third month. The most common eruptions are the macular, papular and bullous.

The *macular* eruption consists of fingernail- to palm-sized indistinct yellowish or brownish-red or copper-colored erythematous patches, covered with a shining and wrinkled epidermis. The palms, soles, buttocks, thighs and genitalia are frequently attacked. The patches may be dry or moist, the latter resembling at times intertrigo or eczema.

The *papular* eruption often develops from the macular, the combination constituting the commonest syphilide observed in the infant. The papules are pea- to fingernail-sized, smooth, glazed and usually of a brownish or yellowish-red color. Occurring in the folds of the skin, they often degenerate into moist papules.

The *bullous* eruption is usually present at birth. It consists of variously sized discrete, flat or semi-globular blebs, situated upon an unhealthy-looking skin. When rupture takes place an excoriated or ulcerated base is exposed. The palms, soles, fingers and toes are most frequently involved.

In addition to the above eruptions the syphilitic infant

presents a weazened, senile, emaciated appearance, coryza or snuffles, hoarseness, mucus patches in the mouth, etc.

FIG. 85.—SYPHILITIC PAPULE FROM THE THIGH.—(After Neumann.)

a. Epidermis. *b.* Rete Malpighii. *c.* Cell infiltration in the corium and panniculus adiposus. *d.* New formation of connective tissue.

Pathology.—Syphilis is an infectious granuloma due in all

probability to the invasion of the system by a specific micro-organism.

The syphilitic process is characterized by a distinctly circumscribed and homogeneous cell infiltration, tending to

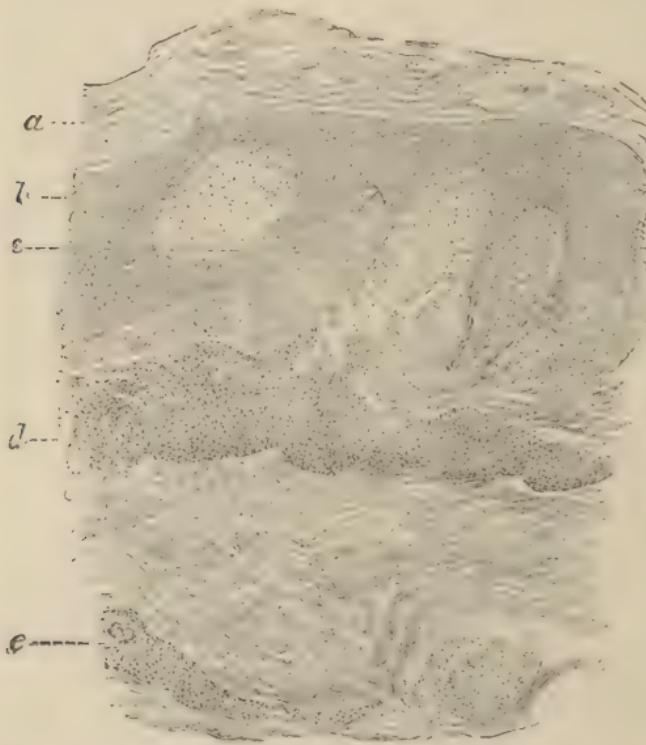

FIG. 86.—CIRCINATE SQUAMOUS SYPHILIDE.—(After Crocker.)

a. Horny layers forming scales. *b.* Oblique section of an enlarged papilla in a greatly thickened rete mucosum. *c.* Enormously enlarged papilla with cell exudation separating its fibers. *d.* Dense round cell infiltration in masses around the vessels. *e.* Similar cell exudation around a vessel of the deeper plexus. There is also a scanty cell effusion all through the corium.

spread upon the periphery, at the same time undergoing central involution. The infiltrate, which lies in the corium and subcutaneous tissue, disappears either by absorption or ulceration.

Prognosis.—The prognosis of acquired syphilis is in the vast majority of cases favorable. Malignant cases in rare instances prove fatal. In hereditary syphilis the prognosis is guarded, many infants succumbing to the disease.

Treatment.—The treatment of syphilis is largely constitutional, although this is at times supplemented by local measures. The constitutional treatment includes the use of *mercury, the iodids and tonics.*

Mercury is used alone in the early or secondary period, and conjoined with the use of potassium iodid in the late or tertiary stage. It exerts a specific curative influence upon the disease. It is to be used continuously for one year, and intermittently for one or two years longer.

Mercury may be administered by mouth, inunction, hypodermic injection, fumigation or intravenous injection.

1. *By mouth* it is usually given in pill form as :

- (a) Hydrargyri protiodidi, gr. $\frac{1}{8}$ - $\frac{1}{2}$ t. i. d.
- (b) Hydrargyri biniodidi or bichlorid., gr. $\frac{1}{16}$ - $\frac{1}{8}$ t. i. d.
- (c) Hydrarg. chlor. mit., gr. $\frac{1}{4}$ - $\frac{1}{2}$ t. i. d.
- (d) Hydrarg. cum creta, gr. j-ij t. i. d.

2. *Inunctions* are of great efficiency and may always be relied upon to produce a rapid effect. One dram of mercurial ointment is rubbed in each night.

3. *Hypodermic injections* are used to produce a sudden and vigorous impression upon the disease, and are principally indicated in malignant cases or where important organs are affected. Both soluble (corrosive chlorid) and insoluble (mild chlorid) preparations are employed.

4. *Fumigations* or mercurial vapor baths are useful, and may be used in appropriate cases. Calomel (gr. xx-xxx) is the preparation usually employed.

5. *Intravenous injections* of soluble mercurial salts have

been recently introduced, and are said to be rapidly efficient, painless and free from danger.

Iodids.—The potassium salt is the drug usually administered. It is of particular value in late eruptions, and should be combined with mercury. Many doubt the curative value of the iodids and look upon them merely as absorbents. The iodids are ordinarily given in from five- to fifteen-grain doses. The following makes a palatable combination:

SIG.—One teaspoonful in water after meals.

Tonics.—Such drugs as iron, cod-liver oil, quinin, etc., are extremely useful at times in building up the health of syphilitic patients. They may be used in the secondary stage in conjunction with mercury. The syrup of hydriodic acid is often of value when the iodides are not tolerated.

Local Treatment.—The following are some of the local remedies used in the treatment of syphilodermata:

Corrosive chlorid baths (two drams to thirty gallons), in extensive pustular eruptions.

Powdered calomel, as a dusting powder, for moist papules.

Mercurial plaster, applied to chancre and to late tubercular lesions.

Black-wash or bichlorid lotion, in offensive ulcerations.

Treatment of Hereditary Syphilis.—The remedies are practically the same as those employed in the treatment of acquired syphilis. Preference is, however, usually given to (1) mercurial inunction, (2) calomel, gr. $\frac{1}{2}$ - $\frac{1}{6}$ t. i. d., (3) mercury with chalk, gr. $\frac{1}{2}$ -j t. i. d.

The inunction may be prescribed as follows:

R. Ung. hydrargyri,

M. et. in part. No. viij div.

SIG.—Spread one portion upon abdominal binder each day.

The syrup of the iodid of iron in five- or ten-minim doses constitutes a valuable tonic in the later stages of the disease.

LEPRA.

Derivation.—*λεπρὸς*, rough or scaly.

Synonyms.—Leprosy; elephantiasis græcorum.

Definition.—Leprosy is a chronic infectious disease due to a specific bacillus, affecting with predilection the skin and nervous systems, with the production of infiltrations, ulcerations, anesthesia, paralyses and gangrene.

Symptoms.—The disease is, like syphilis, a constitutional one, and may affect any organ or tissue. Its course, as a rule, is slow and insidious. Premonitory symptoms such as mental depression, languor, malaise, drowsiness, anorexia, nausea, chills, febrile attacks and bone pains may precede the characteristic manifestations of the disease by several weeks, months or years.

There are two forms of leprosy, (1) tubercular leprosy and (2) anesthetic leprosy. The two forms may coexist constituting the mixed type.

LEPRA TUBERCULOSA (*Tubercular Leprosy*).—This form commonly begins as smooth, reddish, yellowish or brownish, bean-sized infiltrated macules (*lepra maculosa*), which may disappear, or after a variable duration develop into tubercles. The latter vary in size from a pea to a hazel-nut, are yellowish,

reddish-brown or bronze-tinted, and most commonly situated about the face. The forehead is particularly apt to be affected,



FIG. 87.—TUBERCULAR LEPROSY.—(After Van Harlingen.)

the thickening and the exaggeration of the folds of the skin producing the so-called leonine expression (*leontiasis*).

Lepromatous tubercles persist often for a long time. They may disappear by absorption or ulceration, the latter occurring for the most part about the fingers and toes. The mucous membranes may be attacked early in the disease.

LEPRA ANESTHETICA (*Anesthetic Leprosy*).—This form is not infrequently preceded by hyperesthesia, pruritus and neural-



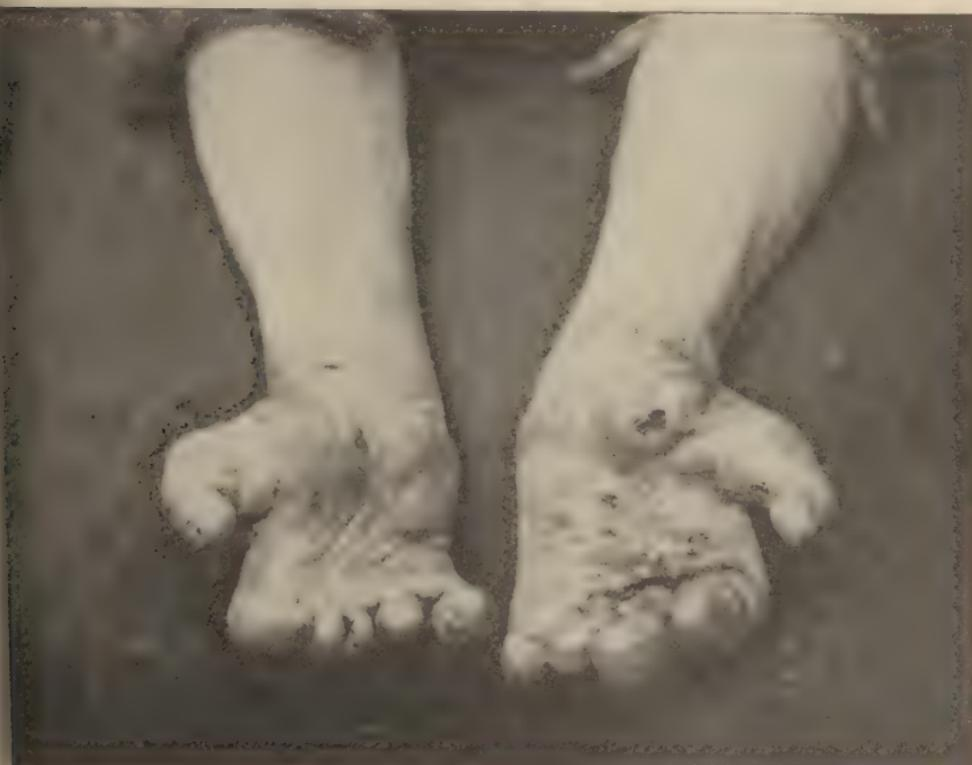

FIG. 88.—MUTILATION OF HANDS IN ANESTHETIC LEPROSY.—(After Van Harlingen.)

gic pains. The first cutaneous manifestation consists usually of an irregular outbreak of blebs, which rupture and are followed by pigmentation. Instead of blebs there may develop erythematous spots of a bluish-red or reddish-brown color, later becoming yellowish or brownish. These spread by

peripheral extension, at the same time healing in the center. Over these areas there is at first hyperesthesia; later this gives way to anesthesia, so that the prick of a pin can not be felt.

In advanced cases there may occur severe nerve pains, paralyses, wasting of muscles, and loss of fingers and toes by absorption, ulceration or gangrene (*lepra mutilans*).

Etiology.—Leprosy is caused by the invasion of the



FIG. 83.—ADVANCED CASE OF MIXED TUBERCULAR AND ANESTHETIC LEPROSY

organism by the *bacillus leprae*. Heredity, climate, soil and mode of living may act as predisposing causes.

The contagion is probably chiefly effected through direct or mediate inoculation.

Pathology.—The disease consists of a deposit of cells in the corium and subcutaneous tissue, similar to those seen in lupus and syphilis. The specific bacillus is found in the tubercles, infiltrations, lymphatic glands, nerves, etc.

Diagnosis.—Advanced cases of leprosy are easily recognized. The disease may be confounded with syphilis, morphea, vitiligo and lupus. The occurrence of anesthesia and the history and course of the disease will usually enable one to make the diagnosis. In doubtful cases the microscope should be resorted to, with the view of discovering the bacilli in the affected tissues.

Prognosis.—Always unfavorable. The disease progresses, with rare exceptions, to a fatal termination. The course is more rapid in the tubercular than in the anesthetic form.

Treatment.—Nutritious food, good hygiene, and removal to a healthful climate are important therapeutic measures.

The remedies which have proven most valuable in the treatment of leprosy are chaulmoogra oil and gurjun oil, used both internally and externally (in the tubercular variety), and strychnin in large doses (in the anesthetic form).

FRAMBESIA.

Derivation.—Fr. *framboise*, a raspberry.

Synonyms.—Yaws; pian; Peruvian wart.

Definition.—Frambesia is an infectious disease, endemic in certain tropical countries, characterized by papules, tubercles and tumors having the appearance of raspberries.

Symptoms.—The disease, which is preceded by prodromal constitutional symptoms, begins as small, pinhead- to pea-sized papules or tubercles, which resemble red currants or raspberries. These increase to the size of cherries, at the same time becoming flatter and studded with yellowish points. Ulceration occurs, with the discharge of a thin, fetid, yellowish fluid.

The face, upper and lower extremities and genitalia are usually affected.

The disease may last for months, and in debilitated individuals for years.

Frambesia is contagious, and due to a specific bacillus.

Treatment.—In simple cases the disease yields readily to mild parasiticides. In severe cases tonics, such as quinin, iron and strychnin, are required.

EPITHELIOMA.

Synonyms.—Epithelial cancer; carcinoma epitheliale; rodent ulcer.

Symptoms.—Three varieties of epithelioma are recognized—the superficial, deep and papillary.

SUPERFICIAL EPITHELIOMA (Flat or Discoid Variety).—This form of the disease makes its appearance as one or more grouped yellowish or reddish papules or as flat infiltrations, warty outgrowths or degenerative seborrheic patches. These show a tendency to become excoriated and covered with brownish or yellowish crusts. In the course of several months or years the deposit increases or new lesions appear, which undergo degeneration, with the formation of superficial ulcers.

The ulcer is usually roundish with sharply defined, flat or raised, indurated, rounded, pearly edges. The base is hard reddish, uneven, easily disposed to bleed, and secretes a scanty yellowish fluid.

The general health is unimpaired, pain slight and lymphatic involvement absent.

DEEP-SEATED EPITHELIOMA (Infiltrating Variety).—This

form develops from the superficial variety or from a nodule having its seat in the corium and subcutaneous tissue. The nodule is pea- to walnut-sized, firm, indurated, rounded or flat, shining and of a reddish or purplish color. After a lapse of some months ulceration takes place. The ulcer is deep, rounded or irregular in shape, with an uneven, reddened, easily-bleeding base and hard, everted, purplish edges. An areola of redness and infiltration indicates the spreading infiltration.

The lymphatic glands become involved, the pain is severe



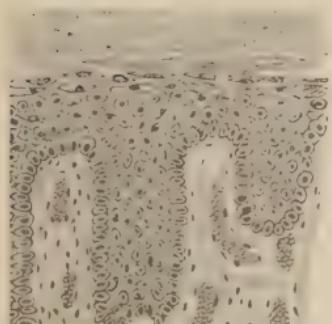

FIG. 90.—SQUAMOUS EPITHELIOMA.

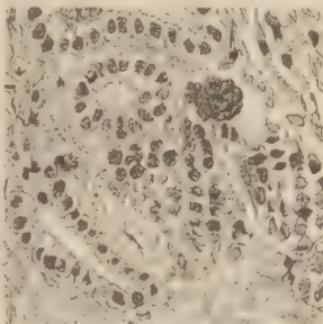

FIG. 91.—CYLINDRIC-CELLED EPITHELIOMA.

and of a lancinating character, and the patient slowly succumbs through marasmus, hemorrhage or exhaustion.

PAPILLARY EPITHELIOMA.—This form may develop from the superficial or deep variety or from an ordinary wart. It appears either as a pea- to fingernail-sized verrucous elevation or a larger, coin-sized, lobulated, spongy, papillary growth. The surface may be dry and covered with horny yellow scales, or moist and covered with uneven, exuberant granulations secreting a sanguineous or translucent fluid. Disintegration occurs with the production first of fissures

and later of ulcers. The course is progressive and malignant.

Epithelioma involves with predilection the face, particularly the lower lips, eyelids and nose. The penis, labia and other parts of the body are not infrequently affected.

Etiology.—Obscure. Occurs after middle life, and more frequently in men than in women.

Pathology.—The process consists of an abnormal down-growth into the corium of the interpapillary projections of the rete mucosum, a proliferation of the rete cells, their isolation in the corium in the form of nests, the occurrence of "pearly bodies" and certain secondary inflammatory changes.

Diagnosis.—Epithelioma may be confounded with warts, the ulcerating syphiloderm and lupus vulgaris.

The age of the patient, the occurrence of ulceration, the general appearance of the growth, the history and the course will usually enable one to distinguish an epithelioma from a wart.

From syphiloderm, epithelioma may be differentiated as follows:

EPITHELIOMA.

1. Occurs in late life.
2. No history or concomitant signs.
3. Evolution slow.
4. Ulceration single.
5. Edges of ulcer hard and indurated. Discharge scanty, bloody and stringy.
6. Lancinating pain.
7. Yields only to destruction.

TUBERCULAR ULCERATING SYPHILIDE.

1. Occurs in early and middle life.
2. History and concomitant signs of syphilis.
3. Evolution rapid.
4. Ulceration usually multiple.
5. Edges of ulcer not indurated. Discharge abundant, yellowish and creamy.
6. No pain.
7. Heals under the use of iodids and mercury.

The differential diagnosis from *lupus vulgaris* will be found under that disease.

Prognosis.—The superficial form resulting from seborrheic degeneration may be permanently cured by early and thorough destruction. In the other forms the prognosis is more grave, and will depend upon the age of the patient, the extent of the disease, the rapidity of the process, etc.

Treatment.—The treatment consists of thorough destruction of the diseased tissues. One of the best methods of accomplishing this end is erosion by means of the dermal curet, followed by cauterization of the part; or, if in a convenient situation, the growth may be excised. In some cases such caustics as caustic potash, pyrogallic acid or arsenic may be employed.

PAGET'S DISEASE OF THE NIPPLE.

Synonym.—Malignant papillary dermatitis.

Definition.—Paget's disease is a malignant affection of the nipple and areola, characterized at first by an eczematoid process, which later terminates in carcinoma of the skin and mammary gland.

Symptoms.—The disease attacks women usually between the ages of forty and sixty. But one breast is involved.

A typical case exhibits a sharply-defined, red, raw, granulating surface, copiously exuding a clear, viscid secretion. The infiltration present has been aptly likened to the feel of a button or large coin through a handkerchief. Burning, itching and pain are usually severe. Cancerous involvement of the nipple and breast is the almost invariable outcome.

Pathology.—Under the microscope there is visible a pro-

liferation of cells of the mucous layer, prolongation of the rete pegs, formation of epithelial nests, dilatation of papillary blood-vessels, perivascular cell infiltration and loss of the superficial epiderm.

A sharp line of demarcation separates the diseased tissue from the healthy border.

Diagnosis.—Paget's disease may be distinguished from eczema by the more advanced age of the patient, the sharp definition of the patch, the peculiar raw, granular appearance, the button-like infiltration and the course of the disease.

Prognosis.—If early recognized and treated, cure may result.

Treatment.—If there is doubt as to the diagnosis the part should be treated as an eczema. When the diagnosis is fully established the best and safest treatment is ablation of the entire breast.

SARCOMA.

Derivation.—Σάρξ, flesh.

Definition.—Sarcoma is a malignant disease, characterized by variously sized, shaped and colored tumors, occurring in the skin and subcutaneous tissues either as primary or secondary growths.

Symptoms.—The disease is characterized by pea- to hazel-nut-sized or larger, discrete, pigmented or non-pigmented nodules or tumors. The non-pigmented tumors are smooth, firm, elastic and reddish, violaceous or brownish in color.

The multiple pigmented sarcoma (*melano-sarcoma*) begins as pinhead- to pea-sized, brownish, bluish or blackish growths,

occurring most frequently upon the dorsum and sole of the foot and upon the hands. The nodules exhibit a marked tendency to bleed.

Prognosis.—The prognosis is unfavorable, nearly all cases terminating fatally.

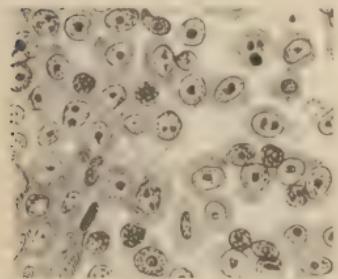

FIG. 92.—ROUND-CELLED SARCOMA.

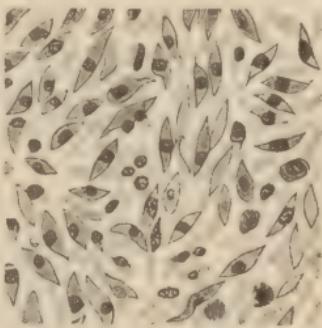

FIG. 93.—SPINDLE-CELLED SARCOMA.

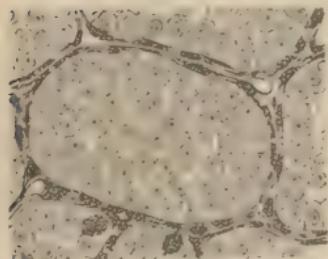

FIG. 94.—MELANOTIC SARCOMA.

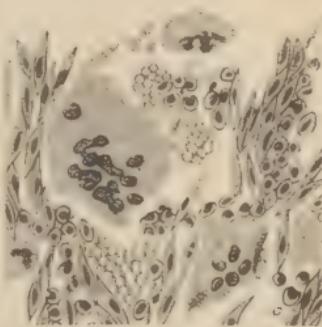

FIG. 95.—GIANT-CELLED SARCOMA.

Treatment.—Highly unsatisfactory. Ablation of the tumors by the knife is followed, as a rule, by recurrence.

Hypodermatic injections of Fowler's solution in the region of the growths have proven successful in several cases.

GRANULOMA FUNGOIDES.

Synonyms.—Mycosis fungoides; inflammatory fungoid neoplasm.

Definition.—A chronic, malignant, infectious disease



FIG. 96.—MYCOSIS FUNGOIDES.—(After Van Harlingen.)

characterized primarily by an eruption of an urticarial, eczematoid or lichenoid appearance, and later by ulcerating fungoid tumors.

Symptoms.—In the early or “premycosic” stage the affection begins as an urticarial, erythematous, eczematous or lichenoid eruption accompanied by itching and burning. After a duration of some months or years this is followed by flat or slightly elevated plaques of a pinkish-red color.

In the second stage there appear pea- to fist-sized, reddish or violaceous, shining tumors, which may develop from the above-described plaques or may spring up independently.



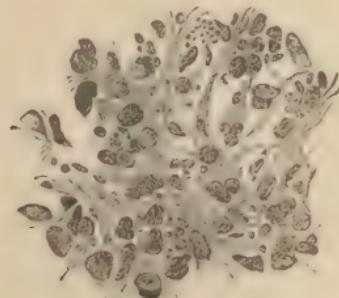

FIG. 97.—HIGHLY MAGNIFIED PORTION OF A MYCOSIS FUNGOÏDES TUMOR, SHOWING CELLS IMBEDDED IN A DELICATE FIBROUS STROMA.—(After Crocker.)

They at times develop with remarkable rapidity, and spontaneously disappear just as quickly. More commonly they undergo abscess formation and ulceration, and present the appearance of a mushroom or fungoid growth.

Pathology.—The microscopic appearances strongly resemble those of the round cell and lympho-sarcomata.

Prognosis.—The result is almost invariably fatal.

Treatment.—No treatment has been of any avail. In the relief of itching, quinin and antipyrin have been found of value.

CLASS VIII.—ANOMALIES OF SECRETION OF THE GLANDS.

HYPERIDROSIS.

Derivation.—*"Γιγερο"*, in excess; *ιδρωσις*, sweat.

Synonyms.—Idrosis; hydrosis; ephidrosis; sudatoria; polydrosis; excessive sweating.

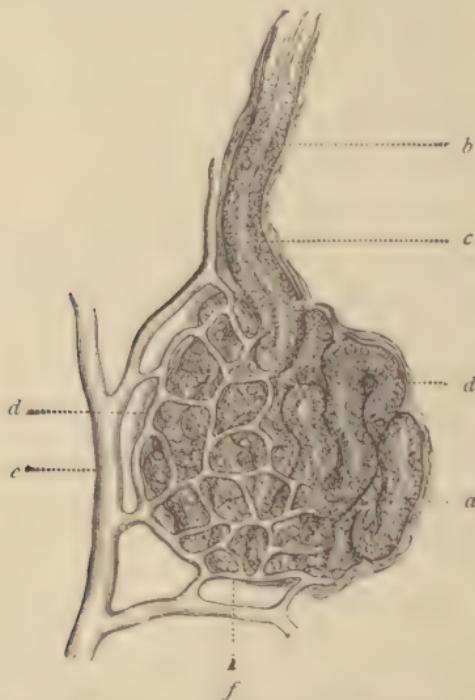

FIG. 98.—A NORMAL SWEAT-GLAND HIGHLY MAGNIFIED.—(Neumann.)
a. Sweat-coil with secreting epithelial cells. b. Sweat duct. c. Lumen of duct.
d. Connective-tissue capsule. e and f. Arterial trunk and capillaries supplying the gland.

Definition.—Hyperidrosis is a functional disorder of the sweat-glands characterized by an excessive secretion of sweat.

The affection may be general or local.

Symptoms.—The hands, when affected, are cold and

clammy. In severe cases the water drops from the palms, incapacitating the patient from all manual work. The feet, when affected, become tender, so that walking produces pain. The soles are reddened and the epidermis macerated.

Etiology.—General hyperidrosis results from faulty innervation. It may, however, be physiologic, as during violent muscular exertion. The local forms are probably due to some disturbance of the vasomotor apparatus.

Treatment.—In general hyperidrosis constitutional remedies are to be employed—belladonna or atropin, ergot, nux vomica, mineral acids, quinin, etc. Crocker speaks highly of sulphur, given in dram-doses twice daily, for both general and local sweating. For the local forms the remedies are, for the greater part, to be applied to the affected regions. Upon the palms this condition is much more refractory to treatment than upon the soles. The following prescription will be found of great value in the treatment of sweating feet:

R.	Acidi salicylici,	gr. xx
	Acidi borici,	3j
	Lanolini,	
	Petrolati,	aa 3ss. M.

SIG.—To be rubbed in well at bedtime.

The feet ought not to be washed more than once a week. It is well also to strew boric acid in the stockings. Hebra's plan was to wrap up the feet in an ointment of ungu. lithargyri (diachylon ointment), and continue the treatment for a fortnight. Crocker recommends the use of belladonna ointment.

All of these remedies will be found more efficient in sweating feet than in sweating hands.

To check sweating of the axillæ for a few hours apply a sponge soaked in very hot water.

Faradization and galvanization are sometimes of value in hyperidrosis.

BROMIDROSIS.

Derivation.—*Bρωμος*, a stench.

Synonym.—Osmidrosis.

Definition.—Bromidrosis is a functional disorder of the sweat-glands characterized by sweat secretion of an offensive odor.

Symptoms.—The condition may be symptomatic, as in uremia, rheumatism, etc.

There is usually an excessive sweating, although the amount may be normal. The odor is often sufficient to unfit the sufferer for society.

Etiology.—Obscure. Usually occurs upon the feet of young persons.

Pathology.—The sweat is not offensive when secreted, but soon becomes so from the action of micro-organisms.

Treatment.—It is practically that of hyperidrosis.

ANIDROSIS.

Derivation.—*A*, privative, and *ιδρώσις*, sweat.

Synonym.—Decrease or absence of sweating.

Definition.—A disorder of the sweat-glands characterized by diminution or suppression of sweat.

Symptoms.—It may be symptomatic, as in diabetes, fevers, etc. It may also be due to faulty innervation. There may be but slight diminution of sweat secretion or total absence.

Treatment.—In congenital cases nothing is of avail. In acquired cases, one may employ massage, electricity, vapor and alkaline baths, etc.

CHROMIDROSIS.

Derivation.—*Xρώνη*, color, and *Ιδρώς*, sweat.

Definition.—A disorder of the sweat-glands characterized by colored sweat.

Symptoms.—There are two forms—idiopathic and accidental (color due to certain substances taken into the system). The color in the idiopathic form is usually black or sepia. The orbital region is usually affected.

Accidental Forms.—Green sweat is found frequently in copper-workers. Red sweat, which occurs often in the axillæ, is due to the action of the bacterium *prodigiosum*, and is often associated with *leptothrix*.

Treatment.—The treatment is based upon broad general principles.

URIDROSIS.

Derivation.—*Οὖρον*, urine; *Ιδρώς*, sweat.

Synonym.—*Sudor urinosus*.

Definition.—A condition characterized by the excretion through the sweat-glands of constituents of the urine in considerable quantity.

Symptoms.—The sweat normally contains small quantities of urea. In suppression of the urine, as in Bright's disease, cholera, etc., urinary products are eliminated through the sweat-glands. There is a urinous odor to the skin, and sometimes a deposition of salts on the skin.

HEMATIDROSIS.

Derivation.—*Aίμα*, blood ; *Ιδρώτης*, sweat.

Synonym.—Bloody sweat.

Definition.—A condition characterized by hemorrhage from the sweat-pores.

Symptoms.—Very rare. Occurs in young hysterical women. Has been observed on the face, ears, umbilicus, hands and feet.

PHOSPHORIDROSIS.

Derivation.—*Φωσφόρος*, phosphorus ; *Ιδρώτης*, sweat.

Definition.—A rare condition characterized by phosphorescent sweat.

Symptoms.—Has been observed after the ingestion of phosphorus and of fish, but is probably due to a species of photobacterium.

SUDAMEN.

Derivation.—*Sudor*, sweat.

Synonym.—Miliaria crystallina.

Definition.—An eruption characterized by the formation of numerous superficial, pinhead, transparent vesicles, occurring during the course of febrile diseases.

Symptoms.—The vesicles are non-inflammatory. They have been aptly described as resembling “dew-drops.” They are most abundant upon the trunk and neck, and disappear in the course of a few days.

Pathology.—The vesicles are due to a collection of sweat

in the upper layers of the epidermis, as a result of obstruction of the sweat-ducts.

Treatment.—The affection undergoes spontaneous involution.

MILIARIA.

Derivation.—*Milium*, millet.

Synonyms.—Prickly heat; lichen tropicus; red gum; strophulus.

Definition.—A mild inflammatory affection, caused by obstruction of the sweat-ducts, characterized by the occurrence of small papules and vesicles at their mouths.

Symptoms.—The affection comes on suddenly, after profuse perspiration. The lesions are discrete, never tending to coalesce. Itching is usually present. The trunk is the seat of predilection. In children it is apt to be complicated by furunculosis.

Pathology.—Obstruction of sweat-ducts, with surrounding inflammation.

Treatment.—Prophylactic. Children should be lightly clad in thin woolens and kept in cool places. Constipation should be avoided. Sedative lotions and dusting-powders constitute the local treatment. The following is a useful combination :

R.	Acidi carbolici,	m _{XXX}
	Acidi borici,	3j.
	Zinci oxidi,	
	Pulv. calaminæ,	aa 3 iss
	Glycerini,	f 3 ij
	Spts. vini rect.,	f 3 ij
	Aquæ, q. s. ad.	f 3 vj. M.

SIG.—Sop on the skin *pro re nata*.

Or a dusting-powder may be used :

R. Magnes. carbonat.,
Acidi borici,
Pulv. amyli, aa 3 ij. M.

An excellent method is to sop on a saturated solution of boric acid, and follow this with a dusting-powder. When the entire body is involved, bran, starch or alkaline baths may be employed with good results.

HIDROCYSTOMA.

Derivation.—*Iōρώς*, sweat.

Definition.—A condition characterized by the formation upon the face of firm, discrete, pinhead- to split-pea-sized vesicles, due to obstruction of the sweat-ducts.

Symptoms.—The lesions are usually confined to the face, although they may appear upon the neck also. The vesicles are tense, with clear contents (acid in reaction) and a purplish color upon the periphery. The condition improves or disappears in winter but is almost sure to recur in hot weather. Washerwomen are prone to it.

Pathology.—The vesicles are due to the obstruction of sweat-ducts in the corium. As a result a cystic dilatation of the duct occurs.

Treatment.—Those affected should avoid occupations that promote perspiration. Residence in a cool climate is eminently desirable. The results of treatment are not very brilliant. Robinson advises friction with *sapo mollis* and water and puncturing the vesicles with a needle.

SEBORRHEA.

Derivation.—*Sebum*, suet; *ρέω*, to flow.

Synonyms.—Dandruff; pityriasis; ichthyosis sébacé; eczema seborrhœicum.

Definition.—A disorder of the fat-producing glands characterized by an increased and altered secretion of sebum, producing an oily or scaly condition upon the skin.

Symptoms.—There are two forms—*seborrhea oleosa* and *seborrhea sicca*.

Seborrhea Oleosa.—This form manifests itself as an inordinate oiliness of the skin. The parts usually affected are the forehead, cheeks and nose. The mouths of the follicles are dilated, and there is often an enlargement of the superficial blood-vessels. The face looks dirty and begrimed, owing to the adhesion to the skin of particles of dust.

Seborrhea sicca (dandruff) manifests itself as an accumulation of yellow or grayish scales, occurring upon the scalp or non-hairy regions. When the face is involved the eyebrows and beard are usually first affected.

Upon the scalp this condition is generally associated with falling of the hair (*deflurium capillorum*).

The *vernix cascosa* is an intra-uterine seborrhea, physiologic in character. The *smegma præputii* is also a seborrhea; as a result of the decomposition of the secretion balanitis sometimes develops.

Etiology.—The causation is obscure. The disease occurs most frequently at the age of puberty. It is more common in women than in men, and in dark-complexioned people than in blondes. It may be idiopathic, but is frequently met with in persons affected with tuberculosis, chlorosis, general debility and gastro-intestinal disorders.

Diagnosis.—Oily seborrhea can scarcely be confounded with any other affection. Seborrhea sicca is to be distinguished from psoriasis, eczema, erythematous lupus and ring-

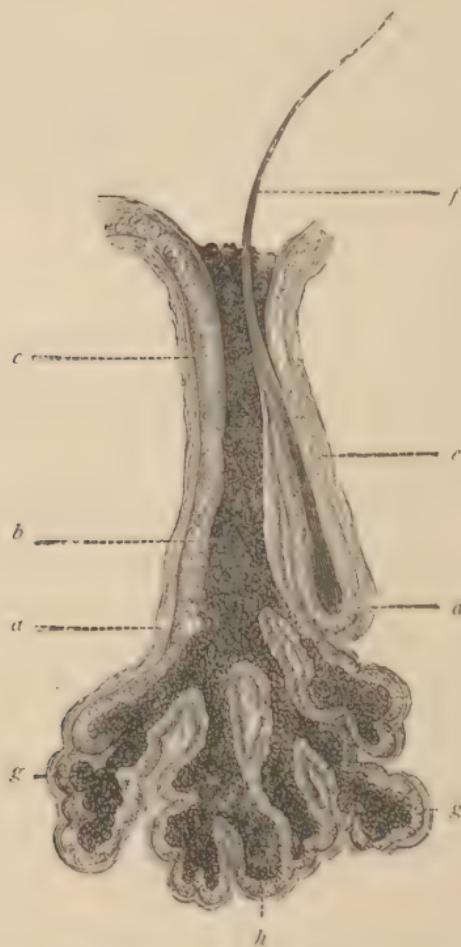

FIG. 99.—A NORMAL SEBACEOUS GLAND IN CONNECTION WITH A LANUGO HAIR.—(Neumann.)

a. Connective-tissue capsule. *b.* Fatty secretion. *c, h.* Fat-secreting cells. *d.* Root of a lanugo hair. *e.* Hair sac. *f.* Hair shaft. *g.* Acini of sebaceous gland.

worm. These are all characterized by redness and more or less thickening.

Pathology.—There is an overaction of the sebaceous and sweat glands, at times accompanied by a slight degree of inflammation. Some observers consider the affection as micro-organismal in character.

Prognosis.—Favorable. Long-standing cases affecting the scalp lead to baldness.

Treatment.—*Constitutional.*—Tonics, such as arsenic, iron, strychnia and quinia are often indicated. Duhring recommends calcium chlorid in doses of $\frac{1}{10}$ — $\frac{1}{5}$ of a grain. Gastro-intestinal troubles should receive appropriate treatment.

Local Treatment.—The indications are first to remove the crusts and scales, and then to use stimulating and astringent applications, with a view of favorably influencing the glandular secretions. Resorcin, sulphur, and salicylic acid are the three sovereign remedies.

To soften adherent crusts upon the scalp :

R.	Acidi salicylici,	gr. xx
	Ol. olivæ,	f $\frac{3}{3}$ iv.

This may be followed by the use of the *tincture of green soap* to remove the epithelial débris. One of the following preparations may then be employed :

R.	Resorcin.,	ij	
	Ol. ricini,	ss	f $\frac{3}{3}$
	Spts. vini rect.,		
	Spts. myrciæ (bay rum),	aa	f $\frac{3}{3}$ iij. M.

SIG.—Shampoo head at night.

Upon non-hairy regions, or when there is but little hair upon the scalp, salves may be used :

R.	Sulph. præcip.,	gr. xx—xxx
	Petrolati,	ss
	Ol. bergamottæ,	xx.

Or—

R. Acidi salicylici, gr. x
Petrolati, $\frac{3}{2}$ ss.

Ammoniated mercury, calomel, carbolic acid and other remedies are also employed, but the above will be found to give the best results.

For oily seborrhea :

(a) Equal parts of alcohol and ether.

Or—

(b) Acidi borici, gr. xxx- $\frac{3}{2}$ j
Spts. vini rect., f $\frac{3}{2}$ ij.

Or—

(c) Acidi tannici, gr. xxx- $\frac{3}{2}$ j
Spts. vini rect.,
Aquæ, aa f $\frac{3}{2}$ j.

ASTEATOSIS.

Derivation.—*A*, privative; *στεαρ*, fat.

Definition.—Asteatosis is a condition characterized by a diminution or suppression of the sebaceous secretion.

Symptoms.—The skin is harsh and dry and frequently desquamating.

Idiopathic cases are rare. The condition often accompanies psoriasis, leprosy, ichthyosis, prurigo, scleroderma and lichen ruber.

Treatment.—Inunctions of fatty substances.

CLASS IX.—NEUROSES.

HYPRESTHESIA.

Hyperesthesia is a condition characterized by an increased sensibility of the skin. This may occur in various functional and organic nervous diseases, such as hysteria, leprosy, etc.

DERMATALGIA.

Synonyms.—Neuralgia of the skin; dermalgia; rheumatism of the skin.

Definition.—Dermatalgia is characterized by pain confined to the skin, not the result of structural change.

Symptoms.—The symptoms are entirely subjective. The surface of the skin is normal. The pain is spontaneous, but is increased by pressure, friction of clothing, etc.

Small, circumscribed areas, particularly hairy regions, are affected. The affection occurs most frequently in adult females.

Etiology.—Rheumatism is looked upon as causative in most cases. It may also occur in hysteria and chlorosis.

Treatment.—General treatment is to be directed to the cause. Locally counter-irritants and the galvanic current are of value.

ANESTHESIA.

Anesthesia is characterized by impairment or entire loss of cutaneous sensibility. It is usually circumscribed, and is observed in functional and organic nerve diseases. It is a characteristic feature of anesthetic leprosy.

PRURITUS.

Derivation.—*Prurio*, to itch.

Definition.—Pruritus is a functional cutaneous disease characterized by itching, without structural alteration of the skin.

Symptoms.—Itching is the sole symptom. It may partake of a tickling, pricking, crawling or tingling character. The patient is invariably prompted to scratch and rub the affected part. As a result of long-continued scratching, excoriations, papules and thickening of the skin may result. The itching is paroxysmal and nearly always worse at night.

Pruritus may be general (*pruritus universalis*) or local (*pruritus localis*). The regions commonly attacked in the latter variety are the anus (*pruritus ani*), the vulva (*pruritus vulvæ*) and the scrotum (*pruritus scrotri*).

Pruritus is far more common in advanced life (*pruritus senilis*).

The form of pruritus occurring during the cold months of the year is designated *pruritus hiemalis*.

Etiology.—Generalized pruritus may be caused by Bright's disease, diabetes, hepatic affections, digestive and intestinal disturbances, nervous disorders, pregnancy, uterine and ovarian disease, ingestion of certain medicaments, etc.

Pruritus vulvæ is not infrequently produced by irritating vaginal discharges. It is a common symptom in diabetes. Pruritus ani may be caused by hemorrhoids, fissures, seat-worms, etc., or may be due to gout or some other constitutional condition.

Diagnosis.—Pediculosis corporis may usually be differentiated from pruritus by the localization of the scratch marks and the presence of the parasites in the garments.

Prognosis.—Guarded. Depends upon the nature and removability of the cause.

Treatment.—The cause must be assiduously investigated and treated.

Internal Treatment.—Diet and hygiene should be carefully regulated. The various visceral diseases must receive appropriate treatment. In obscure cases the mineral acids, quinin, strychnin, atropin, gelsemium, pilocarpin and arsenic may be variously tested.

Local treatment is designed to give merely temporary relief from the distressing itching.

The following are some of the best antipruritic lotions :

(1)	Acidi carbolici,	3j-3ij
	Glycerini,	3ij
	Spts. vini rect.,	f3iv
	Aquæ,	q. s. ad. Oj.
(2)	Liq. carbonis detergens,	3ss-3ij
	Aquæ,	Oj.
(3)	Thymol,	3ss-3ij
	Liq. potassæ,	3ij
	Glycerini,	3ss
	Aquæ,	Oj.

For pruritus vulvæ one may use : (1) Saturated solution of boric acid ; (2) compound tincture of benzoin (painted on); (3) vaginal injections of alum, zinc sulphate, etc.

For pruritus ani :

(1)	Acidi carbolici,	gr. x-xx
	Hydrarg. chlor. mit.,	gr. xx-xxx
	Ung. zinci oxidi,	3j.
(2)	Hydrarg. chlor. corrosiv.,	gr. viij-xvj
	Aquæ,	f3viij.
(3)	Morph. sulph.,	gr. x
	Collodii flex.,	f3j.

INDEX.

A.	PAGE	PAGE	
ACARUS folliculorum,	193	Angioma simplex,	237
scabiei,	161	Angiomyoma,	236
Achorion Schönleinii,	152	Angioneurotic edema,	43
Acne,	88	Anidrosis,	286
artificialis,	90	Anthrax,	132
cachecticorum,	91	benigna,	129
hypertrophica,	97	Antipyrin, eruption from,	124
indurata,	89	Area Celsi,	221
-keloid,	100	Argyria,	177
papulosa,	89	Arsenic,	110
punctata,	89	eruption from,	124
pustulosa,	89	Asteatosis,	294
rosacea,	96	Atheroma,	195
vulgaris,	88	Atrophy cutis,	210
Acquired piebald skin,	208	pilorum propria,	227
Acrodynia,	38	senilis,	210
Actinomycosis,	156	unguis,	228
Acute circumscribed edema,	43	Atrophic lines and spots,	212
Addison's disease,	177	Atrophoderma neuriticum,	211
Ainhum,	133	pigmentosum,	212
Albinism,	207	Atrophy of the hair,	227
Alopecia,	219	of the nails,	228
areata,	221	of the skin,	210
circumscripta,	221		
congenital,	219	B.	
premature,	219		
senile,	219	BACILLUS lepræ,	274
Anatomic tubercle,	252	Baldness,	219
Anemia of the skin,	28	Barbadoes leg,	202
Anesthesia,	295	Barbers' itch,	143
Anesthetic leprosy,	273	Bed-bug,	171
Angioma,	236	Belladonna, eruption from,	124
cavernosum,	237	Blackheads,	191
pigmentosum et atrophicum,	212		

	PAGE		PAGE		
Blebs,	21	Corn,	180		
Blood-vessels of skin,	14	Cornu cutaneum,	183		
Bloody sweat,	288	Corpuscles of Krause,	14		
Boil,	127	of Meissner,	14		
Bot-fly,	170	Crab-louse,	167		
Bromidrosis,	286	Crusts,	21		
Bromids, eruption from,	124	Cubebs, eruptions from,	124		
Bulb-corpuscle,	14	Culex,	171		
Bullæ,	21	Curetting,	250		
Burn,	121	Cutaneous calculi,	194		
C.					
CALLOSITAS,	179	horn,	181		
Callus,	179	Cutis pendula,	204		
Calvities,	219	vera,	12		
Canities,	218	Cysticercus cellulosæ,	168		
prematura,	218	Cystis sebacea,	195		
senilis,	218	D.			
Carbuncle,	129	DANDRUFF,	220, 291		
Carbunculus,	129	Darier's disease,	196		
Carcinoma epitheliale,	276	Defluvium capillorum,	220, 291		
Chafing,	30	Demodex folliculorum,	193		
Chapping,	47	Depilatories,	199		
Charbon,	132	Derma,	12		
Cheiro-pompholyx,	74	Dermalgia,	295		
Cheloid,	229	Dermatalgia,	295		
Chilblain,	121	Dermatitis,	120		
Chloasma,	176	ambustionis,	121		
uterinum,	177	calorica,	121		
Chloral, eruption from,	124	congelationis,	121		
Chromidrosis,	287	contusiformis,	35		
Chromophytosis,	147	exfoliativa,	115		
Chrysarobin,	112	gangrenosa,	125		
Cimex lectularius,	171	gangrenosum infantum,	125		
Cingulum,	78	herpetiformis,	68		
Circumscribed scleroderma,	216	medicamentosa,	123		
Classification,	22-27	papillaris capillitii,	100		
Clavus,	180	seborrhœica,	60		
Clear layer,	11	traumatica,	121		
Coccogenic syrosis,	100	venenata,	121		
Compound zinc sulphid lotion,	94	Dermatolysis,	204		
Condyloma, flat,	58	Dermatomyoma,	235		
pointed,	187	Dermatosclerosis,	214		
Comedo,	191	Dermatosyphilis,	254		
Copaiba, eruption from,	124	Diabetic gangrene,	127		
Corium,	12	Diet in eczema,	83		

	PAGE		PAGE
Digitalis, eruption from,	124	Erysipeloid,	120
Dissection wounds,	133	Erythema,	29
Disseminated ringworm,	139	annulare,	33
Dracunculosis,	168	bullosum,	33
Drug eruptions,	123	circinatum,	32
Duhring's disease,	68	epidemic,	38
Dysidrosis,	74	exsudativum,	31
E.			
ECTHYMA,	67	exsudativum multiforme,	31
Eczema,	43	figuratum,	33
erythematosum,	44	gyratum,	33
fissum,	47	hyperæmicum,	29
impetiginosum,	45	induratum,	36
madidans,	47	intertrigo,	30
marginatum,	137	iris,	33
papillomatous,	48	migrans,	120
papulosum,	44	multiforme,	31
pustulosum,	45	nodosum,	35
rubrum,	46	papulosum,	33
sclerosum,	47	scarlatinoides,	34
seborrhœicum,	60	simplex,	29
squamosum,	47	vesiculosum,	33
verrucosum,	47	Erythrasma,	155
vesiculosum,	45	Excessive sweating,	284
Elastic skin,	204	Excoriations,	21
Electrolysis,	200, 201	F.	
Elephantiasis,	202	FARCY,	131
arabum,	202	Favus,	150
græcorum,	271	Feigned eruptions,	127
Elephant leg,	202	Fibroma,	231
Embryonic development of skin,	9	molluscum,	231
Ephelides,	175	pendulum,	204
Ephidrosis,	284	Fibromyoma,	236
Epidermis,	9	Filaria medinensis,	168
Epithelial cancer,	276	sanguinis hominis,	203
Epithelioma,	276	Fish-skin disease,	183
deep-seated,	276	Fissures,	21
papillary,	277	Flat condyloma,	258
superficial,	276	epithelioma,	276
Equinia,	131	Flea,	170
Erysipelas,	119	Flesh-worms,	191
ambulans,	119	Folliculitis barbæ,	100
chronicum,	120	Fragilitas cranium,	227
migrans,	119	Frambesia,	275
		Freckles,	175

	PAGE		PAGE
Frost-bite,	121	Hide-bound disease,	214
Fumigations of mercury,	269	Hidrocystoma,	290
Fungus foot of India,	158	Hirsuties,	197
Furuncle,	127	Hives,	39
Furunculo is,	128	Horny layer of the skin,	9
Furunculus,	127	Hydroa,	68
G.			
GAD-FLY,	170	Hydrosis,	284
Gangrene,	125	Hyperemia,	28
General exfoliative dermatitis, 115 idiopathic atrophy,	211	Hyperesthesia,	295
Giant urticaria,	40	Hyperidrosis,	284
Glanders,	131	Hypertrichosis,	197
Glands, sebaceous,	17 sweat,	Hypertrophic papule,	259
Glossy skin,	211	Hypertrophy of the hair,	197 of the nail,
Gnat,	171	I.	
Granular layer,	11	ICHTHYOSIS,	183
Grayness of the hair,	218	hystrix,	184
Grutum,	194	sébacé,	291
Guinea worm,	168	simplex,	183
Gumma,	263	Idrosis,	284
Gummy tumor,	263	Impetigo,	62
H.		contagiosa,	63
HAIR,	17	herpetiformis,	66
Hairiness,	197	simplex,	62
Harvest bug,	100	Inflammatory fungoid neoplasm,	282
Hematidrosis,	288	Intravenous injections of mer-	
Hereditary syphilis,	266	cury,	269
Herpes circinatus,	134	Junctions of mercury,	269
facialis,	77	Iodids,	270
febrilis,	77	eruption from,	124
gestationis,	68	Itch,	150
iris,	33	Ivy poison,	121
labialis,	77	Ixodes,	169
preputialis,	78	J.	
progenitalis,	78	JIGGER,	170
simplex,	77	K.	
tonsurans,	138	KAPOSI's disease,	212
tonsurans maculosus,	116	Keloid,	229
zoster,	78	of Addison,	216
		of Alibert,	220

	PAGE		PAGE
Keratosis follicularis,	196	Lupus papillomatous,	247
pilaris,	195	vulgaris,	244
Kerion,	139	Lymphangiectodes,	238
Kummerfeld's solution,	95	Lymphangioma,	238
		circumscriptum,	238
		tuberous multiplex,	238
		Lymphangiomyoma,	236
		Lymph-vessels of skin,	14
L.			
LAND scurvy,	173		
Lassar's paste,	58, 94		
Lax skin,	204		
Lentigo,	175		
Leontiasis,	271		
Lepra,	271		
anesthetica,	273		
maculosa,	271		
mutilans,	274		
tuberculosa,	271		
Leprosy,	271		
Leptus autumnalis,	169		
Leukoderma,	208		
Lichen,	83		
pilaris,	195		
planus,	83		
ruber,	83		
acuminatus,	83		
planus,	83		
scrofulosus,	86		
tropicus,	289		
urticatus,	40		
Lineæ albicantes,	212		
Liomyoma cutis,	235		
Liquor carbonis detergens,	57		
picis alkalinus,	59		
Local asphyxia,	126		
Lousiness,	163		
Lues,	254		
Lump-jaw,	150		
Lupoid sycosis,	104		
Lupus erythematodes,	240		
erythematous,	240		
exedens,	244		
exfoliativus,	244		
exulcerans,	244		
hypertrophicus,	247		
M.			
MACULES,	20		
Madura foot,	158		
Malignant papillary dermatitis,	279		
pustule,	132		
Melanoderma,	176		
Melanosarcoma,	281		
Mercurial inunctions,	269		
Mercury, eruption from,	124		
Microsporon furfur,	158		
minutissimum,	156		
Miliaria,	289		
crystallina,	288		
Miliary papular syphilide,	256		
pustular syphilide,	260		
Milium,	194		
Moist papule,	258		
Mole,	178		
Molluscum contagiosum,	189		
epitheliale,	189		
fibrosum,	231		
pendulum,	231		
Morbus maculosus Werlhofii,	173		
Morphea,	216		
Mosquito,	171		
Mowers' mite,	169		
Mucous layer of the skin,	12		
patch,	258		
Muscles of the skin,	15		
Mycetoma,	158		
Mycosis fungoides,	282		
Myoma,	235		
cutis,	235		
telangiectodes,	236		

N.	PAGE	PAGE	
N.EVUS araneus,	237	Pediculosis pubis,	167
flammeus,	237	Peliosis rheumatica,	172
lipomatodes,	179	Pellagra,	37
pigmentosus,	178	Pemphigus,	71
pilosus,	179	foliaceus,	72
sanguineus,	236	vegetans,	73
spilus,	179	vulgaris,	72
tuberous,	237	Peruvian wart,	275
vasculosus,	236	Phosphoridrosis,	288
verrucosus,	179	Phthiriiasis,	166
Nail,	20	Pian,	275
atrophy of,	228	Pigmentary mole,	178
hypertrophy of,	205	Pigmentationes,	21
Nerve corpuscles,	14	Pityriasis,	291
tumor,	233	maculata et circinata,	116
Nerves of the skin,	14	pilaris,	195
Nettle-rash,	39	rosea,	116
Neuralgia of the skin,	295	rubra,	114
Neuroma,	233	follicularis,	113
		pilaris,	113
		versicolor,	147
O.		Podelcoma,	158
ŒSTRUS,	170	Polydrosis,	184
Onychatrophia,	228	Pomphi,	21
Onychauxis,	205	Pompholyx,	74
Onychogryphosis,	260	Portwine mark,	237
Onychomycosis,	137	Postmortem pustule,	133
Opium, eruptions from,	125	wart,	252
Osmidrosis,	206	Prickly heat,	289
Ova of pediculi,	165	Prurigo,	86
		Pruritus,	296
		ani,	296
P.		hiemalis,	296
PACHYDERMIA,	202	localis,	296
Pacinian corpuscle,	15	scroti,	296
Paget's disease,	279	senilis,	296
Panniculus adiposus,	14	universalis,	296
Papillary layer of the skin, .	12, 13	vulvæ,	296
Papules,	20	Psoriasis,	105
Parasitic sycosis,	143	annulata,	108
Pediculosis,	163	circinata,	108
capitis,	164	diffusa,	108
corporis,	166	guttata,	109
		gyrata,	108
		nummularis,	108
		punctata,	107
		Psorospermosis,	196

	PAGE		PAGE
Pulex irritans,	170	Sarcoptes scabiei,	161
penetrans,	170	Scabies,	159
Purpura,	172	Scales,	21
hemorrhagica,	173	Scarification,	251
rheumatica,	172	Scars,	21
simplex,	172	Sclerema adlutorum,	214
Pustula maligna,	132	neonatorum,	213
Pustules,	21	of the new-born,	213
Pyrogallic acid,	113	Scleroderma,	214
Q.			
QUINCKE's disease,	43	neonatorum,	213
Quinin, eruptions from, . . .	125	Scrofuloderma,	251
R.			
RAY fungus,	157	Sebaceous cyst,	195
Raynaud's disease,	126	glands,	17
Red gum,	289	Seborrhea,	291
Rete Malpighii,	12	congestiva,	240
Reticular layer of corium, .	12, 14	oleosa,	291
Rhagades,	21	sicca,	291
Rheumatism of the skin, . . .	295	Senile atrophy,	210
Rhinophyma,	97	Shingles,	78
Rhinoscleroma,	238	Simegma præputii,	291
Rhus toxicodendron,	121	Snuffles,	267
venenata,	121	Soft corn,	180
Ringworm,	134	Sphaceloderma,	125
of the beard,	143	Spider nevus,	237
of the body,	134	Spontaneous gangrene, . . .	126
of the nail,	137	Squamæ,	21
of the scalp,	139	Stains,	21
Rodent ulcer,	226	St. Anthony's fire,	118
Rosacea,	96, 237	Steatoma,	195
Roseola,	255	Stratum corneum,	9
Rupia,	262	granulosum,	11
S.			
SALICYLIC acid, eruption from, .	125	lucidum,	11
Salt rheum,	43	mucosum,	12
Sand-flea,	170	subcutaneum,	14
Sarcoma,	280	Striae et maculæ atrophicæ, .	212
		Strophulus,	289
		albidus,	194
		Subcutaneous tissue,	14
		Sudamen,	288
		Sudatoria,	284
		Sudor urinosus,	287
		Sulphur,	94, 99, 103
		Superfluous hair,	197
		Sweat glands,	17
		Sycosis,	100
		non-parasitica,	100
		parasitica,	143

	PAGE		PAGE
Sycosis vulgaris,	100	Tinea favosa epidermis,	152
Symmetric gangrene,	127	unguium,	152
Syphilis cutanea,	254	kerion,	139
hereditary,	266	sycosis,	143
Syphiloderm,	254	tonsurans,	138
acneiform,	260	trichophytina,	134
bulloous,	265	barbæ,	143
ecthyma-form,	261	capitis,	138
erythematous,	255	corporis,	134
gummatus,	263	cruris,	137
impetigo-form,	261	unguium,	137
large acuminated pustular, .	260	versicolor,	147
flat pustular,	261	Touch corpuscle,	14
papular,	257	Trichorrhesis nodosa,	227
lenticular papular,	257	Tubercles,	21
macular,	255	Tubercular leprosy,	271
miliary papular,	256	Tuberculosis of the skin,	244
pustular,	256	verrucosa cutis,	252
palmar,	259	Tumors,	21
papular,	257	Tylosis,	179
papulo-squamous,	259		
plantar,	259		
pustular,	260		
pustulo-crustaceous,	261		
serpiginous tubercular, . .	262		
small acuminated pustular, .	260		
flat pustular,	261		
papular,	256		
squamous,	259		
tubercular,	262		
varicelliform,	260		
varioliform,	260		
vesicular,	260		
Syphiloderma,	254		
Syphiloma,	263		
		U.	
ULCUS,	21		
Ulerythema sycosiforme, . .	104		
Uridrosis,	287		
Urticaria,	39		
bullous,	40		
factitia,	39		
gigans,	40		
hemorrhagica,	40		
papulosa,	40		
pigmentosa,	40		
tuberosa,	40		
		V.	
VARICELLA gangrenosa, . . .	125		
Vegetating papule,	259		
Venereal warts,	187		
Vernix caseosa,	201		
Verruca,	186		
acuminata,	187		
digitata,	187		

INDEX.

307

	PAGE	X.	PAGE
Verruca filiformis,	187	XANTHELASMA,	234
necrogenica,	252	Xanthelasmideoea,	42
plana,	187	Xanthoma,	234
senilis,	187	diabeticorum,	235
vulgaris,	187	multiplex,	235
Vesicles,	20	planum,	235
Vitiligo,	208	tuberousum,	235
Vitiligoidea,	234	Xeroderma,	183
Vleminckx's solution,	99	pigmentosum,	212

W.

WARTS,	106
Wen,	195
Wheals,	21
Whitening of the hair,	218
Wood-tick,	169

Y.

YAWS,	275
-----------------	-----

Z.

ZONA,	78
Zoster,	78







AUG 4 - 1972
W.F.J.
Bethesda, Md.

WR 140 S299c

48410180R



NLM 05249383 5

NATIONAL LIBRARY OF MEDICINE